

Some tricks for lumen-apposing metal stents: placement in benign esophageal strictures and a technique for reuse after complete misplacement

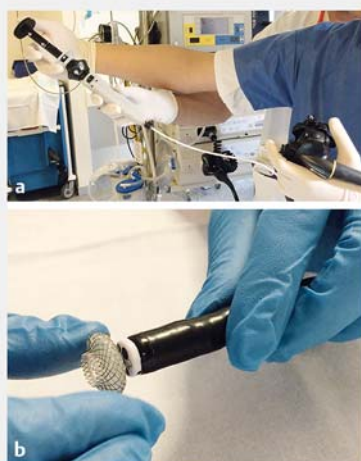

► **Fig. 1** Photographs showing: **a** the device protruding about 30 cm above the working channel of a therapeutic endoscope, meaning it takes two people to operate it; **b** the lumen-apposing metal stent being drawn into the working channel of the therapeutic endoscope.

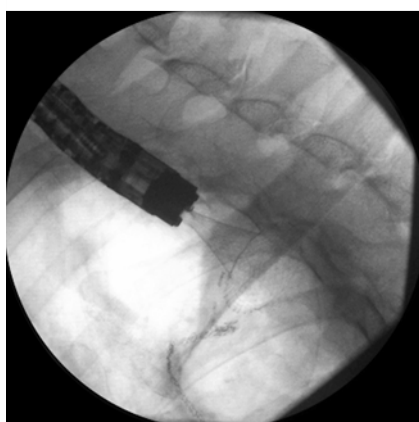

► **Fig. 2** Radiographic image showing release of the distal flap of the lumen-apposing metal stent during repositioning from the working channel of a therapeutic gastroscop.

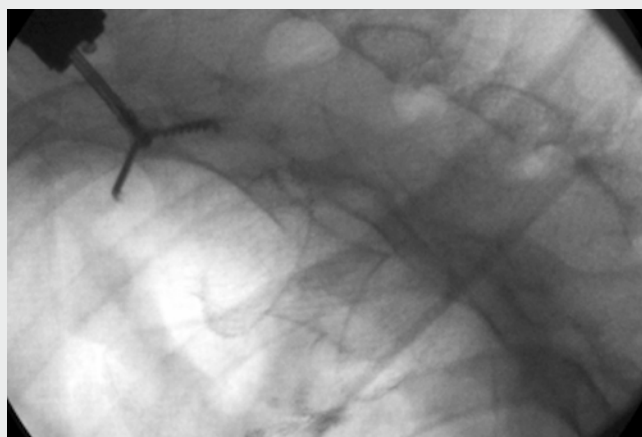

► **Video 1** This video shows placement of a lumen-apposing metal stent using a direct-vision endoscope and a technique to reposition this type of stent after complete misplacement.

Lumen-apposing metal stents (LAMs) are increasingly being used in our day-to-day practice. Endoscopists are beginning to gain experience not only in their placement but also in the errors or complications that can occur during their release, which may result in failure of the procedure or the need to use a new stent, with a consequent increase in the costs of the procedure. One specific case is complete malpositioning of a stent, meaning the complete opening of the metal without it reaching the target that is being pursued. In most cases, this forces one into having to use a new LAM or another type of stent.

While LAMs are designed to be released with an echoendoscope, there are some situations in which we need to release the stent under direct frontal view, for example in benign esophageal strictures [1,2]. However, the problem we find is that the device is designed for use with an echoendoscope and not with a therapeutic endoscope [3] (► **Fig. 1 a**).

► **Video 1** shows two small tricks to help in these situations. The first case shows step by step how to place and release a LAM with a therapeutic endoscope. The second case shows how a LAM can be reused after it has been misplaced, using the working channel to collapse the stent (► **Fig. 1 b**), thereby allowing reuse of the LAM (► **Fig. 2**) and avoiding an increase in the costs of the procedure.

Our video is based on benign esophageal stricture, but may be useful in many other indications where LAMs are used, such as complicated pancreatitis with walled-off pancreatic necrosis (WON) [4]. We therefore believe that this video can help colleagues who find themselves in similar situations to those described.

Endoscopy_UCTN_Code_CPL_1AH_2AD

Competing interests

None

The authors

Ramon Sanchez-Ocana¹, Marcos Jimenez-Palacios², Ana Carbajo-Lopez¹, Irene Penas-Herrero³, Paula Gil-Simon¹, Carlos de la Serna-Higuera¹, Manuel Perez-Miranda¹

- 1 Gastroenterology and Endoscopy Unit, Hospital Universitario Rio Hortega, Valladolid, Spain
- 2 Gastroenterology and Endoscopy Unit, Complejo Asistencial de Leon, Leon, Spain
- 3 Gastroenterology and Endoscopy Unit, Hospital General Rio Carrion, Palencia, Spain

Corresponding author

Ramon Sanchez-Ocana, MD
C/Dulzaina s/n, 47014, Valladolid, Spain
Fax: +34-983-420414
ramonsocana@gmail.com

References

- [1] Yang D, Nieto JM, Sidiqqi A et al. Lumen-apposing covered self-expandable metal stents for short benign gastrointestinal strictures: a multicenter study. *Endoscopy* 2017; 49: 327–333
- [2] Irani S, Jalaj S, Ross A et al. Use of a lumen-apposing metal stent to treat GI strictures (with videos). *Gastrointest Endosc* 2017; 85: 1285–1289
- [3] Majumder S, Buttar NS, Gostout C et al. Lumen-apposing covered self-expanding metal stents for management of benign gastrointestinal strictures. *Endosc Int Open* 2016; 04: E96–E101
- [4] Kumta NA, Doshi R, Reinoso PJJr. et al. Retrieval and reuse of a dislodged lumen-apposing metal stent during endoscopic necrosectomy for pancreatic necrosis. *Gastrointest Endosc* 2016; 84: 364

Bibliography

DOI <https://doi.org/10.1055/a-0915-1490>
Published online: 4.6.2019
Endoscopy 2019; 51: E333–E334
© Georg Thieme Verlag KG
Stuttgart · New York
ISSN 0013-726X

ENDOSCOPY E-VIDEOS

<https://eref.thieme.de/e-videos>



Endoscopy E-Videos is a free access online section, reporting on interesting cases and new techniques in gastroenterological endoscopy. All papers include a high quality video and all contributions are freely accessible online.

This section has its own submission website at
<https://mc.manuscriptcentral.com/e-videos>