

Duodenal endoscopic submucosal dissection with a retracted needle knife ▶

OPEN
ACCESS

Endoscopic submucosal dissection (ESD) of the duodenum is technically challenging, with a high risk of intraoperative perforation and delayed adverse events [1]. Valuable methods, such as the water pressure [2] and traction-assisted methods [3] have been reported. The DualKnife retracts with 0.1 mm left outside the sheath (▶ Fig. 1). This feature is useful for marking and hemostasis [4]. There is a risk of perforation when the submucosal layer is dissected using a knife facing the muscle layer. We report that safe and effective dissection was possible with the retracted DualKnife and traction assistance.

A 71-year-old man presented with a 20-mm type 0-IIc duodenal adenocarcinoma in the second portion of the duodenum (▶ Fig. 2). ESD was performed using a therapeutic endoscope (GIF-H290T; Olympus, Tokyo, Japan) and 1.5-mm DualKnife J (KD-655L; Olympus) under general anesthesia (▶ Video. 1). A short, small-caliber-tip transparent hood (DH-28GR; Fujifilm, Tokyo, Japan) was used.

Mucosal incision was made using the underwater and conventional methods. Dissection was performed underwater, with the water pressure method as appropriate. After the full-circumference incision and flap were made, traction toward the opposite side was created with a multi-loop traction device (Boston Scientific, Marlborough, Massachusetts, United States). When the knife faced the muscle layer or the scope was unstable, the submucosa was dissected with a retracted knife (▶ Fig. 3). The submucosa can be effectively dissected with a light touch of the retracted knife under proper traction. The risk of intraoperative perforation is reduced because the knife does not penetrate the muscle layer. However, there is a risk of muscle layer coagulation if the knife is pressed hard against the submucosa. En bloc resection was achieved without perforation (▶ Fig. 4), and the ulcer was closed entirely with clips to prevent delayed perforation. We demonstrated a safe duodenal ESD with a retracted needle knife.



▶ Fig. 1 Comparison of the tip of the DualKnife J in extended and retracted conditions. When the tip of the knife is retracted, 0.1 mm of the tip remains outside the sheath (arrow).

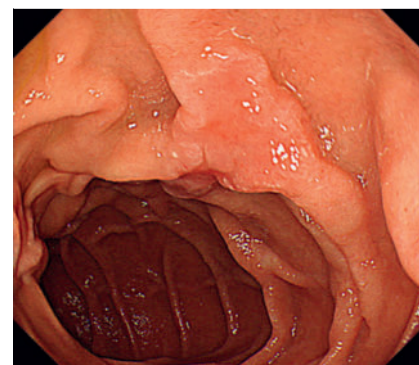

▶ Fig. 2 White light image of the lesion. A 20-mm type 0-IIc duodenal cancer was located at the second portion of the duodenum. The pathological analysis confirmed well-differentiated tubular adenocarcinoma, pTis, Ly0, V0, HM0, VM0.

VIDEO

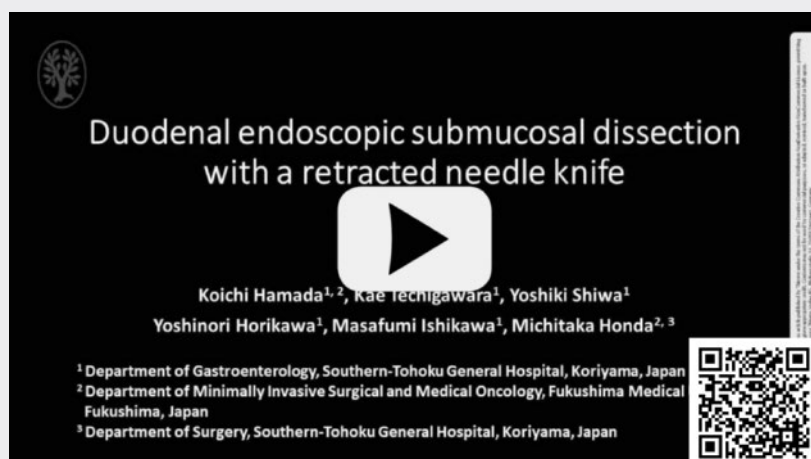

▶ Video 1 Duodenal endoscopic submucosal dissection with a retracted needle knife.

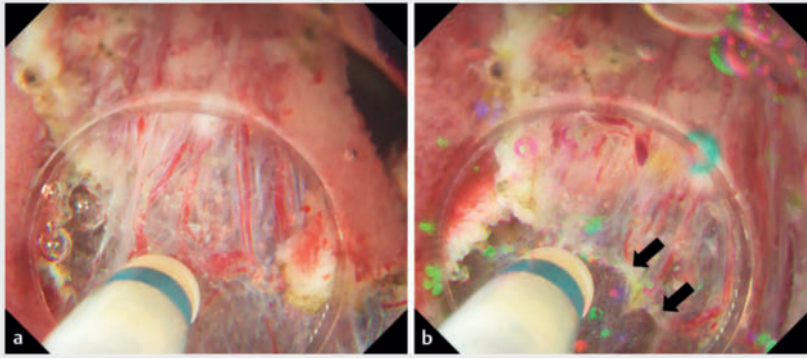

► **Fig. 3** A single coagulation with a retracted knife is sufficient to dissect. **a** The retracted knife is set in the field of view facing the muscle layer. **b** After each coagulation with the retracted knife, adequate submucosal dissection is performed (arrows) without muscle layer damage.

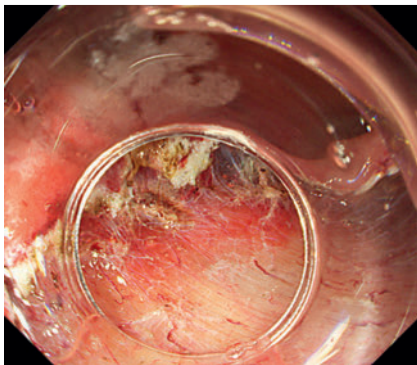

► **Fig. 4** En bloc resection is achieved without perforation.

Corresponding author

Dr. Koichi Hamada, MD

Southern Tohoku Research Institute for Neuroscience Southern Tohoku General Hospital, Gastroenterology, 7-115, Yatsuyamada, 963-8563 Koriyama, Japan
koichi.hamada@mt.strins.or.jp

Acknowledgement

We thank Editage (www.editage.com) for the English language editing and Publication Support.

Conflict of Interest

The authors declare that they have no conflict of interest.

The authors

Koichi Hamada^{1,2}, **Kae Techigawara¹**, **Yoshiki Shiwa¹**, **Yoshinori Horikawa¹**, **Masafumi Ishikawa¹**, **Michitaka Honda^{2,3}**

- 1 Gastroenterology, Southern Tohoku Research Institute for Neuroscience Southern Tohoku General Hospital, Koriyama, Japan
- 2 Minimally Invasive Surgical and Medical Oncology, Fukushima Medical University, Fukushima, Japan
- 3 Surgery, Southern Tohoku Research Institute for Neuroscience Southern Tohoku General Hospital, Koriyama, Japan

References

- [1] Kato M, Takeuchi Y, Hoteya S et al. Outcomes of endoscopic resection for superficial duodenal tumors: 10 years' experience in 18 Japanese high volume centers. *Endoscopy* 2022; 54: 1–2 doi:10.1055/a-1640-323634496422
- [2] Kato M, Takatori Y, Sasaki M et al. Water pressure method for duodenal endoscopic submucosal dissection (with video). *Gastrointest Endosc* 2021; 93: 942–949
- [3] Tashima T, Jinushi R, Ishii N et al. Effectiveness of clip-and-thread traction-assisted duodenal endoscopic submucosal dissection: a propensity score-matched study (with video). *Gastrointest Endosc* 2022; 95: 918–928
- [4] Yahagi N, Uraoka T, Ida Y et al. Endoscopic submucosal dissection using the Flex and the Dual knives. *Tech Gastrointest Endosc* 2011; 13: 74–78

Bibliography

Endosc Int Open 2023; 11: E712–E713

DOI 10.1055/a-2109-8009

ISSN 2364-3722

© 2023. The Author(s).

This is an open access article published by Thieme under the terms of the Creative Commons Attribution-NonDerivative-NonCommercial License, permitting copying and reproduction so long as the original work is given appropriate credit. Contents may not be used for commercial purposes, or adapted, remixed, transformed or built upon. (<https://creativecommons.org/licenses/by-nc-nd/4.0/>)

Georg Thieme Verlag KG, Rüdigerstraße 14, 70469 Stuttgart, Germany

