

End-organ ischemia as an unforeseen complication of endoscopic-ultrasound-guided celiac plexus neurolysis¹



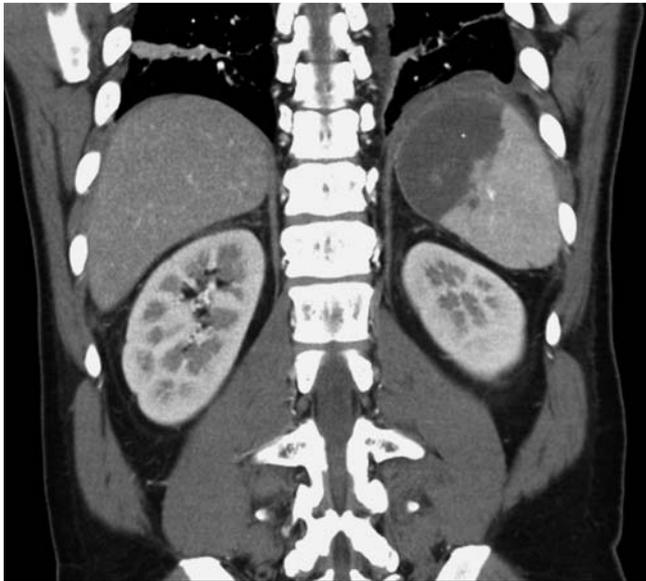

Fig. 1 CT scan of the abdomen on post-operative day 4 demonstrating extensive splenic infarction.

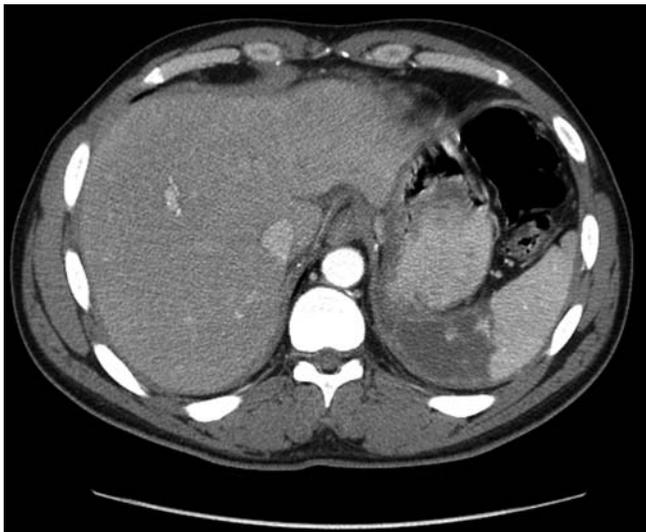

Fig. 2 CT scan of the abdomen on post-operative day 4 (POD 4) with extensive necrosis of the head and body of the pancreas.



Fig. 3 Images taken during upper endoscopy on POD 6, revealing necrosis of the antrum of the stomach.

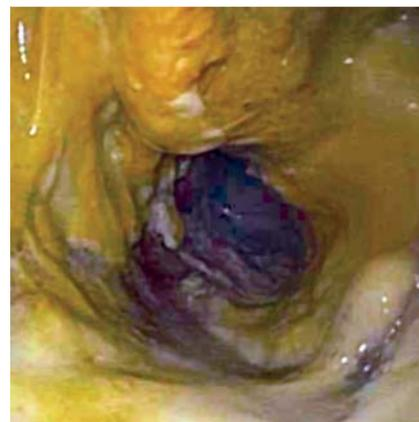

Fig. 4 Images taken during upper endoscopy on POD 32, revealing diffusely exudative stomach mucosa and ongoing ischemia.



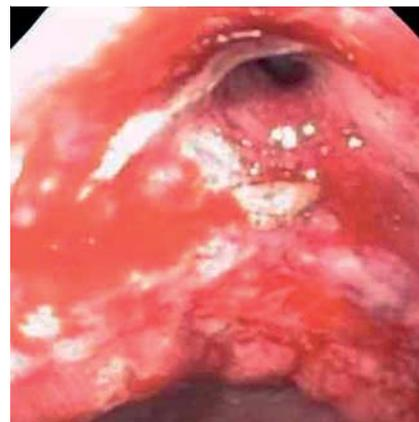

Fig. 5 Images taken during upper endoscopy on POD 61, revealing diffuse antral erythema and ulceration, as well as pyloric stenosis.

Celiac plexus neurolysis (CPN) has been used to treat pancreatic cancer pain for decades. Endoscopic ultrasound (EUS) has improved the safety of CPN, and has allowed its increased use for chronic pancreatitis pain relief [1]. We present a patient who developed end-organ ischemia following EUS-guided CPN, and believe this is the first report of this type of side effect stemming from this procedure.

The patient is a 44-year-old man with a history of chronic alcohol-related pancreatitis. He suffered from debilitating pain for several years before being offered CPN. The procedure was performed under direct EUS visualization with linear array endosonography used to obtain sagittal views of the celiac trunk. Aspiration test was performed with no blood return, and then 20 mL 0.25% bupivacaine and 20 mL dehydrated 98% ethanol were injected. Postoperatively, the patient awoke with severe abdominal pain. Imaging revealed mild pancreatic inflammation and splenic

infarction (▶ Fig. 1). Abdominal CT on postoperative day 4 revealed pancreatic necrosis (▶ Fig. 2). Esophagogastroduodenoscopy on postoperative day 6 showed extensive gastric necrosis (▶ Fig. 3). The patient continued to suffer from gastric

¹ This case was presented in poster format at the American College of Physicians New Hampshire Chapter Scientific Meeting, October 2008.

ischemia (● Fig. 4), and eventually developed pyloric stenosis and gastric outlet obstruction (● Fig. 5). He subsequently underwent subtotal gastrectomy with a Roux-en-Y gastrojejunostomy, and was finally discharged 94 days following CPN. To our knowledge, this is the first report of end-organ infarction in the distribution of the celiac artery following CPN. One meta-analysis found that the most common adverse effects of CPN are local pain, transient diarrhea, and hypotension [2]. Severe adverse effects are uncommon (2%) and include paralysis, paresthesias, prolonged diarrhea, renal puncture, and pneumothorax [2]. In this case, infarction of the spleen, pancreas, and gastric antrum suggest that an ischemic injury occurred during the procedure. We postulate that diffusion of ethanol into the celiac artery and subsequent arterial vasospasm resulted in the injury pattern. Ethanol at non-toxic concentrations has been shown to result in vasoconstriction severe enough to cause vascular and smooth muscle cell

death [3]. Paraplegia, a rare but well-established adverse side effect of CPN, is thought to be secondary to diffusion of the neuroablative alcohol into the arteries supplying the spinal cord [3–5]. We postulate that a similar mechanism of injury occurred in this case and resulted in this heretofore unreported adverse event.

Endoscopy_UCTN_Code_CPL_1AL_2AC

H. M. Ahmed, S. E. Friedman,

H. F. Henriques, B. S. Berk

Dartmouth Hitchcock Medical Center,
Lebanon, New Hampshire, USA

References

- 1 *Michaels AJ, Draganov PV.* Endoscopic ultrasoundography guided celiac plexus neurolysis and celiac plexus block in the management of pain due to pancreatic cancer and chronic pancreatitis. *World J Gastroenterol* 2007; 13: 3575–3580
- 2 *Eisenberg E, Carr DB, Chalmers TC.* Neurolytic celiac plexus block for treatment of cancer pain: a meta-analysis. *Anesth Analg* 1995; 80: 290–295
- 3 *Yang Z, Wang J, Zheng T et al.* Importance of extracellular Ca^{2+} and intracellular Ca^{2+} release in ethanol-induced contraction of cerebral arterial smooth muscle. *Alcohol* 2001; 24: 145–153
- 4 *Brown DL, Rorie DK.* Altered reactivity of isolated segmental lumbar arteries of dogs following exposure to ethanol and phenol. *Pain* 1995; 60: 233–236
- 5 *Johnson ME, Sill JC, Brown DL et al.* The effect of the neurolytic agent ethanol on cytoplasmic calcium in arterial smooth muscle and endothelium. *Reg Anesth* 1996; 21: 6–13

Bibliography

DOI 10.1055/s-0029-1214937

Endoscopy 2009; 41: E218–E219

© Georg Thieme Verlag KG Stuttgart · New York ·
ISSN 0013-726X

Corresponding author

S. Friedman, MD

Dartmouth Hitchcock Medical Center
Hinman Box 7500
Lebanon, NH 03766
USA

Scott.Friedman@Hitchcock.org