

## Polypectomy of a colonic muco-submucosal elongated polyp

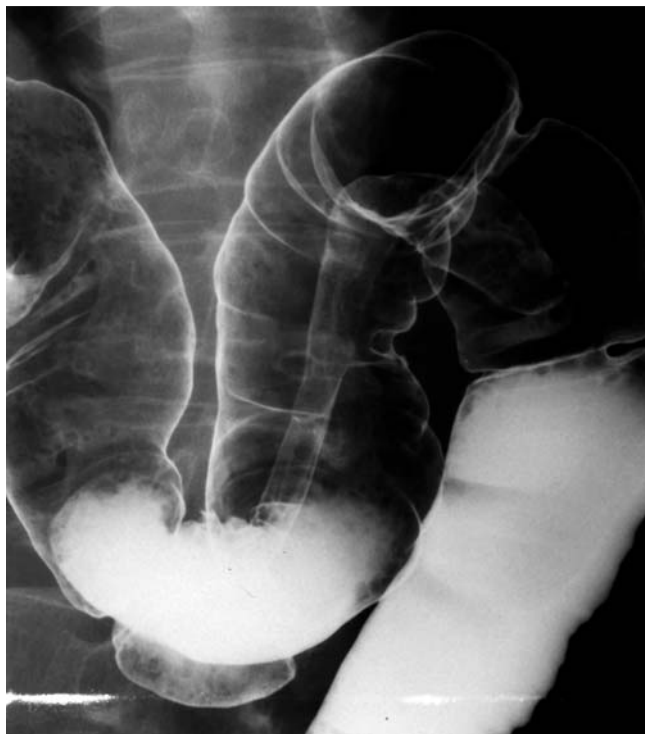

**Fig. 1** Barium enema showing a curiously elongated polypoid lesion in the transverse colon.

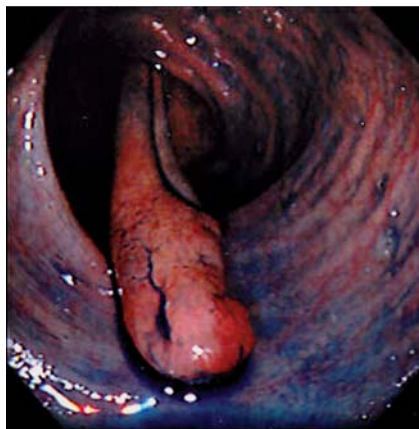

**Fig. 3** Colonoscopy after spraying with indigo carmine dye showing the reddish head of the elongated polyp in the transverse colon.

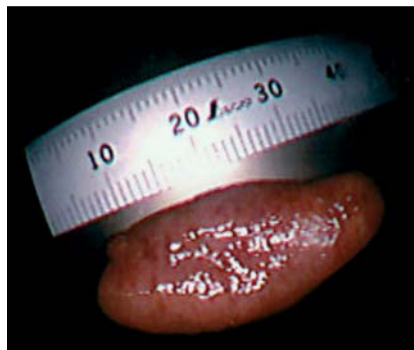

**Fig. 4** The 4-cm long resected specimen was covered by wrinkled, normal mucosa.

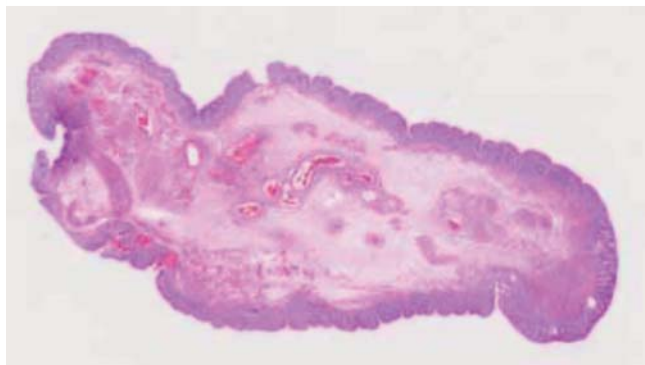

**Fig. 5** Histopathological view showing the polyp covered by normal mucosa and a dense submucosal layer with dilated vascular and lymphatic elements.

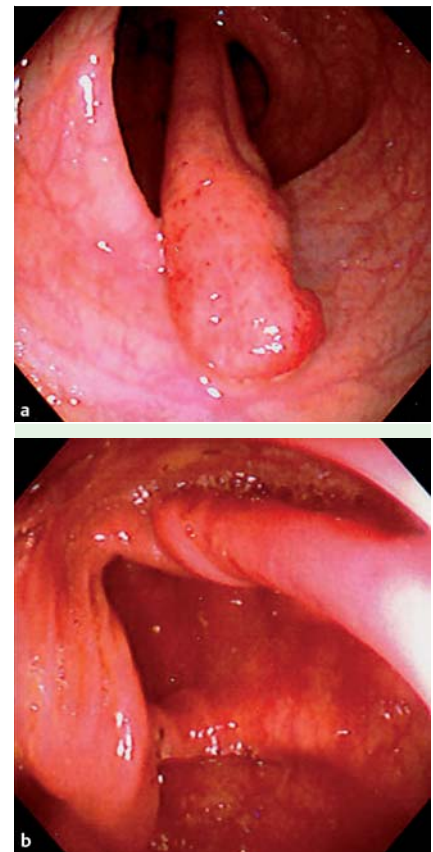

**Fig. 2** Colonoscopy showing the elongated polyp in the transverse colon: (a) the long head; and (b) the elongated stalk.

A 66-year-old man was referred to our department for screening colonoscopy. He had no gastrointestinal symptoms. Barium enema revealed a curiously elongated polypoid lesion, 12 cm in length, in the transverse colon (● Fig. 1).

Colonoscopy showed an elongated polyp in the transverse colon with a 4-cm long head (● Fig. 2a) and an 8-cm long stalk (● Fig. 2b).

As the reddish head of the lesion was clearly visualized after spraying with indigo carmine (● Fig. 3), endoscopic polypectomy was carried out.

The resected specimen was covered by wrinkled, normal mucosa, and was 4 cm in length (● Fig. 4).

Histopathological examination revealed edematous submucosa covered by normal mucosa. The dense submucosal layer contained dilated vascular and lymphatic elements (● Fig. 5).

A diagnosis of the so-called colonic muco-submucosal elongated polyp was made. Matake et al. [1] proposed the term “colonic muco-submucosal elongated polyp” for colonic polyps characterized by non-neoplastic submucosal tissue covered by normal mucosa. These polyps have extremely long stalks [1–5]. The pathogenesis of colonic muco-submucosal elongated polyps has been the subject of speculation. Since they are characterized by the presence of edematous, loose connective tissue within the submucosal layer, they may be submucosal elevations that have become elongated due to mechanical irritation resulting from the continuous intestinal peristalsis.

Endoscopy\_UCTN\_Code\_CCL\_1AD\_2AC

**K. Kume<sup>1</sup>, H. Sakata<sup>2</sup>, I. Yoshikawa<sup>1</sup>, T. Watanabe<sup>1</sup>, M. Harada<sup>1</sup>**

<sup>1</sup> Third Department of Internal Medicine, School of Medicine, University of Occupational and Environmental Health, Japan, Kitakyusyu, Japan

<sup>2</sup> Sakata Clinic, Kitakyusyu, Japan

## References

- 1 Matake H, Seo M, Oh K et al. Long pedunculated colonic polyp composed of mucosa and submucosa. Report of four cases. A proposal of colonic mucosubmucosal elongated polyp (CMSEP) [in Japanese with English abstract]. *Stomach Intest* 1994; 29: 1330–1334
- 2 Matake H, Matsui T, Yao T et al. Long pedunculated colonic polyp composed of mucosa and submucosa; proposal of a new entity, colonic muco-submucosal elongated polyp. *Dis Colon Rectum* 1998; 41: 1557–1561
- 3 Hoshika K, Iida M, Matsumoto T et al. Elongated non-neoplastic colonic polyp: endoscopic features. *Gastrointest Endosc* 1998; 47: 413–416

4 Yamamoto T, Ishi T, Kawakami T et al. Colonic muco-submucosal elongated polyp. *Gastrointest Endosc* 2004; 59: 868

5 Takahashi M, Kubokawa M, Tanaka Y et al. Endoscopic ultrasonography features of colonic muco-submucosal elongated polyp. *Endoscopy* 2002; 34: 515

## Bibliography

DOI 10.1055/s-0029-1215203

*Endoscopy* 2009; 41: E265–E266

© Georg Thieme Verlag KG Stuttgart · New York · ISSN 0013-726X

## Corresponding author

**K. Kume, MD, PhD**

Third Department of Internal Medicine  
University of Occupational and Environmental Health, Japan  
School of Medicine  
1-1 Iseigaoka  
Yahatanishi-ku  
Kitakyusyu 807-8555  
Japan  
Fax: +81-93-6920107  
k-kume@med.uoeh-u.ac.jp