

Perianal Pain as a Presentation of Lumbosacral Neurofibroma: A Case Report

Mehdi Moghaddasi¹ Mahboubeh Aghaii¹ Mansoureh Mamarabadi¹

¹ Department of Neurology, Rasool Akram Hospital, Tehran University of Medical Sciences, Tehran, Iran

Address for correspondence Mehdi Moghaddasi, Associate Professor of Neurology, Department of Neurology, Tehran University of Medical Sciences, Tehran, Iran; Postal code: 1445613131 (e-mail: moghaddasim@hotmail.com).

J Neurol Surg Rep 2014;75:e191–e193.

Abstract

Rectal and perianal pain is a common problem. Most people have experienced it at least once in their lifetime. It usually manifests as mild discomfort, but sometimes the pain can be so severe that it is incapacitating. A 59-year-old woman admitted with a 2-year history of paroxysmal perianal pain underwent a full work-up including proctoscopy, sigmoidoscopy, full colonoscopy, and barium enema that were unremarkable. Lumbosacral magnetic resonance imaging with and without gadolinium showed an intradural-extramedullary lesion at the level of L5. The pathologic diagnosis was a neurofibroma. She underwent surgery, and after a few weeks she felt well and medication was no longer needed for her paroxysmal pain. Although one should consider the usual causes of colorectal pain such as hemorrhoids, anal fissure, proctalgia fugax, and chronic perianal pain syndrome, we should keep in mind that some referral pain may mimic local pathologies and should be evaluated properly.

Keywords

- ▶ perianal pain
- ▶ referral pain
- ▶ neurofibroma
- ▶ proctalgia

Introduction

Rectal and perianal pain is common.¹ It is usually perceived as mild discomfort, but sometimes it is incapacitating. It may be due to hemorrhoids, anal fissure, proctalgia fugax, or chronic perianal pain syndrome, and less commonly to cancers, proctitis, rectal prolapse, and inflammatory bowel diseases.² The diagnosis is based on history, physical examination, and ancillary work-up. The pain of proctalgia fugax is sudden and intense, usually lasting less than a minute. But in rare cases, the spasms can continue for an hour. The pain is described as sharp, stabbing, or cramp-like occurring at the anal opening. It may awaken the person during sleep. The attacks occur in clusters, appearing daily for a while and then disappearing for weeks or months.³ Pain related to the levator ani syndrome is a constant or frequently occurring dull pain that is felt higher up inside the rectal passage. Ancillary tests are performed according to the history and examination, and they may consist of a rectal examination, proctoscopy or full colonoscopy, and in some instances a barium enema.

Case Report

A 59-year-old woman was admitted to Rasool-Akram Hospital (affiliated with the Tehran University of Medical Sciences, Tehran, Iran) with a 2-year history of paroxysmal perianal pain. Her physical examination including both rectal and pelvic examinations were normal. She underwent a full work-up including proctoscopy, sigmoidoscopy, full colonoscopy, and barium enema, all of which were unremarkable. Then she was prescribed some anxiolytics and gabapentin with the diagnosis of neuralgic pain and referred to the neurology clinic. Lumbosacral magnetic resonance imaging (MRI) was performed for an evaluation of the referred pain (→Fig. 1). The lumbosacral MRI showed an extramedullary-intradural lesion at the level of L5 with fairly uniform enhancement. She underwent surgery and after few weeks felt well. Her paroxysmal pain was gone, and she no longer needed medication for the pain (→Fig. 2). The pathologic diagnosis was neurofibroma.

received
October 26, 2012
accepted
September 1, 2013
published online
July 21, 2014

DOI <http://dx.doi.org/10.1055/s-0033-1358793>.
ISSN 2193-6358.

© 2014 Georg Thieme Verlag KG
Stuttgart · New York

License terms



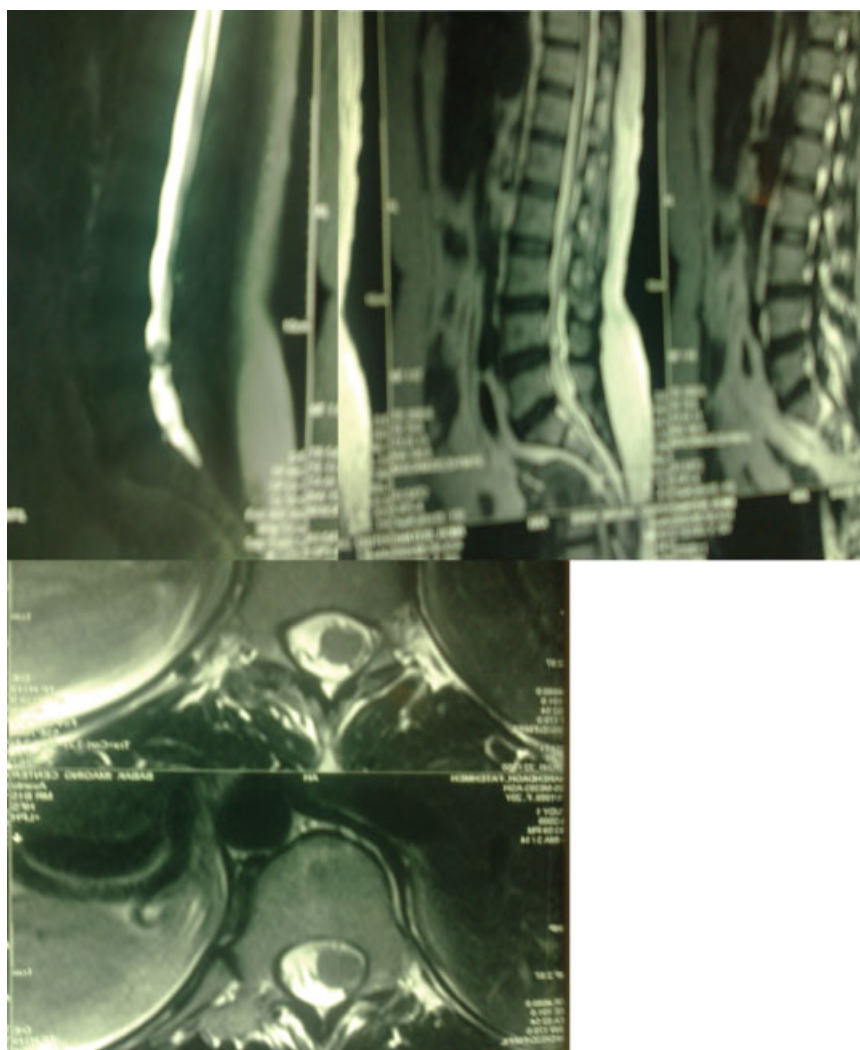

Fig. 1 Myelogram, sagittal, and axial T2 of lumbosacral magnetic resonance imaging show an extramedullary lesion.

Conclusions

Although one should consider the usual causes of colorectal pain such as hemorrhoids, anal fissure, anal herpes, ulcerative proctitis, perianal hematoma, perianal or ischiorectal abscess, pilonidal sinus, perianal warts, anal carcinoma, proctalgia fugax, and chronic perianal pain syndrome,⁴ we should keep in mind that some referred pain may mimic local pathologies and should be evaluated properly. Nerve sheath tumors are either benign or malignant. The benign variants are schwannoma (neurilemoma) and neurofibroma. Neurofibromas are fibroblastic neoplasms of peripheral nerves that are benign tumors.⁵ They account for ~ 16 to 30% of all spinal tumors and 13.7% of spinal tumors of nerve sheath origin.⁶ Neurofibromas and schwannomas are the most common spinal tumors that are evenly distributed along the spinal canal. The thoracic spine is the most common site for neurofibroma. Cervical and lumbosacral regions are other sites of this tumor. About 1 to 55% of spinal neurofibromas are located in the sacral region.^{7,8} Multiple and plexiform neurofibromas are associated with von Recklinghausen disease (neurofibromatosis type 1 [NF1]). Neurofibromas are rarely solitary and nonen-

capsulated. Cutaneous solitary neurofibroma may be a typical and exclusive lesion of NF1, although ~ 90% of central and peripheral neurofibromas may be solitary and unrelated to systemic NF.^{5,9,10} The imaging characteristics of neurofibromas depend on their fibrous and myxoid tissues. Of nerve sheath origin, they occur as a fusiform enlargement of the nerve, and neural fibers are dispersed within the lesion. Neurofibromas are slow growing and noninvasive, and their elastic consistency permits them to be shaped by adjacent bone structures; the bone reacts by remodeling around the lesions. They rarely calcify and frequently have a bibeled “dumbbell” appearance. On MRI, neurofibromas are isointense with muscle on T1-weighted images and show a hyper-signal on T2-weighted images. They may be heterogeneous.¹¹ The most common signs and symptoms are due to compression of the affected nerve root. The primary treatment for neurofibromas is surgical resection. The neurologic outcome is related to the tumor bulk and whether or not the adjacent nerve root can be spared.¹² Malignant degeneration to neurofibrosarcoma occurs in 4 to 11% of patients with neurofibromatosis.¹³ Teichmann et al reported a case of solitary

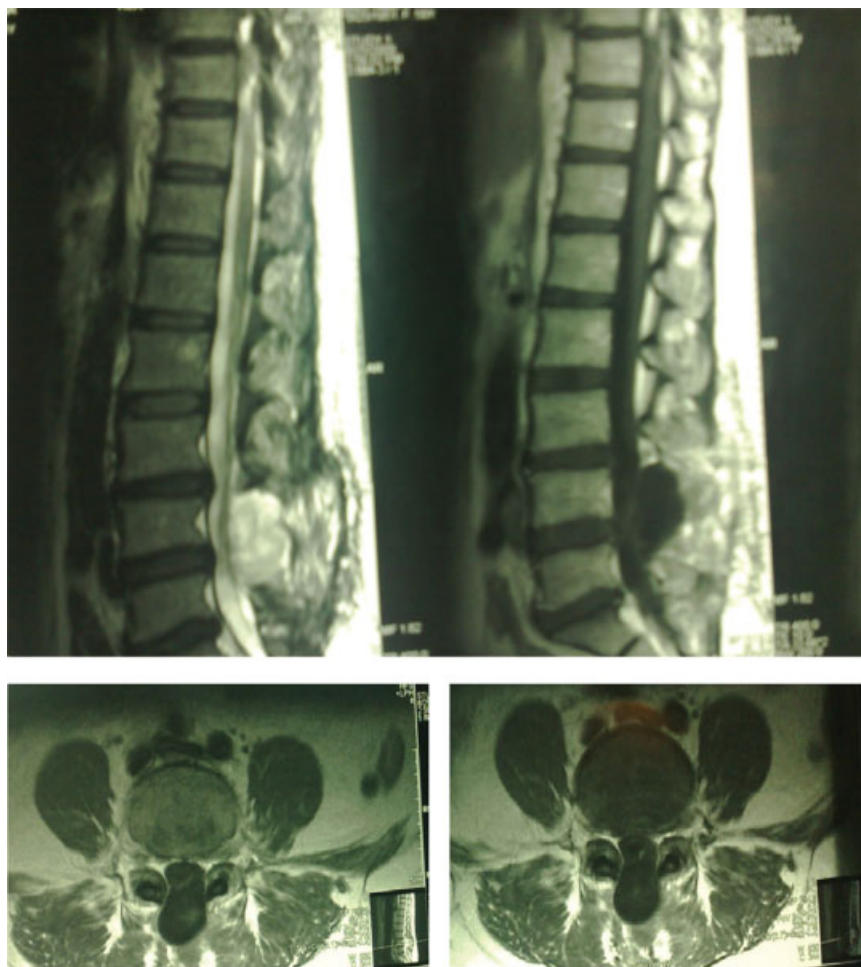

Fig. 2 Postoperative lumbosacral magnetic resonance imaging shows removal of the lesion with meningocele formation.

neurofibroma of the lumbosacral plexus causing pain and leg paresis.¹⁴ Daniel and his colleagues reported a young woman with low back pain and a left S1 nerve root mass enlarging the neural foramen and extending extradurally into the presacral soft tissues with a final diagnosis of neurofibroma.¹⁵

Disclaimer

The authors have no conflicts of interest to disclose.

References

- Wesselmann U, Burnett AL, Heinberg LJ. The urogenital and rectal pain syndromes. *Pain* 1997;73(3):269–294
- Kornel EE, Vlahakos D. Intraspinal schwannoma presenting solely with rectal pain. *Neurosurgery* 1988;22(2):417–419
- Haraguchi M, Kinoshita H, Koori M, et al. Multiple rectal carcinoids with diffuse ganglioneuromatosis. *World J Surg Oncol* 2007;5:19
- Daniel WJ. Anorectal pain, bleeding and lumps. *Aust Fam Physician* 2010;39(6):376–381
- Harkin JC, Reed RJ. *Tumors of the Peripheral Nervous System*. Washington, DC: Armed Forces Institute of Pathology; 1969: 51–97
- Seppälä MT, Haltia MJ, Sankila RJ, Jääskeläinen JE, Heiskanen O. Long-term outcome after removal of spinal neurofibroma. *J Neurosurg* 1995;82(4):572–577
- Benerji AK. Epidemiology of CNS tumors 1974–1978. In: *Proceedings of the National Seminar on Neurooncology*. Bangalore, India: National Institute of Mental Health and Neurosciences; 1981: 111–143
- Rao SB. Spinal neurinoma. A study of 80 operated cases. *Neurol India* 1975;23(1):1–12
- Das Gupta TK, Brasfield RD, Strong EW, Hajdu SI. Benign solitary schwannomas (neurilemmomas). *Cancer* 1969;24(2):355–366
- Sanguinetti C, Specchia N, Gigante A, de Palma L, Greco F. Clinical and pathological aspects of solitary spinal neurofibroma. *J Bone Joint Surg Br* 1993;75(1):141–147
- Breidahl WH, Khangure MS. MRI of lumbar and sacral plexus nerve sheath tumours. *Australas Radiol* 1991;35(2):140–144
- Feldenzer JA, McGauley JL, McGillicuddy JE. Sacral and presacral tumors: problems in diagnosis and management. *Neurosurgery* 1989;25(6):884–891
- Zimmerman RA, Bilaniuk LT. Imaging of tumors of the spinal canal and cord. *Radiol Clin North Am* 1988;26(5):965–1007
- Argyarakis A, Teichmann A, Kuhn W. Solitary neurofibroma of the lumbosacral plexus. *J Neurol Neurosurg Psychiatry* 1985;48(8): 844–846
- Barboriak DP, Rivitz SM, Chew FS. Sacral neurofibroma. *AJR Am J Roentgenol* 1992;159(3):600