

Atlanto-Occipital Synostosis in a Colombian Population Sample

J.E. Duque Parra^{1,2} J. Barco Ríos² J.F. García Aguirre^{1,2,3}

¹Laboratory of Neurophysiology, Departamento de Ciencias Básicas Biológicas, Facultad de Salud, Universidad Autónoma de Manizales, Caldas, Colombia

²Department of Basic Sciences, Programa de Medicina, Facultad de Ciencias para la Salud, Universidad de Caldas, Manizales, Caldas, Colombia

³Programa de Medicina, Universidad de Manizales, Manizales, Caldas, Colombia

Address for correspondence J.F. García Aguirre, MD, Universidad de Manizales, Street 18 9-03, 170017, Manizales, Caldas, Colombia (e-mail: jofe16@gmail.com).

J Morphol Sci 2018;35:28–30.

Abstract

Introduction The Cervico-capital rotation process involves important joints with respect to the neurological field. Among these joints, the atlanto-occipital joint accounts for 40% of the total rotation process and its anatomical changes may affect the joint, i.e when the synostosis of both bones occurs. This anomaly has a reported incidence in the world population of 0.14% to 0.75%. To determine whether this incidence range also corresponds to the Colombian population, atlanto-occipital fusion in Colombian patients was studied.

Materials and Methods The presence of atlanto-occipital fusion was assessed in a random sample of 105 skulls of a Colombian population. Morphometric features were evaluated by using a Vernier caliper.

Results Out of the total sample two cases of atlanto-occipital fusion were identified. One of them exhibited a bilateral fusion between the anterior arch of the foramen magnum and the lateral masses of the atlas; the other one exhibited a left hemi-synostosis that compromises the anterior arch foramen magnum and left lateral mass of atlas. The overall frequency of occurrence was 1.9%.

Conclusion A greater incidence of atlanto-occipital fusion was found in contrast to the range of world incidence reported in the literature.

Keywords

- occipital bone
- atlas
- atlanto-occipital
- synostosis

Introduction

Knowledge of cranio-vertebral abnormalities and their morphology is important for clinoradiological studies. This leads to clinical assessments with more accurate diagnoses, as in those cases where synostosis is present, i.e the atlanto-occipital fusion that affects the mentioned joint and that is formed by the junction between the lateral mass superior articular facet of the atlas and the corresponding occipital condyle. The atlanto-occipital membrane joins these two bones.¹ The atlanto-occipital joint is a synovial joint with a loose and thin articular capsule. Atlanto-occipital synostosis

is defined as a congenital fusion of the atlas to an occipital base.^{2,3} This anomaly was first described by Rokitansky in 1884, and since then, several terminologies such as synostosis, occipitalization of Atlas, fusion of atlanto-occipital or ankylosis of atlanto-occipital fusion have been used.²

Cervico-capital rotation process involves important joints with respect to the neurological field. Among these joints, the atlanto-occipital joint accounts for 40% of the total rotation process,⁴ and anatomical changes may affect the joint i.e when synostosis of both bones occurs. This anomaly has a 0.14% to 0.75% of reported incidence in world population.² Different

received
January 18, 2017
accepted
February 7, 2018

DOI <https://doi.org/10.1055/s-0038-1660486>
ISSN 2177-0298.

Copyright © 2018 by Thieme Revinter Publicações Ltda, Rio de Janeiro, Brazil

License terms



varieties of this anomaly have been described. These include complete or incomplete types, complete synostosis being the most common.⁵ Synostosis may be associated with other skeletal malformations, such as spina bifida of atlas, occipital vertebra, basilar invagination, Klippel-Feil syndrome, Arnold-Chiari malformation and cervical stenosis.⁶

Knowledge of atlanto-occipital synostosis is important from the clinical point of view due to the vertebral artery position and the first spinal nerve (C1). Vertebral artery compression may cause a cerebral blood flow (CBF) decrease and C1 compression can cause neurological symptoms as well.⁷ Different clinical manifestations of this synostosis have been described, namely cephalgia, cervical pain, abnormal neck position anomalies, decreased range of movement, dizziness, dysphagia and dysarthria.⁸

Materials and Methods

This was an observational and cross-sectional study with a descriptive coverage. Quantitative and qualitative information was collected. 105 adult skulls without reported injury of the occipital region were randomly selected. These skulls belonged to the Departments of Anatomy of Caldas, Manizales and Autonoma universities. The presence of synostosis between the occipital bone and C1 was assessed. There was no distinction between ethnicity or sex. Among exclusion criteria were those skulls with presence of trauma or gross malformations in the cervico-occipital region. Synostosis was assessed between the occipital bone and the C1. A Vernier caliper and a camera were used for morphometric descriptions.

Results

Out of 105 skulls studied, 1.9% showed synostosis between the lower portion of the occipital bone and the C1. One of skulls had complete synostosis and another one hemisinostosis, as follows.

Skull 1 exhibited a hemisinostosis between the occipital bone and the first cervical vertebra (C1), characterized by complete fusion on the right side and incomplete fusion on the left side (►Figs. 1 and 2). This region did not exhibit posterior condyloid foramina (►Fig. 2). This suggests the presence of synostosis in corresponding ducts of the emissary veins within the sigmoid sinus. On the right side, a developed channel between the lateral mass and the lateral occipital bone was observed, which makes way for the course of the right vertebral artery. Its diameter was 4.5 mm at its greatest end and 2.5 mm at its lowest end. On the left side, a lateral mass fusion of the vertebrae C1 with occipital bone was observed. The transverse foramen and the extra space makes way for the course of the left vertebral artery. Its diameter was 4.5 mm at its greatest end and 2 mm at its lowest end. The anterior tubercle of C1 vertebra showed no synostosis with the occipital bone. However, it was deviated from the median line of 4 mm, with reference to the pharyngeal tubercle (►Fig. 1).

Skull 2 exhibited a bilateral synostosis between the occipital bone and the first cervical vertebra (C1) (►Figs. 3



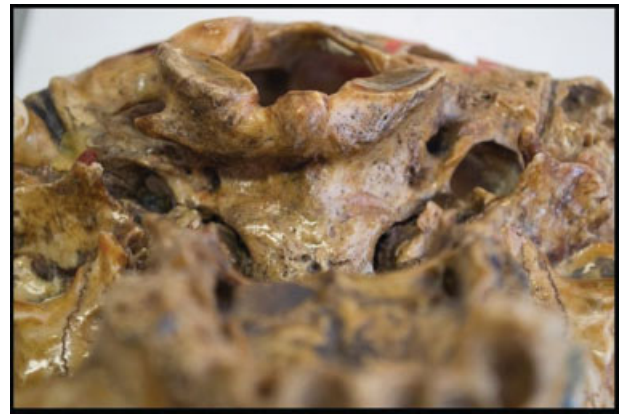

Fig. 1 (Standard basal skull with C1 and occipital synostosis. Synostosis on the right side of the lateral masses and hemisinostosis on the left side is highlighted.



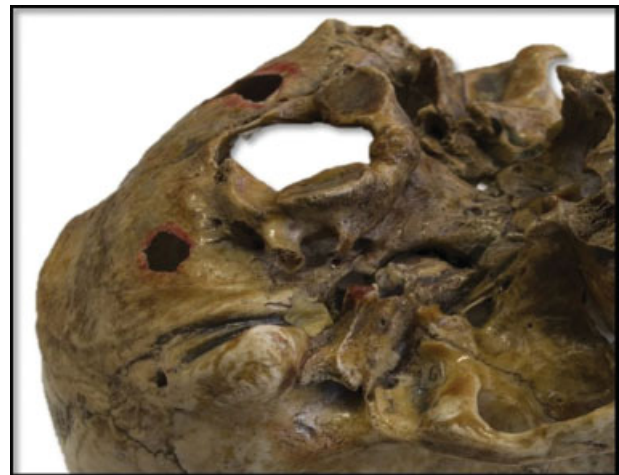

Fig. 2 Incomplete synostosis between C1 and occipital bone.

and 4). This region presented no posterior condyloid foramina, which suggests the presence of synostosis in corresponding ducts of emissary veins within sigmoid sinus, similarly to case 1. On the left side, a developed channel



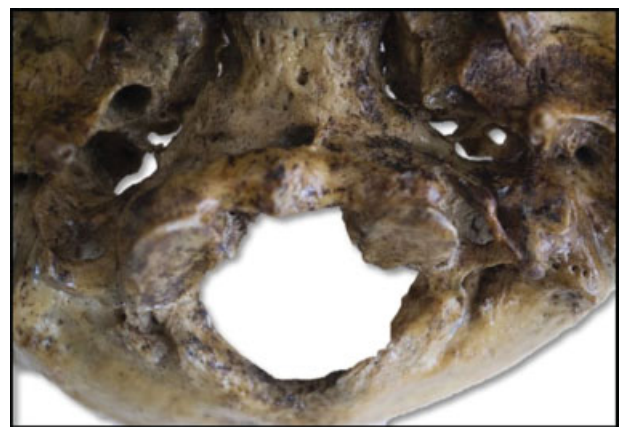

Fig. 3 Complete synostosis: in a standard basal skull, a deviation of the above process C1 to the right side is noted. Intrajugular process fused with occipital bone is also noted. This divides jugular foramen into two.



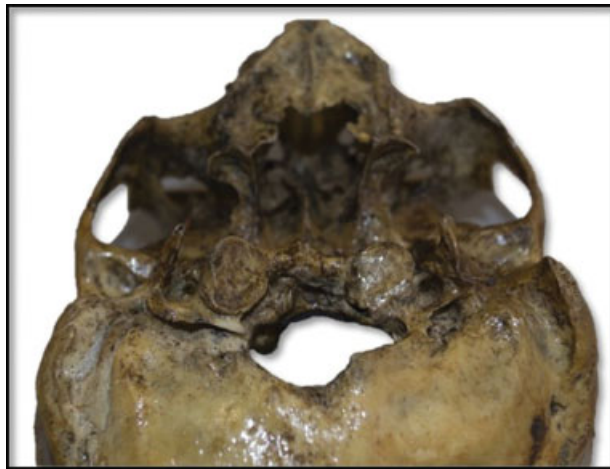

Fig. 4 Complete synostosis.

between lateral mass and occipital bone is identified which makes way for the course of the left vertebral artery. Its diameter was 6 mm at its greatest end and 5mm at its lowest end. On the right side, there was a complete fusion of the lateral mass that prevented the development of the C1 foramen transversarium. This suggests that the artery had an intracranial course from the C2 foramen transversarium. The anterior tubercle of C1 suffered no synostosis with the occipital, although it was deviated from the midline, 1.5 mm, with reference to the pharyngeal tubercle.

Discussion

The frequency of atlanto-occipital synostosis in this study was 1.9%. This is significantly higher compared with the information reported in the literature, which references values in range from 0.14 to 0.75%.⁹⁻¹¹

In the skull with hemisinostosis, the reduced diameters of the small ends of the ducts formed by the passage of the vertebral artery in its exocranial course lead to a suspected blood flow decrease due to stenosis of both arteries. This is due to the contrasting values of the diameter of the vertebral artery reported in the literature from 3.5 to 4 mm.¹² This would affect the movement of the anterior, posterior, inferior posterior, cerebellar and basilar arteries. On the other hand, the skull with atlanto-occipital bilateral synostosis shows a transverse foramen diameter within normal parameters in its left side, in contrast to the right side transverse agenesis foramen which suggests that the vertebral artery undergoes no narrowing in its course toward the inside of the skull after piercing the atlantoaxial membrane.

Atlas deviations of the anterior tubercle suggest an asymmetrical cruciate ligament, since the fovea for the odontoid process moves unilaterally. This could have generated instability on the atlantoaxial joint. The case of bilateral

synostosis in one of the skulls is related to a deep invagination of the basilar region, consistent with reports in the literature.⁶

Conclusion

In a direct morphological study in skulls of a Colombian sample, it was determined that the frequency of the atlanto-occipital synostosis is higher by 253% compared with that reported in the literature. This type of synostosis alters the occipital and spinal region morphologically and can generate variations in the course of the vertebral artery compatible with some clinical manifestations.

Acknowledgments

The authors want to thank Monica Naranjo Ruiz and Rose May Lamber Delamare, from the Translation Center of the Autonomía University of Manizales, for the translation of this article.

References

- 1 Pró EA. Anatomía clínica. Buenos Aires: Editorial Médica Panamericana; 2012:963
- 2 Mudaliar RP, Shetty S, Nanjundaiah K, Kumar J P, Kc J. An osteological study of occipitocervical synostosis: its embryological and clinical significance. *J Clin Diagn Res* 2013;7(09): 1835-1837
- 3 Vasudeva N, Choudhry R. Precondylar tubercles on the basiocciput of adult human skulls. *J Anat* 1996;188(Pt 1):207-210
- 4 Duque Parra JE, Barco Ríos J, Moscoso Ariza OH. Grados de rotación cervico-capital de la población de Caldas, Colombia. *Int J Morphol* 2010;28(04):1125-1129 Doi: 10.4067/S0717-95022010000400022
- 5 Kayhan B, İlhan P, Ertürk M, Şengül G. Occipitocervical synostosis: case report. *Anatomy: Intern J Experim Clin Anatom* 2015; 9:104-107
- 6 Saini V, Singh R, Bandopadhyay M, Tripathi SK, Shamal SN. Occipitalization of the atlas: its occurrence and embryological basis. *Intern J Anatom Variat* 2009;2:65-68
- 7 Goel A, Sharma P, Dange N, Kulkarni AG. Techniques in the treatment of craniovertebral instability. *Neurol India* 2005;53 (04):525-533 Doi: 10.4103/0028-3886.22625
- 8 Campos DD, Silva TH, Ellwanger JH, et al. Atlanto-occipital fusion and its neurological complications: a case report. *J Morpho Sciences* 2012;29(02):111-113
- 9 Guebert GM, Yochum TR, Rowe LJ. Congenital anomalies and normal skeletal variants. *Essentials of skeletal radiology*. Baltimore: Lippincott Williams & Wilkins; 1987:1680
- 10 Monalisa Pandit S, Bhatnagar R. Atlanto-occipital fusion: a case report. *Medical Journal of Dr. D.Y. Patil Vidyapeeth* 2015;8(05): 636 Doi: 10.4103/0975-2870.164963
- 11 Von Torklus D, Gehle W. The upper cervical spine: regional anatomy, pathology, and traumatology: a systematic radiological atlas and textbook. New York: Grune & Stratton; 1972:101
- 12 Pereira-Recio H. Estado actual del ultrasonido Doppler de las arterias vertebrales. *Revista Archivo Médico de Camagüey* 2008; 12:10-15