

Two Cases of Transverse Testicular Ectopia in Consanguineous Boys

Mohamed Abdelmalak¹ Saber Waheeb² Ahmed Koraitim² Dina Mahdy³
Deena Mustafa Abd ElMigeid⁴

¹Department of Pediatric Surgery, Alexandria, El Shatby, Alexandria, Egypt

²Department of Pediatric Surgery, Alexandria University, Alexandria, Egypt

³Department of Radiology, Egypt Ministry of Health and Population, Alexandria, Egypt

⁴Department of Pharmacy, Faculty of Pharmacy, Alexandria University, Alexandria, Egypt

Address for correspondence Mohamed Abdelmalak Abokandil, Department of Pediatric Surgery, Alexandria, El Shatby, Alexandria 21526, Egypt (e-mail: Mohamedmalak7@gmail.com).

Eur J Pediatr Surg Rep 2018;6:e90–e93.

Abstract

Keywords

- transverse testicular ectopia
- testicular pseudoduplication
- DW-MRI

Crossed testicular ectopia (CTE)/transverse testicular ectopia (TTE) is a rare condition occurring in only 1 in 4 million male patients, in which both testes migrate toward the same hemiscrotum.

We report on two cases of TTE in first degree cousins (1 + 3 years of age). Both presented with right nonpalpable testis. On diffusion-weighted magnetic resonance imaging, the right testis was located above the left testis in both patients. Right orchiopexy was performed after passing the right testis through the median raphe of the scrotum followed by ipsilateral left scrotal orchiopexy.

New Insights and the Importance for the Pediatric Surgeon

Crossed testicular ectopia (CTE)/transverse testicular ectopia (TTE) is a rare condition occurring in only 1 in 4 million male patients so it's needed to be documented, it's presence in consanguineous boys enhance role of hereditary factors in addition to use of DW-MRI to confirm diagnosis and associated anomalies.

Introduction

Transverse testicular ectopia (TTE) is a rare anomaly in which both testes descend or migrate through a single inguinal canal into the same hemiscrotum. Often, the diagnosis is made during surgical exploration (65%).^{1,2} This condition is usually associated with other abnormalities such as persistent Mullerian duct syndrome (PMDS), true hermaphroditism, inguinal hernia, hypospadias, pseudohermaphroditism, and scrotal anomalies. About 100 cases of TTE have been reported in the literature.¹ However, in most of cases the diagnosis cannot be made preoperatively. We report on two consanguineous children.

Case Reports

Two first degree cousins presented with a right nonpalpable testis which could not be visualized on pelvic ultrasound (US). Therefore, they were referred for abdominopelvic conventional magnetic resonance imaging (MRI) plus diffusion-weighted imaging.

General physical examination was unremarkable, no other congenital anomalies were found, and no family history for the same condition.

On examination, the right testis was nonpalpable inguinally with an empty right hemiscrotum.

received
May 9, 2018
accepted after revision
June 23, 2018

DOI <https://doi.org/10.1055/s-0038-1667329>.
ISSN 2194-7619.

© 2018 Georg Thieme Verlag KG
Stuttgart · New York

License terms



The MRIs were performed with a 1.5-T MRI system (Achiva, Philips Medical Systems, Best, Netherlands) using a body coil under sedation.

Case 1

Physical examination showed the phenotype of a 3-year-old boy with a normal size penis. The testis was palpable in the left groin and a nonpalpable undescended testis was found on the right side.

On MRI, the left testis was located in the left hemiscrotum, was 1.3×0.6 cm in size, and associated with mild hydrocele. Another testis measuring 1.2×0.6 cm was noted on the ipsilateral side within the left inguinal canal (**Fig. 1**).

Exploration of the left groin revealed the presence of both testes within the same side one above the other. They had separate vasa deferentia and testicular vessels for each testis and a common cremasteric muscle and tunical covering. After herniotomy, the ectopic testis was fixed transseptally to the right hemiscrotum (**Fig. 2**).

Case 2

Physical examination showed a 1-year-old male with a normal size penis. The testis was felt in the left groin and a nonpalpable undescended testis was found on the right side. In comparison to the right side, the left scrotum was well developed.

On MRI, the left testis was located in the left hemiscrotum, was 1.2×0.6 cm in size, and associated with mild hydrocele. Another testis measuring 1.3×0.6 cm was noted at the same side just above the first one near the neck of the scrotum (**Fig. 3a** and **b**). At this point, the diagnosis of left side TTE

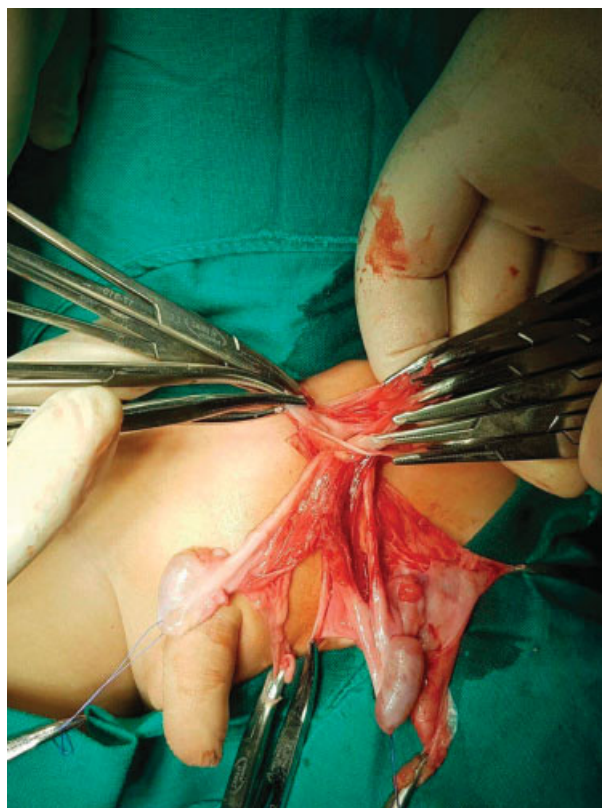

Fig. 2 Crossed ectopic testes with separate vas and vessel and a hernia sac.

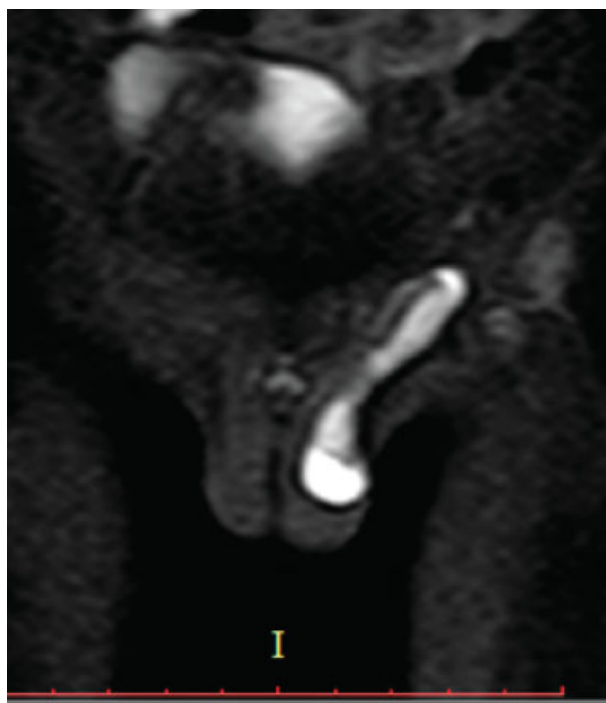

Fig. 1 Coronal short tau inversion recovery (STIR) image. Coronal diffusion-weighted image with a b-value of 800. The figure shows the presence of one testis in the left hemiscrotum with hydrocele and another one noted in the left inguinal canal which show hyperintense signal in STIR sequence and restriction in diffusion-weighted image.

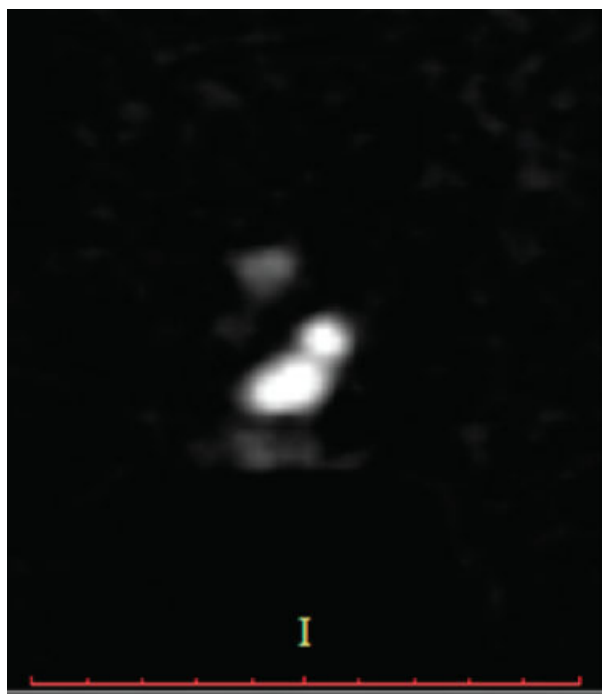

Fig. 3 Coronal short tau inversion recovery (STIR) image. Coronal diffusion-weighted image with a b-value of 800. The figure shows the presence of one testis in the left hemiscrotum with hydrocele and another one noted in the left scrotal neck which shows hyperintense signal in STIR sequence and restriction in diffusion-weighted image.

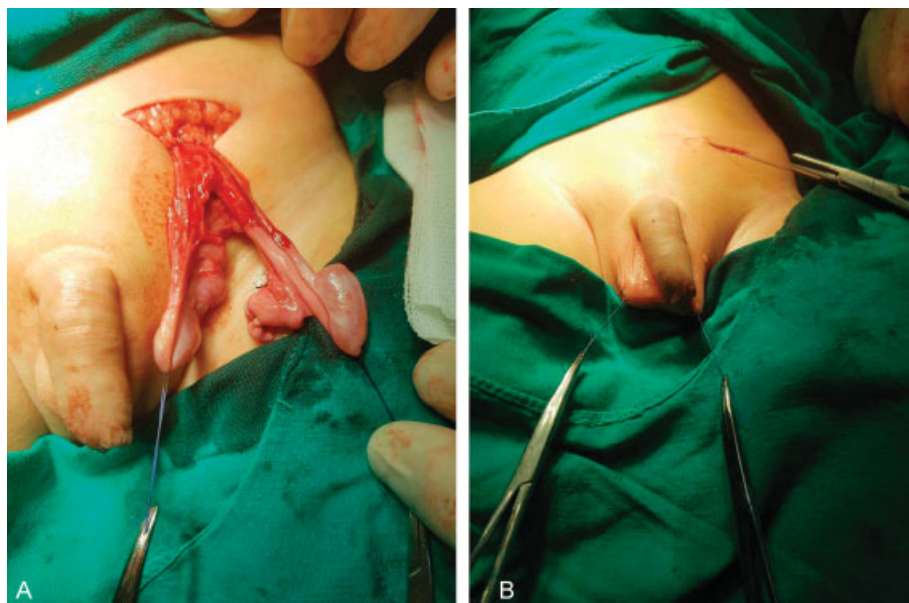

Fig. 4 (A) Intraoperative finding of two cords. (B) Subdartos scrotal fixation of both testes.

was obvious. There was no evidence of inguinal hernia or Mullerian duct structures. Left groin exploration showed a testis over the other near the scrotal neck. Both cords were released followed by bilateral orchidopexy in a subdartos pouch after passing one of them through the median raphe onto the right hemiscrotum.

The suspected diagnosis of a right undescended testis was changed to a left-sided TTE.

Left groin exploration showed a testis over the other near the scrotal neck. Both having common coverings. Both cords were released followed by bilateral orchidopexy using a subdartos pouch after passing one of them through the median raphe onto the right hemiscrotum (~Fig. 4).

Discussion

Ectopic testis may be located in different sites including the superficial inguinal pouch, suprapubic, femoral, perineal, and base of the penis. TTE is a rare anatomical abnormality where both gonads migrate toward the same hemiscrotum. It was first described by Von Lenhossek in 1886.³ Several theories have been proposed in an attempt to explain the etiology of this rare anomaly. These include the PMDS which may result from the failure of synthesis or release of Mullerian duct inhibitory factor (MIF), the failure of end organs to respond to MIF, or a defect in the timing of the release of MIF. It seems possible that the mechanical effect of the persistent Mullerian duct structures prevents a normal testicular descent. As a result, both testicles descend toward the same hemiscrotum with the appearance of TTE.^{2,4-6}

Despite this variety of theories, the exact etiology of this condition is still not fully understood.

The mean age of presentation is 4 years^{1,2,7} and the clinical presentation generally includes an ipsilateral inguinal hernia and a contralateral or sometimes a bilateral cryptorchidism.⁵ The diagnosis of TTE can be made pre-

operatively by clinical examination, use of ultrasonography by an experienced sonographer, and MRI.⁸ Although laparoscopy is considered the gold standard,^{9,10} MRI may have additional diagnostic value.¹¹

Our two cases of TTE in first degree cousins are unusual as there was no clinical evidence for an inguinal hernia or other anomalies indicating TTE.

Patients with TTE are at increased risk of malignant transformation, Mullerian remnants, and subsequent malignancy. In one study, a yolk sack tumor developed in a patient who presented with transverse ectopic testes.¹² Wood and Elder showed that the risk of malignancy in undescended testicles is decreased if orchidopexy is performed before the age of 10 to 12 years.¹³ Once the diagnosis of TTE is made, orchidopexy is recommended for the preservation of fertility and to prevent malignant transformation.¹³

Management of testicular ectopia includes either trans-septal or extraperitoneal transposition orchidopexy. Our two cases were managed by transseptal orchidopexy with preservation of the vas deferens and testicular vessels.

TTE associated with fused vas deferens is extremely rare.¹⁴⁻¹⁶ This condition may hinder the testis from being placed into the scrotum during orchidopexy. In cases of fused vas deferens, a transseptal orchidopexy is recommended.

Our follow-up plan includes a physical examination after 1 month postorchidopexy and then after 6 and 12 months.

Conclusion

TTE is a rare anomaly with unknown pathogenesis. Hereditary factors may play a role. It should be suspected in patients presenting with impalpable undescended testis on one side and cryptorchidism on the other side.

Also, a thorough clinical examination and laparoscopy imaging such as US and MRI are useful for establishing the preoperative diagnosis of TTE and associated anomalies.

Conflict of Interest

An informed consent of key informants was obtained and confidentiality of data was ensured.

References

- 1 Moslemi MK, Ebadzadeh MR, Al-Mousawi S. Transverse testicular ectopia, a case report and review of literature. *Ger Med Sci* 2011; 9:Doc15
- 2 Marjanović ZO, Perović SV, Slavković A, Zivanović D, Dordević I. Transverse testicular ectopia with and without persistent Müllerian duct syndrome. *Int Urol Nephrol* 2007;39(04):1167–1171
- 3 Von Lenhossek MN. Ectopia testis transversa. *Anat Anz* 1886; 1:376–381
- 4 Karnak I, Tanyel FC, Akçören Z, Hiçsönmez A. Transverse testicular ectopia with persistent Müllerian duct syndrome. *J Pediatr Surg* 1997;32(09):1362–1364
- 5 Acikalin MF, Pasaoglu O, Tokar B, Ilgici D, Ilhan H. Persistent Mullerian duct syndrome with transverse testicular ectopia: a case report with literature review. *Turk J Med Sci* 2004;34:333–336
- 6 George M, Fenton E, Ferguson P. Transverse testicular ectopia with persisting Mullerian remnant masquerading as right inguinal hernia and left undescended testis. *ANZ J Surg* 2010;80(11):859
- 7 Malik MA, Iqbal Z, Chaudri KM, Malik NA, Ahmed AJ. Crossed testicular ectopia. *Urology* 2008;71(05):984.e5–984.e6
- 8 Lam WW, Le SD, Chan KL, Chan FL, Tam PK. Transverse testicular ectopia detected by MR imaging and MR venography. *Pediatr Radiol* 2002;32(02):126–129
- 9 Denes FT, Saito FJ, Silva FA, Giron AM, Machado M, Srougi M. Laparoscopic diagnosis and treatment of nonpalpable testis. *Int Braz J Urol* 2008;34(03):329–334, discussion 335
- 10 Zaccara A, Spagnoli A, Capitanucci ML, Villa M, Lucchetti MC, Ferro F. Impalpable testis and laparoscopy: when the gonad is not visualized. *JSLs* 2004;8(01):39–42
- 11 Kantarci M, Doganay S, Yalcin A, Aksoy Y, Yilmaz-Cankaya B, Salman B. Diagnostic performance of diffusion-weighted MRI in the detection of nonpalpable undescended testes: comparison with conventional MRI and surgical findings. *Am J Roentgenol* 2010;195(04):W268–73
- 12 Zhu YP, Zhang SL, Ye DW, Shi GH, Xiao WJ. Yolk sac tumor in a patient with transverse testicular ectopia. *World J Surg Oncol* 2011;9:91
- 13 Wood HM, Elder JS. Cryptorchidism and testicular cancer: separating fact from fiction. *J Urol* 2009;181(02):452–461
- 14 Yanaral F, Yildirim ME. Testicular fusion in a patient with crossed testicular ectopia: a rare entity. *Urol Int* 2013;90(01): 123–124
- 15 Chacko JK, Furness PD III, Mingin GC. Presentation of fused vas deferens. *Urology* 2006;67(05):1085.e17–1085.e18
- 16 Feizzadeh Kerigh B, Mohamadzadeh Rezaei M. Crossed testicular ectopia: a case report. *Urol J* 2005;2(04):222–223