

# Idiopathic Hypertrophic Pyloric Stenosis with Complete Ladd's Band: A Rare Association

Ahmed M. Abo Elyazeed, AM, MCh<sup>1</sup> Mohamed M. Shalaby, MD<sup>1</sup> Mohamed M. Awad, MD<sup>1</sup>  
AbdelMotaleb M. Effat, MD<sup>1</sup> Ahmed E. Abdella, MD<sup>1</sup> Sherif Mohamed Shehata, MCh, MD, CST, PhD<sup>1</sup>

<sup>1</sup> Division of Surgery, Department of Pediatric Surgery, Tanat University Hospital, Tanta, Gharbia, Egypt

**Address for correspondence** Sherif Mohamed Shehata, Division of Surgery, Department of Pediatric Surgery, Tanat University Hospital, El Geish Street 31111, Tanta, Gharbia 31111, Egypt (e-mail: sherifshehata2001@yahoo.com).

Eur J Pediatr Surg Rep

## Abstract

### Keywords

- ▶ laparoscopic pyloromyotomy
- ▶ malrotation
- ▶ Ladd's band
- ▶ Ladd's procedure
- ▶ laparoscopic exploration
- ▶ postoperatively
- ▶ vomiting

A male infant aged 45 days presented with projectile nonbilious vomiting for 2 weeks. Ultrasound showed picture of idiopathic hypertrophic pyloric stenosis. Laparoscopic pyloromyotomy was done, but postoperative vomiting that was mainly nonbilious continued without improvement. After 4 days of persistent vomiting, laparoscopic exploration was done and complete pyloromyotomy was confirmed and malrotation with complete Ladd's band was found, then case converted to open laparotomy and Ladd's procedure was done. Postoperatively, vomiting stopped completely and baby began gradual feeding till reaching full feed. Despite that the presentation of concurrent Idiopathic Hypertrophic Pyloric Stenosis with malrotation is extremely rare; a formal laparoscopic abdominal exploration should be done as the first step before proceeding to pyloromyotomy.

## New Insights and the Importance for the Pediatric Surgeon

When performing a laparoscopic pyloromyotomy, laparoscopic abdominal exploration should be the first step of the procedure so any associated lesion can be dealt with in one session.

## Introduction

Infantile hypertrophic pyloric stenosis (IHPS) is a common problem that is often seen in daily care in the pediatric surgical units.<sup>1</sup> The incidence of IHPS is ~1 to 3 per 1,000 live births.<sup>2</sup> It is more often in males,<sup>3</sup> with a male-to-female ratio of 4:1.<sup>3</sup> Laparoscopic approach to IHPS was introduced in 1991. The potential advantages of the laparoscopic pyloromyotomy are shorter hospital stay, better cosmesis, shorter postoperative recovery, lower complications rate, and less postoperative pain.<sup>4,5</sup> Ladd's band is a problem affecting neonates with incidence of 1 per 500 live births.<sup>6</sup> Ladd's band with abnormal mesenteric attachments and a narrowed mesenteric base can lead to midgut volvulus.<sup>5,7</sup> Simultaneous presence of pyloric stenosis and malrotation had rarely been found in the literature.<sup>7,8</sup>

## Case Report

A 45-day-old term male infant was born by normal vaginal delivery. He presented with projectile nonbilious vomiting for duration of 2 weeks. He had a history of poor weight gain and refusal of feeding. On examination, he was dehydrated and abdomen was lax and not distended; ultrasound showed classic picture of pyloric stenosis, the wall thickness was 7 mm, and the length of pyloric canal was 19 mm. Laboratory investigation revealed hypochloremic, hypokalemic metabolic alkalosis; so the patient was admitted for correction of electrolyte disturbance and rehydration. Under prophylactic antibiotics and endotracheal intubation, we placed a 5 mm camera trocar and introduced a 30° scope. Two stab incisions were made in the left and right upper abdomen according to Tan. Right upper quadrant incision of

received  
December 17, 2018  
accepted after revision  
August 16, 2019

DOI <https://doi.org/10.1055/s-0039-1698400>.  
ISSN 2194-7619.

© Georg Thieme Verlag KG  
Stuttgart · New York

License terms



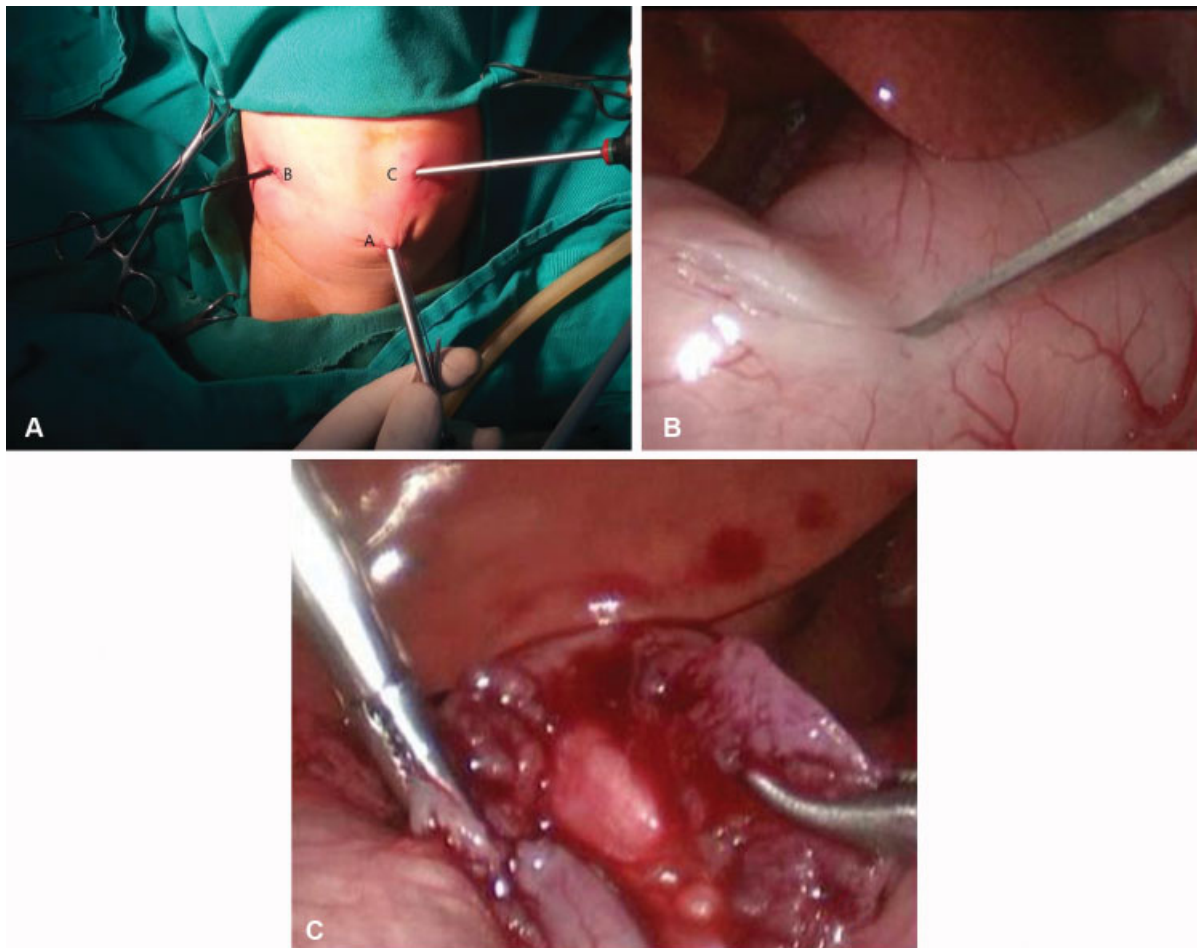

**Fig. 1** (A) Operative photos showing the ports position in Tan's approach where A is umbilical port (telescope), B is duodenal grasper, and C is knife and spreader. (B) Operative photo of laparoscopic view showing the myringotomy knife incising the pyloric mass of the pylorus. (C) Operative photo of laparoscopic view after complete pyloromyotomy with shoe shine maneuver showing the incised thickened muscle with no obstruction with clear mucosa.

the abdomen for duodenal grasper and left upper quadrant of the abdomen for knife and spreader were performed (→ **Fig. 1A**). Complete pyloromyotomy was performed (→ **Fig. 1B** and **C**). However, in the early postoperative period vomiting persisted. Therefore, 4 days later a contrast study was done that was nonconclusive as it showed delayed passage of the contrast material to small intestine (→ **Fig. 2A**). We decided to perform relaparoscopy, which

confirmed complete pyloromyotomy. However, during this second procedure, complete Ladd's bands without malrotation were found. After conversion to an open procedure due to vital instability, a Ladd's procedure was done (→ **Fig. 2B**). Postoperatively, all symptoms completely resolved and baby began gradual feeding till reaching full feed and discharged home in the third postoperative day from the Ladd's procedure.

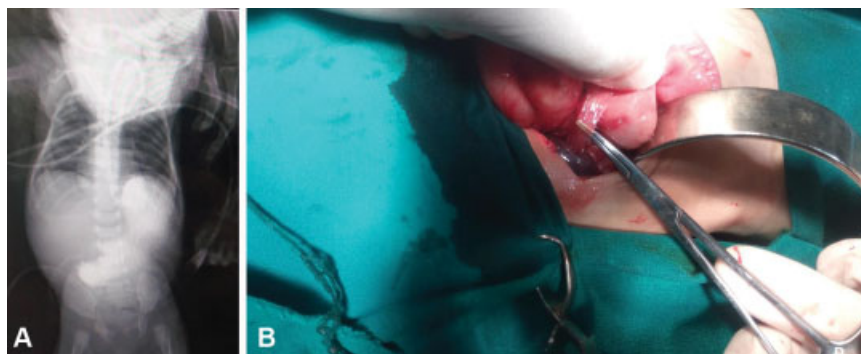

**Fig. 2** (A) Radiologic photograph of abdomen with oral contrast postoperatively showing the retained contrast in the stomach. (B) Operative photo in the second surgery shows cleavage of the Ladd's band.

## Discussion

The classical operation for IHPS is Ramstedt pyloromyotomy; however, laparoscopic pyloromyotomy is a minimally invasive version of the Ramstedt procedure that has been associated with a lower incidence of postoperative emesis and a shorter hospital stay, but occasionally results in incomplete pyloromyotomy.<sup>9–11</sup>

Feeding can be resumed in most infants within a few hours after surgery. Regurgitation occurs in as many as 80% of infants after pyloromyotomy and should not delay feedings. Vigorous postoperative vomiting is infrequent. In a meta-analysis, infants offered feedings 4 hours after operation tolerated full feedings sooner and had a shorter hospital stay compared with infants receiving an incremental feeding schedule, despite having more emesis episodes.<sup>12–14</sup> Radiologic evaluation should be performed if vomiting persists beyond 5 days postoperatively,<sup>9</sup> with the understanding that interpretation of the study may be difficult because of postoperative swelling.<sup>11</sup> We did a contrast study to the patient where it showed a delay in the passage of the contrast to the small intestine. This delay is explained by that the vomiting was not projectile in each time denoting incomplete obstruction. So, we decided to proceed for laparoscopic exploration as the contrast study was nonconclusive but showed delay in the passage of the contrast to the small intestine. Persistence of vomiting post pyloromyotomy usually is due to incomplete pyloromyotomy<sup>15,16</sup> but here we show that it may be due to other cause like in this case of associated Ladd's band that is rare but can be found.

The association of concurrent idiopathic hypertrophic pyloric stenosis with malrotation is rare in the pediatric literature. In 1991, Croitoru et al described three cases of malrotation that were associated with pyloric stenosis.<sup>7</sup> The first patient was diagnosed with upper gastrointestinal series obtained because of a high index of suspicion, while the second and third cases were detected by vomiting following Ladd's procedure.<sup>7</sup> In 2008, Bhalla et al described another case that discovered accidentally during preoperative contrast study.<sup>17</sup>

To our knowledge, this is the first reported case of IHPS associated with Ladd's band. IHPS may be associated with other anomalies like congenital hernia and malrotation as described in four cases in literature, so we recommend that laparoscopic formal abdominal exploration should be done as the first step before proceeding to pyloromyotomy that can be excluded or managed in the same session using the advantages of the laparoscope saving second general anesthesia exposure.

## Conclusion

Despite that the presentation of concurrent IHPS with malrotation or congenital bands is rare but it exists, so formal

laparoscopic abdominal exploration should be done as the first step before proceeding to pyloromyotomy.

## Conflict of Interest

None.

## References

- 1 Oomen MW, Hoekstra LT, Bakx R, Ubbink DT, Heij HA. Open versus laparoscopic pyloromyotomy for hypertrophic pyloric stenosis: a systematic review and meta-analysis focusing on major complications. *Surg Endosc* 2012;26(08):2104–2110
- 2 Grant GA, McAleer JJ. Incidence of infantile hypertrophic pyloric stenosis. *Lancet* 1984;1(8387):1177
- 3 Vermes G, Matrai A, Czeizel AE, Acs N. Birth outcomes of male and female patients with infantile hypertrophic pyloric stenosis - a population-based case-control study. *J Matern Fetal Neonatal Med* 2015;10:1–6
- 4 Alain JL, Grousseau D, Terrier G. Extramucosal pyloromyotomy by laparoscopy. *Surg Endosc* 1991;5(04):174–175
- 5 Sola JE, Neville HL. Laparoscopic vs open pyloromyotomy: a systematic review and meta-analysis. *J Pediatr Surg* 2009;44(08):1631–1637
- 6 Bass KD, Rothenberg SS, Chang JH. Laparoscopic Ladd's procedure in infants with malrotation. *J Pediatr Surg* 1998;33(02):279–281
- 7 Croitoru D, Neilson I, Guttman FM. Pyloric stenosis associated with malrotation. *J Pediatr Surg* 1991;26(11):1276–1278
- 8 Pandey A, Gangopadhyay AN, Upadhyay VD. Malrotation associated with infantile hypertrophic pyloric stenosis in a neonate. *J Paediatr Child Health* 2009;45(1–2):71
- 9 Henderson L, Hussein N, Patwardhan N, Dagash H. Outcomes during a transition period from open to laparoscopic pyloromyotomy. *J Laparoendosc Adv Surg Tech A* 2018;28(04):481–485
- 10 Downey EC Jr. Laparoscopic pyloromyotomy. *Semin Pediatr Surg* 1998;7(04):220–224
- 11 Perger L, Fuchs JR, Komidar L, Mooney DP. Impact of surgical approach on outcome in 622 consecutive pyloromyotomies at a pediatric teaching institution. *J Pediatr Surg* 2009;44(11):2119–2125
- 12 Sullivan KJ, Chan E, Vincent J, Iqbal M, Wayne C, Nasr A; Canadian Association of Paediatric Surgeons Evidence-Based Resource. Feeding post-pyloromyotomy: a meta-analysis. *Pediatrics* 2016;137(01):137
- 13 St Peter SD, Holcomb GW III, Calkins CM, et al. Open versus laparoscopic pyloromyotomy for pyloric stenosis: a prospective, randomized trial. *Ann Surg* 2006;244(03):363–370
- 14 Hall NJ, Pacilli M, Eaton S, et al. Recovery after open versus laparoscopic pyloromyotomy for pyloric stenosis: a double-blind multicentre randomised controlled trial. *Lancet* 2009;373(9661):390–398
- 15 Siddiqui S, Heidel RE, Angel CA, Kennedy AP Jr. Pyloromyotomy: randomized control trial of laparoscopic vs open technique. *J Pediatr Surg* 2012;47(01):93–98
- 16 Costanzo CM, Vinocur C, Berman L. Postoperative outcomes of open versus laparoscopic pyloromyotomy for hypertrophic pyloric stenosis. *J Surg Res* 2018;224:240–244
- 17 Bhalla VK, Harper JG, Hatley RM, Howell CG, Pipkin WL. Laparoscopic treatment of simultaneously occurring pyloric stenosis and malrotation. *J Laparoendosc Adv Surg Tech A* 2008;18(04):641–643