

## Rescue technique using a diathermic dilator for an unremovable stent in malignant perihilar biliary obstruction

Endoscopic biliary stenting is a useful and safe technique for malignant biliary obstructions. A plastic stent is frequently used because of its low cost and ease of deployment. However, it is occasionally difficult to remove a plastic stent because of severe stricture. We describe a rescue technique for immovable plastic stents, using a diathermic dilator in a case of perihilar biliary obstruction.

A 63-year-old woman with jaundice due to hilar biliary obstruction was referred to our hospital. A diagnosis of gallbladder cancer was made from findings of a thickened gallbladder wall and massive ascites revealed by computed tomography (► Fig. 1) and magnetic resonance cholangiopancreatography (► Fig. 2). For biliary decompression and pathological confirmation, endoscopic retrograde cholangiography (ERC) was performed, and a 7-Fr plastic stent was placed (► Fig. 3, ► Video 1).

The patient underwent a second ERC 4 days later because of elevated biliary enzymes. The plastic stent could not be removed using forceps and snares, and the torn-off stent was left in place (► Fig. 4). Although needle-knife sphincterotomy was performed to expose the residual plastic stent, the stent could not be grasped. A 0.025-inch guidewire could be advanced alongside the plastic stent, but a sphincterotome (CleverCut 3V; Olympus, Tokyo, Japan) could not. Successful dilation of the perihilar biliary stricture was achieved by advancing a 6-Fr wire-guided diathermic dilator (Cysto-Gastro-Set; Endo-Flex GmbH, Voerde, Germany) (► Fig. 5). However, the remaining plastic stent also migrated. Thus, a 10-mm lumen partially covered, self-expandable, metallic stent (WallFlex biliary stent; Boston Scientific Japan, Tokyo, Japan) was deployed alongside the plastic stent (► Fig. 6).

In cases of malignant biliary stricture, removal of a plastic stent is time-consuming and might cause complications. The

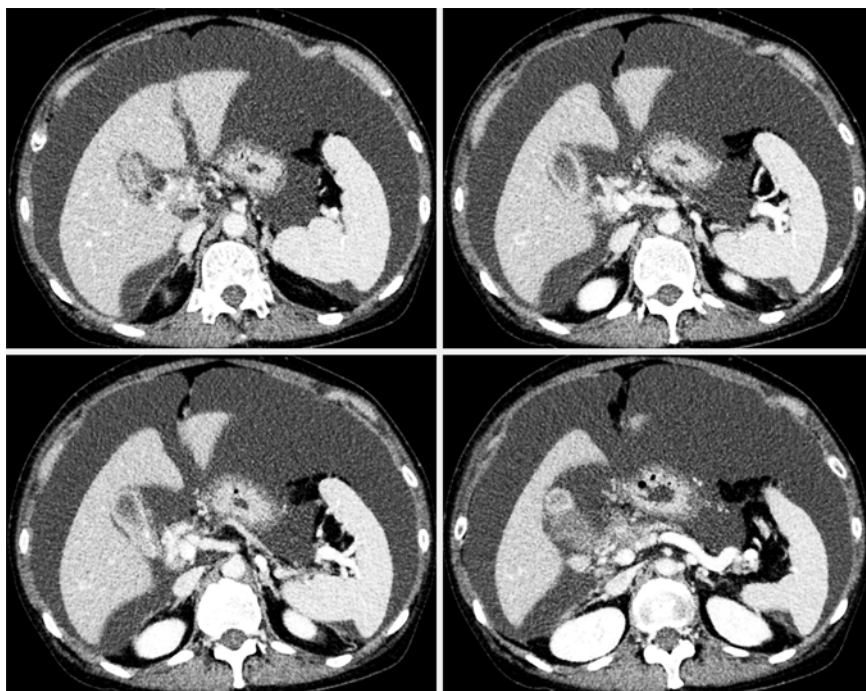

► Fig. 1 Contrast-enhanced computed tomography showed a thickened gallbladder wall and massive ascites.

### ► VIDEO 1

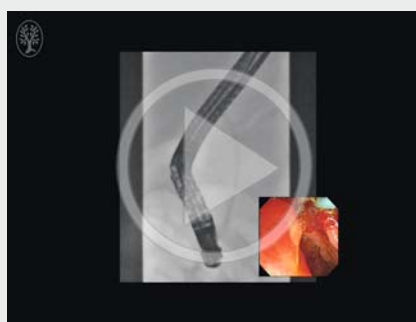

► Video 1: A plastic stent was placed during the first endoscopic retrograde cholangiography (ERC) for malignant perihilar biliary obstruction. At the second ERC, the plastic stent could not be removed and a sphincterotome could not be advanced through the perihilar biliary obstruction. However, a 6-Fr diathermic dilator could be advanced beyond the perihilar biliary obstruction. Finally, a partially covered, self-expandable, metallic stent was placed successfully alongside the plastic stent.

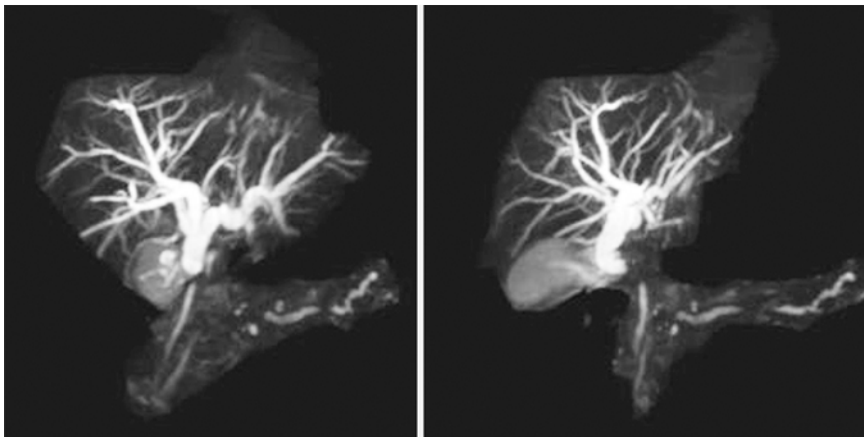

► **Fig. 2** Magnetic resonance cholangiopancreatography showed a perihilar biliary stricture with dilation of the intrahepatic bile duct.

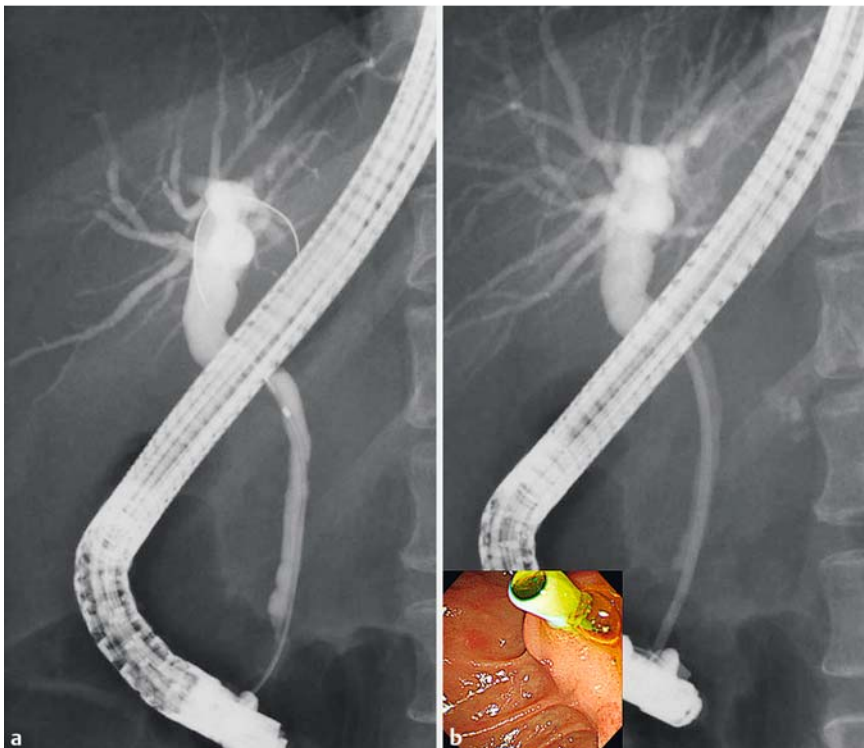

► **Fig. 3** Radiographic images. **a** The perihilar biliary stricture. **b** A 7-Fr plastic stent was placed across the perihilar biliary stricture (inset: endoscopic view of the plastic stent through the ampulla of Vater).

usefulness of a diathermic dilator for severe biliary strictures has been reported [1–5]. The use of diathermic dilation is also an effective rescue technique for unremovable occluded plastic stents.

Endoscopy\_UCTN\_Code\_CPL\_1AK\_2AD

## Competing interests

None

## The Authors

**Ryo Sugiura**<sup>1,2</sup>, **Hiroshi Kawakami**<sup>2,3,4</sup>,  
**Nobuyuki Ehira**<sup>1</sup>, **Ichiro Iwanaga**<sup>1</sup>,  
**Minoru Uebayashi**<sup>1</sup>, **Masaki Kuwatani**<sup>5</sup>,  
**Naoya Sakamoto**<sup>2</sup>

- 1 Department of Gastroenterology, Japanese Red Cross Kitami Hospital, Kitami, Japan
- 2 Department of Gastroenterology and Hepatology, Hokkaido University Hospital, Sapporo, Japan
- 3 Department of Gastroenterology and Hepatology, University of Miyazaki, Miyazaki, Japan
- 4 Center for Digestive Disease, University of Miyazaki Hospital, Miyazaki, Japan
- 5 Division of Endoscopy, Hokkaido University Hospital, Sapporo, Japan

## Corresponding author

**Hiroshi Kawakami, MD, PhD**

Department of Gastroenterology and Hepatology, University of Miyazaki, Center for Digestive Disease, 5200, Kihara, Kiyotake-cho, 889-1692 Miyazaki, Japan  
Fax: +81-985-859802  
hiropon@med.miyazaki-u.ac.jp

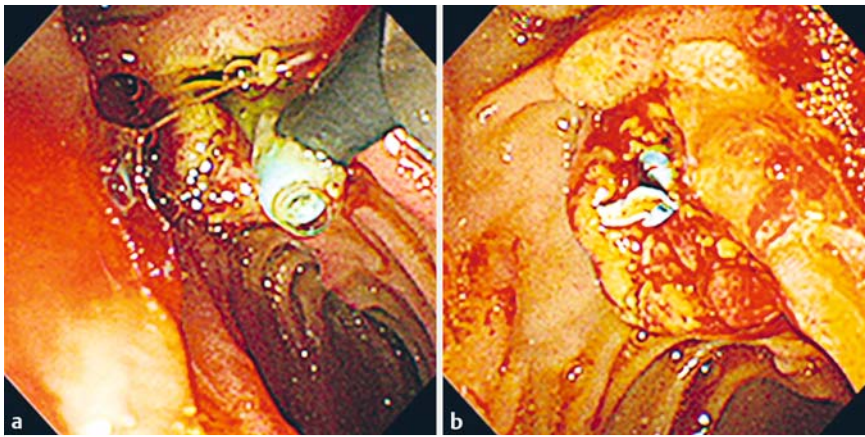

► **Fig. 4** Endoscopic images. **a** Snaring of the plastic stent after precut sphincterotomy with a needle-knife. **b** The torn-off plastic stent was left in place.

## Acknowledgment

We express our deepest appreciation to Dr. Yunosuke Takishin, Kazuharu Suzuki, and Naoki Kawagishi (Department of Gastroenterology, Japanese Red Cross Kitami Hospital) for clinical advice.

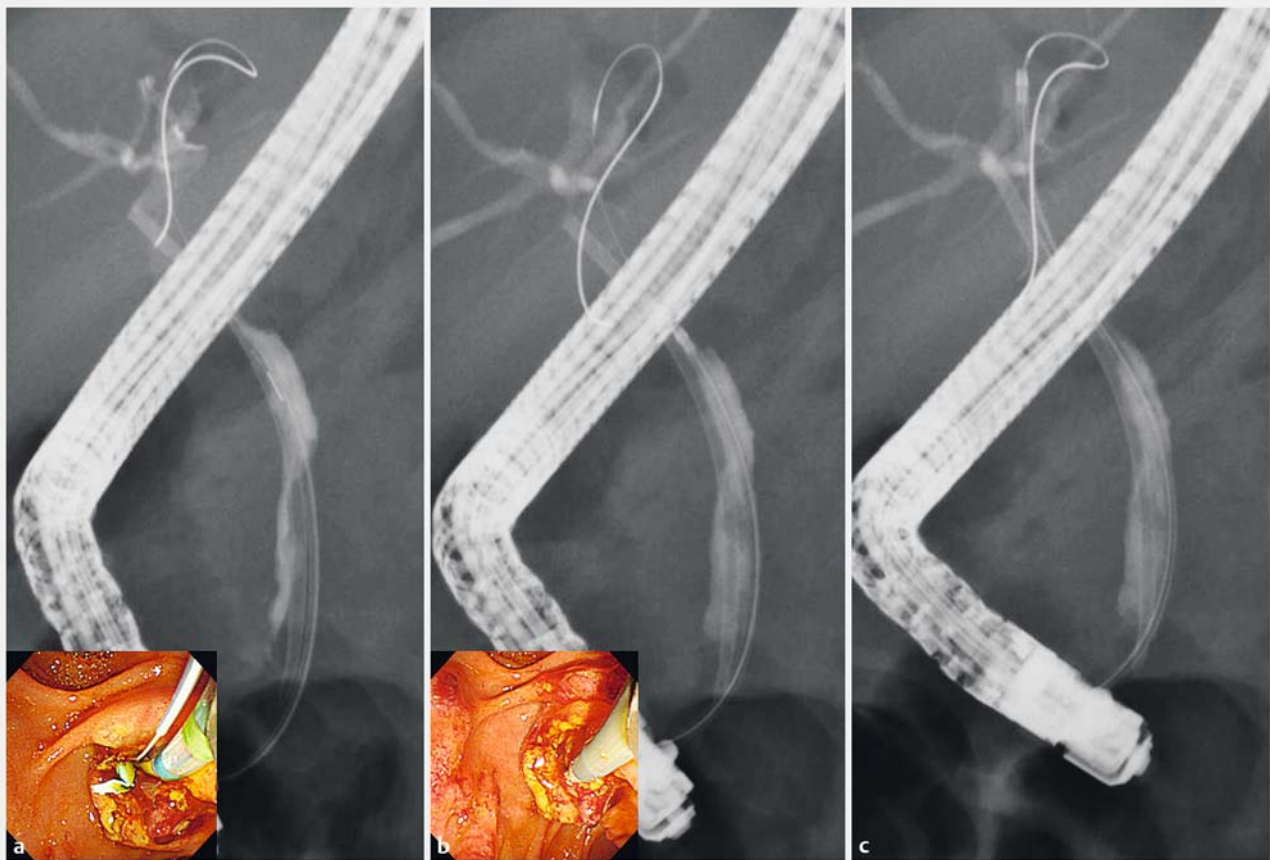

► **Fig. 5** Radiographic images. **a** A 0.025-inch guidewire was advanced alongside the plastic stent (inset: endoscopic view). **b, c** A 6-Fr diathermic dilator was advanced alongside the perihilar biliary stricture (inset: endoscopic view).



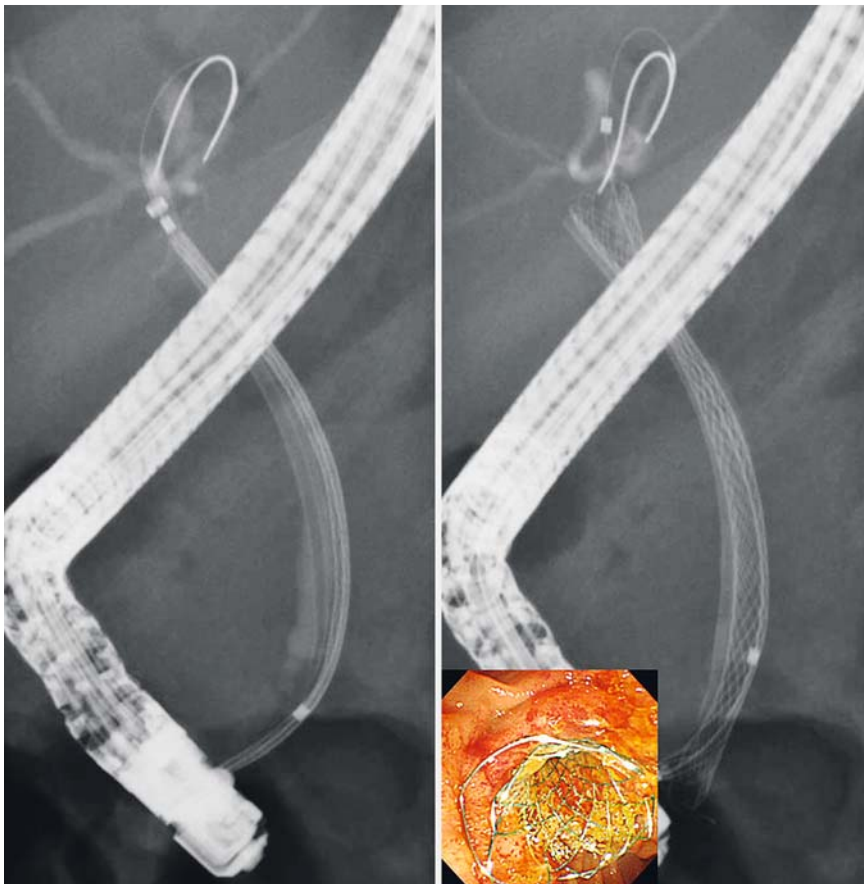

► **Fig. 6** Radiographic images showing the partially covered, self-expandable, metallic stent placed over the stricture alongside the plastic stent.

## References

- [1] Kawakami H, Kuwatani M, Eto K et al. Resolution of a refractory severe biliary stricture using a diathermic sheath. *Endoscopy* 2012; 44 (Suppl. 02): E119 – 120
- [2] Kawakami H, Kuwatani M, Kawakubo K et al. Transpapillary dilation of refractory severe biliary stricture or main pancreatic duct by using a wire-guided diathermic dilator (with video). *Gastrointest Endosc* 2014; 79: 338 – 343
- [3] Kawakami H, Kuwatani M, Sakamoto N. Endoscopic ultrasound-guided antegrade diathermic dilation followed by self-expandable metallic stent placement for anastomotic stricture after hepaticojejunostomy (with video). *Dig Endosc* 2014; 26: 121 – 122
- [4] Kawakami H, Kuwatani M, Kawakubo K et al. Endoscopic ultrasound-guided antegrade diathermic dilation followed by self-expandable metal stent placement for malignant distal biliary stricture. *Endoscopy* 2014; 46 (Suppl. 01): E328 – 329
- [5] Kawakami H, Abo D, Kawakubo K et al. Rendezvous biliary recanalization combining percutaneous and endoscopic techniques using a diathermic dilator for bile duct obstruction. *Endoscopy* 2014; 46 (Suppl. 01): E460 – 461

## Bibliography

DOI <http://dx.doi.org/10.1055/s-0042-121010>  
*Endoscopy* 2017; 49: E42–E45  
 © Georg Thieme Verlag KG  
 Stuttgart · New York  
 ISSN 0013-726X