

Original Article

Long-term follow-up and patient satisfaction after reduction mammoplasty: Superomedial versus inferior pedicle

Mohamed Makboul, Mahmoud S. Abdelhamid¹, Ghada S. Al-Attar²

Departments of Plastic Surgery and ²Public Health and Community Medicine, Faculty of Medicine, Assiut University, Assiut, ¹Department of Plastic Surgery, Faculty of Medicine, Aswan University, Aswan, Egypt

Address for correspondence: Dr. Mohamed Makboul, Department of Plastic Surgery, Assiut University Hospital, Assiut 71526, Egypt.
E-mail: plasticconsult@gmail.com

ABSTRACT

Background: Surgery for hypertrophied breasts represents a challenge for plastic surgeons. The search for a good post-surgical cosmetic breast has led to the development of many techniques. Objectives for reduction mammoplasty are to achieve elevated, symmetrical breasts, a round shape, good projection, small cicatrices that are not very perceptible, and a lasting result. **Patients and Methods:** This study was carried out on sixty cases who had done reduction mammoplasty from January 2009 to December 2014. All patients were examined and were asked for late post-operative results and overall patients' satisfaction. **Results:** Long-term projection and contour of the breast were more satisfactory among patients who had superomedial pedicle with a statistically significant difference. No statistically significant difference was observed between patients underwent either superomedial or inferior pedicle reduction mammoplasty with regard to breast shape symmetry, nipple symmetry and sensation. The mean score for satisfaction was higher among patients who underwent superomedial pedicle rather than the inferior pedicle method. **Conclusion:** The superomedial pedicle shows better long-term cosmetic results.

KEY WORDS

Bottoming out; inferior pedicle; patients' satisfaction; reduction mammoplasty; superomedial pedicle

INTRODUCTION

The female breast is the strongest feminine feature. For many women, breast reduction is a solution for the functional and aesthetic problems associated with large breasts.^[1]

Surgery for hypertrophied breast represents a challenge for plastic surgeons. The search for a good cosmetic breast has led to the development of many techniques. The objective of a reduction procedure is primarily to reduce the size of the hypertrophic breast with appropriate

This is an open access article distributed under the terms of the Creative Commons Attribution-NonCommercial-ShareAlike 3.0 License, which allows others to remix, tweak, and build upon the work non-commercially, as long as the author is credited and the new creations are licensed under the identical terms.

For reprints contact: reprints@medknow.com

How to cite this article: Makboul M, Abdelhamid MS, Al-Attar GS. Long-term follow-up and patient satisfaction after reduction mammoplasty: Superomedial versus inferior pedicle. Indian J Plast Surg 2016;49:214-9.

Access this article online	
Quick Response Code:	Website: www.ijps.org
	DOI: 10.4103/0970-0358.191299

re-draping of the skin envelope while maintaining a viable nipple-areola complex (NAC). Secondary objectives are to achieve elevated, symmetrical breasts, with round shape, good projection, small cicatrices that are not very perceptible, and a lasting result.^[2]

Breast reduction procedures have been modified over time, with different methods employed for skin and glandular resection. The 'inverted-T scar' described by Wise in 1956 is based on a key-hole technique, with periareolar, vertical and infra-mammary fold scars.^[3] This technique has been widely used ever since with a variety of associated NAC pedicles. The 'vertical scar' was originally designed by Lassus (1970) and is also used in the Lejour technique and is aimed to reduce the amount of scarring and the complication of T-junction skin necrosis.^[3-7]

Reduction mammoplasty techniques differ in the way the NAC is transposed to its new higher position. During the past two decades, the trend was towards using a combination of dermal and glandular pedicles.^[8]

The inferior pedicle technique, originally described in the mid-1970s in separate publications by Ribeiro, Courtiss and Goldwyn and Robbins, has perhaps become the most popular technique of reduction mammoplasty in North America. This technique gives consistent, reproducible results, with excellent survival of the NAC.^[9-12]

However, it has the major disadvantage of late loss of conical projection due to sagging of lower breast tissue.^[13,14]

The superomedial pedicle technique, described by Orlando and Guthrie in 1975, was able to produce a long-lasting projection of the breast with good reliability regarding NAC viability and sensibility.^[15] It was developed to include more breast parenchyma beneath the pedicle, aimed to preserve both the vascularity and innervation to the NAC.^[16,17]

The aim of this study is to evaluate the long-term follow-up outcome for reduction mammoplasty cases comparing both the inferior pedicle and the superomedial pedicle techniques as regard breast aesthetics, nipple sensation, scar acceptance and patient satisfaction.

PATIENTS AND METHODS

This study included sixty cases who had undergone reduction mammoplasty in the period from January 2009

to December 2014. All the surgeries were done by one surgeon.

The operative records for every patient were checked for the type of pedicle that was used either inferior pedicle or superomedial pedicle reduction mammoplasty, with the same 'inverted-T' skin incision type.

All patients were examined and asked for late post-operative results at least 1 year postoperatively as regards:

- Long-term breast projection and contour
- Breast symmetry
- Recurrence of breast ptosis
- Nipple position and sensation
- Scar acceptance
- Overall patient's satisfaction score. The satisfaction scale ranged from excellent = 5 to very poor = 1 (excellent = 5, good = 4, fair = 3, poor = 2 and very poor = 1).

Statistical analysis

Data were analysed and expressed in tables as mean values \pm standard deviation. SPSS 19.0 (IBM Corp. Armonk, NY) program was used for data processing. Chi-square test was used to compare number and percentages between different groups. Values were considered statistically significant when $P \leq 0.05$.

RESULTS

This study was done on female patients who had done reduction mammoplasty operation in our institution in the period from January 2009 to December 2014.

The total number of patients was sixty patients with a mean age of 29.2 ± 5.9 years [Table 1].

Table 1: Age and marital status according to the type of procedure

Variable	Inferior pedicle (n=40)		Superomedial pedicle (n=20)	
	Frequency	Percentage	Frequency	Percentage
Age*				
<25 years	8	20.0	6	30.0
25–	21	52.5	14	70.0
35+	11	27.5	0	0
Marital status				
Married	34	85.0	13	65.0
Divorced	1	2.5	1	5.0
Single	5	12.5	6	30.0

* $P=0.034$

Records showed that reduction mammoplasty was done via superomedial or inferior pedicle in 33.3% (twenty patients) and 66.7% (forty patients), respectively. Studied patients who had superomedial pedicle were younger in age than those who had inferior pedicle, nearly one-fourth of the patients who had reduction mammoplasty via inferior pedicle were above 35 years of age with a statistically significant difference. However, no statistically significant difference was observed between the two groups concerning the marital status [Table 1].

Long-term post-operative assessment results of the patients' satisfaction concerning breast symmetry, long-term breast projection, recurrence of ptosis, nipple position and sensation, scar acceptance and overall satisfaction were as follows: Concerning the breast symmetry; records showed that breast symmetry was recorded in 58.3% of cases. Long-term projection and contour were satisfactory in 55.0% of cases, whereas recurrence of breast ptosis was recorded in nearly one-fourth of the cases (26.7%, $n = 16$). As for the nipple position, it was symmetrical in 58.3% of cases. Nipple sensation was decreased in 16 cases (26.7%) and lost in 3 cases (5.0%), whereas normal nipple sensation was recorded in 68.3% of cases [Table 2].

Post-operative scar was accepted by the majority of the patients (86.6%, $n = 52$), whereas non-acceptability of the scar was reported in 13.4% ($n = 8$). Moreover, the overall satisfaction was reported in nearly three-fourth of the cases (73.3%, $n = 44$) [Table 3].

Comparing the two groups of patients according to the pedicle type, we found that patients' satisfaction about the long-term projection and contour of the breast was higher among patients who had superomedial pedicle with a statistically significant difference ($P < 0.01$) [Figure 1a and b].

In addition, a lesser percentage of recurrence of breast ptosis was recorded among those who had superomedial pedicle compared to those who had inferior pedicle with a statistically significant difference ($P = 0.007$) [Figure 2a and b].

As for scar acceptance, higher acceptance was reported by patients who had reduction mammoplasty via superomedial pedicle compared to inferior pedicle with a statistically significant difference ($P < 0.001$).

Table 2: Post-operative characteristics of the reduction mammoplasty

Post-operative characteristics	Frequency (n=60)	Percentage
Breast symmetry		
Symmetrical	35	58.3
Asymmetrical	25	41.7
Long-term projection and contour		
Satisfactory	33	55.0
Unsatisfactory	27	45.0
Recurrence of breast ptosis		
No	44	73.3
Yes	16	26.7
Nipple position		
Symmetrical	35	58.3
Asymmetrical	25	41.7
Nipple sensation		
Normal	41	68.3
Decreased	16	26.7
Lost	3	5.0

Table 3: Post-operative patient satisfaction

Patient satisfaction	Frequency (n=60)	Percentage
Scar acceptance		
Highly acceptable	26	43.3
Moderately acceptable	26	43.3
Not acceptable	8	13.4
Overall satisfaction		
Satisfied	44	73.3
Unsatisfied	16	26.7

The overall satisfaction about the operation was higher among patients who had superomedial pedicle compared to those who had inferior pedicle with a statistically significant difference ($P = 0.007$). The mean score of satisfaction was higher among patients who had superomedial pedicle than inferior pedicle [Table 4].

On the other hand, no statistically significant difference was observed between patients, concerning breast symmetry, nipple symmetry and sensation, who had either type of operation.

DISCUSSION

The search for the ideal technique to reduce the size of large breasts has continued for decades. The objective of a reduction procedure is primarily to reduce the size of the hypertrophic breast with appropriate re-draping of the skin envelope while maintaining a viable NAC.^[2]

Criticisms of a procedure always include the loss of long-term projection, quality and length of scars, development of 'bottoming out'. Several techniques have



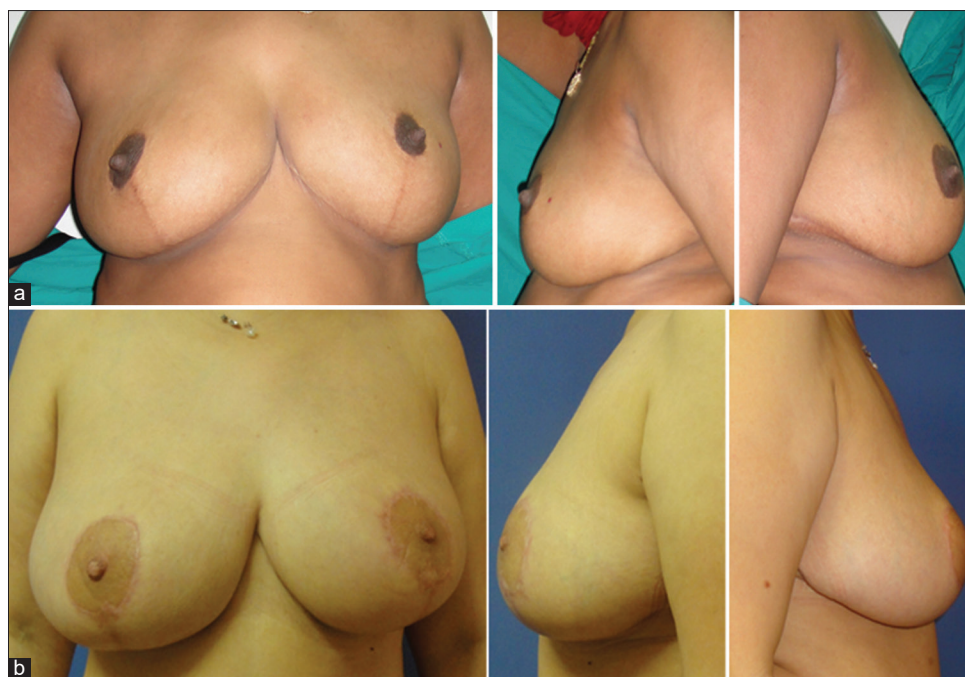

Figure 1: (a and b) Late post-operative patient who had superomedial pedicle reduction mammoplasty showing good



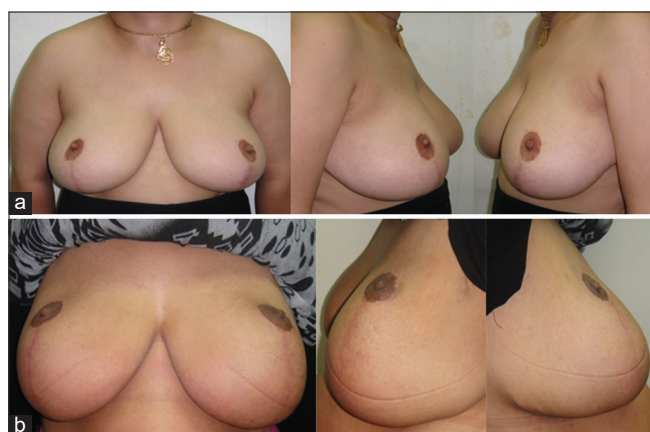

Figure 2: (a and b) Late post-operative patient who had inferior pedicle reduction mammoplasty showing recurrence of glandular breast ptosis (bottoming out)

appeared over the years, and modifications of the basic principles have been published, but till now, there is no single technique that appears to fulfil all the criteria of excellence.^[18]

In this study, comparing the long-term follow-up of the inferior pedicle and superomedial pedicle reduction mammoplasty, we found that patients' satisfaction about the long-term projection and contour of the breast was higher among patients who had superomedial pedicle. This result was in accordance with Nahabedian *et al.*, 2000, as they have mentioned that the medial and superior-medial techniques give enhancement of the central breast projection.^[18]

We also found that lesser percentage of recurrence of breast ptosis was recorded among those who had superomedial pedicle compared to those who had inferior pedicle technique.

Bericout, 1996, stated that, in inferior pedicle reduction mammoplasty, cleavage between the superior skin envelope and the dermoglandular pedicle makes the pedicle more exposed to the effects of gravity, and this increases the risk of secondary ptosis compared to other techniques.^[19]

Inferior pedicle reduction mammoplasty is one of the most popular techniques, especially in North America. This technique is safe and can be applied equally to minimally, moderate, and massively enlarged breasts. The vascular basis of this pedicle is the musculocutaneous perforating branches of the internal mammary artery through the pectoralis major muscle and intercostal perforating branches through the muscle. It is very reliable and safe technique. However, the need to preserve and maintain central and lower breast tissue may lead to post-operative bottoming out.^[20]

Later, bottoming out of the breast or pseudoptosis was considered an inevitable sequel of the inferior pedicle technique.^[21-23]

On the other hand, no statistically significant difference was observed between patients that underwent either

Table 4: Post-operative characteristics and patient satisfaction according to the type of pedicle

Variable	Inferior pedicle (n=40)		Superomedial pedicle (n=20)	
	Frequency	Percentage	Frequency	Percentage
Long-term breast projection and contour				
Satisfactory	14	35.0	19	95.0
Unsatisfactory	26	65.0	1	5.0
Recurrence of breast ptosis				
No	25	62.5	19	95.0
Yes	15	37.5	1	5.0
Scar acceptance				
Highly acceptable	10	25.0	16	80.0
Moderately acceptable	23	57.5	3	15.0
Not acceptable	7	17.5	1	5.0
Overall satisfaction				
Satisfied	25	62.5	19	95.0
Unsatisfied	15	37.5	1	5.0
Mean score of satisfaction \pm SD	3.18 \pm 1.1		4.5 \pm 0.6	

SD: Standard deviation

type of operations concerning breast symmetry, nipple symmetry and sensation.

Inferior pedicle technique was able to achieve a good cosmetic result with a reliable vascular and nerve supply to the NAC.^[13,14]

Superomedial technique was able to produce a good aesthetic result with regard to conical breast projection with normal NAC sensation. This is explained by the fact that incorporating a medial component to the superior pedicle preserves the anterior cutaneous branches of the 2nd–5th intercostal nerves.^[2]

We found that the overall satisfaction about the operation was higher among patients who underwent superomedial pedicle compared to those who had an inferior pedicle one.

Studies have shown that the choice of reduction mammoplasty technique has a considerable influence on the durability of the aesthetic result. This was attributed to the gradual increase in the length of the vertical infra-areolar scar (bottoming out effect) which was maximum in the inferior pedicle and minimum in the superior pedicle. Thus, the superior-medial pedicle shows the better long-term cosmetic result.^[24]

CONCLUSION

From this study, comparing the long-term follow-up of the inferior pedicle and superomedial pedicle reduction mammoplasty, we concluded that the superomedial

pedicle shows better long-term aesthetics, projection and contour of the breast in addition to the diminished incidence of glandular ptosis.

Financial support and sponsorship

Nil.

Conflicts of interest

There are no conflicts of interest.

REFERENCES

- Guyuron B. Plastic Surgery. Indications, Operations and Outcomes. St. Louis: Mosby; 2000. p. 2709.
- Finger RE, Vasquez B, Drew GS, Given KS. Superomedial pedicle technique of reduction mammoplasty. *Plast Reconstr Surg* 1989;83:471-80.
- Lassus C. A technique for breast reduction. *Int Surg* 1970;53:69-72.
- Lassus C. Breast reduction: Evolution of a technique – a single vertical scar. *Aesthetic Plast Surg* 1987;11:107-12.
- Lassus C. A 30-year experience with vertical mammoplasty. *Plast Reconstr Surg* 1996;97:373-80.
- Lejour M. Vertical mammoplasty and liposuction of the breast. *Plast Reconstr Surg* 1994;94:100-14.
- Lejour M, Abboud M, Declety A, Kertesz P. Reduction of mammoplasty scars: From a short inframammary scar to a vertical scar. *Ann Chir Plast Esthet* 1990;35:369-79.
- McKissock PK. Reduction mammoplasty with a vertical dermal flap. *Plast Reconstr Surg* 1972;49:245-52.
- Robbins TH. A reduction mammoplasty with the areola-nipple based on an inferior dermal pedicle. *Plast Reconstr Surg* 1977;59:64-7.
- Courtiss EH, Goldwyn RM. Reduction mammoplasty by the inferior pedicle technique. An alternative to free nipple and areola grafting for severe macromastia or extreme ptosis. *Plast Reconstr Surg* 1977;59:500-7.
- Ribeiro L. A new technique for reduction mammoplasty. *Plast Reconstr Surg* 1975;55:330-4.

12. Hidalgo DA, Elliot LF, Palumbo S, Casas L, Hammond D. Current trends in breast reduction. *Plast Reconstr Surg* 1999;104:806-15.
13. Mizgala CL, MacKenzie KM. Breast reduction outcome study. *Ann Plast Surg* 2000;44:125-33.
14. Bohmert H, Gabka CJ. Plastic and Reconstructive Surgery of the Breast. A Surgical Atlas. Stuttgart, New York: Thieme; 1997. p. 37.
15. Orlando JC, Guthrie RH Jr. The superomedial dermal pedicle for nipple transposition. *Br J Plast Surg* 1975;28:42-5.
16. Hauben DJ. Experience and refinements with the supero-medial dermal pedicle for nipple-areola transposition in reduction mammoplasty. *Aesthetic Plast Surg* 1984;8:189-94.
17. Hugo NE, McClellan RM. Reduction mammoplasty with a single superiorly-based pedicle. *Plast Reconstr Surg* 1979;63:230-4.
18. Nahabedian MY, McGibbon BM, Manson PN. Medial pedicle reduction mammoplasty for severe mammary hypertrophy. *Plast Reconstr Surg* 2000;105:896-904.
19. Bricout N. Breast Surgery. Paris: Springer-Verlag; 1996.
20. Nahai F. Clinical decision-making in Breast surgery. The Art of Aesthetic Surgery. Missouri: Quality Medical Publishing, Inc.; 2005. p. 1817-58.
21. Hall-Findlay EJ. Pedicles in vertical breast reduction and mastopexy. *Clin Plast Surg* 2002;29:379-91.
22. Reus WF, Mathes SJ. Preservation of projection after reduction mammoplasty: Long-term follow-up of the inferior pedicle technique. *Plast Reconstr Surg* 1988;82:644-52.
23. Karp NS. Medial pedicle/vertical breast reduction made easy: The importance of complete inferior glandular resection. *Ann Plast Surg* 2004;52:458-64.
24. White DJ, Maxwell GP. Reduction mammoplasty. In: Achauer BM, Eriksson E, Guymon B, Coleman JJ III, Russell RC, Nander Kolh A, *et al.*, editors. Plastic Surgery Indications, Operations, and Outcomes. St Louis: Mosby; 2000. p. 2705-43.