

# Innovative use of the fiberoptic bronchoscope

Kaveri A. Mehta,  
Reshma P. Ambulkar<sup>1</sup>,  
Kailash S. Sharma<sup>1</sup>,  
Devendra A. Chaukar<sup>2</sup>

Department of Anaesthesia, Grant  
Medical College and  
J.J. Group of Hospitals,  
<sup>1</sup>Departments of Anaesthesia  
Critical Care & Pain and <sup>2</sup>Surgical  
Oncology, Tata Memorial Centre,  
Parel, Mumbai, India

## Address for correspondence:

Dr. Reshma P. Ambulkar,  
Department of Anaesthesia  
Critical Care and Pain, Tata  
Memorial Centre, Parel, Mumbai,  
Maharashtra, India.  
E-mail: rambulkar@hotmail.com

## ABSTRACT

Tracheostomy can be challenging, especially in the presence of edema or infiltrative malignancy. We present a case in which a fiberoptic bronchoscope that is routinely used for difficult intubation helped to locate the trachea in an emergency situation. A 50 year-old male, a diagnosed case of anaplastic carcinoma of thyroid, presented with respiratory distress and was immediately taken to the operating theater for an emergency tracheostomy. Following an inhalational induction, the patient was intubated with an endotracheal tube. Surgical tracheostomy was extremely difficult as, on neck exploration, there was a plaque of disease infiltrating various tissue planes. When even after considerable dissection the trachea could not be located, we passed a fiberoptic bronchoscope through the endotracheal tube. This helped as it was seen as a trans-illumination and the tracheal position could be confirmed. The rest of the tracheostomy was uneventful.

**Key words:** *Anaplastic carcinoma of thyroid, difficult tracheostomy, fiberoptic bronchoscope*

## INTRODUCTION

Surgical tracheostomy, which is a commonly performed lifesaving procedure, has a low complication rate. However, sometimes, it may become difficult as in the case of morbid obesity, any neck swelling causing displacement of the trachea or tumor invading the trachea where locating the trachea can be difficult. In such situations, fiberoptic bronchoscope may be helpful in correctly identifying the trachea thus avoiding a potential complication. The aim of this case report is to describe an effective and safe use of fiberoptic bronchoscope, aiding a difficult tracheostomy.

## CASE REPORT

A 50-year old male, a diagnosed case of anaplastic carcinoma of thyroid, presented with a large thyroid swelling causing respiratory distress. A decision for emergency tracheostomy was made by the surgical team and the patient was transferred to the operation theater. Comorbidities included hypertension, for which he was on

regular medications. Chest X-ray showed tracheal deviation to the right [Figure 1] and Hopkins (indirect laryngoscopy) examination showed decreased right vocal cord movement. All other investigations were normal.

The procedure was explained to the patient and informed consent was taken. All standard monitors were attached and basal vital parameters were noted. Intravenous access was secured and a difficult intubation trolley was kept ready in the theater with all airway adjuncts.

### Induction

After preoxygenation, inhalational induction was performed with sevoflurane and direct laryngoscopy was performed. The vocal cords were sprayed with 4% lignocaine and the airway was secured with an endotracheal tube. Anesthesia was maintained with a mixture of oxygen and air with sevoflurane and intravenous drugs including fentanyl and vecuronium, which were given after confirmation of endotracheal tube in the trachea by auscultation and waveform capnography.

### Surgical difficulty

On neck exploration, there was a plaque of disease infiltrating various tissue planes. The trachea that appeared to be shifted on the right side could not be seen or felt because of disease plaque. The endotracheal tube that was passed also could not be felt. Usual test of tracheal puncture, with aspiration of air through syringe, was also

## Access this article online

### Quick Response Code:



Website:  
www.ijmpo.org

DOI:  
10.4103/0971-5851.107090

not helpful. Therefore, it was considered unsafe to make an incision blindly on a structure that was assumed to be the trachea.

To locate the trachea, a fiberoptic bronchoscope was then introduced through the endotracheal tube, which helped, as it was seen as a trans-illumination, and the tracheal position could be confirmed [Figure 2]. The rest of the tracheostomy was uneventful. Endotracheal tube was then withdrawn over the fiberoptic bronchoscope and a tracheostomy tube was introduced into the trachea. The placement of the tracheostomy tube was confirmed with waveform capnography and then the fiberoptic bronchoscope was removed.

Postprocedure, the neuromuscular blockade was reversed and the patient was shifted to the intensive care unit for further management.

## DISCUSSION

Our case is that of a patient suffering from anaplastic carcinoma of the thyroid where we used the fiberoptic bronchoscope to aid an emergency difficult tracheostomy.

Anaplastic thyroid CA (ATC) is the most aggressive and lethal form of thyroid cancer. Fortunately, it accounts for only 1–2% of all thyroid tumors.<sup>[1]</sup> Most patients with ATC demonstrate local compressive symptoms such as dysphagia, dysphonia, stridor and neck pain due to direct invasion of the surrounding tissue such as fat, trachea, esophagus and larynx.<sup>[2,3]</sup> Death is usually due to extensive local disease causing airway obstruction. Airway obstruction can occur by three mechanisms: external compression of trachea, intraluminal tumor extension or bilateral vocal cord paralysis. Management of ATC is mostly palliative, which includes preventing death from asphyxiation and

securing a safe airway. Airway management can be elective or emergent, depending on patient's presentation. Patients with stridor or rapidly growing tumor are candidates for tracheostomy, which may be challenging, and airway should first be secured in these cases under direct vision or with the use of a fiberoptic bronchoscope.<sup>[4]</sup> Awake emergency tracheostomy in such patients could be tricky and can lead to life-threatening complications.

Our patient who was a known case of ATC presented with stridor and needed an emergency tracheostomy. Securing the airway was uneventful, but even in experienced hands it was difficult to locate the trachea. The fiberoptic bronchoscope that was introduced through the endotracheal tube helped in locating the trachea and to overcome the problem.

Open tracheostomy is a commonly performed procedure with a complication rate of 6–66%.<sup>[5]</sup> This rate may increase in difficult cases like morbid obesity, cervical stiffness, tumor invading trachea or displacement of trachea. Fiberoptic bronchoscope forms very important equipment for difficult intubation and has been routinely used while performing percutaneous tracheostomy. Light wand-guided percutaneous tracheostomy has previously been shown to decrease complication rate and has also been useful in difficult open tracheostomy cases.<sup>[6,7]</sup>

We used the principle of trans-illumination to locate the trachea with a fiberoptic bronchoscope, which proved to be very useful during a difficult tracheostomy. Therefore, in such cases where open tracheostomy can be challenging, we should be aware of this technique that is simple yet helpful in locating the trachea and may prove to be a good aid.

This case is presented to share one of the novel applications

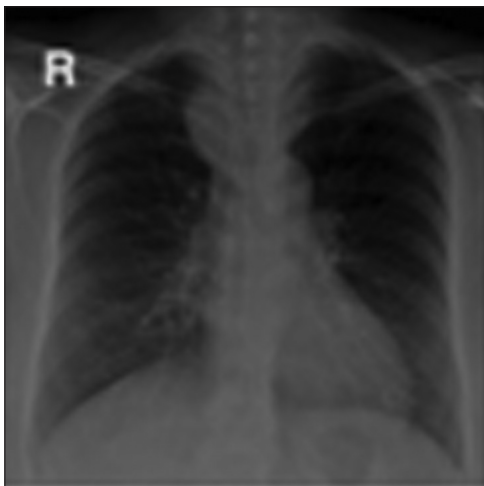

**Figure 1:** Chest X-ray showing tracheal deviation

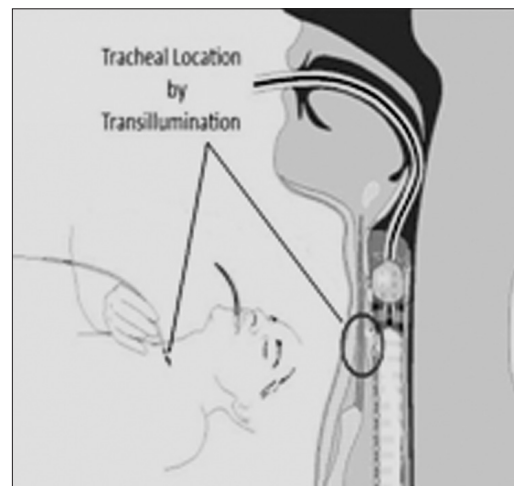

**Figure 2:** Tracheal location by trans-illumination

of the fiberoptic bronchoscope in case of difficult tracheostomy.

## REFERENCES

1. Gilliland FD, Hunt WC, Morris DM, Key CR. Prognostic factors for thyroid carcinoma. *Cancer* 1997;79:564-73.
2. Pasieka, Janice L. Anaplastic thyroid cancer. *Curr Opin Oncol* 2003;15 (Issue 1):78-83.
3. Giuffrida D, Gharib H. Anaplastic thyroid carcinoma: current diagnosis and treatment. *Ann Oncol* 2000;11:1083-9.
4. Hershock D, Weber R. Anaplastic Thyroid Carcinoma. In: Pellitteri, Phillip K, editors. *Endocrine Surgery of the Head and Neck*, Clifton Park, NY: Thomson Delmar Learning; 2003. p.183-8.
5. Friedman Y, Fildes J, Mizock B, Samuel J, Patel S, Appavu S., Comparison of percutaneous and surgical tracheostomies. *Chest* 1996;110:480-5.
6. Agrò F, Salvinelli F, Gherardi S, Casale M. The lightwand: A useful aid in the difficult Tracheostomy. *Can J Anesth* 2002;49:1000-1.
7. Addas BM, Howes WJ, Hung OR. Light-guided tracheal puncture for percutaneous tracheostomy. *Can J Anesth* 2000;47:919-22.

**How to cite this article:** Mehta KA, Ambulkar RP, Sharma KS, Chaukar DA. Innovative use of the fiberoptic bronchoscope. *Indian J Med Paediatr Oncol* 2012;33:233-5.

**Source of Support:** Nil, **Conflict of Interest:** None declared.

## New features on the journal's website

### Optimized content for mobile and hand-held devices

HTML pages have been optimized of mobile and other hand-held devices (such as iPad, Kindle, iPod) for faster browsing speed.

Click on **[Mobile Full text]** from Table of Contents page.

This is simple HTML version for faster download on mobiles (if viewed on desktop, it will be automatically redirected to full HTML version)

### E-Pub for hand-held devices

EPUB is an open e-book standard recommended by The International Digital Publishing Forum which is designed for reflowable content i.e. the text display can be optimized for a particular display device.

Click on **[EPub]** from Table of Contents page.

There are various e-Pub readers such as for Windows: Digital Editions, OS X: Calibre/Bookworm, iPhone/iPod Touch/iPad: Stanza, and Linux: Calibre/Bookworm.

### E-Book for desktop

One can also see the entire issue as printed here in a 'flip book' version on desktops.

Links are available from Current Issue as well as Archives pages.

Click on  View as eBook