

Subcutaneous panniculitis-like T-cell lymphoma in a case of carcinoma cervix

Meenakshi Swain,
Gowrishankar Swarnalata,
Trilok Bhandari¹

Departments of Pathology,
¹Surgical Oncology, Apollo
Hospitals, Jubilee Hills, Hyderabad,
Andhra Pradesh, India

Address for correspondence:

Dr. Meenakshi Swain,
Department of Pathology, Apollo
Hospitals, Jubilee Hills, Hyderabad,
Andhra Pradesh, India.
E-mail: meenakshiswain@gmail.
com

ABSTRACT

Subcutaneous panniculitis-like T-cell lymphoma (SPTCL) is an uncommon extra nodal non-Hodgkin lymphoma accounting for less than 1% of all NHLs known to have an aggressive course, with no well-defined treatment protocols. A 42-year-old lady, operated five months earlier for a squamous cell carcinoma of the cervix presented with pain and induration of the lower part of the anterior abdominal wall; 3 months after completing chemotherapy and radiotherapy. FNAC done, yielded scanty material and was inconclusive. The biopsy showed features of a subcutaneous panniculitis-like T-cell lymphoma. While on chemotherapy she developed a vault recurrence and extensive intra-abdominal spread of the squamous cell carcinoma and succumbed. SPTCL is a rare entity and has been reported in renal and cardiac allograft recipients and in one case of ovarian carcinoma. Its occurrence in the setting of carcinoma cervix is unusual, hence is being reported.

Key words: Carcinoma cervix, panniculitis, T-cell lymphoma

INTRODUCTION

Subcutaneous panniculitis-like T-cell lymphoma (SPTCL) belongs to the category of extranodal mature T and NK-cell neoplasms.^[1,2] This preferentially infiltrates the subcutaneous tissue [Figure 1] and is composed of atypical lymphoid cells of varying size with marked tumor necrosis, karyorrhexis and angioinvasion.^[1,2]

SPTCL is rare accounting for less than 1% of all NHLs. It has a wide age range usually occurring in the elderly (median age 64 years) with a slight male preponderance. It involves the extremities and trunk, usually presenting as multiple subcutaneous nodules, symptoms being primarily related to these nodules. The association of SPTCL with other malignancies is unusual, though they have been reported in allograft recipients and in a case of ovarian carcinoma.^[3,4] Here, immunosuppression appears to be a predisposing factor.

CASE REPORT

A 42-year-old lady, presented with two indurated and

painful patches in the lower part of her anterior abdominal wall, the right hypochondriac and lumbar regions. This was three months after completing chemotherapy and radiotherapy for a squamous cell carcinoma of the cervix for which she had been operated five months prior to the present complaint. She had received treatment at another hospital.

On local examination, there was an ill-defined, diffuse thickening and hardening of the abdominal wall. FNAC was attempted but yielded scanty material, hence was inconclusive. An incisional biopsy was performed and submitted for histopathology.

PATHOLOGIC FINDINGS

Grossly, the specimen was skin covered tissue measuring 6 × 5.5 × 4.5 cm. The external and cut surfaces were unremarkable except for a few thickened whitish streaks in the subcutis.

Microscopically, there was an unremarkable epidermis and dermis [Figure 1a]. The subcutis had a diffuse infiltrate of small-to-medium-sized atypical lymphoid cells with a few larger cells with prominent nucleoli [Figure 1b]. The tumor cells were seen rimming adipocytes [Figure 2a]. Mitotic activity was brisk with abundant karyorrhectic debris. Foci of angioinvasion were seen [Figure 2b]. Histiocytic aggregates forming ill-defined granulomas were present. Numerous lipid laden foamy histiocytes

Access this article online

Quick Response Code:



Website:
www.ijmpo.org

DOI:
10.4103/0971-5851.116192

were also seen. There was no evidence of a metastatic carcinoma.

Immunohistochemistry was performed on these sections. The lymphoid cells were found to be positive for CD8 [Figure 3], but negative for CD4. They were also positive for T-cell markers like CD3 and CD43 [Figure 3]. They were negative for CD30, CD56, CD79a and CD20 [Figure 3]. Thus, a diagnosis of a subcutaneous panniculitis-like T-cell lymphoma was concluded.

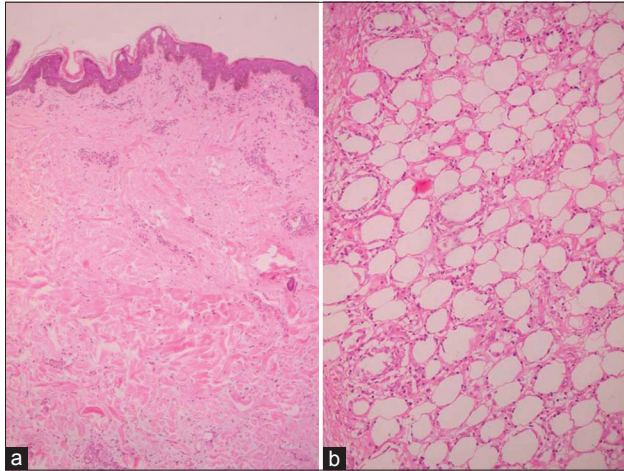

Figure 1: (a) Photomicrograph showing unremarkable epidermis and dermis (H and E, x10) and (b) showing subcutis infiltrated by atypical lymphoid cells with rimming of adipocytes (H and E, x40)

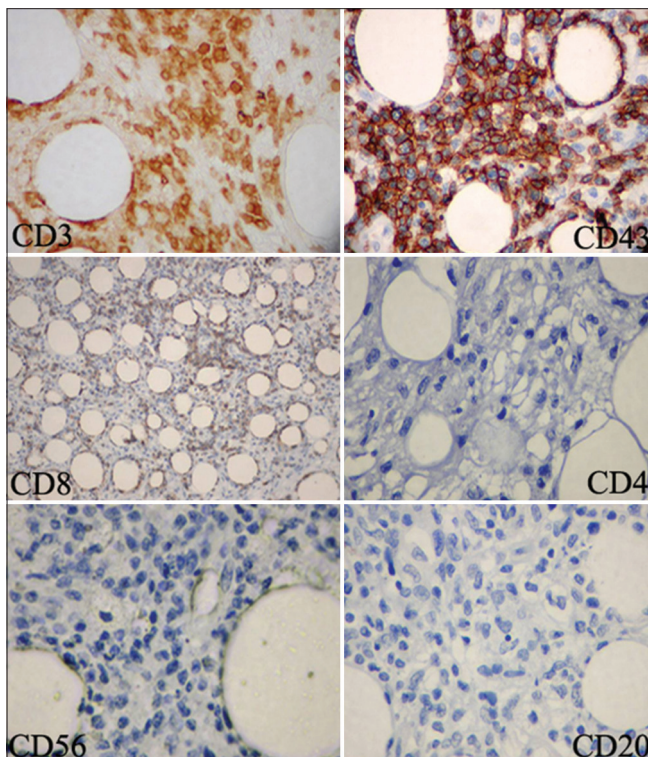

Figure 3: Photomicrograph showing positivity for CD3, CD43, CD8. CD20, CD4 and CD56 are negative (IHC, x40)

The paraffin block of the initial cervical biopsy was requisitioned and sections reviewed and showed features of a poorly differentiated squamous cell carcinoma [Figure 4]. Following this, the patient received two cycles of CHOP regimen with substantial reduction in pain and induration. While on treatment, however, she developed spotting per vaginam. A pap smear from the vaginal vault revealed a recurrent carcinoma. Subsequently the patient was lost to follow-up. A telephonic enquiry revealed that she had died ten months after the diagnosis.

DISCUSSION

SPTCL is a rare entity,^[1] accounting for less than 1% of all NHLs. Its association in immunosuppressed states has been reported;^[3,4] however, its synchronous or metachronous occurrence in treated cases of cervical carcinomas has not been reported hitherto in the English literature. Most SPTCLs occur sporadically.

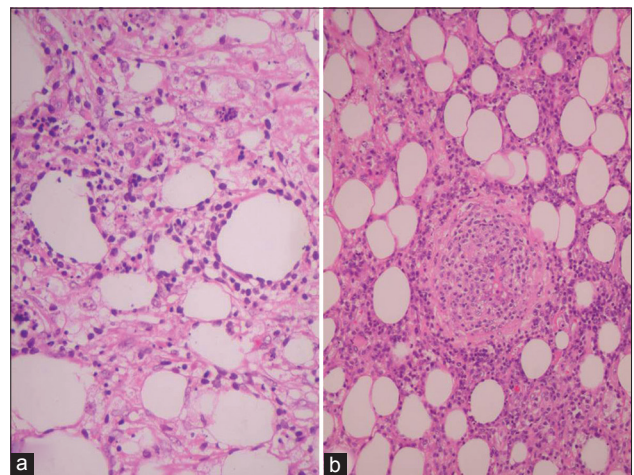

Figure 2: (a) Photomicrograph showing karyorrhectic debris (H and E, x40) and (b) showing angiocentricity (H and E, x40)

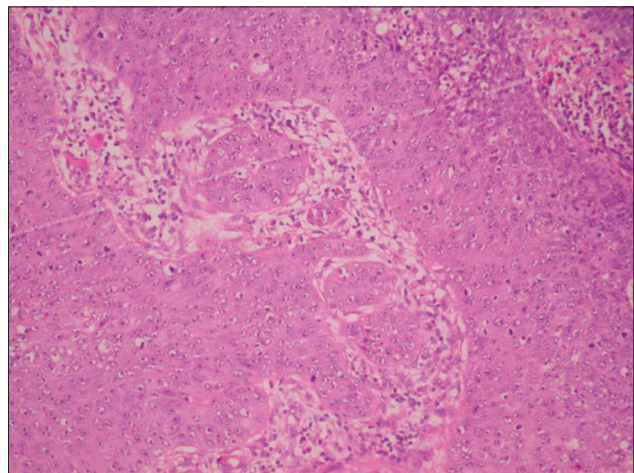

Figure 4: Photomicrograph showing squamous cell carcinoma of the cervix (H and E, x40)

SPTCL, as the name indicates, infiltrates diffusely through the subcutaneous tissue while sparing the dermis and epidermis,^[2] except in the gamma-delta subtype, where the mid and deep dermis may be involved.^[5] The lace-like pattern of infiltration resembles a lobular panniculitis. The atypical cells range from small-to-medium to large cells with brisk mitoses, necrosis, karyorrhexis and angioinvasion. A typical rimming of adipocytes by tumor cells is characteristic. Often admixed reactive histiocytes are seen many of which may have finely vacuolated cytoplasm. Histiocytic aggregates forming granulomas are also present.^[1]

Immunophenotypically, these cells have a mature T-cell phenotype, are CD8 positive and CD4 negative.^[1,6] They also express cytotoxic molecules like T-cell intracellular antigen (TIA-1), perforin and granzyme B.^[7-9] Most cases express alpha beta T-cell receptor gene rearrangement, but up to 25% express gamma-delta T-cell receptor gene rearrangement.^[1,5] These latter cases may be positive for CD56.^[7]

Association with other malignancies is rare though immunosuppression appears to be a predisposing factor, especially in those with a gamma-delta phenotype. Renal allograft recipients and occasional cardiac allograft patients with SPTCL have been reported.^[3] The only other report of it arising after chemotherapy for a case of ovarian carcinoma has been recently published.^[4]

However, its occurrence in the setting of a treated case of carcinoma cervix has not been reported. In these circumstances, the possible role of immunosuppression as an etiopathogenetic factor could be considered.

SPTCLs are lymphomas for which treatment modalities are as yet not well defined. The cell of origin is the cytotoxic T-cell.^[8] SPTCL arising as a second malignancy is very unusual. In this case it is possible that it had arisen in a state of immunosuppression, as a result of chemotherapy and radiotherapy for the earlier carcinoma cervix.

The potential for aggressive behavior warrants an early diagnosis with an extended panel of immunohistochemical stains for optimal patient outcome.

REFERENCES

1. Jaffe ES, Ralfkiaer E. Subcutaneous panniculitis-like T-cell lymphoma. In: World Health Organization Classification of Tumours. Pathology and Genetics of Tumours of Haematopoietic and Lymphoid Tissues. Lyon: IARC Press; 2001. p. 2120213.
2. Chan JK. Tumours of the lymphoreticular system, including spleen and thymus. In: Fletcher CD, editor. Diagnostic Histopathology of Tumors. 2nd ed. Philadelphia PA: Churchill Livingstone; 2000. p. 1182-83.
3. Kaplan MA, Ferry JA, Harris NL, Jacobson JO. Clonal analysis of post transplant lymphoproliferative disorders, using both episomal Epstein – barr virus and immunoglobulin genes as markers. Am J Clin Pathol 1994;101:590-6.
4. Eser B, Altuntas F, Er O, Kontas O, Ferahbas A, Cetin M, *et al.* A case of subcutaneous panniculitis-like T-cell lymphoma with haemophagocytosis developing secondary to chemotherapy. J Eur Acad Dermatol Venereol 2004;18:713-5.
5. Arnulf B, Copie-Bergman C, Delfau-Larue MH, Lavergne-Slove A, Bosq J, Wechsler J, *et al.* Nonhepatosplenic gamma-delta T-cell lymphoma: A subset of cytotoxic lymphomas with mucosal or skin localization. Blood 1998;91:1723-31.
6. Massone C, Chott A, Metze D, Kerl K, Citarella L, Vale E, *et al.* Subcutaneous blastic natural killer (NK), NK/T-cell and cytotoxic lymphomas of the skin: A morphologic immunophenotypic and molecular study of 50 patients. Am J Surg Pathol 2004;28:719-35.
7. Salhany KE, Macon WR, Choi JK, Elenitsas R, Lesson SR, Felgatr RE, *et al.* Subcutaneous panniculitis-like T-cell lymphoma: Clinicopathologic, immunophenotypic and genotypic analysis of alpha/beta and gamma/delta subtypes. Am J Surg Pathol 1998;22:881-93.
8. Kumar S, Krenacs L, Medeiros J, Elenitoba – Johnson KS, Greiner TC, Sorbarabn L, *et al.* Subcutaneous panniculitis-like T-cell lymphoma is a tumour of cytotoxic T-lymphocytes. Hum Pathol 1998;29:397-403.
9. Felgar RE, Macon WR, Kinney MC, Roberts S, Pasha T, Salhany KE. TIA – 1 expression in lymphoid neoplasms. Identifications of subsets with cytotoxic T-lymphocytes or natural killer cell differentiation. Am J Pathol 1997;150:1893-900.

How to cite this article: Swain M, Swarnalata G, Bhandari T. Subcutaneous panniculitis-like T-cell lymphoma in a case of carcinoma cervix. Indian J Med Paediatr Oncol 2013;34:104-6.
Source of Support: Nil, **Conflict of Interest:** None declared.