

# Clear cell carcinoma of ovary with squamous metaplasia: A unique histopathological observation

Prasenjit Das, Geetika Singh,  
Narender Kumar,  
Roopa Hariprasad<sup>1</sup>,  
Amit K. Dinda, Lalit Kumar<sup>1</sup>,  
Sandeep R. Mathur

Departments of Pathology and  
<sup>1</sup>Medical Oncology, All India  
Institute of Medical Sciences,  
New Delhi, India

## Address for correspondence:

Dr. Sandeep R. Mathur,  
Department of Pathology,  
All India Institute of Medical  
Sciences, New Delhi, India.  
E-mail: mathuraiims@yahoo.com

## ABSTRACT

Squamous metaplasia though is commonly associated with ovarian endometrioid neoplasm, mixed mullerian tumor and Brenner tumors; it has not been described in an ovarian clear cell carcinoma. Unusual presence of squamous islands, either in the form of morules or keratin plaques, may create diagnostic difficulty in a clear cell carcinoma of ovary, and thus the other common associations should be ruled out. Here, we describe a case of clear cell carcinoma of the ovary, with both gross and microscopically identifiable squamous metaplasia. To the best of our knowledge, this is the first report on this rare association and should be documented for wider awareness.

**Key words:** *Clear cell carcinoma ovary, hobnail, morules, squamous metaplasia*

## INTRODUCTION

Clear cell carcinoma (CCC) comprises 2.4% of ovarian epithelial neoplasms.<sup>[1]</sup> A metaplastic squamous element (SM) has not been described in a CCC. SM on the other hand has been reported with adenofibromas, proliferating endometrioid tumors, 30-50% of endometrioid adenocarcinoma (EAC) and, rarely, with transitional cell carcinomas or malignant Brenner tumors.<sup>[2-4]</sup> Presence of unexpected SM in a CCC may thus create a great diagnostic difficulty.

## CASE REPORT

A 50-year-old postmenopausal woman presented with abdominal distension and pain of 2 months duration. The Eastern Cooperative Oncology Group (ECOG) performance status was-1 and the other vitals were normal. Per abdomen examination revealed a firm irregular mass of 24 weeks size in the supra-pubic region. With per speculum examination a healthy cervix and per vagina examination,

a mass was felt in the anterior fornix. Contrast-enhanced computed tomography (CAT) scan showed a pelvic mass measuring 30 × 15 × 15 cm in the central abdomen. Both ovaries were not separately identified from it. There was neither free fluid in the abdomen nor any pleural effusion or lymph node enlargement. Her cancer antigen (CA)-125 and serum carcinoembryonic antigen (CEA) levels were 83.8 U/ml and 6.15 ng/ml, respectively. She underwent total abdominal hysterectomy with bilateral salpingo-oophorectomy and peritoneal wash cytology examination. Intraoperatively, there was a right ovarian cystic mass measuring 15 × 15 cm, which ruptured during removal and revealed clear serous fluid. The inner surface of the cyst showed large areas of pearly-white mucosa resembling the esophageal mucosa grossly ([Figure 1], arrow). The left ovary, uterus, and omentum were normal. The postoperative period was uneventful, and she was discharged on the sixth postoperative day.

Histopathological examination revealed features of a CCC showing solid sheets as well as papillae of large round to epithelioid cells, with nuclear hobnailing and moderate amount of clear cytoplasm and prominent cytoplasmic borders ([Figure 2a] [arrow] and 2b). There were squamous morules, well identifiable squamous cells (black arrow), as well as extensive pools of keratin in the sections taken from the grossly identified pearly-white areas in the right ovary [Figure 2b and c]. Numerous multinucleated foreign body giant cells engulfing the keratinous material were identified

## Access this article online

### Quick Response Code:



Website:  
www.ijmpo.org

DOI:  
10.4103/0971-5851.92828

([Figure 2c], inset). Focally, both the squamous morules and keratin plaques showed preserved nuclei (arrow), nuclear ghosts and intercellular bridges [Figure 2d]. In addition, areas of stromal tumor infiltration and extensive stromal hyalinization were also evident. Peritoneal cytology

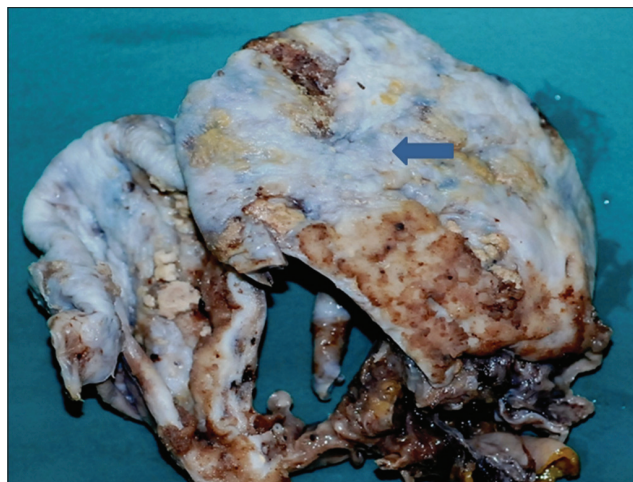

**Figure 1:** Gross photograph of the inner surface of the cystic ovarian tumor shows brownish-white papillary excrescences of the tumor along with extensive pearly-white glistening areas indicating metaplastic squamous epithelium (arrow)

examined was positive for malignancy. Extensive sampling was done to rule out any possible association with endometriosis or with a coexistent endometrioid carcinoma; however, neither was there any evidence of endometriosis nor areas of endometrioid-type adenocarcinoma. She was staged as carcinoma ovary, stage IC, and started on adjuvant chemotherapy using combination of Paclitaxel and carboplatin. Presently, she has completed three cycles of chemotherapy and has tolerated it well.

## DISCUSSION

Metaplastic squamous islands as seen in association with the epithelial ovarian tumors, may be benign or show substantial cytological atypia, including foci of necrosis.<sup>[2,3]</sup> These islands may either be in the form of morules (SM with absence of keratinisation and intercellular bridges) or keratin plaques. They are commonly associated with EACs (30-50%). In the index case, focally identifiable squamous cell nuclei, intercellular bridges [Figure 2d], pools of extensive keratinisation, and gross appearance of the specimen clearly indicated the presence of a genuine SM.

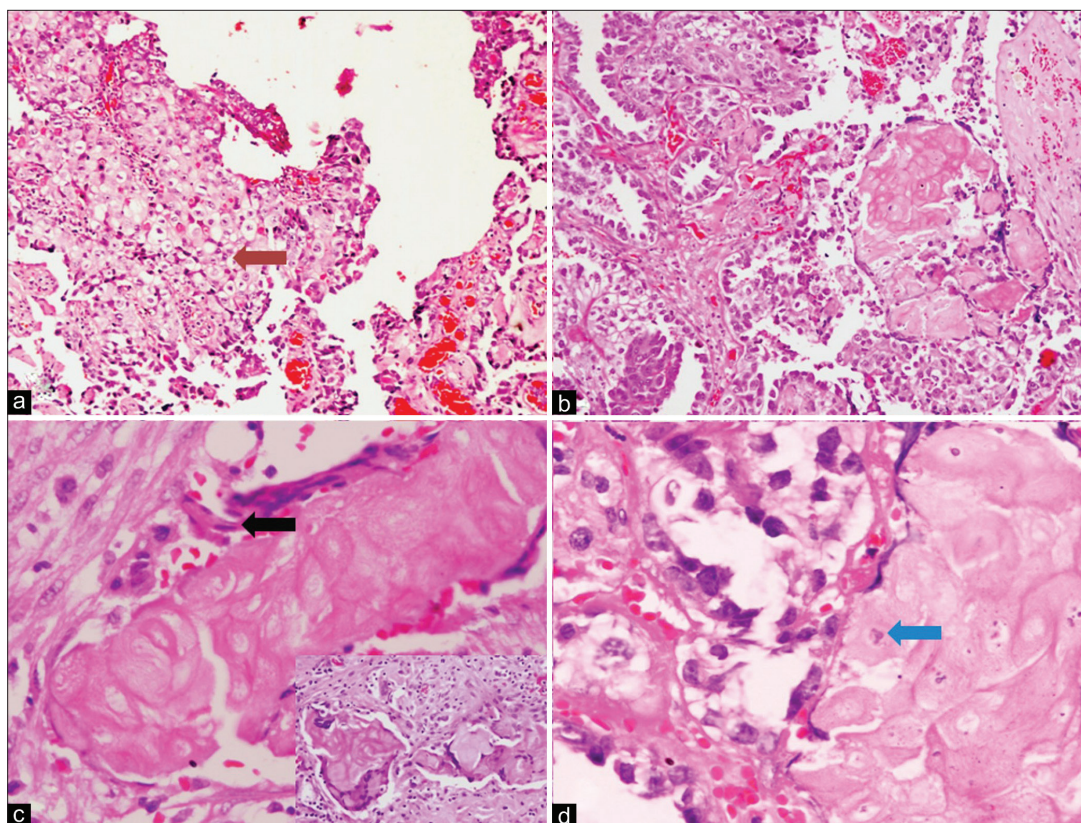

**Figure 2:** (a) Photomicrograph shows sheets of clear cells with cytoplasmic clearing [arrow] (H and E,  $\times 100$ ). Other areas show papillary pattern, where nuclear hobnailing. (b) Squamous morules are also seen (H and E,  $\times 100$ ); (c) there are flattened squamous cells [black arrow] as well as squamous cells with nuclear ghosts and intracellular bridging. Inset shows multinucleated giant cells with engulfed keratinous material (H and E,  $\times 200$ ; Inset: H and E,  $\times 200$ ). (d) Another area shows clear cells on the left and a squamous morule on the right with preserved nuclei [arrow] (H and E,  $\times 200$ ).



EAC with secretory changes often mimics the hobnail pattern of CCCs and should be an important differential diagnosis.<sup>[1,5]</sup> The former shows columnar cells with supra or infra-nuclear vacuolization resembling a secretory endometrium. In contrast, the clear cells in CCC are polygonal; contain glycogen with abundant clear cytoplasm with true nuclear hobnailing. Rarely, an SM component of an EAC in which the squamous cells contain abundant glycogen can be confused with the cells of a CCC. Differentiation of this tumor from the other germ cell neoplasms showing clear cytoplasm, e.g., dysgerminoma, yolk sac tumor, or steroid cell tumors should also be considered morphologically. In this scenario, a proper clinical history, serum tumor markers as alpha-fetoprotein (AFP) or steroid hormone levels play a key role. Morphological absence of typical dysgerminoma areas, Schiller-Duval bodies, or steroid cells and immunonegativity for AFP helps to rule out these close differentials. Strong positivity for cytokeratin also rules out dysgerminoma, which had been observed in our case.<sup>[1]</sup>

Conventionally, to differentiate between CCC and EACs, the SM has been regarded as an indicator of the latter.<sup>[1]</sup> Our finding puts a question mark in the usefulness of this histo-morphological criterion to differentiate between these two neoplasms.

SM is also commonly observed in association with endometrioid adenofibromas; however, the association of adenofibromas and CCC of ovary is uncommon. In the index case, if both the CCC and SM components are arising from an adenofibroma, would remain a matter of debate. Van Bogaert observed multiple neoplasms in the form of a CCC in one ovary, an adenofibroma in the other ovary, a squamous cell carcinoma (SCC) in the uterine cervix, and uterine leiomyomas.<sup>[6]</sup> In this case also the adenofibroma may have been the forerunner of the CCC. Even after adequate sectioning, the absence of such adenofibromatous area in our case renders us unable to resolve this issue. Concurrent CCC and a SCC have also been reported by Jobo *et al.* in a setting of an underlying ovarian endometriosis.<sup>[7]</sup> However, such a lesion has not been described arising from the former. SM can often be seen in a transitional cell or Brenner tumor.<sup>[2]</sup> However, in the absence of a benign Brenner tumor component or typical transitional areas in our case, these possibilities could be excluded. SM of ovarian surface epithelium had also been seen in patients undergoing peritoneal dialysis;<sup>[8]</sup> which is however, is not a possibility in our case. Non-germ-cell origin primary SCC of the ovary can be seen in women of age 23-90 years.<sup>[1]</sup> These components are usually high-grade and show a varied architectural pattern, including papillary,

cystic, insular, verruciform, or sarcomatoid.<sup>[9]</sup> These can arise in association with endometriosis or from a dermoid cyst.<sup>[1]</sup> As in our case, a prominent CCC component was identified, the possibility of a primary SCC did not come in differential diagnoses.

## CONCLUSION

Metaplastic squamous cell islands can be seen in a CCC of the ovary. As many close differential diagnoses exist, clinical correlation and generous histological sampling are a must before arriving at this rare diagnosis.

## ACKNOWLEDGMENT

We thank the Department of Pathology, All India Institute of Medical Sciences (AIIMS) for providing the facilities and resources. PD is grateful to the Council of Scientific and Industrial Research (CSIR), New Delhi, for providing research fellowship.

## REFERENCES

1. Kurman RJ, Editor. Blaustein's pathology of female genital tract 5<sup>th</sup> ed. Springer: New York 2004. p. 791-904.
2. Lee KR, Tavassoli FA, Prat J, Dietel M, Gersell DJ, Karseladze AI, *et al.* Surface epithelial-stromal tumors. In: Tavassoli FA, Devilee P. Editors: World Health organization classification of tumors. Pathology and genetics of tumors of the breast and female Genital organs. IARC press. Lyon 2003. p. 117-75.
3. Brescia RJ, Dubin N, Demopoulos RI. Endometrioid and clear cell carcinoma of the ovary. Factors affecting survival. *Int J Gynecol Pathol* 1989;8:132-8.
4. Roth LM, Czernobilsky B. Ovarian Brenner tumors. II. Malignant. *Cancer* 1985;56:592-601.
5. Young RH, Oliva E, Scully RE. Small cell carcinoma of the ovary, hypercalcemic type. A clinicopathologic analysis of 150 cases. *Am J Surg Pathol* 1994;18:1102-16.
6. Van Bogaert LJ, De Muylder E, Staquet JP. Ovarian clear-cell carcinoma associated with multiple distinct Müllerian tumors. *Euro J Obstet Gynecol Reprod Biol* 1976;6:301-7.
7. Jobo T, Kawaguchi M, Imai M, Migishima F, Watanabe J, Kuramoto H. Coexisting clear cell adenocarcinoma and squamous cell carcinoma arising from ovarian endometriosis. *Int J Clin Oncol* 2000;5:405-9.
8. Elizabeth MH, Joseph TR, Lee-May C, Charles JZ. Squamous metaplasia of the ovarian surface epithelium and subsurface fibrosis: Distinctive pathologic findings in the ovaries and fallopian tubes of patients on peritoneal dialysis. *Int J Gynecol Pathol* 2008;27:465-74.
9. Young RH, Gersell DJ, Roth LM, Scully RE. Ovarian metastasis from cervical carcinomas other than pure adenocarcinomas: A report of 12 cases. *Cancer* 1993;71:407-18.

**How to cite this article:** Das P, Singh G, Kumar N, Hariprasad R, Dinda AK, Kumar L *et al.* Clear cell carcinoma of ovary with squamous metaplasia: A unique histopathological observation. *Indian J Med Paediatr Oncol* 2011;32:177-9.

**Source of Support:** Nil, **Conflict of Interest:** None declared.