

Letters to Editor

Two cases of ovarian carcinoma with endobronchial metastases: Rare presentation

DOI: 10.4103/2278-330X.173170

Dear Editor,

Endobronchial metastasis from non-pulmonary cancers is uncommon, ranging between 2% and 5% of cancer patients based from the report from a large autopsy series. Kidney, breast, colorectal, and head and neck neoplasms are the tumors most frequently associated with endobronchial metastasis. Endobronchial metastasis of ovarian cancer is extremely rare. In this report, we present two case of carcinoma ovary with endobronchial metastasis.

A 62-year-old female patient was diagnosed with carcinoma ovary in 1992. She initially underwent surgery followed by six cycles of cyclophosphamide/carboplatin based chemotherapy. In November 2013, she presented with difficulty in breathing and cough. Bronchoscopy showed a mass in left main bronchus and right lower lobe bronchi from which biopsy was taken, suggestive of metastatic adenocarcinoma of ovarian origin [Figure 1]. On immunohistochemistry (IHC), the tumor cells expressed cytokeratin (CK) CK7, Wilms tumor 1 (WT1), CA125 and paired box (Pax) Pax2/Pax8 [Figure 2], negative for CK20, thyroid transcription factor 1 (TTF-1) and napsin, confirming it to be of ovarian origin. She was started on chemotherapy with gemcitabine and carboplatin based regime. She is responding well with significant improvement in symptoms.

A 53-year-old female patient diagnosed as a case of adenocarcinoma right ovary in June 2007. She underwent optimal cytoreductive surgery then treated with chemotherapy. She presented with difficulty in breathing and cough in October 2013. Bronchoscopy showed a mass at carina, which was cauterized. Histopathology was consistent with metastasis of a high grade serous carcinoma. She responded with significant improvement in symptoms initially, but succumbed to her illness later on after 1.5 months.

Carcinoma ovary is a highly fatal disease with 5 years survival of stage IIIC being 20%. However in the last few years, with the advent of new chemotherapeutic drugs, the natural history of ovarian cancer is changing and unusual sites of metastasis are being reported.

The usual mode of dissemination of carcinoma ovary is transcelomic followed by hematogenous. Among visceral sites lung is the most common site of metastases.^[1] Pulmonary involvement by ovarian carcinoma is usually manifested in the form of pleural effusion. Intraparenchymal nodules or mediastinal lymphadenopathy is usually not associated with carcinoma ovary. Endobronchial lesions are usually associated with second primary lung cancer. Until date, to the best of our knowledge, only seven cases of endobronchial metastasis have been reported.^[2-5] Furthermore even as patients are living longer, secondary cancers also may develop in the same patient. Hence, it is very prudent to biopsy unusual sites of metastases so as to understand the disease pattern and provide the best treatment to patients.

To differentiate second primary carcinoma lung from carcinoma ovary a variety of IHC markers are used. For confirmation of ovarian origin, PAX8 and WT1 had comparable overall detection rates and the combination of both markers substantially improved the detection rate.^[6] On the other hand, double napsin A and TTF-1-positive immunostaining is highly specific for

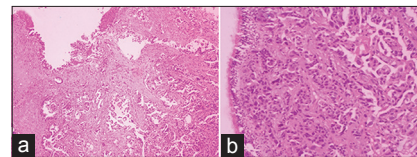

Figure 1: Section showing respiratory epithelium lined tissue with subepithelium infiltrated by an adenocarcinoma arranged in tubulo-acinar and micropapillary pattern (a) H and E, x100, (b) H and E, x200

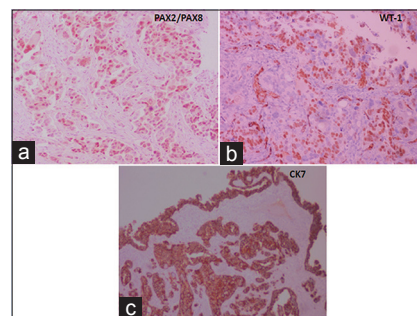

Figure 2: (a) Immunostains for paired box (Pax) Pax2/Pax8 show nuclear positivity in the tumor cells (diaminobenzidine [DAB], x100) (b) Immunostains for Wilms tumor 1 show nuclear positivity in the tumor cells (DAB, x100) (c) Immunostains for cytokeratin showing cytoplasmic and membranous positivity in the tumor as well as in the lining endobronchial epithelium (DAB, x100)

lung primary adenocarcinoma and the combination of these two biomarkers is warranted to help segregating primary lung adenocarcinoma from metastasis.^[7]

There is no standard treatment of endobronchil metastasis.

Financial support and sponsorship

Nil.

Conflicts of interest

There are no conflicts of interest.

A. Upadhyay, V. Goel, U. Batra, P. Goyal, K. Dutta, M. Aggarwal, D. C. Doval

Departments of Medical Oncology Rajiv Gandhi Cancer Institute and Research Centre, New Delhi, India

Correspondence to: Dr.Varun Goel,
E-mail: goelvarundoc@gmail.com

References

1. Disaia PJ, Creasman WT. Epithelial ovarian cancer. In: Disaia PJ, Creasman WT, editors. Clinical Gynecologic Oncology. 6th ed. St. Louis: Mosby Inc.; 2002. p. 289-350.
2. Harrington A, Mahrer T, Chang D. A case of ovarian carcinoma with endobronchial metastases. Chest 2011;140:29A (4th Meeting Abstracts).
3. Mateo F, Serur E, Smith PR. Bronchial metastases from ovarian carcinoma. Report of a case and review of the literature. Gynecol Oncol 1992;46:235-8.
4. Merimsky O, Greif J, Chaichik S, Inbar M. Endobronchial metastasis of ovarian cancer. A case report. Tumori 1990;76:614-5.
5. Wholey MH, Meyerrose GE, McGuire WP, Reinhardt MJ, Sostre S. Endobronchial lesion from metastatic ovarian carcinoma resulting in partial right mainstem obstruction demonstrated by lung scintigraphy. Clin Nucl Med 1995;20:465-6.
6. Zhao L, Guo M, Sneige N, Gong Y. Value of PAX8 and WT1 Immunostaining in confirming the ovarian origin of metastatic carcinoma in serous effusion specimens. Am J Clin Pathol 2012;137:304-9.
7. Ye J, Findeis-Hosey JJ, Yang Q, McMahon LA, Yao JL, Li F, *et al.* Combination of napsin A and TTF-1 immunohistochemistry helps in differentiating primary lung adenocarcinoma from metastatic carcinoma in the lung. Appl Immunohistochem Mol Morphol 2011;19:313-7.

This is an open access article distributed under the terms of the Creative Commons Attribution-NonCommercial-ShareAlike 3.0 License, which allows others to remix, tweak, and build upon the work non-commercially, as long as the author is credited and the new creations are licensed under the identical terms.

How to cite this article: Upadhyay A, Goel V, Batra U, Goyal P, Dutta K, Aggarwal M, *et al.* Two cases of ovarian carcinoma with endobronchial metastases: Rare presentation. South Asian J Cancer 2015;4: 149.