

# Anterior Approach to the Cervical Spine: Elegance Lies in Its Simplicity

## Abstract

**Introduction:** Since the landmark publication by Smith and Robinson, approaches to the cervical spine anteriorly have undergone many modifications and even additions. Nevertheless, at its core, the anterior approach remains an elegant and efficient approach to deal with majority of cervical spine pathologies including the degenerative cervical spine. **Methodology:** For this review, we searched for all major cases series and randomized control trials of anterior cervical approaches using the PubMed databases. Articles having the details of clinical variables and outcomes were tabulated and analyzed.

**Results:** A total of 9 case series for transoral, 7 case series for transmanubrial, 19 case series for anterior cervical discectomy and fusion (ACDF), 6 studies for ACDF versus posterior cervical foraminotomy, 37 case series for ACDF versus arthroplasty, and 7 studies for ACDF versus anterior cervical corpectomy and fusion have been included. The majority of the case series suggested that the anterior cervical procedures have good clinical outcomes. The upper cervical spine approached by the transoral route had good outcomes in ventral compressive pathologies, with morbidity of cerebrospinal fluid leak in 7% of patients. The midcervical spine approached by ACDF had better clinical outcomes equivalent to the majority of modifications even in multiple-level pathologies. The transsternal approach had provided greater access and stability to the cervicothoracic junction with minimal morbidity. **Conclusion:** The anterior cervical approach can address the majority of cervical pathologies. They provide adequate corridor from craniovertebral junction to T4 with minimal morbidity, thus providing a good clinical outcome.

**Keywords:** Anterior cervical approach, cervical spine, cervical spondylotic myelopathy, corpectomy

Point of view: The anterior approach to the cervical spine has been the bedrock of most surgical procedures of this region, and any neurosurgeon must have an overview of this technique with a short learning curve and reproducible results. We attempt to define the indications, techniques, results, complications, and tips in this short review, with an emphasis on evidence based management.

## Introduction

Based on anatomical concepts, anterior approaches to the cervical spine for various cervical spine pathologies can be categorized into transoral, anterolateral cervical, and split manubrium approaches.<sup>[1-4]</sup> These anterior approaches, along with the minimally invasive techniques, provide the anterior corridor to the cervical spine pathologies. The transoral approach, although gradually going out of vogue, remains a vital cog to deal with congenital and pathological abnormalities of

the craniovertebral junction (CVJ) region. More caudally, the manubrium split has been utilized with significant effect to approach the lower cervical spine up to the T4 level. While using only the manubrium split, we can access the upper thoracic and lower cervical vertebrae while avoiding the morbidity of a sternal split.<sup>[5]</sup> More recently, in expert and experienced hands, the endoscopic approach for discectomy and corpectomy of the cervical spine has expanded the surgeon's armamentarium in carefully selected cases [Table 1]. The present article provides an overview of the published literature and the technical nuances of approaching the anterior cervical spine effectively and safely.

## Methodology

A PubMed/Medline search was conducted to include studies completed until January 2020 and exclude systematic reviews and meta-analysis. They have been categorized into the following subgroups [Table 2 and Figures 1-6].

**Kirit Arumalla,  
Hanish Bansal<sup>1</sup>,  
Jigarsingh Jadeja<sup>2</sup>,  
Aman Batish<sup>3</sup>,  
Harsh Deora,  
Manjul Tripathi<sup>3</sup>,  
Sandeep Mohindra<sup>3</sup>,  
Sanjay Behari<sup>4</sup>**

*Department of Neurosurgery,  
National Institute of Mental  
Health and Neurosciences,  
Bengaluru, Karnataka,  
<sup>1</sup>Department of Neurosurgery,  
Dayanand Medical College,  
Ludhiana, Punjab, <sup>2</sup>Department  
of Neurosurgery, Gokul  
Hospital, Rajkot, Gujarat,  
<sup>3</sup>Department of Neurosurgery,  
Post-Graduate Institute  
of Medical Education and  
Research, Chandigarh,  
<sup>4</sup>Department of Neurosurgery,  
Sanjay Gandhi Post-Graduate  
Institute of Medical Sciences,  
Lucknow, Uttar Pradesh, India*

## Address for correspondence:

*Dr. Harsh Deora,  
Department of Neurosurgery,  
National Institute of Mental  
Health and Neurosciences,  
Bengaluru - 560 029,  
Karnataka, India.  
E-mail: demo5601@gmail.com*

## Access this article online

**Website:** www.asianjns.org

**DOI:** 10.4103/ajns.AJNS\_313\_20

## Quick Response Code:



This is an open access journal, and articles are distributed under the terms of the Creative Commons Attribution-NonCommercial-ShareAlike 4.0 License, which allows others to remix, tweak, and build upon the work non-commercially, as long as appropriate credit is given and the new creations are licensed under the identical terms.

For reprints contact: WKHLRPMedknow\_reprints@wolterskluwer.com

**How to cite this article:** Arumalla K, Bansal H, Jadeja J, Batish A, Deora H, Tripathi M, *et al.* Anterior approach to the cervical spine: Elegance lies in its simplicity. Asian J Neurosurg 2021;16:669-84.

**Submitted:** 24-Jun-2020

**Revised:** 19-Jul-2020

**Accepted:** 06-Jul-2021

**Published:** 18-Dec-2021

**Table 1: Overview of the anterior approaches to the cervical spine**

Level of cervical spine	Type of anterior approach	Advantages	Disadvantages
C1–C2	Transoral	Provides access to largely inaccessible pathologies and anatomical zones Relatively direct approach Midline approach Shorter learning curve	Oral complications Infections Postoperative care and feeding Wound healing CSF oral fistula
C2–C7	Anterolateral cervical	Reliable and reproducible Follows anatomical plane of dissection Minimal chance of injury to vital structures	Esophageal and tracheal compression/injury Horner's syndrome Strictly midline, difficult to deal with lateral pathologies
C7–T4	Transmanubrium	Provides anterior access to upper thoracic and lower cervical spine Avoids morbidity of sternal split	Window of surgery is limited Midline approach Vital structures injury Lung infections

CSF – Cerebrospinal fluid

**Table 2: Inclusion criteria for various categories included in the study**

Category	Inclusion criteria
Transoral and trans-sternal	Case series >10 patients Clinical follow-up available Follow-up time not defined due to limited number of case series
Anterior cervical discectomy and fusion case series	Case series with >100 patients Case series published from January 2005 till January 2020 Clinical follow-up period of minimum 2 years
Case series of anterior cervical Discectomy and fusion versus anterior cervical corpectomy and fusion	Case series >10 patients comparing ACDF versus ACCF Clinical follow-up available Clinical follow-up period of minimum 2 years
Case series of ACDF versus posterior cervical foraminotomy	Case series >10 patients comparing ACDF versus posterior cervical foraminotomy Clinical follow-up available Clinical follow-up period of minimum 2 years
Case series comparing compared ACDF versus cervical arthroplasty	Case series >10 patients comparing ACDF versus arthroplasty Clinical follow-up available Clinical follow-up period of minimum 2 years

ACDF – Anterior cervical discectomy and fusion; ACCF – Anterior cervical corpectomy and fusion

1. MeSH keyword of “transoral,” “trans-sternal,” approaches, and case series higher than 10 patients with clinical outcomes reported included in view of limited number of the series
2. The remaining categories included studies that had a minimum follow-up of 2 years
3. MeSH keyword of “anterior cervical discectomy and fusion” was used to select all case series from 2005 till January 2020 with patients greater than 100
4. Studies that compared ACDF versus ACCF using MeSH word of “anterior cervical discectomy and fusion” AND and OR “anterior cervical corpectomy and fusion”
5. Studies that compared ACDF versus posterior cervical foraminotomy using MeSH keyword of “anterior cervical discectomy and fusion” AND and OR “posterior cervical foraminotomy”
6. Studies that compared ACDF versus cervical arthroplasty using MeSH keyword of “anterior cervical discectomy and fusion” AND and OR “cervical arthroplasty.”

## Results

Literature search from PubMed database for the transoral cervical spine found 9 case series relevant to the study [Table 3].<sup>[6-14]</sup> The transoral approach has been found to be effective in treating compression up to C3 level of the cervical spine in 94% of patients; however, it is associated with complications such as cerebrospinal fluid (CSF) leak in 7%, wound dehiscence, and requirement of posterior fusion for additional stability, thus rarely being performed in recent times. Next search was done for transmanubrial approach to cervical spine and it found seven case series appropriate for the study [Table 4].<sup>[15-21]</sup> The transmanubrial approach is

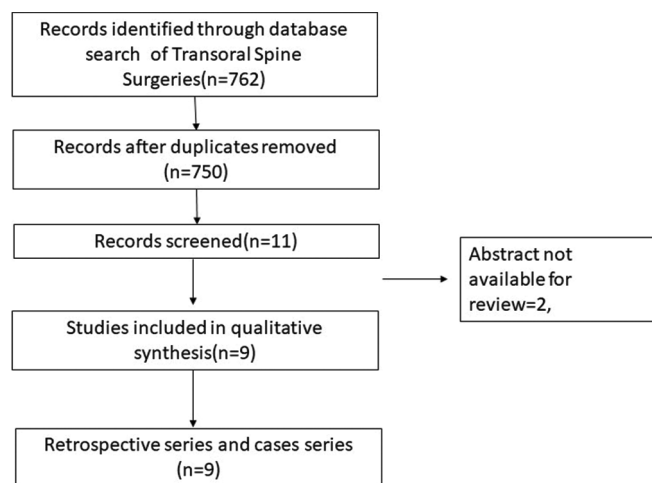

Figure 1: PRISMA chart depicting transoral surgeries

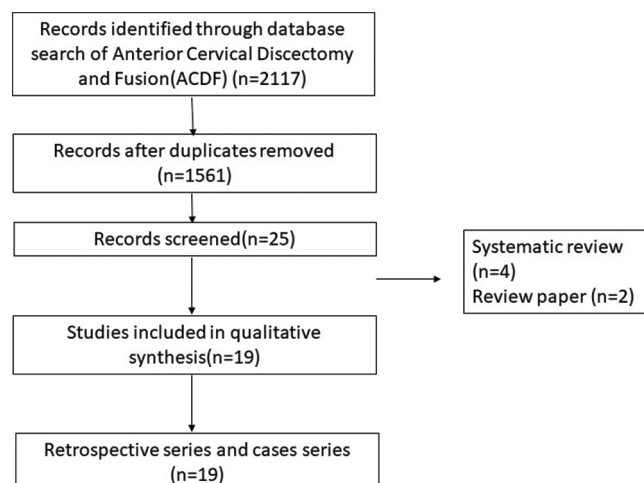

Figure 2: PRISMA chart for the case series of anterior cervical discectomy and fusion

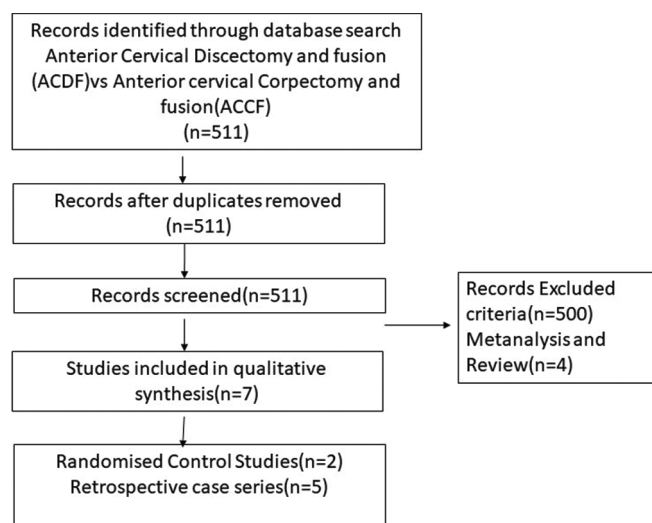

Figure 3: PRISMA chart depicting the case series comparing anterior AC12 cervical discectomy and fusion and anterior cervical corpectomy and fusion

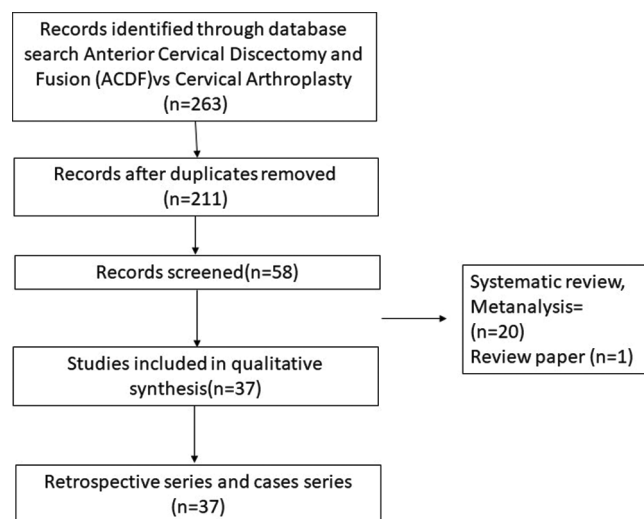

Figure 4: PRISMA chart depicting anterior cervical discectomy and fusion versus anterior cervical disc arthroplasty

mainly indicated for the lesion of the cervicothoracic region providing an access for fusion with rare complications of transient recurrent laryngeal palsy in 0.8% of them. The next search was directed toward the more common anterolateral approaches of the cervical spine and categorized into subgroups. The first subgroup focused on case series of ACDF from 2005 till 2020 and found 19 case series eligible for the review [Table 5].<sup>[22-40]</sup> The ACDF is effective up to three levels with neurological improvement in 85%–95% of the patients. The post - operative complications include transient dysphagia, hoarseness of voice in upto 3% patients, adjacent segment disease in 10%, pseudoarthrosis in 3% and CSF leak and wound hematoma in less than 0.5% patients. The second subgroup comparing the ACDF versus cervical arthroplasty found 37 articles eligible [Table 6].<sup>[41-77]</sup> This subgroup analysis showed that all patients have significant improvement in the neck and arm pain score in the arthroplasty group compared to ACDF with lesser rates of adjacent segment disease in the arthroplasty group. The third subgroup, which

compared ACDF versus cervical foraminotomy, found 6 studies appropriate [Table 7].<sup>[78-83]</sup> The cervical foraminotomy is said to be equally effective as the ACDF in alleviating radicular pain; however, it has higher rate of recurrence up to 6% versus 4% in ACDF. The last subgroup was directed toward multiple-level cervical pathology and addressed the question if ACDF was better than anterior corpectomy and fusion. We found 7 articles among 511 articles eligible to the study [Table 8].<sup>[84-90]</sup> There is no difference in the clinical outcomes and complication between the groups, except radiological Cobb angle better in ACDF compared to anterior cervical corpectomy and fusion.

## Discussion

### Transoral approach

The cranial base and upper cervical spine can be approached via the transoral–transpharyngeal route. Although it provides a small corridor, it can be used for

**Table 3: A review of some of the larger recent series of transoral approach with complications and outcomes**

Author and year	Number of cases	Complications	Outcomes	Levels fused	Remarks	Follow-up
Crockard <i>et al.</i> (1986) <sup>[6]</sup>	68	Vertebral artery injury-1, cord damage-1 Palatal dehiscence-2 CSF leaks-6	61 (90%) improved, 3 (4%) deteriorated, 1 died	Occipito-C2/C3 fusion	Transoral decompression relieve ventral compression in rheumatoid arthritis	-
Hadley <i>et al.</i> (1989) <sup>[7]</sup>	53	5.6% wound dehiscence with CSF leak	94% neurological improvement	Occipito-C3 levels	Good result for ventral pathology	2 years
Dickman <i>et al.</i> (1992) <sup>[8]</sup>	27	None	22 (81%) improved, 5 (19%) stabilized	9 (33%) fusion of C1–C2, 10 (37%) occipitocervical fusion	Transoral decompression relieves decompression and fusion required in >70% patients and 90% of rheumatoid arthritis patients	14 months
Tuite <i>et al.</i> (1996) <sup>[9]</sup>	27	Neurological deterioration-4 (15%), CSF leak-2, wound infection-3, palatal fistula-2	9 (33%) improved, 4 (15%) worse, 15 (52%) remained same	Occipito-C3/C5/T4 (1 patient)	Transoral surgery in congenital diseases requires less extensive surgery compared to oncological condition but associated with worse neurological outcomes	4.6 years
Jain <i>et al.</i> (1999) <sup>[10]</sup>	74	Pharyngeal wound sepsis leading to dehiscence (20.3%) and hemorrhage (4%), velopharyngeal insufficiency (8.1%), CSF leak (6.7%) and inadequate decompression (6.7%)	26 (55.3%) showed improvement from their preoperative status while 14 (29.8%) demonstrated stabilization of their neurological deficits. 7 (14.9%) of them deteriorated	C1-2-3	TOD is logical and effective in relieving ventral compression due to craniovertebral junction anomalies; it carries the formidable risks of instability, incomplete decompression, neurological deterioration, CSF leak, infection and palatopharyngeal dysfunction	3–24 months
Menezes (2008) <sup>[11]</sup>	28	Wound dehiscence 2, velopalatine insufficiency 5, retropharyngeal infection 1	Neurological improvement in all patients	C1, C2, and C2–3 disc pathology	Indicated in irreducible pathology	-
Mouchaty <i>et al.</i> (2009) <sup>[12]</sup>	53	2 mortality, 8 patients had morbidity – CSF leak, wound dehiscence, meningitis	51 patients had improvement	C1, C2	Indicated in severe BI	4–96 months
Shousha <i>et al.</i> (2014) <sup>[13]</sup>	139	3.6% wound infection early, late in 1 patient	94% neurological improvement	-	Postoperative infections higher in rheumatic disease group	4.5 years
Elbadrawi and Elkhateeb (2017) <sup>[14]</sup>	20	CSF leak wound dehiscence	Improvement in VAS and Nurick score	C2	Safe and effective surgical method for the direct decompression of ventral midline extradural compressive disease of the craniovertebral junction	29.4±3.8 months

VAS – Visual analog scale; CSF – Cerebrospinal fluid

drainage of an abscess, biopsies, and small tumor surgeries. Additional maxillectomy and mandibulotomy can be added when surgery is aimed at complete resection of low-grade

malignant tumors of the skull base. Thus, an anatomical classification follows: transoral approach including or excluding maxillary osteotomy, with or without

**Table 4: Review of the larger series reported with the transmanubrial approach along with complications and outcomes**

Author and year	Number of cases	Complications	Outcomes	Levels fused	Remarks
Xiao (2007) <sup>[15]</sup>	28	11 patients had bradycardia and hypotension, 3 had recurrent laryngeal nerve paresis	Improvement in pain and neurological symptoms in all	C7–T4	On the right side, its easier approach than left due to thoracic duct
Liu <i>et al.</i> (2009) <sup>[16]</sup>	11	1 patient had recurrent laryngeal nerve palsy, 1 patient had chyle leak	Improvement in incomplete cord injury and radiculopathy	C6–T2	Adequate access to upper cervical region
Falavigna <i>et al.</i> (2009) <sup>[17]</sup>	14	Hematoma - 1 Dysphonia - 1	Improvement in all patients	C7–T4	C7 corpectomy and C7–T1 intervertebral disc herniation, a transcervical approach without the manubriotomy was indicated; when a T1 and/or T2 corpectomy was necessary, the transmanubrial approach usually was necessary in order to provide a good working space to perform a corpectomy and reconstruction
Jiang <i>et al.</i> (2010) <sup>[18]</sup>	16	1 patient hoarseness of voice	8 patients had neurological improvement	C7–T4	It leads to better visualisation
Zengming <i>et al.</i> (2010) <sup>[19]</sup>	54	-	Improvement in radiculopathy and myelopathy	C7–T4	Adequate access to spine and immediate stability
Park <i>et al.</i> (2015) <sup>[20]</sup>	13	Chylothorax - 1 Hoarseness of voice - 2	Improvement in VAS and Frenkel	C7–T3	The transmanubrial approach for CTJ lesions can achieve favorable clinical outcomes by providing direct decompression of lesion and effective reconstruction
Mihir <i>et al.</i> (2006) <sup>[21]</sup>	28	Left recurrent laryngeal nerve palsy 2 cases	Improvement in neurological deficits	C7–T4	Safe approach for stabilization of anterior spine

VAS – Visual analog scale; CTJ – Cervicothoracic junction

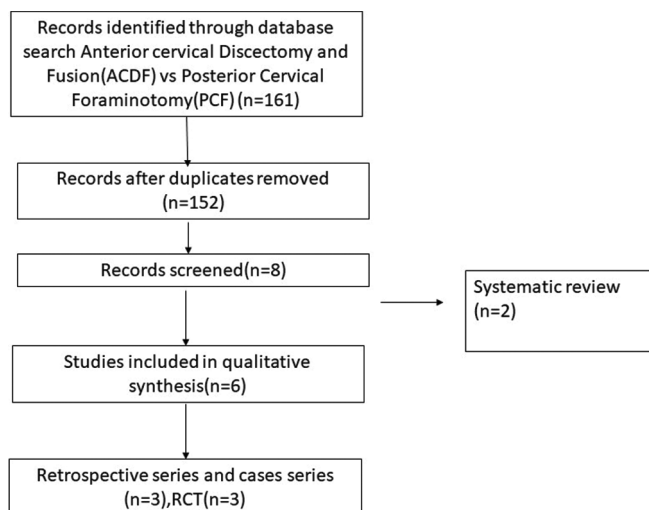**Figure 5: PRISMA chart comparing anterior cervical discectomy and fusion versus posterior cervical foraminotomy**

palatotomy, and the combined approach with transoral and transmandibular associated with displacement of the mandible (mandibular swing transcervical and bilateral mandibular osteotomies).

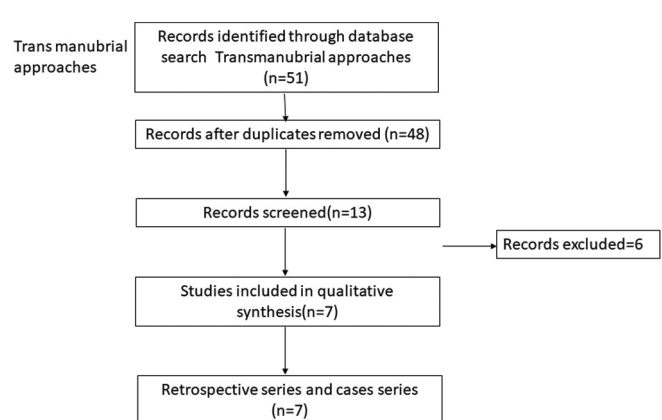**Figure 6: PRISMA chart comparing transmanubrial approaches**

### Surgical anatomy and preparation for the transoral approach

The key to understanding this approach lies in understanding the anatomy of two main structures: the pharyngeal wall and the vertebral artery. The pharyngeal wall consists of mucosa, under-lying prevertebral fascia, retropharyngeal space which



**Table 5: Review of the large anterior cervical discectomy series with results and complications**

Author and year	Number of cases	Complications	Outcomes	Levels fused	Follow-up (months)
Marotta <i>et al.</i> , 2011 <sup>[22]</sup>	167	20% adjacent segment disease	Significant improvement in NDI, VAS score postoperative	Single level	60
Lu <i>et al.</i> , 2013 <sup>[23]</sup>	150	No difference in dysphagia in both groups with slight increase in pseudarthrosis in allograft group	Significant decrease in Nurick score compared to preoperatively, however, no difference with addition of r-BMP	Multiple levels up to 4 levels	35
Klingler <i>et al.</i> , 2014 <sup>[24]</sup>	109	10% subsidence in follow up	VAS, NDI significant better in follow-up with no significant difference between PEEK cage and PMMA cage	70% single-level, 30% 2-level	29
Li <i>et al.</i> , 2017 <sup>[25]</sup>	138	1.5% EDH, hoarseness, dysphagia 7.4%, infection, subsidence 9.8% in cage versus 7.4% in cage+plate	Significant improvement in SF-36, VAS, NDI, JOA score in all group	Up to 4 levels performed	26
Zigler <i>et al.</i> , 2016 <sup>[26]</sup>	186	Adjacent segment disease high in 2-level group compared to single level	Significant improvement in NDI, VAS, SF-12 score	Single and 2 levels	60
Tasiou <i>et al.</i> , 2017 <sup>[27]</sup>	114	CSF leak, dysphagia, recurrent laryngeal nerve palsy, trachea-esophageal fistula, implant failure	Earlier assessment of perioperative complications – better results	Both single- and multiple-level discs	42.5
Burkhardt <i>et al.</i> , 2018 <sup>[28]</sup>	122	Rate of adjacent segment disease is 10%, 8% postoperative dysphagia	89.3% had high rate of radicular pain relief	64% single-level, 33% two-level, 3.3% 3-level	300
Grasso and Landi, 2018 <sup>[29]</sup>	100	2% dysphagia experienced	VAS, improved significantly immediate after surgery and continue till the last follow-up	73% one-level, 27% 2-level	84
Tumialán <i>et al.</i> , 2019 <sup>[30]</sup>	135	2.3% transient laryngeal nerve palsy	88% had improvement with return to work	76% single-level, 24% 2-level	48
Mullins <i>et al.</i> , 2018 <sup>[31]</sup>	1123	3.6% had complication	VAS and clinical improvement seen significantly in all groups	40% single-level, 34% 2-level, 22% 3-level, 3% 4-level	25
He <i>et al.</i> , 2018 <sup>[32]</sup>	104	4% complication in zero profile device and 17% of ACDF	Clinical improvement significant in both groups with no difference between	Multiple levels	24
Muzevic <i>et al.</i> , 2018 <sup>[33]</sup>	154	-	80% had clinical improvement	One to multiple levels	24
Yu <i>et al.</i> , 2018 <sup>[34]</sup>	247	Greater incidence of subsidence in nonfixed system	VAS and clinical outcomes improvement significant and no different between standalone cage versus fusion with cage and plate	One or two level	24
Butterman 2018 <sup>[35]</sup>	159	10% pseudarthrosis and 21% adjacent segment disease	85%–95% improvement in neurological outcome	Single to 2 levels	120
Lee <i>et al.</i> , 2018 <sup>[36]</sup>	167	5 cases pseudarthrosis	VAS of arm pain better in uncinat process removal compared to nonremoval	Single and 2 level	31.4
Yang <i>et al.</i> , 2019 <sup>[37]</sup>	134	4% have dysphagia	VAS and NDI reduced postoperatively	2	29.68
Shin, 2019 <sup>[38]</sup>	165	20% adjacent segment disease	VAS and NDI reduced postoperatively at all levels but lesser in 3-level discectomy	Up to 3 levels	31.9
Basques <i>et al.</i> , 2019 <sup>[39]</sup>	379	20% adjacent segment disease	VAS and NDI improvement after surgery, but longer duration of radiculopathy poor improvement	45% two-level, 30% single-level, and 25% 3-level	28.2
Shousha <i>et al.</i> , 2019 <sup>[40]</sup>	2078	0.9% hematoma, dysphagia, and cage subsidence seen	VAS and NDI improved significantly, however reoperation rate higher in long-segment group	40% single-level, 40% two-level, and 20% multiple-levels	37.8

NDI – Neck disability index; VAS – Visual analog scale; SF-12 – Short Form 12; JOA – Japanese Orthopaedic Scale; ACDF – Anterior cervical discectomy and fusion; PEEK – Polyether ether ketone; PMMA – Polymethyl methacrylate; EDH – Epidural hematoma; r -BMP – Recombinant human bone morphogenetic protein-2

**Table 6: Studies comparing anterior cervical discectomy and fusion versus cervical disc arthroplasty**

Study	Design	Country	n (CDA/ACDF)	Age (years)
Porchet and Metcalf (2004) <sup>[41]</sup>	RCT	Switzerland	27/28	44
Mummaneni <i>et al.</i> (2007), Burkus <i>et al.</i> (2010, 2014), Gornet <i>et al.</i> (2019) <sup>[42-45]</sup>	RCT	USA	275/265	43.5
Nabhan <i>et al.</i> (2007, 2011) <sup>[46,47]</sup>	RCT	Germany	20/21	44
Murrey <i>et al.</i> (2008, 2009), Delamarter <i>et al.</i> (2010), Kelly <i>et al.</i> (2011), Kesman <i>et al.</i> (2012), Zigler <i>et al.</i> (2013), Zigler <i>et al.</i> (2013) <sup>[48-54]</sup>	RCT	USA	103/106	42.5
Sasso <i>et al.</i> (2007, 2008, 2011) <sup>[55-57]</sup>	RCT	USA	242/241	44.7
Riina <i>et al.</i> (2008) <sup>[58]</sup>	RCT	USA	10/9	39
Riew <i>et al.</i> (2008) <sup>[59]</sup>	RCT	USA	59/52	45
Heller <i>et al.</i> (2009) <sup>[60]</sup>	RCT	USA	106/93	44.5
Cheng <i>et al.</i> (2009, 2011) <sup>[61,62]</sup>	RCT	USA	41/42	47.2
Mcafee <i>et al.</i> (2010) <sup>[63]</sup>	RCT	USA	151/100	44.5
Coric <i>et al.</i> (2011) <sup>[64]</sup>	RCT	USA	136/139	44
Zhang <i>et al.</i> (2012) <sup>[65]</sup>	RCT	China	60/60	44.8/45.6
Vaccaro <i>et al.</i> (2013) <sup>[66]</sup>	RCT	USA	236/144	44
Davis <i>et al.</i> (2013, 2015) <sup>[67,68]</sup>	RCT	USA	225/105	45.7
Phillips <i>et al.</i> (2013, 2015) <sup>[69,70]</sup>	RCT	USA	163/130	45.3/43.7
Rozankovic <i>et al.</i> (2017) <sup>[71]</sup>	RCT	Croatia	51/50	49
Qizhi <i>et al.</i> (2016) <sup>[72]</sup>	RCT	China	14/16	64.2
Zhang <i>et al.</i> (2014) <sup>[73]</sup>	RCT	USA	55/56	44.8
Hisey <i>et al.</i> (2014, 2015) <sup>[74,75]</sup>	RCT	USA	164/81	43.5
Skeppholm (2015) <sup>[76]</sup>	RCT	Sweden	73/80	42.2
Jacksont <i>et al.</i> (2016) <sup>[77]</sup>	RCT	USA	179/81 (single level), 231/105 (2 level)	-

CDA – Cervical disc arthroplasty; ACDF – Anterior cervical discectomy and fusion; RCT – Randomized controlled trials

**Table 7: Comparison of the posterior foraminotomy versus anterior cervical discectomy for a single level radiculopathy**

Study	Design	Country	Number of cases	Surgical levels	Follow up	Mean age (years)	Outcome criteria	Clinical outcome (ACDF vs PCF)
Ruetten <i>et al.</i> <sup>[78]</sup>	RCT	Germany	ACDF: 86 PCF: 89	Single-level	2 years each	43	VAS, German version NASS, Hilibrand criteria	$P>0.05$
Herkowitz <i>et al.</i> <sup>[79]</sup>	RCT	USA	ACDF: 17 PCF: 16	Single-level	4.2 years	ACDF: 43, PCF: 39	Relief of pain and weakness	94% versus 75% ( $P>0.05$ )
Wirth <i>et al.</i> <sup>[80]</sup>	RCT	USA	ACDF: 25 PCF: 22	Single-level	60 months each	ACDF: 41.7, PCF: 43.8	Incidence of pain relief	96% versus 100% ( $P>0.05$ )
Selvanathan <i>et al.</i> <sup>[81]</sup>	RCoS	UK	ACDF: 150 PCF: 51	N/A	ACDF: 24±1.4 months PCF: 25±1.2 months	ACDF: 48, PCF: 50	NDI VAS neck and arm	$P>0.05$
Korinith <i>et al.</i> <sup>[82]</sup>	RCoS	Germany	ACDF: 124 PCF: 168	Single-level	72.1±25.9 months	ACDF: 45.9±8.2, PCF: 46.9±10.4	Success rate (Odom I+II)	93.6% versus 85.1% ( $P<0.05$ )
Alvin <i>et al.</i> <sup>[83]</sup>	RCoS	USA	ACDF: 45 PCF: 25	Single-level	3 years	ACDF: 49.3±9.6, PCF: 46.5±11.32	VAS, PDQ, PHQ-9, EQ-5D	$P>0.05$

NASS – North American spine society; EQ-5D – EuroQol-5 dimensions; NDI – Neck disability index; PCF – Posterior cervical foraminotomy; PDQ – Pain disability questionnaire; PHQ – Patient health questionnaire; RCoS – Retrospective comparative study; RCT – Randomized controlled trial; VAS – Visual analog scale; EQ-5D – Euro QoL5 dimensional; ACDF – Anterior cervical discectomy and fusion; N/A – Not applicable

contains pharyngeal branches from the carotid artery and pharyngeal veins, pharyngeal veins in between them. Prevertebral fascia with prevertebral musculature containing longus capitis and longus cervicis muscles lies posterior to it. On retraction of the prevertebral muscles, the anterior longitudinal ligament is seen which continues as atlanto-occipital

membrane connecting the foramen magnum to the anterior arch of the atlas.

The vertebral artery runs through the transverse foramina of the cervical spine, from C5 to C2, and then runs posterolaterally to enter C1 transverse foramen. The artery will then line the vertebral artery groove,

**Table 8: Comparison of outcomes of anterior cervical discectomy and fusion versus corpectomy and fusion in cases of cervical myelopathy**

Study (year)	Design	Sample size	Mean age (years)	Gender (male/female)	Mean follow up (months)
Oh <i>et al.</i> (2009) <sup>[84]</sup>	RCT	ACCF: 17 ACDF: 14	ACCF: 55.12 ACDF: 52.64	16/15	ACCF: 27.33 ACDF: 24.9
Yu <i>et al.</i> (2007) <sup>[85]</sup>	RCT	ACCF: 20 ACDF: 20	ACCF: 53.1 ACDF: 52.75	ACCF: 14/6 ACDF: 15/5	N/A
Liu <i>et al.</i> (2011) <sup>[86]</sup>	RCoS	ACCF: 23 ACDF: 23	ACCF: 54.4 ACDF: 56.5	ACCF: 18/5 ACDF: 16/7	ACCF: 31 ACDF: 29
Park <i>et al.</i> (2010) <sup>[87]</sup>	RCoS	ACCF: 52 ACDF: 45	ACCF: 49.4 ACDF: 49.3	ACCF: 30/22 ACDF: 17/28	ACCF: 23.3 ACDF: 25.7
Wang <i>et al.</i> (2001) <sup>[88]</sup>	RCoS	ACCF: 20 ACDF: 32	ACCF: 51.5 ACDF: N/A	27/25	43.2
Yu <i>et al.</i> (2012) <sup>[89]</sup>	RCoS	ACCF: 48 ACDF: 62	ACCF: 59.3 ACDF: N/A	65/45	32
Jia <i>et al.</i> (2012) <sup>[90]</sup>	RCoS	ACCF: 36 ACDF: 31	ACCF: 48.83 ACDF: 49.12	ACCF: 21/15 ACDF: 17/14	ACCF: 28.96 ACDF: 26.81

ACDF – Anterior cervical discectomy and fusion; ACCF – Anterior cervical corpectomy and fusion; RCoS – Retrospective comparative study; RCT – Randomized controlled trail; N/A – Not applicable

which is located on the posterosuperior aspect of the atlas before finally entering the foramen magnum. An important aspect to be remembered while drilling the C1 arch is the anteromedial location of C2 with respect to C1.

### Pathologies

The earlier case series<sup>[6,7]</sup> reported that majority of surgeries were performed for pathologies such as basilar invagination with brainstem compression and odontoid fractures. Later series<sup>[13,14]</sup> suggested its utility in rheumatoid arthritis pannus excision, surgically treatable tumors, and infections such as Koch's spine, fungal infections of the clivus, and upper cervical spine.

### Clinical evaluation before transoral approach

Specific issues particular to this approach need careful evaluation [Table 9].

### Positioning and preparation

The patient is placed in the supine position and intubated with preferably fiber-optic scope. The neck is placed in mild extension on horseshoe clamp and traction in applied. Neuromonitoring with motor evoked potentials and somatosensory potential monitoring should be used if available. Oral wash with chlorhexidine gluconate is done, and intravenous antibiotic covering aerobic and anerobic organisms is given. A self-retaining oral retractor such as Davis–Crowe or Spetzler–Sonntag transoral retractor is placed over the teeth and expanded to keep the mouth and tongue open. This tongue retraction is released intermittently every 30 min to relieve venous compression.

### Operative steps

The soft palate is divided from the hard palate in the midline preserving uvula. The posterior pharyngeal mucosa is infiltrated with 1% lidocaine in 1:100,000 epinephrine and

divided by taking a midline incision from the base of the clivus to the upper border of the third Cervical vertebra. The anterior tubercle of C1 may help in identifying the midline. Pharyngeal mucosa and longus coli and longus capitis musculature are elevated together as a single myomucosal flap and retracted using Crockard retractors. The anterior longitudinal ligament is dissected subperiosteally from the clivus and bodies of C1–C3.

This approach gives a lateral exposure of roughly 15–20 mm, either side of midline extending from the inferior part of clivus to the C3 body. Further lateral exposure increases the risk to the Eustachian tube orifice, hypoglossal nerve, vidian nerve, and carotid artery.<sup>[91]</sup> The maximum amount of bone that can be drilled safely is from midline 11 mm at the foramen magnum and 14 mm at the lower border of the axis.<sup>[92]</sup> Following the drilling of the anterior arch of C1, the odontoid is drilled from above downward. This avoids leaving a free-floating fragment of the dens as it is always attached at its base. Any additional soft tissue or apical and transverse ligaments can be removed. Wound closure proceeds sequentially using monofilament 2-0 suture in an intermittent pattern. Immediate posterior stabilization is preferred in the same sitting [Figure 7].

### Outcomes [Table 3]<sup>[6-14]</sup>

The analysis of our case series shows that patients who had ventral compression over the cervical spine had a good outcome in 35%–95% of patients and required stabilization in a majority of them.

### Complications

Specific unique complications to this approach are present and must be kept in mind [Table 10].



**Table 9: Checklist of examinations before transoral approach**

Area	Review for
Dental hygiene	Dental caries- nidus of infection
Loose teeth	Put dental guards or remove the loose tooth
Lower cranial nerves	Look for Gag reflex Uvula – central or pushed to one side Swallowing impaired leading to malnutrition Consent for tracheostomy
Mouth opening	Jaw excursion should be at least 2.5 cm
Infection	Look for temporomandibular joint stiffness Prophylactic antibiotic coverage Preoperative culture swabs
Airway	Review for oro-tracheal versus nasotracheal intubation Especially in cases that may need prolonged ventilation

**Table 10: Complications of the transoral approach**

Complication	Management
CSF leak	Avoid if possible Avoid aggressive resection of pannus Primary repair using graft Lumbar drain placement
Tongue swelling	Re-exploration and repair Keep endotracheal tube for 24 h to avoid respiratory distress
Infection	Preoperative nasogastric tube for draining gastric contents Feeding after 48–72 h Antibiotics for min 3 days
Wound breakdown	Tension-free closure Periodic wound inspection
Nutrition	High-protein diet Preoperative optimization
CSF – Cerebrospinal fluid	

### Potential limitations

#### Instability

The approach involves resection of anterior arch of C1, C2, tectorial membrane, anterior longitudinal ligament which can lead to instability; thus, fusion was done in same setting by Crockard *et al.*<sup>[93]</sup> Dickman *et al.*<sup>[8]</sup> observed that instability in congenital Atlantoaxial-Dislocation is less frequent when compared to rheumatoid or traumatic dislocations and requires fixation in 45% of cases.

#### Inadequate decompression

The maximum lateral exposure is limited to 3–4 cm due to critical structures involved laterally.<sup>[10]</sup> A palatal split or open-door maxillotomy<sup>[9]</sup> facilitates rostral exposure of the

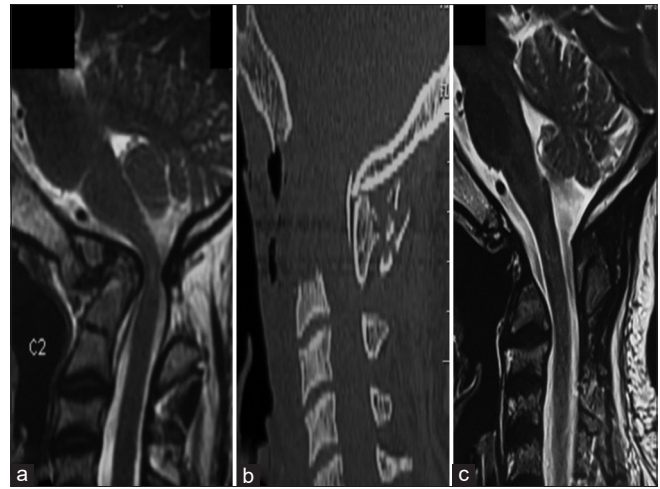

**Figure 7:** (a) Magnetic resonance imaging T2-weighted sagittal images showing atlantoaxial dislocation with retroflexed odontoid, causing compression of the cervical cord along with cord signal changes. (b and c) Postoperative sagittal computed tomography and magnetic resonance imaging T2-weighted images showing decompression of the cervical cord with transoral decompression of the odontoid

clivus,<sup>[9,94]</sup> and median labiomandibular glosotomy<sup>[9]</sup> helps in caudal exposure. The dural bulge seen after excision of the tectorial membrane marks the endpoint of anterior decompression in transoral surgery.

#### Neurological deterioration

Tuite *et al.*<sup>[9]</sup> showed that neurological morbidity is proportional to the severity of preoperative neurological deficits. These can be explained by repeated trauma, which leads to gliosis of anterior horn cell, gracile, and cuneate nuclei and demyelination of the white fiber tracts.<sup>[94,95]</sup> During surgery, hypoxia secondary to venous stasis or vertebral or spinal arteries injury can worsen it.<sup>[96-98]</sup>

#### Cerebrospinal fluid leak

Dural imploding over the tip of the odontoid is responsible for most of the cases of dural breach. Pásztor<sup>[99]</sup> recommended the use of a diamond drill instead of a steel drill while approaching a deeper part of the dens to prevent injury to a posterior longitudinal ligament or the dura if the dens is breached. Drilling the dens from its base as a whole piece is facilitated due to lower bone mass strength of up to 55% compared to the rest of the axis. The posterior cortex of the dens was separated from the posterior longitudinal ligament and dura, followed by the removal of its apex. A Valsalva maneuver has to be performed to confirm the CSF leak if present.<sup>[100]</sup>

#### Pharyngeal sepsis

Transoral surgery is based on the belief that oral mucosa is resistant to local bacteria flora. However, the evidence is contrary to belief. Jain *et al.*<sup>[10]</sup> in a series of 74 patients demonstrated a high incidence of wound sepsis and dehiscence despite adequate antibiotics and layered wound closure. The various reasons are already infected

oral cavity, superinfection with *Candida* and anaerobic organisms, retropharyngeal hematoma due to deviation from the midline, and excessive usage of cautery for longus colli dissection. Decreased oral intake in the postoperative period impairs wound healing. This can be prevented by midline approach, avoid excessive debris, obliteration of retropharyngeal cavity with fat, and opening caudal end of the suture to prevent hematoma formation. Early ambulation of the patients prevents saliva pooling at the apex of the incision, which is a relatively weaker point.<sup>[101]</sup>

### Rhinolalia and regurgitation

The soft palate may need to be resected to approach the lower clivus and thus may predispose to nasal regurgitation. Rhinolalia and palatal wound dehiscence can be treated with secondary suturing of the wound. Nasal intonation and dysphagia can be due to scarred pharynx, large dead space in the posterior pharyngeal wall, leading to abnormal palatal and pharyngeal closure, or lower cranial nerve deficits. Corrective measures such as palatal prosthesis or pharyngoplasty<sup>[9]</sup> can be done.

### Anterolateral approach

This is the more common approach to the anterior cervical spine, particularly C3–T1 vertebral bodies, introduced by Robinson and Smith<sup>[1]</sup> and modified later by Southwick and Robinson.<sup>[2]</sup>

Although there has been some disagreement regarding ACD versus posterior approach, it can be safely said that intervertebral disc disease remains the most common indication for it. Again, certain fractures are also best treated with the anterolateral approach. Burst fractures with or without retropulsion of the bone or disc fragments are probably best treated via the anterior route. Adequate decompression and stabilization can be achieved, leading to favorable results. However, flexion injuries with anterior displacement of one vertebra over the other with unilateral or bilateral facet locking may need posterior “unlocking” and supplementary fixation too. The most significant advantage, by far, of this approach, is the correction of kyphosis.

Various other neoplastic lesions may be amenable to anterior cervical approaches such as metastatic carcinoma or multiple myeloma, eosinophilic granuloma, and aneurysmal bone cyst. This may mainly be useful when the posterior elements have been destroyed, and anterior stabilization remains the only option.

Infections and inflammatory conditions such as rheumatoid arthritis, postlaminectomy swan neck deformity, and congenital abnormalities can also be corrected using this approach.

### Technique

#### Positioning and side

The patient is placed in the supine position on a horseshoe-shaped headrest and with a rolled towel placed

transversely in between the shoulder to allow slight extension of the neck. In general, the C2–C6 spine is approached from the right side.<sup>[102]</sup> Other considerations, such as prior surgery, local injury, or infection, guide the side of the approach. Intraoperative traction by Mayfield clamps or Garner–Wells tongs is used to allow for the interbody graft to fit in snugly and where some deformity correction is needed. The neck and head is stabilized with a head cushion. Preoperative level confirmation using a radiopaque marker is done, and the incision is taken at the middle of the level of surgery or cranial to it allowing retraction caudally.<sup>[103]</sup>

### Operative steps

A transverse skin crease incision of 3–5 cm in length is enough to expose 2–3-disc levels, whereas a longitudinal incision anterior to the sternocleidomastoid muscle is taken for the extensive procedure. A subplatysmal dissection is done to increase the exposure, followed by blunt dissection to reach the vertebral body. The trachea, esophagus and recurrent laryngeal nerve are retracted medially with carotid sheath retracted laterally. The retraction must be dynamic or fixed with airway pressure varying to protect the esophagus from pressure necrosis. The exposure can be extended superiorly up to C2–C3 level by ligating the middle thyroid veins<sup>[103]</sup> and inferiorly by transecting the omohyoid muscle. The longus colli are identified and dissected off on either side of the midline.

### Discectomy

After intraoperative confirmation of the level, discectomy is started following certain principles. First, the width of decompression is considered adequate only when both uncovertebral joints are seen covering a width of 15 mm. The only caveat while dissecting laterally an aberrantly medial vertebral artery might be encountered in the middle of the vertebral body, which may be 0.14 mm medial to the uncovertebral joint.<sup>[104]</sup> Second, the posterior annulus and the posterior longitudinal ligament are removed routinely to ensure all sequestered disc fragments have been removed [Figure 8].

The midcervical anterolateral approach deals with the majority of pathologies involving atraumatic dissection to the midcervical elements with minimal morbidity.

The review of the larger case series in Table 10 suggests that the symptoms improve significantly after ACDF. The additional removal of the uncinata process has a better outcome in the pain score of the arm.<sup>[36]</sup>

### Complications [Table 10]<sup>[22-40]</sup>

The reoperation rates have been reported by up to 4% (Liu). The complications include dysphagia, hematoma, and recurrent laryngeal nerve palsy, which are generally transient, which improve from an immediate postoperative rate of 9.4%–3.4% after 3 months.<sup>[25]</sup> Long-term

complications included pseudarthrosis and adjacent segment disease in 10%<sup>[94]</sup> after fusion.

#### Anterior cervical discectomy versus cervical disc arthroplasty [Table 5]<sup>[41-77]</sup>

In a systematic review by Xie, *et al.*,<sup>[105]</sup> cervical disc arthroplasty had better improvement in arm, neck pain score, decreased re-operation rate and adjacent segment disease compared to anterior cervical discectomy. However, the operative time was significantly higher in the arthroplasty group. The clinical improvement results were concordant with our analysis of the studies included.

#### Anterior cervical discectomy and fusion versus posterior foraminotomy [Table 6]<sup>[78-83]</sup>

With complications of adjacent segment disease in ACDF, there has been a debate if foraminotomy could give in similar clinical results in cervical radiculopathy. In a review by Liu *et al.*,<sup>[106]</sup> clinical outcomes of ACDF and posterior cervical foraminotomy were similar, with no statistical difference seen. The range of motion was compared in Alvin *et al.*,<sup>[83]</sup> where they found that operated segment had no motion in the ACDF group, while they had  $8.82^\circ \pm 6.65^\circ$  in the foraminotomy group. Although the complication rate in foraminotomy was lower, i.e., 4% versus 7% when compared to ACDF group, it was not significant. Despite the short-term advantages of foraminotomy, the resurgery rates are higher in the foraminotomy group, i.e., of 6% versus 4% compared to ACDF.<sup>[106]</sup> Thus, this establishes posterior cervical foraminotomy as one of the treatment modalities of radiculopathies with lower costs.

#### Multiple-level disease

In the review of the case series of ACDF, the surgery was performed up to two levels in 74%–93% cases;

however, certain case series have extended the use up to 4 levels.<sup>[23,25,27,31,40]</sup> These studies suggest that there has been no difference in outcome score when compared either to single- or two-level disease. However, in a study by Shin *et al.*,<sup>[38]</sup> they found a significant decrease in range of motion with an increasing number of fusion levels and increasing adjacent segment disease of 39% versus 14% (4 vs. 1 level) fusion. This finding was further complemented by the study by Shousha *et al.*,<sup>[40]</sup> where they found a higher reoperation rate in the long-segment group of 7% versus 5% in short-segment group mainly due to operative site hematomas and pseudarthrosis in them.

#### Anterior cervical discectomy and fusion versus anterior cervical corpectomy and fusion

Anterior cervical corpectomy was found to have better outcome with decreased complication rates over multilevel ACDF in treating multi-level disc pathologies.

Our review of the cases, as tabulated in Table 7,<sup>[84-90]</sup> found that there was no significant difference in clinical outcomes between the two groups. However, Wang *et al.*<sup>[107]</sup> reported that the Cobb angle of C2–C7 was increased by higher amounts in the ACDF group compared to the corpectomy group, owing to increase points of distraction. The ACDF group had a decreased incidence of graft subsidence, but the graft dislodgment rate was similar in both groups. The fusion rate is better in the ACDF group compared to the anterior cervical corpectomy group with no difference in the complication rate of pseudarthrosis or local complication [Figure 9].

#### Anterior cervical discectomy and fusion versus posterior laminoplasty

A systematic review done by Montano *et al.*<sup>[108]</sup> showed similar JOA score improvement and postoperative complication rate

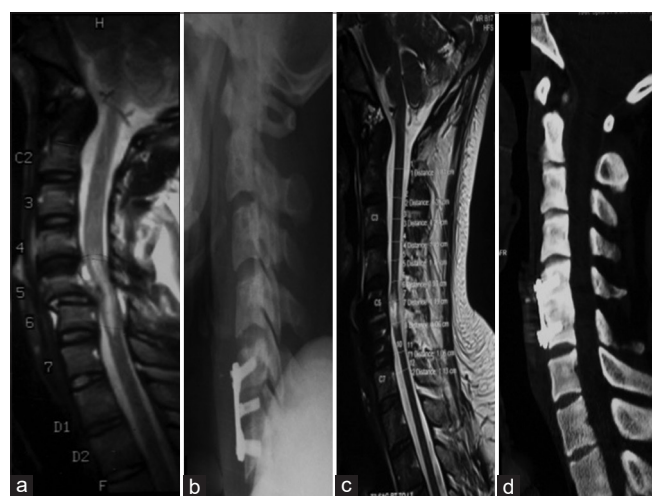

**Figure 8:** (a) Magnetic resonance imaging T2-weighted sagittal images showing subluxation of the C5–C6 vertebrae causing compression of the cervical cord along with cord signal changes. (b-d) Postoperative sagittal X-ray, computed tomography, and magnetic resonance imaging T2-weighted images showing decompression and realignment of the cervical cord with fixation using cervical plates and screws

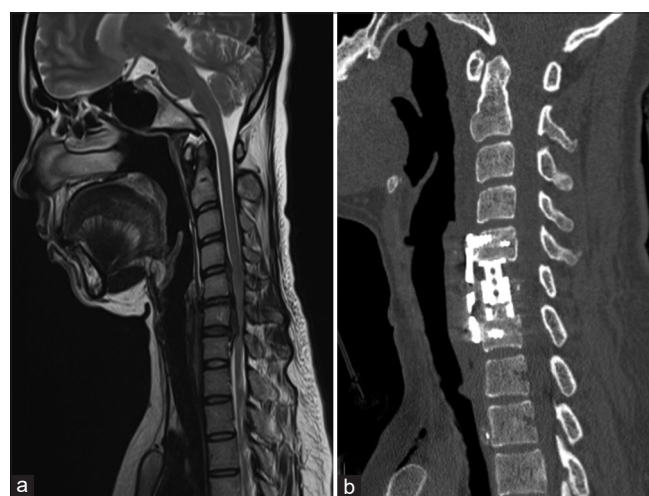

**Figure 9:** (a) Magnetic resonance imaging T2-weighted sagittal images showing C5–C6 level OPLL with kyphosis causing compression of the cervical cord pronounced at the C6 level. (b) Postoperative sagittal computed tomography images showing decompression and restoration of the cervical lordosis after C6 corpectomy and fixation using cervical plates and screws



in both the groups. The cervical lordosis was better in the ACDF group up to  $19.13 \pm 3$  grades versus  $13.82 \pm 0.92$  grades in the laminoplasty group. Thus, ACDF is a better treatment option over laminoplasty, and further randomized control trials are required over this subject.

### Transmanubrium approaches

Although the anterolateral approach allows access to the cervical column, the location of manubrial notch dictates the lower limit of this approach. A shorter stout neck with a high riding manubrium often presents a difficulty in exposing the cervicothoracic junction. The lower limit of cervical exposure, which is usually T2, can be determined by viewing the upper thoracic/lower cervical spine and then drawing a horizontal line from the upper border of the manubrial notch to the spine.

Splitting of the manubrium, with minimal morbidity, was described by Louis *et al.*,<sup>[109]</sup> where the anterior Smith–Robinson approach is combined with sternal splitting. It allows for exposure up to the T4 level and avoids the morbidity of a manubrial split or a clavicular osteotomy.

### Indications

The cervicothoracic junction represents a transition from a lordotic mobile cervical spine to a kyphotic rigid thoracic spine,<sup>[110]</sup> thus placing it at risk of injury, owing to the transfer of weight from anterior to posterior column<sup>[111]</sup> and decrease of the vertebral index from above downward.<sup>[112]</sup>

Pathologies affecting this area include trauma, tumors, degenerative spine, and infections, which occur in the anterior segment of the vertebrae, causing instability.<sup>[113]</sup> This leads to progressive kyphosis and compression of the spinal cord, with neurological deterioration rates as high as 80%.<sup>[15]</sup> Dorsal decompression is often limited due to inadequate anterior decompression and potential destabilization of the junction with difficulty in fixation.

### Preoperative considerations

Anterior approaches to the cervicothoracic spine depend on many factors: narrow corridor due to manubrium, ribs, and clavicle and vital structures nearby, such as the esophagus, trachea, great blood vessels, thoracic duct recurrent laryngeal nerve, and sympathetic ganglions. The manubrium can either be split in an L-shaped manner, which allows for an additional 4 cm width of exposure or an inverted T-shaped split, which allows for 8 cm width. Computed tomography or magnetic resonance imaging with the patient in the extended position is done. Following features are identified:

1. Spinal cervicothoracic curvature
2. A line intersecting the vertebral body from the superior border of the manubrium
3. The superior border of the vertebral body plateau, which is drilled until the vertebral canal is seen

4. Location of vessels such as aortic arch, brachiocephalic vein, and right brachiocephalic trunk.<sup>[15]</sup>

Manubriotomy is decided to depend on the surgeon's operative view. In essence, a line was drawn along the superior plateau of the vertebral body planned to be resected extending anteriorly to the sternum; if this line lies above the manubrium, manubriotomy is not required.

The patient is positioned like the Smith–Robinson method with a neck in moderate extension with a shoulder roll. Traction is applied to wrists with traction bands for better imaging.

### Technique

A longitudinal incision parallel to the sternocleidomastoid extending to the midline is made starting at the manubrium and reaching caudally up to Louis angle. Blunt dissection is used to release soft tissue from manubrium posteriorly; thymus may be encountered in younger patients. The internal thoracic artery is dissected and ligated at the level of the second intercostal space, where the transverse limb of the osteotomy will be made. A unilateral or bilateral transverse cut is made with an oscillating saw to increase the width of exposure. Vertical retraction increases the exposure to the anterior mediastinum.

The structures such as the common carotid artery on the left and brachiocephalic artery and vein on the right, trachea, and esophagus on the floor are encountered. The ascending aorta can also be accessed only if dissection carried below T4, till the upper border of the heart, while the thoracic duct exposure is only possible on the left side exposure. After addressing the pathology, reconstruction is done using a mesh or interbody graft and fixed with plates. A suction drain placement is always advisable. The sternum is approximated with the number three steel wires.

### Outcomes and complications [Table 8]<sup>[15-21]</sup>

The review of our case series suggests that when performed with dissection in appropriate planes, adequate exposure up to T4 levels is obtained, allowing adequate reconstruction of the spine. Despite immediate postoperative pain, there is an improvement in the clinical outcomes of the patient.

Vocal cord paresis due to recurrent laryngeal nerve injury<sup>[15-21]</sup> has been reported in 4.76%–16.67% of patients. Various causes include direct injury, traction injury to nerves<sup>[114]</sup> at the point of upturn, anatomic variations, and misidentification of the nerve, leading to *en masse* ligation of the inferior thyroid vessels along with the nerve, rarely due to endotracheal tube compressing the nerve.<sup>[115]</sup>

Left-sided exposure has its unique complications, especially thoracic duct injury. The thoracic duct ascends behind the subclavian artery from the thoracic inlet and later arches behind carotid sheath at C7 and later enters into internal jugular vein turning forward on anterior scalene muscle.

The exact location can be described as found inside a triangle, which is bounded medially by the longus coli muscles and the esophagus and posteriorly by the first rib at the level of C7–T1 vertebra.<sup>[116]</sup> Although dissection is not usually required, if the thoracic duct becomes visible, it has to be retracted laterally along with the carotid sheath. In case of injury with chyle leak, it must be double ligated both proximally and distally.<sup>[117]</sup>

## Conclusion

The cervical spine is affected by several pathologies and many of which affect the anterior two-third of the construct. Consequently, anterior approaches are essential and fortunately have a shorter learning curve. Simple anatomical boundaries and meticulous soft tissue dissection are the keys to this elegant approach. From the lesser frequently used transoral approach to the turnpike of anterolateral approaches, a blood-less corridor to cervical spine is obtained. If the manubrium sterni is split, it opens a new window, which allows exposure up to even the T4 level and expands our horizon. Masterly of these is pertinent and useful.

## Financial support and sponsorship

Nil.

## Conflicts of interest

There are no conflicts of interest.

## References

- Smith GW, Robinson RA. The treatment of certain cervical-spine disorders by anterior removal of the intervertebral disc and interbody fusion. *J Bone Joint Surg Am* 1958;40-A: 607-24.
- Robinson RA, Southwick WO. Surgical approaches to the cervical spine. *Instr Course Lect* 1960;17:299-330.
- Bailey RW, Badgley CE. Stabilization of the cervical spine by anterior fusion. *J Bone Joint Surg Am* 1960;42-A: 565-94.
- Naderi S, Alberstone CD, Rupp FW, Benzel EC, Baldwin NG. Cervical spondylotic myelopathy treated with corpectomy: Technique and results in 44 patients. *Neurosurg Focus* 1996;1:e5.
- Luk KD, Cheung KM, Leong JC. Anterior approach to the cervicothoracic junction by unilateral or bilateral manubriectomy. A report of five cases. *J Bone Joint Surg Am* 2002;84:1013-7.
- Crockard HA, Pozo JL, Ransford AO, Stevens JM, Kendall BE, Essigman WK. Transoral decompression and posterior fusion for rheumatoid atlantoaxial subluxation. *J Bone Joint Surg* 1986;68:350-6.
- Hadley MN, Spetzler RF, Sonntag VH. The transoral approach to the superior cervical spine. *J Neurosurg* 1989;71:16-23.
- Dickman CA, Locantore J, Fessler RG. The influence of transoral odontoid resection on stability of the craniovertebral junction. *J Neurosurg* 1992;77:525-30.
- Tuite GF, Veres R, Crockard HA, Sell D. Pediatric transoral surgery: Indications, complications, and long-term outcome. *J Neurosurg* 1996;84:573-83.
- Jain VK, Behari S, Banerji D, Bhargava V, Chhabra DK. Transoral decompression for craniovertebral osseous anomalies: Perioperative management dilemmas. *Neurol India* 1999;47:188-95.
- Menezes AH. Surgical approaches: Postoperative care and complications "transoral-transpalatopharyngeal approach to the craniocervical junction". *Childs Nerv Syst* 2008;24:1187-93.
- Mouchaty H, Perrini P, Conti R, Di Lorenzo N. Craniovertebral junction lesions: Our experience with the transoral surgical approach. *Eur Spine J* 2009;18 Suppl 1:13-9.
- Shousha M, Mosafar A, Boehm H. Infection rate after transoral approach for the upper cervical spine. *Spine (Phila Pa 1976)* 2014;39:1578-83.
- Elbadrawi AM, Elkhateeb TM. Transoral approach for odontoidectomy efficacy and safety. *HSS J* 2017;13:276-81.
- Xiao ZM, Zhan XL, Gong DF, De Li S. Surgical management for upper thoracic spine tumors by a transmanubrium approach and a new space. *Eur Spine J* 2007;16:439-44.
- Liu YL, Hao YJ, Li T, Song YM, Wang LM. Trans-upper-sternal approach to the cervicothoracic junction. *Clin Orthop Relat Res* 2009;467:2018-24.
- Falavigna A, Righesso O, Pinto D, Teles A, Kleber FD. Anterior approach to the cervicothoracic junction: Case series and literature review. *Coluna/columna*. 2009;8. doi:10.1590/S1808-18512009000200010
- Jiang H, Xiao ZM, Zhan XL, He ML. Anterior transsternal approach for treatment of upper thoracic vertebral tuberculosis. *Orthop Surg* 2010;2:305-9.
- Zengming X, He M, Xinli Z, Qianfen C. Anterior transsternal approach for a lesion in the upper thoracic vertebral body. *J Neurosurg Spine* 2010;13:461-8.
- Park JH, Im SB, Jeong JH, Hwang SC, Shin DS, Kim BT. The transmanubrial approach for cervicothoracic junction lesions: Feasibility, limitations, and advantages. *J Korean Neurosurg Soc* 2015;58:236-41.
- Mihir B, Laheri V, Umesh M, Kshitij C. Anterior instrumentation of the cervicothoracic vertebrae. *Spine* 2006;31:E244-9.
- Marotta N, Landi A, Tarantino R, Mancarella C, Ruggeri A, Delfini R. Five-year outcome of standalone fusion using carbon cages in cervical disc arthrosis. *Eur Spine J* 2011;20 Suppl 1:S8-12.
- Lu DC, Tumialán LM, Chou D. Multilevel anterior cervical discectomy and fusion with and without rhBMP-2: A comparison of dysphagia rates and outcomes in 150 patients. *J Neurosurg Spine* 2013;18:43-9.
- Klingler JH, Krüger MT, Sircar R, Kogias E, Scholz C, Volz F, et al. PEEK cages versus PMMA spacers in anterior cervical discectomy: Comparison of fusion, subsidence, sagittal alignment, and clinical outcome with a minimum 1-year follow-up. *ScientificWorldJournal* 2014;2014:398396.
- Li Z, Zhao Y, Tang J, Ren D, Guo J, Wang H, et al. A comparison of a new zero-profile, stand-alone Fidji cervical cage and anterior cervical plate for single and multilevel ACDF: A minimum 2-year follow-up study. *Eur Spine J* 2017;26:1129-39.
- Zigler JE, Rogers RW, Ohnmeiss DD. Comparison of 1-level versus 2-level anterior cervical discectomy and fusion. *SPINE* 2016;41:463-9.
- Tasiou A, Giannis T, Brotis AG, Siasios I, Georgiadis I, Gatos H, et al. Anterior cervical spine surgery-associated complications in a retrospective case-control study. *J Spine Surg* 2017;3:444-59.
- Burkhardt BW, Brielmaier M, Schwerdtfeger K, Oertel JM. Clinical outcome following anterior cervical discectomy and fusion with and without anterior cervical plating for the treatment of cervical disc herniation – A 25-year follow-up study. *Neurosurg Rev* 2018;41:473-82.
- Grasso G, Landi A. Long-term clinical and radiological outcomes following anterior cervical discectomy and fusion by zero-profile



- anchored cage. *J Craniovertebr Junction Spine* 2018;9:87-92.
30. Tumialán LM, Ponton RP, Cooper AN, Gluf WM, Tomlin JM. Rate of return to military active duty after single and 2-level anterior cervical discectomy and fusion: A 4-year retrospective review. *Neurosurgery* 2019;85:96-104.
31. Mullins J, Pojskić M, Boop FA, Arnautović KI. Retrospective single-surgeon study of 1123 consecutive cases of anterior cervical discectomy and fusion: A comparison of clinical outcome parameters, complication rates, and costs between outpatient and inpatient surgery groups, with a literature review. *J Neurosurg Spine* 2018;28:630-41.
32. He S, Feng H, Lan Z, Lai J, Sun Z, Wang Y, *et al.* A randomized trial comparing clinical outcomes between zero-profile and traditional multilevel anterior cervical discectomy and fusion surgery for cervical myelopathy. *Spine (Phila Pa 1976)* 2018;43:E259-66.
33. Muzevic D, Splavski B, Boop FA, Arnautović KI. Anterior cervical discectomy with instrumented allograft fusion: Lordosis restoration and comparison of functional outcomes among patients of different age groups *World Neurosurg* 2018;109:e233-43.
34. Yu J, Ha Y, Shin JJ, Oh JK, Lee CK, Kim KN, *et al.* Influence of plate fixation on cervical height and alignment after one- or two-level anterior cervical discectomy and fusion. *Br J Neurosurg* 2018;32:188-95.
35. Buttermann GR. Anterior cervical discectomy and fusion outcomes over 10 years: A prospective study. *Spine (Phila Pa 1976)* 2018;43:207-14.
36. Lee DH, Cho JH, Baik JM, Joo YS, Park S, Min WK, *et al.* Does additional uncinata resection increase pseudarthrosis following anterior cervical discectomy and fusion? *Spine* 2018;43:97-104.
37. Yang S, Yu Y, Liu X, Zhang Z, Hou T, Xu J, *et al.* Clinical and radiological results comparison of allograft and polyetheretherketone cage for one to two-level anterior cervical discectomy and fusion: A CONSORT-compliant article. *Medicine (Baltimore)* 2019;98:e17935.
38. Shin JJ. Comparison of adjacent segment degeneration, cervical alignment, and clinical outcomes after one- and multilevel anterior cervical discectomy and fusion. *Neurospine* 2019;16:589-600.
39. Basques BA, Ahn J, Markowitz J, Harada G, Louie PK, Mormal J, *et al.* Does the duration of cervical radicular symptoms impact outcomes after anterior cervical discectomy and fusion? *Clin Spine Surg* 2019;32:387-91.
40. Shousha M, Alhashash M, Allouch H, Boehm H. Reoperation rate after anterior cervical discectomy and fusion using standalone cages in degenerative disease: A study of 2,078 cases. *Spine J* 2019;19:2007-12.
41. Porchet F, Metcalf NH. Clinical outcomes with the Prestige II cervical disc: Preliminary results from a prospective randomized clinical trial. *Neurosurg Focus* 2004;17:E6.
42. Mummaneni PV, Burkus JK, Haid RW, Traynelis VC, Zdeblick TA. Clinical and radiographic analysis of cervical disc arthroplasty compared with allograft fusion: A randomized controlled clinical trial. *J Neurosurg Spine* 2007;6:198-209.
43. Burkus JK, Haid RW, Traynelis VC, Mummaneni PV. Long-term clinical and radiographic outcomes of cervical disc replacement with the Prestige disc: Results from a prospective randomized controlled clinical trial. *J Neurosurg Spine* 2010;13:308-18.
44. Burkus JK, Traynelis VC, Haid RW Jr, Mummaneni PV. Clinical and radiographic analysis of an artificial cervical disc: 7-year follow-up from the Prestige prospective randomized controlled clinical trial: Clinical article. *J Neurosurg Spine* 2014;21:516-28.
45. Gornet MF, Lanman TH, Burkus J, Dryer RF, McConnell JR, Hodges SD, *et al.* Two-level cervical disc arthroplasty versus anterior cervical discectomy and fusion: 10-year outcomes of a prospective, randomized investigational device exemption clinical trial. *J Neurosurg Spine* 2019;31:508-18.
46. Nabhan A, Ishak B, Steudel WI, Ramadhan S, Steimer O. Assessment of adjacent-segment mobility after cervical disc replacement versus fusion: RCT with 1 year's results. *Eur Spine J* 2011;20:934-41.
47. Nabhan A, Ahlhelm F, Pitzen T, Steudel WI, Jung J, Shariat K, *et al.* Disc replacement using Pro-Disc C versus fusion: A prospective randomized and controlled radiographic and clinical study. *Eur Spine J* 2007;16:423-30.
48. Murrey DB, Janssen ME, Odum SM, Gottlieb JR, Spector LR, Darden BV. Two-year results of a randomized controlled clinical trial comparing ProDisc-C and anterior cervical discectomy and fusion. *SAS J* 2008;2:76-85.
49. Murrey D, Janssen M, Delamarter R, Goldstein J, Zigler J, Tay B, Darden B. Results of the prospective, randomized, controlled multicenter Food and Drug Administration investigational device exemption study of the ProDisc-C total disc replacement versus anterior discectomy and fusion for the treatment of 1-level symptomatic cervical disc disease. *Spine J* 2009;9:275-86.
50. Delamarter RB, Murrey D, Janssen ME, Goldstein JA, Zigler J, Tay BK, *et al.* Results at 24 months from the prospective, randomized, multicenter Investigational Device Exemption trial of ProDisc-C versus anterior cervical discectomy and fusion with 4-year follow-up and continued access patients. *SAS J* 2010;4:122-8.
51. Delamarter RB, Zigler J. Five-year reoperation rates, cervical total disc replacement versus fusion, results of a prospective randomized clinical trial. *Spine* 2013;38:711-7.
52. Kelly MP, Mok JM, Frisch RF, Tay BK. Adjacent segment motion after anterior cervical discectomy and fusion versus Prodisc-c cervical total disk arthroplasty: Analysis from a randomized, controlled trial. *Spine* 2011;36:1171-9.
53. Kesman T, Murrey D, Darden B. Single-center results at 7 years of prospective, randomized ProDisc-C total disc arthroplasty versus anterior cervical discectomy and fusion for treatment of one level symptomatic cervical disc disease. *Evid Based Spine Care J* 2012;3:61-2.
54. Zigler JE, Delamarter R, Murrey D, Spivak J, Janssen M. ProDisc-C and anterior cervical discectomy and fusion as surgical treatment for single-level cervical symptomatic degenerative disc disease: Five-year results of a Food and Drug Administration study. *Spine* 2013;38:203-9.
55. Sasso RC, Smucker JD, Hacker RJ, Heller JG. Clinical outcomes of BRYAN cervical disc arthroplasty: A prospective, randomized, controlled, multicenter trial with 24-month follow-up. *J Spinal Disord Tech* 2007;20:481-91.
56. Sasso RC, Best NM, Metcalf NH, Anderson PA. Motion analysis of Bryan cervical disc arthroplasty versus anterior discectomy and fusion: Results from a prospective, randomized, multicenter, clinical trial. *J Spinal Disord Tech* 2008;21:393-9.
57. Sasso RC, Anderson PA, Riew KD, Heller JG. Results of cervical arthroplasty compared with anterior discectomy and fusion: Four-year clinical outcomes in a prospective, randomized controlled trial. *J Bone Joint Surg Am* 2011;93:1684-92.
58. Riina J, Patel A, Dietz JW, Hoskins JS, Trammell TR, Schwartz DD. Comparison of single-level cervical fusion and a metal-on-metal cervical disc replacement device. *Am J Orthop (Belle Mead NJ)* 2008;37:E71-7.
59. Riew KD, Buchowski JM, Sasso R, Zdeblick T, Metcalf NH, Anderson PA. Cervical disc arthroplasty compared with

- arthrodesis for the treatment of myelopathy. *J Bone Joint Surg Am* 2008;90:2354-64.
60. Heller JG, Sasso RC, Papadopoulos SM, Anderson PA, Fessler RG, Hacker RJ, *et al.* Comparison of BRYAN cervical disc arthroplasty with anterior cervical decompression and fusion: Clinical and radiographic results of a randomized, controlled, clinical trial. *Spine* 2009;34:101-7.
61. Cheng L, Nie L, Zhang L, Hou Y. Fusion versus Bryan Cervical Disc in two-level cervical disc disease: A prospective, randomized study. *Int Orthop* 2009;33:1347-51.
62. Cheng L, Nie L, Li M, Huo Y, Pan X. Superiority of the Bryan(R) disc prosthesis for cervical myelopathy: A randomized study with a 3-year follow-up. *Clin Orthop Relat Res* 2011;469:3408-11.
63. McAfee PC, Cappuccino A, Cunningham BW, Devine JG, Phillips FM, Regan JJ, *et al.* Lower incidence of dysphagia with cervical arthroplasty compared with ACDF in a prospective randomized clinical trial. *J Spinal Disord Tech* 2010;23:1-8.
64. Coric D, Nunley PD, Guyer RD, Musante D, Carmody CN, Gordon CR, *et al.* Prospective, randomized, multicenter study of cervical arthroplasty: 269 patients from the Kineflex/C artificial disc investigational device exemption study with a minimum 2-year follow-up: Clinical article. *J Neurosurg Spine* 2011;15:348-58.
65. Zhang Xuesong, Zhang Xuelian, Chen C, Zhang Y, Wang Z, Wang B, *et al.* Randomized, controlled, multicenter, clinical trial comparing BRYAN cervical disc arthroplasty with anterior cervical decompression and fusion in China. *Spine* 2012;37:433-8.
66. Vaccaro A, Beutler W, Peppelman W, Marzluff JM, Highsmith J, Mugglin A, *et al.* Clinical outcomes with selectively constrained SECURE-C cervical disc arthroplasty: Two-year results from a prospective, randomized, controlled, multicenter investigational device exemption study. *Spine* 2013;38:2227-39.
67. Davis RJ, Kim KD, Hisey MS, Hoffman GA, Bae HW, Gaede SE, *et al.* Cervical total disc replacement with the Mobi-C cervical artificial disc compared with anterior discectomy and fusion for treatment of 2-level symptomatic degenerative disc disease: A prospective, randomized, controlled multicenter clinical trial: Clinical article. *J Neurosurg Spine* 2013;19:532-45.
68. Davis RJ, Nunley PD, Kim KD, Hisey MS, Jackson RJ, Bae HW, *et al.* Two-level total disc replacement with Mobi-C cervical artificial disc versus anterior discectomy and fusion: A prospective, randomized, controlled multicenter clinical trial with 4-year follow-up results. *J Neurosurg Spine* 2015;22:15-25.
69. Phillips FM, Lee JY, Geisler FH, Cappuccino A, Chaput CD, DeVine JG, *et al.* A prospective, randomized, controlled clinical investigation comparing PCM cervical disc arthroplasty with anterior cervical discectomy and fusion. 2-year results from the US FDA IDE clinical trial. *Spine (Phila Pa 1976)* 2013;38:E907-18.
70. Phillips FM, Geisler FH, Gilder KM, Reah C, Howell KM, McAfee PC. Longterm outcomes of the US FDA IDE prospective, randomized controlled clinical trial comparing PCM cervical disc arthroplasty with anterior cervical discectomy and fusion. *Spine* 2015;40:674-83.
71. Rozankovic M, Marasanov SM, Vukic M. Cervical disk replacement with discover versus fusion in a single-level cervical disk disease: A prospective single-center randomized trial with a minimum 2-year follow-up. *Clin Spine Surg* 2017;30: E515-22.
72. Qizhi S, Lei S, Peijia L, Hanping Z, Hongwei H, Junsheng C, *et al.* A comparison of zero-profile devices and artificial cervical disks in patients with 2 noncontiguous levels of cervical spondylosis. *Journal of Spinal Disorders and Techniques* 2016;29:E61-6.
73. Zhang HX, Shao YD, Chen Y, Hou Y, Cheng L, Si M, *et al.* A prospective, randomized, controlled multicentre study comparing cervical disc replacement with anterior cervical decompression and fusion. *Int Orthop* 2014;38:2533-41.
74. Hisey MS, Bae HW, Davis R, Gaede S, Hoffman G, Kim K, *et al.* Multi-center, prospective, randomized, controlled investigational device exemption clinical trial comparing Mobi-C Cervical Artificial Disc to anterior discectomy and fusion in the treatment of symptomatic degenerative disc disease in the cervical spine. *Int J Spine Surg* 2014;8:7.
75. Hisey MS, Bae HW, Davis RJ, Gaede S, Hoffman G, Kim KD, *et al.* Prospective, randomized comparison of cervical total disk replacement versus anterior cervical fusion: Results at 48 months follow-up. *J Spinal Disord Tech* 2015;28:E237-43.
76. Skeppholm M, Lindgren L, Henriques T, Vavruch L, Lofgren H, Olerud C. The Discover artificial disc replacement versus fusion in cervical radiculopathy – A randomized controlled outcome trial with 2-year follow-up. *Spine J* 2015;15:1284-94.
77. Jackson RJ, Davis RJ, Hoffman GA, Bae HW, Hisey MS, Kim KD, *et al.* Subsequent surgery rates after cervical total disc replacement using a Mobi-C Cervical Disc Prosthesis versus anterior cervical discectomy and fusion: A prospective randomized clinical trial with 5-year follow-up. *J Neurosurg Spine* 2016;24:734-45.
78. Ruetten S, Komp M, Merk H, Godolias G. Full-endoscopic cervical posterior foraminotomy for the operation of lateral disc herniations using 5.9-mm endoscopes: A prospective, randomized, controlled study. *Spine (Phila Pa 1976)* 2008;33:940-8.
79. Herkowitz HN, Kurz LT, Overholt DP. Surgical management of cervical soft disc herniation. A comparison between the anterior and posterior approach. *Spine (Phila Pa 1976)* 1990;15:1026-30.
80. Wirth FP, Dowd GC, Sanders HF, Wirth C. Cervical discectomy. A prospective analysis of three operative techniques. *Surg Neurol* 2000;53:340-6.
81. Selvanathan SK, Beagrie C, Thomson S, Corns R, Deniz K, Derham C, *et al.* Anterior cervical discectomy and fusion versus posterior cervical foraminotomy in the treatment of brachialgia: The Leeds spinal unit experience (2008-2013). *Acta Neurochir (Wien)* 2015;157:1595-600.
82. Korinith MC, Kruger A, Oertel MF, Gilsbach JM. Posterior foraminotomy or anterior discectomy with polymethyl methacrylate interbody stabilization for cervical soft disc disease: Results in 292 patients with monoradiculopathy. *Spine (Phila Pa 1976)* 2006;31:1207-14.
83. Alvin MD, Lubelski D, Abdullah KG, Whitmore RG, Benzel EC, Mroz TE. Cost-utility analysis of anterior cervical discectomy and fusion with plating (ACDFP) versus posterior cervical foraminotomy (PCF) for patients with single-level cervical radiculopathy at 1-year follow-up. *Clin Spine Surg* 2016;29:E67-72.
84. Oh MC, Zhang HY, Park JY, Kim KS. Two-level anterior cervical discectomy versus one-level corpectomy in cervical spondylotic 24. myelopathy. *Spine* 2009;34:692-6.
85. Yu YL, Gong WC, Xin B, *et al.* The comparison of therapeutic efficacy between two operative methods for the treatment of two-adjacent-level CSM. *Med Coll J Qiqihaer.* 2007;28:2821-3.
86. Liu Yong, Chen Liang, Gu Yong, Xu Yun, Yang Hui-lin, Tang Tian-si *et al.* Comparison of two anterior decompression bone fusion treatments plus titanium plate implantation for two level cervical spondylotic myelopathy. *J Clin Rehabil Tissue Eng Res* 2011; 15:597-601.
87. Park Y, Maeda T, Cho W, Riew KD. Comparison of anterior cervical fusion after a two-level discectomy or single-level corpectomy: Sagittal alignment, cervical lordosis, graft collapse, and adjacent-level ossification. *Spine J* 2010;10:193-9.

88. Wang JC, McDonough PW, Endow KK, Delamarter RB. A comparison of fusion rates between single-level cervical corpectomy and two-level discectomy and fusion. *J Spinal Disord* 2001;14:222-5.
89. Yu FB, Chen DY, Wang XW, Liu XW. Radiographic comparison of anterior cervical fusion after two-level discectomy or single-level corpectomy for two-level cervical spondylotic myelopathy. *Zhonghua Yi Xue Za Zhi* 2012;92:2636-40.
90. Jia XL, Tan ZJ, Yang FB, Yang M, Wan G, et al. Comparison between single level cervical corpectomy and two level discectomy in two adjacent level cervical spondylotic myelopathy. *Orthop J China* 2012;20:1931-4.
91. Hsu W, Wolinsky JP, Gokaslan ZL, Sciubba DM. Transoral approaches to the cervical spine. *Neurosurgery* 2010;66:119-25.
92. Henn JS, Lee MC, Rhoton ALJ. Transoral approach to craniocervical junction and upper cervical spine. In: Kim DH, Henn JS, Vaccaro AR, Curtis Dickman, editors. *Surgical Anatomy & Techniques to the Spine*. Philadelphia, PA: Saunders Elsevier 2006; 3-32.
93. Crockard HA, Calder I, Ransford AO. One-stage transoral decompression and posterior fixation in rheumatoid atlantoaxial subluxation. *J Bone Joint Surg* 1990;72:682-5.
94. James D, Crockard HA. Surgical access to the base of skull and upper cervical spine by extended maxillotomy. *Neurosurgery* 1991;29:411-6.
95. Wadia NH. Myelopathy complicating congenital atlantoaxial dislocation (A study of 28 cases). *Brain* 1967;90:449-72.
96. Greenberg AD, Scoville WB, Davey LM. Transoral decompression of atlantoaxial dislocation due to odontoid hypoplasia. *J Neurosurg* 1968;28:266-9.
97. Menezes AH, VanGilder JC, Clark CR, el-Khoury G. Odontoid upward migration in rheumatoid arthritis. An analysis of 45 patients with "cranial settling". *J Neurosurg* 1985;63:500-9.
98. Dastur DK, Wadia NH, Desai AD, Sinh G. Medullospinal compression due to atlantoaxial dislocation and sudden haematomyelia during decompression. Pathology, pathogenesis, and clinical correlations. *Brain* 1965;88:897-924.
99. Pásztor E. Transoral approach to anterior brain stem compression. *Acta Neurochir (Wien)* 1992;118:7-19.
100. Menezes AH. Congenital and acquired abnormalities of the craniovertebral junction. In: Youmans JR, editor. *Neurological Surgery*. Philadelphia: W.B. Saunders Company; 1996. p. 1035-89.
101. Menezes AH. Complications of surgery at the craniovertebral junction – Avoidance and management. *Pediatr Neurosurg* 1991;17:254-66.
102. German J, Benzel E, Alexander J. Anatomy and surgical approaches and exposure of the vertebral column, the cervical spine. In: Benzel E, editor. *Spine Surgery: Technique, Complication Avoidance, and Management*. New York, NY: Churchill Livingstone; 1999. p. 145-56.
103. Silber J, Albert T. Anterior and anterolateral, mid and lower cervical spine approaches: Transverse and longitudinal (C3 to C7). In: Herkowitz HN, editor. *The Cervical Spine Surgery Atlas*. Philadelphia, PA: Lippincott Williams & Wilkins; 2003. p. 91-8.
104. Chang U, Lee MC, Kim, DH. Anterior approach to the mid cervical spine. In: Kim DH, Henn JS, Vaccaro A, Curtis Dickman, editors. *Surgical Anatomy & Techniques to the Spine*. Philadelphia, PA: Saunders Elsevier 2006;45-56.
105. Xie L, Liu M, Ding F, Li P, Ma D. Cervical disc arthroplasty (CDA) versus anterior cervical discectomy and fusion (ACDF) in symptomatic cervical degenerative disc diseases (CDDs): An updated meta-analysis of prospective randomized controlled trials (RCTs). *Springerplus* 2016;5:1188.
106. Liu WJ, Hu L, Chou PH, Wang JW, Kan WS. Comparison of anterior cervical discectomy and fusion versus posterior cervical foraminotomy in the treatment of cervical radiculopathy: A systematic review. *Orthop Surg* 2016;8:425-31.
107. Wang T, Wang H, Liu S, An HD, Liu H, Ding WY. Anterior cervical discectomy and fusion versus anterior cervical corpectomy and fusion in multilevel cervical spondylotic myelopathy: A meta-analysis. *Medicine (Baltimore)* 2016;95:e5437.
108. Montano N, Ricciardi L, Olivi A. Comparison of anterior cervical decompression and fusion versus laminoplasty in the treatment of multilevel cervical spondylotic myelopathy: A meta-analysis of clinical and radiological outcomes. *World Neurosurg* 2019;130:530-6.e2.
109. Louis R. *Die Chirurgie Der Wirbelsäule. Chirurgische Anatomie und Operative Zugangswege*. Berlin: Springer-Verlag; 1985.
110. An HS, Wise JJ, Xu R. Anatomy of the cervicothoracic junction: A study of cadaveric dissection, cryomicrotomy, and magnetic resonance imaging. *J Spinal Disord* 1999;12:519-25.
111. Pal GP, Routal RV. A study of weight transmission through the cervical and upper thoracic regions of the vertebral column in man. *J Anat* 1986;148:245-61.
112. Boyle JJ, Singer KP, Milne N. Morphological survey of the cervicothoracic junctional region. *Spine (Phila Pa 1976)* 1996;21:544-8.
113. Le H, Balabhadra R, Park J, Kim D. Surgical treatment of tumors involving the cervicothoracic junction. *Neurosurg Focus* 2003;15:E3.
114. Mulpuri K, LeBlanc JG, Reilly CW, Poskitt KJ, Choit RL, Sahajpal V, et al. Sternal split approach to the cervicothoracic junction in children. *Spine (Phila Pa 1976)* 2005;30:E305-10.
115. Ebraheim NA, Lu J, Yang H, Heck BE, Yeasting RA. Vulnerability of the sympathetic trunk during the anterior approach to the lower cervical spine. *Spine (Phila Pa 1976)* 2000;25:1603-6.
116. Apfelbaum RI, Kriskovich MD, Haller JR. On the incidence, cause, and prevention of recurrent laryngeal nerve palsies during anterior cervical spine surgery. *Spine (Phila Pa 1976)* 2000;25:2906-12.
117. Boockvar JA, Philips MF, Telfeian AE, O'Rourke DM, Marcotte PJ. Results and risk factors for anterior cervicothoracic junction surgery. *J Neurosurg* 2001;94:12-7.