

Near Complete Resolution of Bilateral Thalamic Venous Infarct in the Absence of Superficial Venous Sinus Thrombosis

Case Description

A 45-year-old woman presented to the emergency department with a headache and progressive deterioration in sensorium since 2 days. On examination, her vitals were stable. Blood investigations were normal. Her Glasgow Coma Scale was 9/15. Bilateral plantar response was extensor. Magnetic resonance (MR) imaging of the brain demonstrated hypointense signals on T1 weighted images, hyperintense signals on T2 [Figure 1a white arrow], and fluid-attenuated inversion recovery (FLAIR) [Figure 1b white arrow] weighted images in bilateral thalamus. On diffusion weighted imaging (DWI), both the thalamus demonstrated isointense to hyperintense signals [Figure 1c white arrow] with corresponding hypointense signals on apparent diffusion coefficient imaging (ADC) [Figure 1d white arrow]. On susceptibility weighted imaging (SWI), blooming was evident in right thalamus [Figure 1e black arrow] and along the course of vein of Galen and straight sinus [Figure 1e white arrow]. On MR venogram, the vein of Galen and straight sinus was occluded [Figure 1f black arrow]. Superficial venous systems were patent. The imaging was consistent with the diagnosis of bilateral thalamic hemorrhagic venous infarct following occlusion of deep venous system. Her medical history was remarkable for multiple attacks of diarrhea before the onset of headache. On receiving anticoagulation,

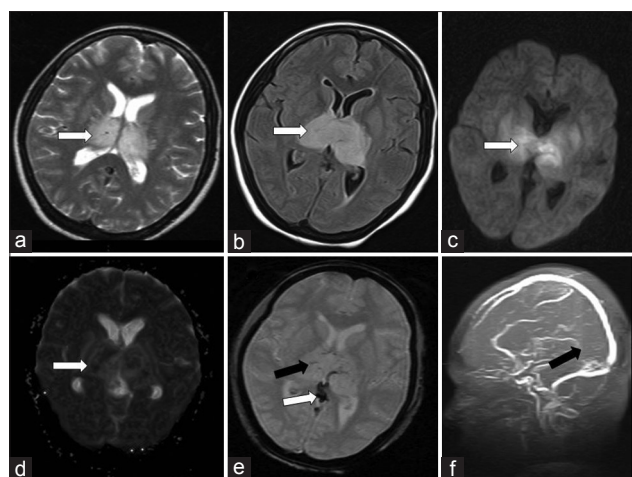

Figure 1: Magnetic resonance imaging of the brain demonstrates signal intensity changes in bilateral thalamus - hyperintense signals on T2 (a white arrow) and fluid attenuated inversion recovery (b white arrow) weighted images. On diffusion weighted imaging, both the thalamus demonstrate isointense to hyperintense signals (c white arrow) with corresponding hypointense signals on apparent diffusion coefficient imaging (d white arrow). On susceptibility weighted imaging, blooming is evident in right thalamus (e black arrow) and along the course of vein of Galen and straight sinus (e white arrow). On Magnetic resonance venogram, the vein of Galen and straight sinus is seen occluded (f black arrow)

she showed gradual improvement in neurological status with near-complete recovery by 3 months. Investigations for coagulation disorder revealed normal protein C, protein S and antithrombin III levels. MR imaging (MRI) done at 3 months showed near complete reversal of signal changes in both the thalamic on T2 and FLAIR imaging [Figure 2a and b]. Few discrete bilateral thalamic signal intensity changes were seen on T2 weighted, FLAIR, and SWI imaging [Figure 2a-c white arrow].

Discussion

Isolated bilateral symmetrical infarction of the thalamus is an uncommon finding.^[1] It can occur following occlusion of either the artery of Percheron or deep venous system.^[2] Bilateral thalamic infarct following thrombosis of deep venous system in the absence of superficial venous sinus thrombosis is rarely reported.^[2] Thrombosis of vein of Galen or straight sinus results in venous hypertension and hemorrhagic venous infarct in both the thalamus.^[1] This leads to combination of both vasogenic and cytotoxic edema to a varying extent in both the thalami.^[3] Vasogenic edema is evident by hyperintense signals on both T2, FLAIR and ADC sequences and isointense to hyperintense signals on DWI. Cytotoxic edema leads to high signal intensity on DWI and low signal intensity on ADC map.^[3,4] Advanced MRI sequences such as SWI and MR venogram demonstrates occlusion of the deep venous system thereby establishing correct diagnosis and optimizing early therapy to prevent permanent neurological deficit.^[5] The degree of neurological deficit is directly proportional to extent of cytotoxic edema and varies inversely to degree of vasogenic edema.^[3] Near complete reversal of signal changes in the present case on follow-up imaging is due to the resolution of vasogenic edema.

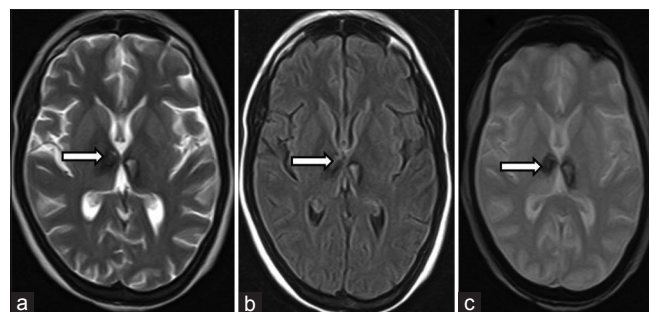

Figure 2: Magnetic resonance imaging at 3 months shows near complete reversal of signal changes in both the thalamic on T2 and fluid attenuated inversion recovery imaging (a and b). Few discrete bilateral thalamic signal intensity changes are seen on T2-weighted, fluid attenuated inversion recovery and susceptibility weighted imaging (a-c white arrow)

The overall neurological improvement following cerebral deep venous system occlusion depends on early diagnosis and extent of vasogenic edema on advanced MRI sequences and initiating early therapy.

Financial support and sponsorship

Nil.

Conflicts of interest

There are no conflicts of interest.

Sachin Sampat Baldawa, Sunil Hogade¹

*Departments of Neurosurgery and ¹Medicine, Solapur Sahakari
Rugnalaya, Solapur, Maharashtra, India*

Address for correspondence:

*Dr. Sachin Sampat Baldawa,
Department of Neurosurgery, Solapur Sahakari Rugnalaya,
Solapur, Maharashtra, India.
E-mail: sachin_baldawa@yahoo.co.in*

References

- Gossner J, Larsen J, Knauth M. Bilateral thalamic infarction - A rare manifestation of dural venous sinus thrombosis. Clin Imaging 2010;34:134-7.
- Hoitsma E, Wilmink JT, Lodder J. Bilateral thalamic infarction may result from venous rather than arterial obstruction. J Stroke Cerebrovasc Dis 2002;11:47-50.
- Herrmann KA, Sporer B, Yousry TA. Thrombosis of the internal cerebral vein associated with transient unilateral thalamic edema: A case report and review of the literature. AJNR Am J Neuroradiol 2004;25:1351-5.
- Bezerra DC, Michel P, Maulaz AB, Binaghi S, Bogousslavsky J. Resolution of bilateral thalamic lesions due to deep cerebral venous thrombosis. Arch Neurol 2005;62:1638-9.
- Jee RC, Lin SH. Teaching neuro images: Reversible bilateral thalamic lesions in vein of Galen thrombosis. Neurology 2009;73:e57.

This is an open access journal, and articles are distributed under the terms of the Creative Commons Attribution-NonCommercial-ShareAlike 4.0 License, which allows others to remix, tweak, and build upon the work non-commercially, as long as appropriate credit is given and the new creations are licensed under the identical terms.

Access this article online	
Quick Response Code: 	Website: www.asianjns.org
	DOI: 10.4103/ajns.AJNS_62_17

How to cite this article: Baldawa SS, Hogade S. Near complete resolution of bilateral thalamic venous infarct in the absence of superficial venous sinus thrombosis. Asian J Neurosurg 2019;14:1054-5.

© 2018 Asian Journal of Neurosurgery | Published by Wolters Kluwer - Medknow