Endoscopic transcecal appendectomy

A 53-year-old woman was referred to our hospital after a 1-cm submucosal bulge near the appendiceal orifice (► **Fig. 1**) was incidentally found during a colonoscopy. The patient was asymptomatic. Her past medical history was significant only for acute appendicitis 20 years previously; she had suffered no complications, and had recovered fully with only conservative management. Endoscopic ultrasonography showed a hypoechoic lesion with an homogeneous echo, originating from the muscularis propria (► **Fig. 2**).

Since the lesion involved the appendix, endoscopic transcecal appendectomy was performed to obtain an accurate diagnosis. After submucosal injection of sodium hyaluronate mixed with adrenaline, an initial mucosal incision was made using a dual knife (Olympus), followed by full-thickness dissection. Next, circumferential dissection was continued along the outer surface of the appendix with an insulated-tip knife (IT2 knife; Olympus) and the dual knife, and this process eventually separated the appendix from the mesoappendix (► **Fig. 3**). Under colonoscopic view, a 20-mL syringe with an 18-gauge needle was punctured into the abdominal cavity to release excess air. The completely resected appendix was pulled into the colon and was retrieved using a snare (► **Fig. 4**). The defect was closed with endoloops and clips using the pursestring suture technique. The total procedure time was 90 minutes. Pathological examination confirmed chronic appendicitis. The patient was discharged 3 days later without complications. Follow-up colonoscopy was done at 1 month and showed the healing of the resection site (► **Fig. 5**). No delayed complications were noted. Transvaginal and transgastric appendectomy have been reported in humans



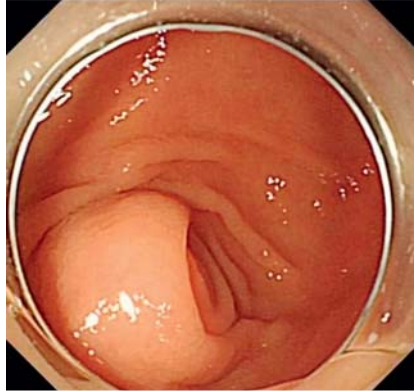

► **Fig. 1** Colonoscopy revealed a 1-cm submucosal bulge near the appendiceal orifice in an asymptomatic 53-year-old woman with a history of acute appendicitis 20 years previously.



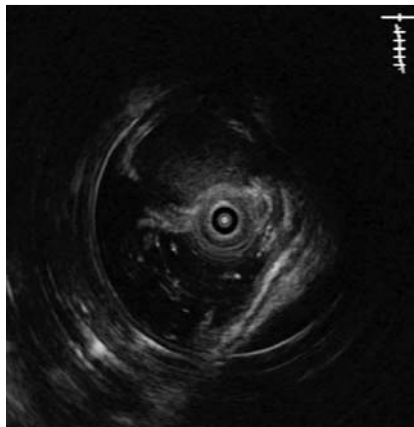

► **Fig. 2** Endoscopic ultrasonography showed a hypoechoic lesion with an homogeneous echo, originating from the muscularis propria.



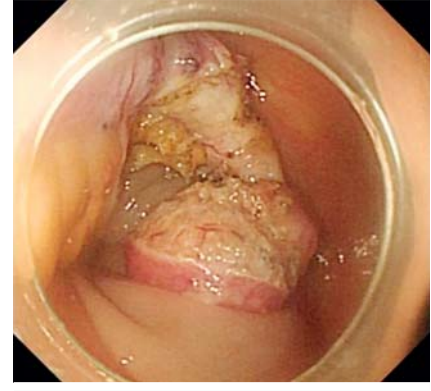

► **Fig. 3** The appendix was successfully separated from the mesoappendix.

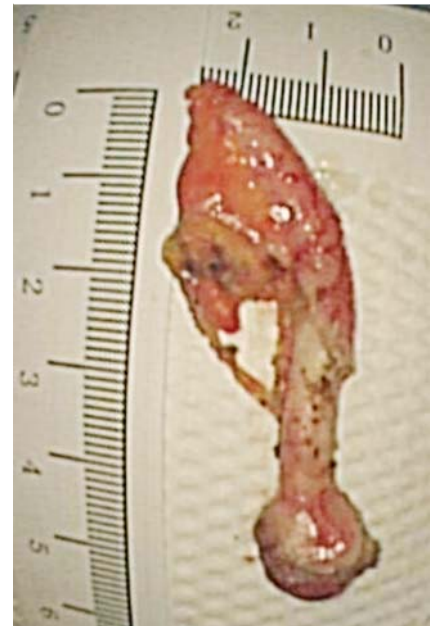

► **Fig. 4** The resected appendix and lesion, measuring 5.5 × 2.0 cm.

[1, 2], and these techniques generally require a hysteroscopy or laparoscopy. We present here a successful case of transcecal appendectomy via a colonoscopic approach. This method with no skin incision appears to be a good and promising

option for treating appendiceal diseases. Further clinical studies with larger samples and long-term follow-up are needed to validate and assess its safety.

Endoscopy_UCTN_Code_TTT_1AQ_2AJ



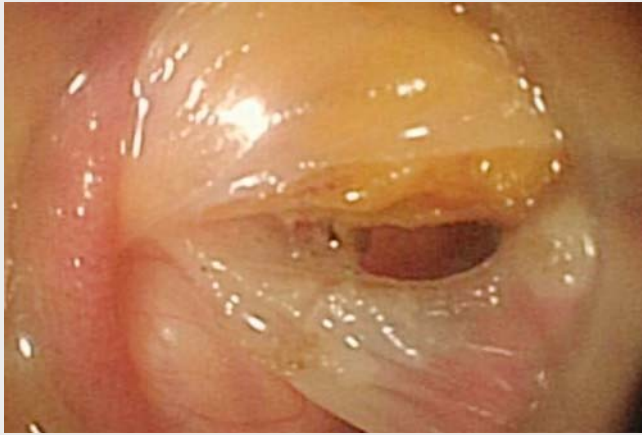

Video 1 Endoscopic transcecal appendectomy in a 53-year-old woman.

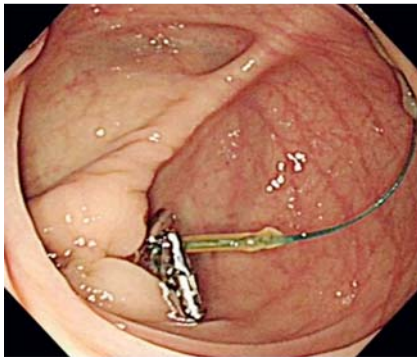

Fig. 5 Postoperative colonoscopy 1 month later showed the healing of the resection site, and residual endoloops and clips.

Acknowledgment

The authors acknowledge funding support from Sichuan Province Science and Technology Department (China) (2017SZ0009).

Competing interests

All authors state they have no conflicts of interest relevant to this article.

The authors

Xiang-lei Yuan^{1,*}, Onpan Cheung^{2,*}, Jiang Du¹, Lian-song Ye¹, Bing Hu¹

- 1 Department of Gastroenterology, West China Hospital, Sichuan University, Chengdu, China
- 2 San Bernardino Gastroenterology Associates, Rialto, California, USA

Corresponding author

Bing Hu, MD

Department of Gastroenterology, West China Hospital, Sichuan University, No. 37 Guo Xue Xiang, Wu Hou District, Chengdu, Sichuan 610041, China
Fax: +86-028-85423387
hubingnj@163.com

* Co-first authors.

References

- [1] Palanivelu C, Rajan PS, Rangarajan M et al. Transvaginal endoscopic appendectomy in humans: a unique approach to NOTES – world's first report. *Surg Endosc* 2008; 22: 1343–1347
- [2] Park PO, Bergstrom M. Transgastric peritoneoscopy and appendectomy: thoughts on our first experience in humans. *Endoscopy* 2010; 42: 81–84

Bibliography

DOI <https://doi.org/10.1055/a-0889-7289>
Published online: 16.5.2019
Endoscopy 2019; 51: 994–995
© Georg Thieme Verlag KG
Stuttgart · New York
ISSN 0013-726X

ENDOSCOPY E-VIDEOS

<https://eref.thieme.de/e-videos>



Endoscopy E-Videos is a free access online section, reporting on interesting cases and new techniques in gastroenterological endoscopy. All papers include a high quality video and all contributions are freely accessible online.

This section has its own submission website at
<https://mc.manuscriptcentral.com/e-videos>