

Iatrogenic perforation during colonoscopy in the endoscopic suturing era: surgical emergency or endoscopic clinical practice?

A 46-year-old man with end-stage renal disease and a surgical history of three kidney transplants underwent colonoscopy to assess eligibility for retransplantation. Water exchange CO₂-insufflated colonoscopy was performed under deep sedation.

After traversing about 50 cm of the fixed and acutely angulated sigmoid colon, an iatrogenic perforation was promptly recognized: a transmural wall defect 20 mm in diameter (► **Fig. 1**). Broad-spectrum antibiotic therapy was started. After a prompt multidisciplinary evaluation, immediate endoscopic closure under general anesthesia was planned (► **Video 1**).

The perforation site was reached with a double-channel endoscope (GIF2T160; Olympus Europe, Hamburg, Germany). Endoscopic peritoneal exploration was done in order to rule out leaked luminal contents and visceral injuries.

An angiocatheter attached to a syringe half-filled with normal saline was percutaneously inserted under direct endoscopic view for capnoperitoneum management (► **Fig. 2**). A full-thickness continuous suture incorporating an omental flap was performed using the OverStitch suturing device (Apollo Endosurgery,

Austin, Texas, USA), thus creating an omental patch endoscopically.

The complete closure was confirmed by full luminal distension restoration and by the negative air-leak pressure test. Furthermore, neither contrast medium nor CO₂ extravasation was observed on fluoroscopy. The angiocatheter was extracted after removal of all residual peritoneal gas.

Over the subsequent 48 hours, broad-spectrum antibiotics, fluid replacement, and fasting were prescribed. The patient remained asymptomatic: the physical examination was negative for signs of peritonitis and the bowel remained canalized. Abdominal computed tomography performed on Day 2 showed intact anastomotic site without free fluid collections (► **Fig. 3**). Oral feeding was resumed, and



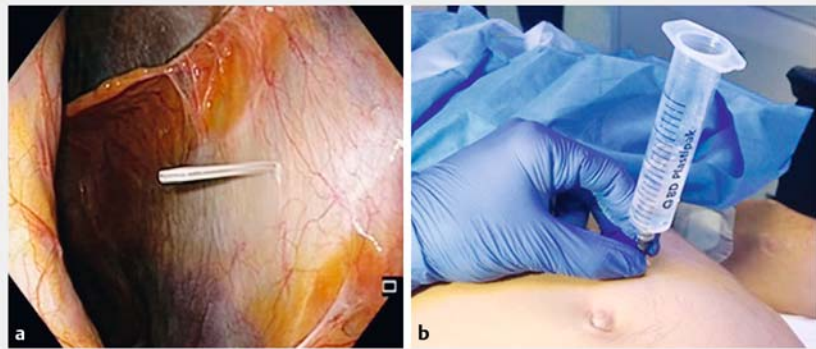

► **Fig. 2** Percutaneous insertion of an angiocatheter under endoscopic view for capnoperitoneum management. **a** Focus on the cannula into the peritoneal cavity. **b** The connected syringe half-filled with sterile saline solution and visible bubble inside.



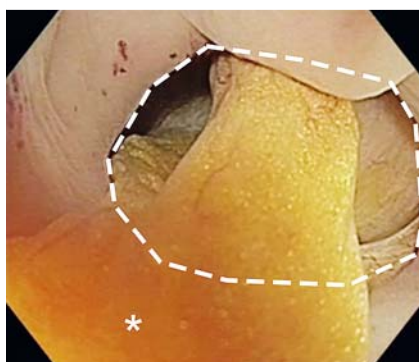

► **Fig. 1** Sigmoid colon iatrogenic perforation (white dashed line) with a visible fragment of omentum (asterisk).



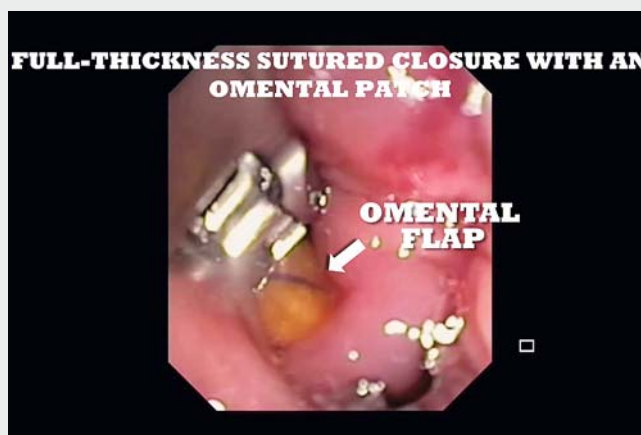

► **Video 1** Simultaneous endoscopic full-thickness closure of an iatrogenic sigmoid perforation after diagnostic colonoscopy.





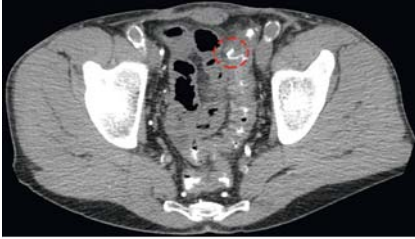

► **Fig. 3** Abdominal computed tomography showing intact anastomotic site (red dashed line) with no evidence of leakage.

the patient was discharged on the following day.

Colonic perforations are potentially life-threatening complications of both diagnostic and therapeutic colonoscopies, with a reported incidence of 0.03%–0.8% and up to 5%, respectively [1]. The sigmoid colon is the most common perforation site during diagnostic procedures [2]. The availability of full-thickness endoscopic suturing systems can help to confine surgery to highly selected cases.

Endoscopy_UCTN_Code_CPL_1AJ_2AB

Competing interests

None

The authors

Antonino Granata¹, Michele Amata¹, Alberto Martino¹, Dario Ligresti¹, Alessandro Tropea², Serio Calamia², Mario Traina¹

- 1 Digestive Endoscopy Service, Department of Diagnostic and Therapeutic Services, IRCCS–ISMETT, Palermo, Italy
- 2 Abdominal Surgery and Organ Transplantation Unit, Department for the Treatment and Study of Abdominal Diseases and Abdominal Transplantation, IRCCS–ISMETT, Palermo, Italy

Corresponding author

Antonino Granata, MD
Endoscopy Service, IRCCS–ISMETT, Via Tricomi 5, 90127 Palermo, Italy
Fax: +39-091-2192400
agranata@ismett.edu

References

- [1] Paspatis GA, Dumonceau JM, Barthet M et al. Diagnosis and management of iatrogenic endoscopic perforations: European Society of Gastrointestinal Endoscopy (ESGE) Position Statement. *Endoscopy* 2014; 46: 693–711
- [2] Lüning TH, Keemers-Gels ME, Barendregt WB et al. Colonoscopic perforations: a review of 30,366 patients. *Surg Endosc* 2007; 21: 994–997

Bibliography

DOI <https://doi.org/10.1055/a-0948-3960>
Published online: 1.7.2019
Endoscopy 2019; 51: E366–E367
© Georg Thieme Verlag KG
Stuttgart · New York
ISSN 0013-726X

ENDOSCOPY E-VIDEOS
<https://eref.thieme.de/e-videos>



Endoscopy E-Videos is a free access online section, reporting on interesting cases and new techniques in gastroenterological endoscopy. All papers include a high quality video and all contributions are freely accessible online.

This section has its own submission website at
<https://mc.manuscriptcentral.com/e-videos>