Endoscopic resection of a complex gastric duplication cyst using a submucosal tunneling technique

A 48-year-old woman was incidentally found to have a submucosal lesion (~3 cm) in the antrum, while being evaluated for dyspeptic symptoms (**> Fig. 1**). Imaging including endoscopic ultrasound and computed tomography suggested a cystic lesion in the antrum (**> Fig. 2**).

She underwent endoscopic resection of the cystic submucosal lesion using a tunneling technique (> Video 1). Marks were made around the lesion using a closed triangular knife in soft coagulation mode (effect 4, 80W). A submucosal lifting injection was performed with diluted indigo carmine dye at the proximal edge of the lesion using a sclerotherapy needle. Subsequently, a longitudinal incision measuring about 2 cm was made. The submucosal fibers along the incision were cleared and the gastroscope was passed into the tunnel. After performing submucosal dissection for about 1 cm, it was possible to visualize the submucosal cystic lesion. The surrounding attachments were systematically cleared using triangular and insulated-tip knives; care was taken to avoid injury to the cyst wall. After dissection had been completed, the lesion was sucked into the cap and brought out via the oral cavity (> Fig. 3). Histopathological examination revealed a large cyst consisting of multiple smaller cysts. Each cyst wall consisted of mucosa, submucosa, and muscularis propria, suggesting a diagnosis of gastric duplication cyst (> Fig. 4 a). In addition, a focal island of pancreatic acini lined by pyramidal cells could be seen, signifying pancreatic heterotopia (**> Fig. 4 b**).

Gastric duplication cysts are extremely rare and account for about 4% of all gastrointestinal duplication cysts [1]. Although, the majority of the cases are incidentally diagnosed, bleeding, pain, gastric outlet obstruction, and rarely malignant transformation have been reported [2]. The diagnosis is usually suspected

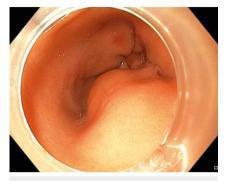

▶ Fig.1 Endoscopic view showing a submucosal bulge along the greater curvature in the antrum.

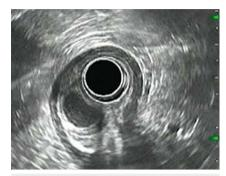

► Fig. 2 Endoscopic ultrasound view showing the cystic lesion in the antrum.

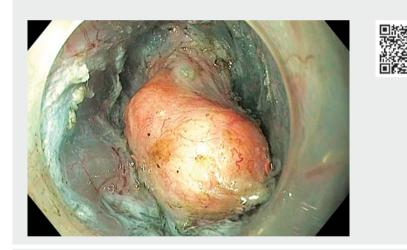

Video 1 Technique of submucosal tunneling endoscopic resection (STER) in a patient with a gastric duplication cyst.

on imaging, especially endoscopic ultrasound [3]. Traditionally, surgery has been used for the management of these lesions. With recent advancements in therapeutic endoscopy, a substantial proportion of these lesions can be resected using submucosal endoscopy techniques [4].

Endoscopy_UCTN_Code_CPL_1AN_2AD

Competing interests

The authors declare that they have no conflict of interest.

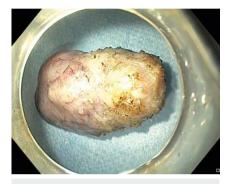

▶ Fig. 3 Macroscopic appearance of the resection specimen following en bloc removal of the cyst.

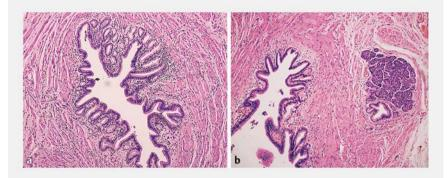

▶ Fig. 4 Histopathology of the resected specimen showing: **a** a cyst composed of a trilayer structure (mucosa, submucosa, and muscularis propria) consistent with a gastric duplication cyst; **b** ectopic pancreatic tissue within the gastric duplication cyst.

The authors

Radhika Chavan¹ Q Zaheer Nabi¹ Q Jahangeer Basha¹, Anuradha Sekaran², Santosh Darisetty¹, Palle Manohar Reddy¹, D. Nageshwar Reddy¹

- 1 Department of Gastroenterology, Asian Institute of Gastroenterology, Hyderabad, India
- 2 Department of Pathology, Asian Institute of Gastroenterology, Hyderabad, India

Corresponding author

Zaheer Nabi, MD, DNB

6-3-661, Asian Institute of Gastroenterology, Hyderabad-500082, India zaheernabi1978@gmail.com

References

- Kim SM, Ha MH, Seo JE et al. Gastric duplication cysts in adults: a report of three cases. | Gastric Cancer 2015; 15: 58–63
- [2] Kuraoka K, Nakayama H, Kagawa T et al. Adenocarcinoma arising from a gastric duplication cyst with invasion to the stomach: a case report with literature review. J Clin Pathol 2004; 57: 428–431
- [3] Hlouschek V, Domagk D, Naehrig J et al. Gastric duplication cyst: a rare endosonographic finding in an adult. Scand J Gastroenterol 2005; 40: 1129–1131
- [4] Kim GH, Lee MW, Lee BE et al. Endoscopic submucosal dissection for gastric duplication cyst with heterotopic pancreas. Endoscopy 2021; 53: E19–E20

Bibliography

Endoscopy 2022; 54: E168–E169 **DOI** 10.1055/a-1463-2847 **ISSN** 0013-726X **published online** 28.4.2021 © 2021. Thieme. All rights reserved. Georg Thieme Verlag KG, Rüdigerstraße 14, 70469 Stuttgart, Germany

ENDOSCOPY E-VIDEOS https://eref.thieme.de/e-videos



Endoscopy E-Videos is an open access online section, reporting on interesting cases

and new techniques in gastroenterological endoscopy. All papers include a high quality video and all contributions are freely accessible online. Processing charges apply (currently EUR 375), discounts and wavers acc. to HINARI are available.

This section has its own submission website at https://mc.manuscriptcentral.com/e-videos