

A case of gastric carcinosarcoma

Carcinosarcoma is a malignant tumor consisting of both epithelial and mesenchymal elements that rarely occurs in the stomach [1]. We present a case of gastric carcinosarcoma presenting as anemia and with interesting endoscopic features. An 83-year-old woman with a history of pulmonary tuberculosis underwent esophagogastroduodenoscopy (EGD) because of anemia (hemoglobin 6.3 g/dL) that had been diagnosed 2 weeks previously. EGD revealed an ulcerative lesion in the gastric antrum (● Fig. 1). An exophytic mass was protruding from the ulcer base and was covered with whitish exudates and clotted blood (● Fig. 2). A biopsy specimen was obtained from the ulcerative lesion, and a pathological diagnosis of adenocarcinoma was made. The ulcerative lesion was suspected to be the source of bleeding and the cause of the patient's anemia. No other source of bleeding was evident. The patient subsequently underwent gastrectomy and extirpation of the affected lymph nodes (● Fig. 3). Histopathologically, the tumor was seen to involve all the layers of the gastric wall and to consist of both epithelial and spindle cells (● Fig. 4). The epithelial cells had a solid growth pattern with foci of tubular growth (● Fig. 5). Proliferation of spindle cells with marked cytological atypia was seen across most of the tumor (● Fig. 6). Histochemistry was positive for cytokeratin in the epithelial component. The spindle cells stained intensively for vimentin, although neither muscular nor neural differentiation was evident. The tumor was finally diagnosed as a gastric carcinosarcoma.

Carcinosarcomas in the stomach may be polypoid, exophytic, or endophytic, with generally ulcerated surfaces; they frequently infiltrate the gastric wall in the antral or pyloric region and form large tumor masses [2–5]. Gastric carcinosarcoma should be taken into consideration when a giant gastric tumor shows endoscopic features that are atypical of gastric cancer.

Endoscopy_UCTN_Code_CCL_1AB_2AD_3AB

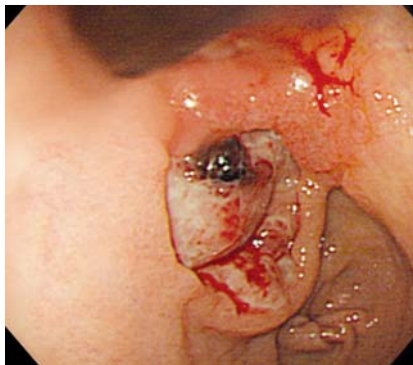

Fig. 1 Endoscopy showing an ulcerative lesion in the gastric antrum.

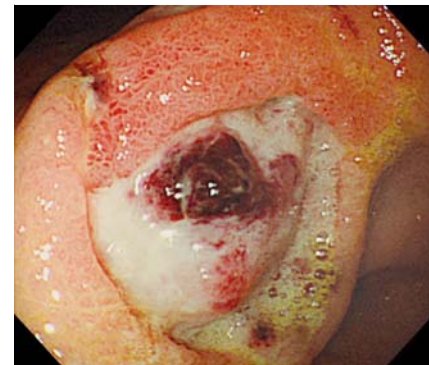

Fig. 2 Endoscopy showing an exophytic mass protruding from the base of the gastric ulcer.



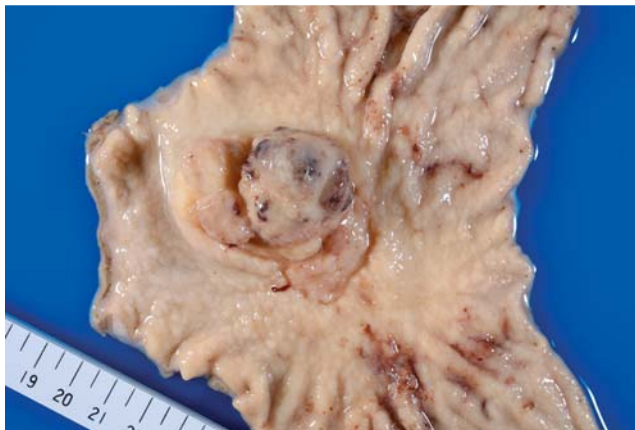

Fig. 3 The resected specimen with the protruding mass devoid of mucosa.

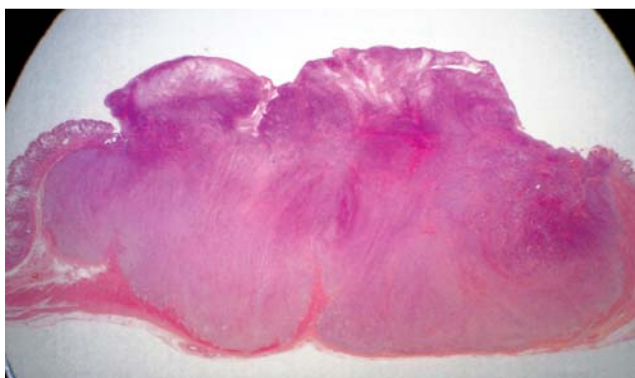

Fig. 4 Histopathological section showing the tumor involving all the layers of the gastric wall.

R. Kikuyama¹, K. Tanaka², S. Tano¹, T. Iguchi¹, K. Nishikawa¹, T. Harada¹, K. Uchida³, S. Nagaya⁴, N. Noda⁵, M. Noda⁶, Y. Takei¹

¹ Department of Gastroenterology, Mie University Hospital, Tsu, Japan

² Department of Endoscopic Medicine, Mie University Hospital, Tsu, Japan

³ Department of Pathology, Mie University Hospital, Tsu, Japan

⁴ Department of Internal Medicine, Ise Municipal General Hospital, Ise, Japan

⁵ Department of Surgery, Ise Municipal General Hospital, Ise, Japan

⁶ Department of Pathology, Ise Municipal General Hospital, Ise, Japan

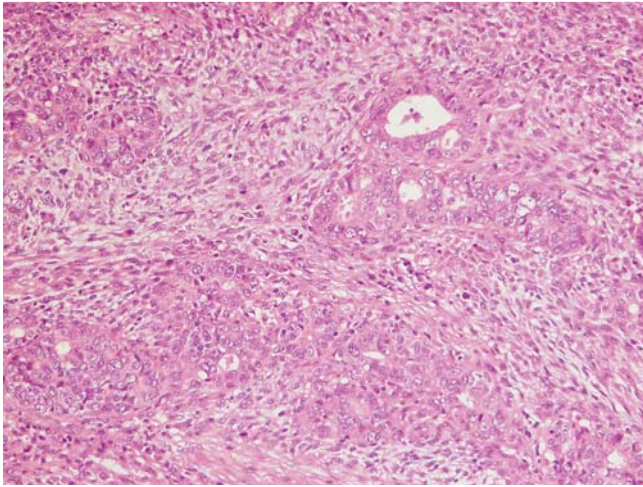

Fig. 5 Epithelial cells displaying a solid growth pattern, with foci of cells showing tubular growth (hematoxylin and eosin; magnification $\times 200$).

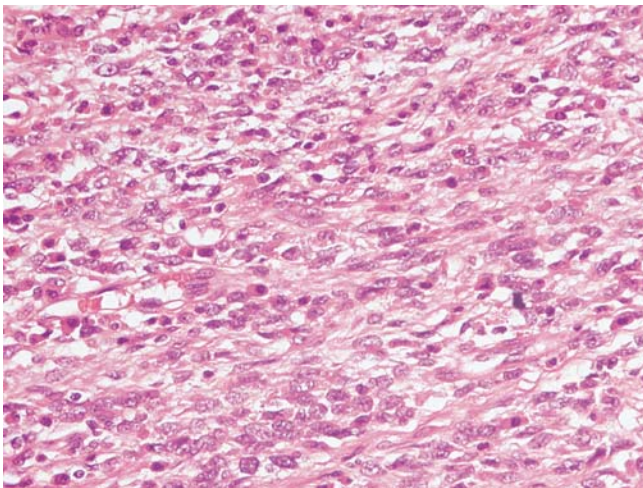

Fig. 6 A large part of the tumor was seen to consist of proliferating spindle cells with marked cytological atypia (hematoxylin and eosin; magnification $\times 400$).

References

- 1 Tanimura H, Furuta M. Carcinosarcoma of the stomach. *Am J Surg* 1967; 113: 702–709
- 2 Yamazaki K. A gastric carcinosarcoma with neuroendocrine cell differentiation and undifferentiated spindle-shaped sarcoma component possibly progressing from the conventional tubular adenocarcinoma; an immunohisto-chemical and ultrastructural study. *Virchows Arch* 2003; 442: 77–81
- 3 Kayaselcuk F, Tuncer I, Toyganozu Y et al. Carcinosarcoma of the stomach. *Pathol Oncol Res* 2002; 8: 275–277
- 4 Maiorana A, Fante R, Maria Cesinaro A et al. Synchronous occurrence of epithelial and stromal tumors in the stomach: a report of 6 cases. *Arch Pathol Lab Med* 2000; 124: 682–686
- 5 Ikeda Y, Kosugi S, Nishikura K et al. Gastric carcinosarcoma presenting as a huge epigastric mass. *Gastric Cancer* 2007; 10: 63–68

Bibliography

DOI 10.1055/s-0029-1214937

Endoscopy 2009; 41: E220–E221

© Georg Thieme Verlag KG Stuttgart · New York ·

ISSN 0013-726X

Corresponding author

K. Tanaka, MD

Department of Endoscopic Medicine

Mie University Hospital

2-174 Edobashi

Tsu Mie 514-8507

Japan

Fax: +81-59-2315200

kyosuket@qa2.so-net.ne.jp