

# A Clinical Approach to Arterial Ischemic Childhood Stroke: Increasing Knowledge over the Last Decade

Maja Steinlin<sup>1</sup>

<sup>1</sup>Department of Neuropaediatrics, University Children's Hospital, Bern, Switzerland

**Address for correspondence and reprint requests** Prof. Dr. Maja Steinlin, Neuropaediatrics, University Children's Hospital, Inselspital, 3010 Bern, Switzerland (e-mail: maja.steinlin@insel.ch).

Neuropediatrics 2012;43:1–9.

## Abstract

Childhood stroke is increasingly being recognized as an important burden not only for affected children and families, but also for socioeconomic reasons. A primary problem is delayed diagnosis, due to the many mimics of childhood stroke, and the variety of manifesting symptoms. The most important is hemiparesis (with/without dysphasia or facial palsy), but ataxia, seizures, and many more are also possible. Suspicion of stroke has to be ascertained by neuroimaging, gold standard being (diffusion weighted) magnetic resonance. Risk factors are multiple, but their presence might help to increase the suspicion of stroke. The most important factors are infectious/parainfectious etiologies, frequently possibly manifesting by transient focal cerebral arteriopathy (FCA). Cardiological underlying problems are the second most important. Arteriopathies can be detected in about half of the children, besides FCA and dissection and MoyaMoya disease are the most important. Hereditary coagulopathies increase the risk of stroke. There is still a controversy on best treatment in children: platelet antiaggregation and heparinization are used about equally. Thrombolysis is being discussed increasingly. Severity of symptoms at manifestation and on follow-up are not less significant in children than in young adults. About two-third of the children have significant residual neurological problems and a majority cognitive and behavior problems.

## Keywords

- ▶ childhood stroke
- ▶ risk factors
- ▶ etiology
- ▶ treatment
- ▶ manifestation
- ▶ outcome

Stroke is a rare, but terrifying and devastating disease in childhood. Over the last two decades, childhood stroke is increasingly being recognized as an important cause of childhood morbidity and ranges among the top 10 causes of death in children.<sup>1–3</sup> Thus childhood stroke is an important burden, not only for affected children and their families, but also for health insurances and socioeconomic reasons. The costs for pediatric stroke are substantial: In an North American study, the average cost of a childhood stroke admission was \$81,869, the average adjusted 5 years costs are \$135,161.<sup>4</sup> International data suggest an incidence of childhood stroke of ~2 to 5/100,000 children per year.<sup>1</sup> Data from the Swiss Neuropediatric Stroke Registry suggest an inci-

dence for arterial ischemic stroke (AIS) in childhood of 2.1/100,000 children per year.<sup>5</sup> There is a suggestion of a higher incidence, due to clinically unrecognized events.<sup>6</sup> For yet unknown reasons there is a worldwide male predominance in childhood stroke.<sup>7,8</sup>

Many excellent reviews have been published recently.<sup>1,9–12</sup> There are three guidelines for treatment published.<sup>13–15</sup> This article will not attempt to give a review of the subject, but will try to guide a physician through many aspects one has to consider, dealing with a child with acute arterial ischemic stroke, from emergency to the long-term follow-up and giving some inputs on differential diagnosis, work-up, and treatment as linked to the symptoms and

received  
April 18, 2011  
accepted after revision  
February 3, 2012

Copyright © 2012 by Thieme Medical Publishers, Inc., 333 Seventh Avenue, New York, NY 10001, USA.  
Tel: +1(212) 584-4662.

DOI <http://dx.doi.org/10.1055/s-0032-1307449>.  
ISSN 0174-304X.

findings which might alert the physician to it. For clarification, the reader is asked to consult the summaries of risk factors and investigations in the given tables. The information of this paper is based on published studies or consensus papers, but in case of missing information the current proceedings at the University Children's Hospital in Bern including our own experience through the "Swiss Neuropaediatric Stroke Registry" (SNPSR) are described.

## The Problem of Delayed Diagnosis

An important problem of childhood stroke is the delayed diagnosis.<sup>16-19</sup> Missing awareness by parents and professionals of the possibility of a stroke already in children is a major concern. The second most important problem is the difficult differential diagnosis. Shellhaas et al (2006)<sup>20</sup> could show that 21% of children presenting with suspicion of stroke had a different disease, in 60% of them a "nonbenign" etiology like seizures of different origin, posterior leukoencephalopathy, vascular anomalies, autoimmune inflammatory problems, infectious disease like abscess or encephalitis, brain tumor, drug toxicity or idiopathic intracranial hypertension. In contrary, Braun et al (2006)<sup>21</sup> could show that in 19/45 of the children presenting with ischemic stroke primary suspicion was a nonstroke etiology and that in 5/45 etiology of stroke had to be revised after diagnostic work-up. The mean interval from initial to final correct diagnosis was 7 days (3 hours to 7 years), the change of diagnosis led to therapeutic changes in 17 patients. Thus, any child presenting with history and/or symptoms which might be due to an arterial ischemic stroke, should get an immediate work-up, to prove or rule out this diagnosis.

## Signs and Symptoms at Manifestation

One of the reasons for the difficult primary diagnosis of stroke is certainly the variable symptoms and signs at manifestation (→Fig. 1, SNPSR), which might occur at any age (→Fig. 2, SNPSR). Thus, in the following section presenting symptoms of stroke, their differential, and their possible link to risk factors of stroke are going to be discussed. This might help a physician in emergency to realize the possibility of stroke and to initiate fast the most important steps of investigations.

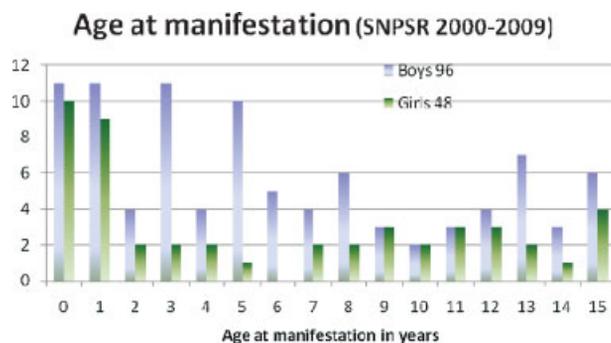

Figure 1 Age at manifestation of stroke (SNPSR).

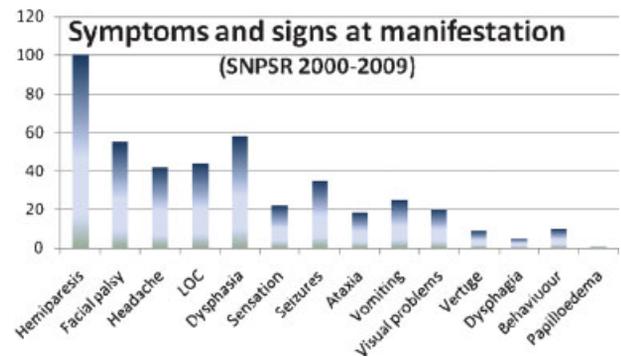

Figure 2 Symptoms at manifestation (SNPSR).

A total of 70 to 80% of the children present with *hemiparesis*, with or without *facial palsy*, or *dysphasia*.<sup>5</sup> Dysphasia in childhood is not limited to stroke of the dominant side, most likely due to the immature lateralization of language.<sup>22</sup> Focal signs and symptoms are usually related to the localization of the ischemic lesion, however one has to be aware that also children with isolated thalamic stroke might present with hemiplegia and/or dysphasia. In contrast, ataxia is a typical symptom of an infratentorial stroke, but not limited to cerebellar lesions. Some children show nonfocal symptoms as headache, vomiting, or change of level of consciousness.<sup>2,5</sup> Headaches are present in 30% of children, before, with or shortly after the onset of symptoms.<sup>5,23</sup> Most important differential diagnosis are certainly hemiplegic migraine or dissection of carotid or vertebral artery. For the diagnosis of hemiplegic migraine, family or personal history and careful evaluation of presenting symptoms are most helpful. Hemiplegic migraine typically presents with a Jacksonian march of symptoms, which is different to the sudden onset of symptoms due to ischaemia.<sup>24</sup> In our experience: children with hemiplegic migraine are frightened by their neurological loss of functions, but stroke patients show an astonishing neglect to their severe symptoms. *Occipital headaches* in children might be the first symptom of a cerebellar stroke and/or extracranial dissection. In the presence of an extracranial dissection the children might complain about ipsilateral pain of neck or face, in the presence of intracranial dissection about half-sided headache. The pain related to dissections is usually violent, nonpulsating, and lasting for hours or days. The focal neurological symptoms encountered are typically supratentorial in cases of carotid dissection and infratentorial (like cranial nerve dysfunction, Horner syndrome, diplopia, swallowing problems) in cases of vertebral dissections,<sup>25,26</sup> although Horner and cranial nerve palsy can also be present in case of a carotid dissection.<sup>27</sup> The dissection and therefore the pain might precede the acute ischemia by days, transient ischemic symptoms as warning signs are frequent. Mild to moderate *changes of level of consciousness* are present in one-third of children with ischemic stroke. They differ from hemorrhagic stroke, where loss of consciousness and coma are much more frequent.<sup>21</sup> Total 20% of children with stroke present *seizures* during the first hours or days after stroke.<sup>28,29</sup> It is our experience that seizures more frequently



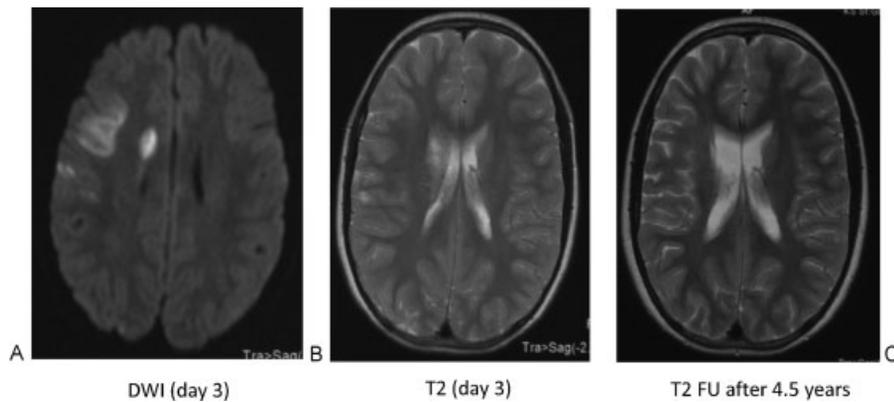

**Figure 3** MR imaging showing better visualization of subacute ischemic lesion at day 3 in DWI (A) than in T2 weighted images (B). Follow-up images (C) revealing ischemic sequelae 4.5 years after stroke corresponding to extension of primary DWI ischemic lesion at day 3.

occur during the first hours or days after the stroke, than actually at manifestation of the stroke, which is also supported by the paper of York-Corrales et al<sup>30</sup>. *Age at time of stroke* has an influence on possible symptoms: children <1 year are more likely to present with seizures and altered mental stage and children > 1 year with focal neurological signs.<sup>31</sup>

### Neuroimaging

The multifarious symptoms and the difficulties in diagnosis point to the importance of neuroimaging in a child with suspicion of childhood stroke, not only for diagnostic purposes, but also for evaluation of etiology and outcome.<sup>32,33</sup> Computed tomography has the advantage of being readily available in emergency, but the disadvantage of missing out

on early, small, or infratentorial ischemia. The golden standard is certainly magnetic resonance imaging with diffusion weighted images, revealing the ischemia within minutes and giving early on an accurate measure of the extension of ischemic area (► **Fig. 3**). T1, T2, and gradient echo sequences supplement the initial investigation.<sup>34</sup> Early MRI with its diffusion and perfusion-weighted sequences is not only useful to detect ischaemia, but also for the differential diagnosis of many mimics of childhood stroke as acute demyelinating encephalopathy and hemiplegic migraine. Although CT is the emergency image of choice to search for a hemorrhage, acute hemorrhage can also be detected by MRI. Early MR also gives the opportunity to detect vasculopathies by a MR angiography (► **Fig. 4**). This is important in view of recent data showing that 53% of children with arterial ischemic stroke show arteriopathies,<sup>12</sup> Inclusion of the neck vessels for imaging is



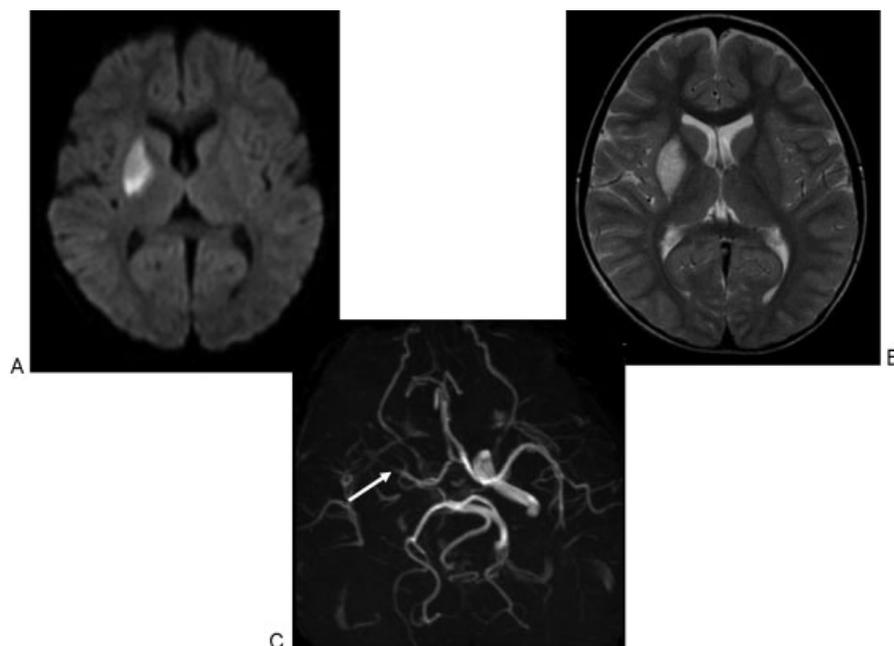

**Figure 4** A 5-year-old boy presenting with acute hemiparesis left sided. The axial DWI (A) and T2 weighted (B) images show a subacute ischemic lesion of basal ganglia right-sided. (C) MR angiography demonstrates occlusion of M1 segment of medial cerebral artery.



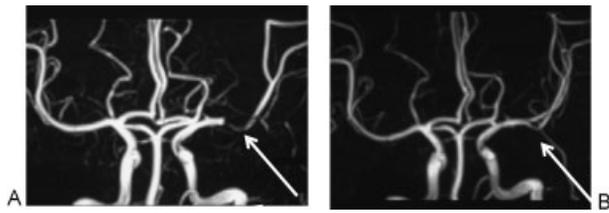

**Figure 5** A 15-year-old boy presenting with acute right-sided hemiplegia. MR angio reveals severe stenosis of left sided medial cerebral artery (A) with significant recanalization 6 months later (B).

requested, as 25% of the children show lesions of cervical vessels<sup>34</sup> Best sequences for detection of dissections are a combination of (contrast-enhanced) MRA and nonfat and fat suppressed T1 weighted images of cervicocranial vessels.<sup>35</sup> In view of the frequency of arteriopathy CT angiography might be equal to MR angiography, but both are known to miss the information from fat suppressed images.<sup>8,36</sup> Vascular ultrasound is missing ~20% of dissections,<sup>37</sup> but is an easy method for following up on vasculopathies. More accurate information for follow-up is available by MR angiography (→Fig. 5). Although conventional angiography is still the gold standard for detecting dissections and vasculitis, it is rarely performed in childhood stroke and has its indication for specific questions or in cases of endovascular treatments.

## Risk factors

Published data over the last two decades have revealed that AIS has different etiological characteristics in children than in adults.<sup>1,3,5,10,12</sup> Knowledge on childhood AIS risk factors has grown considerably in recent years and it has been shown that childhood stroke is a multiple risk problem.<sup>1,5</sup> →Table 1 gives an overview on the many reported risk factors in childhood stroke, the leading symptoms, and primary investigations. However, knowledge of relationship between the various risk factors is still very limited, thus an evidence-based understanding of optimal treatment is still missing.<sup>10</sup>

*Arteriopathies* can be detected in about half of the children after stroke.<sup>11,12,38–40</sup> A total of 32% consist of the above discussed focal cerebral arteriopathy (FCA) related to infection or postvaricella syndrome. A total of 22% are due to arterial dissection. Beside infection other triggers do play a role in its occurrence: the most frequent is a (bagatelle-) trauma, but others such as cervical manipulation or skeletal abnormalities, homocysteinaemia and MTHFR mutations, connective tissue disease as Marfan syndrome, and migraine are also reported.<sup>25,41–43</sup> Moyamoya (primary or secondary) is responsible for another 22% of arteriopathies and is the etiology of ~6% of childhood arterial ischemic stroke.<sup>38,44</sup> It is characterized by progressive stenosis of the apices of intracranial internal carotid involving anterior and medial cerebral artery. Secondary Moyamoya can be seen in children with sickle cell disease, neurofibromatosis, and Down syndrome. The frequency of sickle cell disease in a childhood stroke population depends on the geographical area. In continental Europe sickle cell disease is rare. However, due to the possible

prophylactic treatment it is important to detect early.<sup>23</sup> Primary arteritis of the central nervous system (PACNS) was thought to be rare, however recent work from Bensler et al<sup>45</sup> suggests it to be underdiagnosed. Nonprogressive medium to large PCNS might be one of the etiologies for transient focal arteriopathies. Typically it shows by a stenosis of proximal medial cerebral artery with gadolinium enhancing wall thickening. CSF opening pressure is elevated, but cells and protein normal. Infectious etiology, especially varicella, has to be considered. Progressive medium to large vessel PACNS manifest by preceding symptoms as headache, cognitive dysfunction, and behavioral changes followed secondarily by a focal stroke. Imaging findings are similar to the none progressive medium to large vasculitis, but involve proximal and distal arteries and might include several vessel beds. Bilateral lesions are rare. Opening pressure of CSF is elevated, but in this form cells (lymphocytes) and protein are usually elevated. Small vessel CNS vasculitis is the classical form of PACNS with slowly progressive symptoms and the typical laboratory findings of vasculitis.

For children important risk factors are *infectious and parainfectious etiologies*.<sup>5,46,47</sup> Major infections such as sepsis and meningitis have long been recognized as risk factors for stroke. However, over the last two decades more and more reports on minor infections related to stroke have been published. Besides Varicella<sup>48,49</sup> other pathogens as Borrelia, mycoplasma, enterovirus, and parvovirus<sup>1</sup> are also thought to provoke cerebral ischemia. One of the important pathophysiology for infection triggered ischemia might be transient FCA. The current understanding is that a parainfectious reaction leads to a *focal arteriopathy*, as it is shown in a case of varicella zoster related focal arteriitis.<sup>50</sup> Recently, upper respiratory infections have been related to this transient arteriopathy, further supporting the parainfectious etiology.<sup>46</sup> More and more information points to the idea, that an inflammatory reaction plays an important role in idiopathic childhood stroke.<sup>51,52</sup> The most frequent etiology related to FCA is sickle cell disease, altered inflammation signaling plays an important role too.<sup>53</sup> In addition, acute infection is shown to be a risk factor and potential trigger for spontaneous cervical artery dissection.<sup>42</sup>

The second most important risk factor for childhood stroke are *cardiac problems*.<sup>1,5</sup> Peri-interventional insults remain frequently undetected, but catheter interventions have a significant risk of stroke.<sup>54</sup> During heart operations, but especially during the days after the operation, children are at high risk for an embolic complication. Also for strokes related to cardiac problems co-risk factors as elevated lipoprotein a, MTHFR mutation, homocysteinemia, hereditary coagulopathies, or infections might be detected.

Rare, but important for a pediatric population are *metabolic infarctions*.<sup>55,56</sup> Energy depletion leads to ischemic lesions in mitochondrial problems. In urea cycle disorders (especially OTC), toxic deposits lead to destruction of cerebral tissue. For this reason, metabolic infarctions do not occur in a vascular territory, MELAS for example shows a predilection for occipital infarctions. Other metabolic problems such as Fabry disease lead to a focal arteriopathy, metabolic disorders

**Table 1** Risk Factors and Investigations in Childhood Stroke (Second Variant)

Summary of Risk Factors	Symptomatic Key	Diagnostic Investigations
<b>Cardiac Problems</b>		
Congenital malformations, cardiomyopathy	PH, clinical examination	Echocardiography, ECG
Endocarditis	General condition, fever, microemboli	Blood cultures, echocardiography
<b>Vasculopathy</b>		
Moyamoya	Recurrent episodes	MR-angiography, vascular sonography
Fibromuscular dysplasia	High blood pressure	
Arterial dissection	Minor trauma, infectionb	MR-angiography, fat suppressed MR-imaging, vascular sonography
Transient focal arteriopathy	Varicella, Borrelia, viral infection	MR-angiography, infection + vasculitis parameter, serologies
<b>Vasculitis</b>		
Nonprogressive medium to large vasculitis	Acute stroke	CSF opening pressure MR with focal enhancing vasculopathy
Progressive medium to large vasculitis	Progressive symptoms followed by acute stroke	CSF opening pressure, cells and protein MR with focal enhancing vasculopathy
Lupus, antiphospholipid-AB syndrome, systemic diseases, ZNS-vasculitis, others	Clinical symptoms	Elevated BSR, pathological coagulation (aPPT), lupus AC, anticardiolipin AB, ANCA, other AB, MRI, MR-angio, SPECT
<b>Coagulopathies/Hematological Problems</b>		
Hereditary coagulopathy	FH and PH, risk situation	Level 1 testing: factor V (Leiden), pro-thrombin, protein C, protein S, homo-cystein, lipoprotein A, factor VIII level 2 testing: fibrinogen, factor IX+ XI
Lupus-/antiphospholipid-AB-syndrome	Clinical findings	Anticardiolipin-AB, lupus anticoagulants
CDG-syndrome	Retinitis pigmentosa, dysmorphic features	Transferrin electrophoresis, MRI
Sickle cell anemia	Splenomegaly, anemia	Electrophoresis of hemoglobin, vascular ultrasound
Anemia, Iron deficiency	Paleness	Red blood count, ferritin
<b>Connective Tissue Diseases and Metabolic Problems</b>		
Ehlers-Danlos-syndrome	Hyperlaxity articulations and skin	DNA, skin biopsy
Marfan-syndrome	FH, marfanoid habitus	DNA, echocardiography
Mitochondrial problems (MELAS)	FH, failure to trith, multiorgan problem, occipital infarctions	Lactate (blood, CSF), mDNA, enzymes In muscles and skin
Urea metabolic disorder	Acute/fluctuant neurological symptoms	AA, OA, ammonium
Molybdenum cofactor deficiency	seizures	Sulfite test in urine, AA in urine + serum, OA in urine
Homocystinuria	Marfanoid habitus	AA in urine
Aminoacidemia	Acute or remittent neurological symptoms	AA (urine, serum, CSF)
CDG-syndrome	See above	Transferrin electrophoresis
Glutaric acidemia type I	Macrocephaly, hypoplasia temporal lobe	OA in urine, Tandem (carnitine profile) serum

(Continued)

**Table 1** (Continued)

Summary of Risk Factors	Symptomatic Key	Diagnostic Investigations
Neurocutaneous Disorders		
Neurofibromatosis	Skin, typical signs	Clinical criteria for diagnosis, DNA
Sturge-Weber-syndrome	Skin	MRI
Arteriosclerosis		
Fabry disease	Skin, typical symptoms	Alphagalactosidase activity, DNA
Homocystinuria, ischemia	See above	Homocysteine (urine, blood), DNA
Syndromes of progeria	Clinic	Clinical diagnosis
Dyslipoproteinemia	Atheromas, arcus lipemic	Electrophoresis of lipids
Medications		
Heroin, cocaine, sympathomimetic	History	Drug screening
Migraine	FH, PH	

AA, amino acids; OA, organic acids; AB, antibodies; CDG, carbohydrate deficient glycoprotein-syndrome; FH, family history; PH, personal history.

might also lead to cardiomyopathy or rhythmic problem, which in turn might provoke an embolic ischemia.

The risk for stroke in children is increased by the presence of additional factors such as hereditary coagulopathy.<sup>57–60</sup> The most relevant are antithrombin deficiency, protein C deficiency, elevated lipoprotein A, and antiphospholipid antibodies. Combination of the presence of hereditary coagulopathies doubles the risk of stroke.

In the last few years, more and more evidence has been detected that also iron deficiency or low ferritin might increase the risk of stroke.<sup>61</sup> Preschool children are known to have an iron deficiency in 4 to 6%. Therefore, beside frequent infections, iron deficiency might be an explanation why preschool children have a high risk of arterial ischemic stroke.

## Investigations

Although in the majority one or more risk factors for stroke in childhood can be detected,<sup>5</sup> more exact pathophysiological knowledge, especially on interference of different risk factors is still not present. Thus, a thorough course of investigations in each child after AIS is suggested.

Neuroimaging is the first investigation. Special attention has to be drawn to perform all necessary sequences and to image not only head, but also neck (see above). Vascular ultrasound is an easy investigation to follow on known arteriopathies with stenosis, but has a limitation for detection especially for dissections.

A cardiac investigation with electrocardiogram to look for rhythmic abnormalities and an echocardiography to search for structural or functional abnormalities is mandatory. Whether children need beside a transthoracic echocardiography also a transesophageal echo is still a matter of discussion. A recent paper shows the limitation for transthoracic echocardiography including bubble echo's to detect a foramen ovale with a sensitivity of 88%.<sup>62</sup>

As pediatric stroke is a multiple risk problem, laboratory investigations should be performed on a broad basis, including always search for infections, vasculitis, thrombophilia, and metabolic problems. ► **Table 2** gives a suggestion, on how to proceed with the necessary laboratory investigations.

## Controversies on Treatment

Up to date, there are three guidelines on management of acute stroke in childhood.<sup>13–15</sup> However, all three guidelines are not based on data from pediatric studies, but rather represent expert opinions or conclusions that have been drawn from adult studies. There is a broad agreement between professional about supportive treatment within the first few days: careful monitoring with body temperature < 36.5°C, blood pressure adjusted to cerebral needs, treatment of dyselectrolytemia, hypoglycemia, and seizures. Especially in children with large volume and/or infratentorial ischemia, there is a high risk of malignant swelling. Early decompressive surgery has to be evaluated in these children,<sup>63,64</sup> thus careful monitoring on an intensive care unit in these children is mandatory. Thrombolysis is shown to be feasible and successful in children.<sup>65,66</sup> However, there is still missing evidence, that outcome of children can be influenced positively by this potentially also harmful treatment. There are few case reports, where children were successfully treated endovascularly by recanalization devices.<sup>67</sup> The main discussion on acute treatment is heparinization versus aspirin. In the UK and American guidelines aspirin (3 to 5 mg/kg BW) is the treatment of choice, except for some special indications as cardiac embolism or extracranial dissection. In the chest guidelines heparinization during the acute phase till exclusion of cardiac problem or dissection is preferred over initial aspirin. In a study from Colorado and Germany, it was shown that anticoagulation during the first 4 weeks in children with arteriopathy (exclusion of Moyamoya) might be safe and worthwhile an evaluation.<sup>68</sup> In an international

**Table 2** Investigations

<b>MR imaging and MR angiography (including neck)</b>
Level 2: vascular sonography, conventional angiography
<b>Echocardiography and ECG</b>
Level 2: transoesophageal echocardiography
<b>Laboratory investigations</b>
BC including red and white parameter, platelets, BSR, PCR, Quick, aPTT, Ferritin
Level 2 testing: electrophoresis haemoglobin
<b>Infections</b>
Level 1: BC, CRP, BSR and serology for borreliosis
Level 2 testing: further serologies
<b>Coagulopathies</b>
Level 1 testing: factor V (Leiden) and pro-thrombin mutations, protein C, protein S, homo-cystein, lipoprotein A, factor VIII, MTHFR mutation
Level 2 testing: fibrinogen, factor IX+ XI
<b>Vasculitis screening</b>
Level 1 testing: BSR, aPTT, ANA, Lupus anticoagulants, anticardiolipin-antibodies
Level 2 testing: ANCA, C3, C4, other immunological testing
<b>Metabolic screening</b>
Level 1 testing: lactate, ammonium, AA and OA in urine, lipid profile, homocysteine
Level 2 testing: alpha-galactosidase transferring electrophoresis, carnitine profile, sulphite test in urine
On special indication: drug screening
<b>Cerebrospinal fluid (especially in case of focal vasculopathy)</b>
Level 1 testing: opening pressure, cells, glucose, protein, lactate
Level 2 testing: PCR Varicella, oligoclonal AB, further infectiological investigations

observational study, the variety of practical approaches in treatment decisions all over the world have been illustrated.<sup>69</sup> Aspirin in a dosage of 2 to 3 mg/kg BW for prophylactic treatment after the acute phase is accepted by most professionals.

## Outcome and Prognosis

For many decades, it was assumed that stroke in childhood is less devastating in children than in adults, concerning not only initial manifestation but also outcome. However, our recent study reveals that severity and outcome of arterial ischemic stroke in children and young adults (up to 40 years) are similar.<sup>70</sup> Mortality in children is around 10 to 20%.<sup>3,5,71</sup> In two-thirds of the children, lifelong handicap has to be expected. There are neurological residual symptoms in two-thirds of children.<sup>69,71,79,80</sup> In the majority, these consist of hemiparesis with and without facial involvement and/or dysphasia; but ataxia, ophthalmological problems, seizures, and many more are also reported. However, most pronounced for these children and their families are lifelong neurocognitive and behavior problems.<sup>72–75</sup> There is still only limited knowledge on prognostic factors for outcome. It has been shown that the long-standing believe that younger children have better prognosis has to be revised.<sup>74,75</sup> Neuroimaging might play a major role for prognosis, but knowledge

is still limited.<sup>32,33,76</sup> The burden of possible recurrence of stroke should not be neglected. Risk of recurrence is between 10 and 20%.<sup>39,77</sup>

In summary, there are many areas of limited knowledge and controversies in childhood arterial ischemic stroke.<sup>78</sup> There is an urgent need of international and multicenter studies to gain knowledge, not only on treatment options, but also on natural course of the disease and prognostic factors.

## Acknowledgments

I would like to thank Professor Gerhard Schroth, Department of Neuroimaging, University Hospital Bern, for providing the illustrations and Monica Knoll for help in preparation of the manuscript. I would also like to thank all the children and parents of the Swiss Neuropediatric Stroke Registry for helping to increase our knowledge of childhood stroke.

## References

- 1 Amlie-Lefond C, Sébire G, Fullerton HJ. Recent developments in childhood arterial ischaemic stroke. *Lancet Neurol* 2008;7(5):425–435
- 2 Lynch JK, Hirtz DG, DeVeber G, Nelson KB. Report of the National Institute of Neurological Disorders and Stroke workshop on perinatal and childhood stroke. *Pediatrics* 2002;109(1):116–123

- 3 Mallick AA, Ganesan V, O'Callaghan FJ. Mortality from childhood stroke in England and Wales, 1921-2000. *Arch Dis Child* 2010;95(1):12-19
- 4 Gardner MA, Hills NK, Sidney S, Johnston SC, Fullerton HJ. The 5-year direct medical cost of neonatal and childhood stroke in a population-based cohort. *Neurology* 2010;74(5):372-378
- 5 Steinlin M, Pfister I, Pavlovic J, et al; Swiss Societies of Paediatric Neurology and Neonatology. The first three years of the Swiss Neuropaediatric Stroke Registry (SNPSR): a population-based study of incidence, symptoms and risk factors. *Neuropediatrics* 2005;36(2):90-97
- 6 Agrawal N, Johnston SC, Wu YW, Sidney S, Fullerton HJ. Imaging data reveal a higher pediatric stroke incidence than prior US estimates. *Stroke* 2009;40(11):3415-3421
- 7 Golomb MR, Fullerton HJ, Nowak-Gottl U, Deveber G; International Pediatric Stroke Study Group. Male predominance in childhood ischemic stroke: findings from the international pediatric stroke study. *Stroke* 2009;40(1):52-57
- 8 Tan MA, DeVeber G, Kirton A, Vidarsson L, MacGregor D, Shroff M. Low detection rate of craniocervical arterial dissection in children using time-of-flight magnetic resonance angiography: causes and strategies to improve diagnosis. *J Child Neurol* 2009;24(10):1250-1257
- 9 Bernard TJ, Goldenberg NA. Pediatric arterial ischemic stroke. *Hematol Oncol North Am* 2010;24:167-80
- 10 Bernard TJ, Goldenberg NA. Pediatric arterial ischemic stroke. *Pediatr Clin North Am* 2008;55(2):323-338, viii
- 11 Fox CK, Fullerton HJ. Recent advances in childhood arterial ischemic stroke. *Curr Atheroscler Rep* 2010;12(4):217-224
- 12 Mackay MT, Wiznitzer M, Benedict SL, Lee KJ, Deveber GA, Ganesan V; International Pediatric Stroke Study Group. Arterial ischemic stroke risk factors: the International Pediatric Stroke Study. *Ann Neurol* 2011;69(1):130-140
- 13 Monagle P, Chan A, Massicotte P, et al. Antithrombotic therapy in children: the Seventh ACCP Conference on Antithrombotic and Thrombolytic Therapy. *Chest* 2004;126:645-687S
- 14 Roach ES, Golomb MR, Adams R, et al; American Heart Association Stroke Council; Council on Cardiovascular Disease in the Young. Management of stroke in infants and children: a scientific statement from a Special Writing Group of the American Heart Association Stroke Council and the Council on Cardiovascular Disease in the Young. *Stroke* 2008;39(9):2644-2691
- 15 Royal College of Physicians, Pediatric Stroke Working Group. Stroke in childhood: clinical guidelines for diagnosis, management and rehabilitation. 2004
- 16 Martin C, von Elm E, El Koussy M, Boltshauser E, Steinlin M. Delayed diagnosis of acute ischemic stroke in children: a registry based study in Switzerland. *Swiss Med Wkly* 2011;19141w 13281
- 17 McGlennan C, Ganesan V. Delays in investigation and management of acute arterial ischaemic stroke in children. *Dev Med Child Neurol* 2008;50(7):537-540
- 18 Rafay MF, Pontigon AM, Chiang J, et al. Delay to diagnosis in acute pediatric arterial ischemic stroke. *Stroke* 2009;40(1):58-64
- 19 Srinivasan J, Miller SP, Phan TG, Mackay MT. Delayed recognition of initial stroke in children: need for increased awareness. *Pediatrics* 2009;124(2):e227-e234
- 20 Shellhaas RA, Smith SE, O'Tool E, Licht DJ, Ichord RN. Mimics of childhood stroke: characteristics of a prospective cohort. *Pediatrics* 2006;118(2):704-709
- 21 Braun KP, Kappelle LJ, Kirkham FJ, Deveber G. Diagnostic pitfalls in paediatric ischaemic stroke. *Dev Med Child Neurol* 2006;48(12):985-990
- 22 Everts R, Lidzba K, Wilke M, et al. Strengthening of laterality of verbal and visuospatial functions during childhood and adolescence. *Hum Brain Mapp* 2009;30(2):473-483
- 23 Adams RJ, McKie VC, Hsu L, et al. Prevention of a first stroke by transfusions in children with sickle cell anemia and abnormal results on transcranial Doppler ultrasonography. *N Engl J Med* 1998;339(1):5-11
- 24 Thompson JK. Diagnosis of head pain: an idiographic approach to assessment and classification. *Headache* 1982;22(5):221-232
- 25 Fullerton HJ, Johnston SC, Smith WS. Arterial dissection and stroke in children. *Neurology* 2001;57(7):1155-1160
- 26 Rafay MF, Armstrong D, Deveber G, Domi T, Chan A, MacGregor DL. Craniocervical arterial dissection in children: clinical and radiographic presentation and outcome. *J Child Neurol* 2006;21(1):8-16
- 27 Krasravi N, Leung A, Silver I, Burneo JG. Dissection of the internal carotid artery causing Horner syndrome and palsy of nerve XII. *CMAJ* 2010;15:182
- 28 Abend NS, Beslow LA, Smith SE, et al. Seizures as a presenting symptom of acute arterial ischemic stroke in childhood. *J Pediatr* 2011;159(3):479-483
- 29 Shing RK, Zecavati N, Shing J, et al. Seizures in childhood stroke. *J Pediatr* 2011
- 30 Yock-Corrales A, Mackay MT, Mosley I, Maixner W, Babl FE. Acute childhood arterial ischemic and hemorrhagic stroke in the emergency department. *Ann Emerg Med* 2011;58(2):156-163
- 31 Zimmer JA, Garg BP, Williams LS, Golomb MR. Age-related variation in presenting signs of childhood arterial ischemic stroke. *Pediatr Neurol* 2007;37(3):171-175
- 32 Buerki S, Roellin K, Remonda L, et al. Neuroimaging in childhood arterial ischaemic stroke: evaluation of imaging modalities and aetiologies. *Dev Med Child Neurol* 2010;52(11):1033-1037
- 33 Jones BP, Ganesan V, Saunders DE, Chong WK. Imaging in childhood arterial ischaemic stroke. *Neuroradiology* 2010;52(6):577-589
- 34 Bash S, Villablanca JP, Jahan R, et al. Intracranial vascular stenosis and occlusive disease: evaluation with CT angiography, MR angiography, and digital subtraction angiography. *AJNR Am J Neuroradiol* 2005;26(5):1012-1021
- 35 Shah GV, Quint DJ, Trobe JD. Magnetic resonance imaging of suspected cervicocranial arterial dissections. *J Neuroophthalmol* 2004;24(4):315-318
- 36 Provenzale JM, Sarikaya B. Comparison of test performance characteristics of MRI, MR angiography, and CT angiography in the diagnosis of carotid and vertebral artery dissection: a review of the medical literature. *AJR Am J Roentgenol* 2009;193(4):1167-1174
- 37 Nebelsieck J, Sengelhoff C, Nassenstein I, et al. Sensitivity of neurovascular ultrasound for the detection of spontaneous cervical artery dissection. *J Clin Neurosci* 2009;16(1):79-82
- 38 Amlie-Lefond C, Bernard TJ, Sébire G, et al; International Pediatric Stroke Study Group. Predictors of cerebral arteriopathy in children with arterial ischemic stroke: results of the International Pediatric Stroke Study. *Circulation* 2009;119(10):1417-1423
- 39 Fullerton HJ, Wu YW, Sidney S, Johnston SC. Risk of recurrent childhood arterial ischemic stroke in a population-based cohort: the importance of cerebrovascular imaging. *Pediatrics* 2007;119(3):495-501
- 40 Mallick AA, O'Callaghan FJ. Risk factors and treatment outcomes of childhood stroke. *Expert Rev Neurother* 2010;10(8):1331-1346
- 41 Chabrier S, Lasjaunias P, Husson B, Landrieu P, Tardieu M. Ischaemic stroke from dissection of the craniocervical arteries in childhood: report of 12 patients. *Eur J Paediatr Neurol* 2003;7(1):39-42
- 42 Guillon B, Bousser MG. [Epidemiology and pathophysiology of spontaneous cervical artery dissection]. *J Neuroradiol* 2002;29(4):241-249
- 43 Lotze TE, Paolicchi J. Vertebral artery dissection and migraine headaches in children. *J Child Neurol* 2000;15(10):694-696
- 44 Smith ER, Scott RM. Moyamoya: epidemiology, presentation, and diagnosis. *Neurosurg Clin N Am* 2010;21(3):543-551
- 45 Hajj-Ali RA, Singhal AB, Benseler S, Molloy E, Calabrese LH. Primary angiitis of the CNS. *Lancet Neurol* 2011;10(6):561-572

- 46 Amlie-Lefond C, Fullerton HJ. Rashes, sniffles, and stroke: a role for infection in ischemic stroke of childhood. *Infect Disord Drug Targets* 2010;10(2):67–75
- 47 Bernard TJ, Fenton LZ, Apkon SD, et al. Biomarkers of hypercoagulability and inflammation in childhood-onset arterial ischemic stroke. *J Pediatr* 2010;156(4):651–656
- 48 Amlie-Lefond C, Jubelt B. Neurologic manifestations of varicella zoster virus infections. *Curr Neurol Neurosci Rep* 2009;9(6):430–434
- 49 Askalan R, Laughlin S, Mayank S, et al. Chickenpox and stroke in childhood: a study of frequency and causation. *Stroke* 2001;32(6):1257–1262
- 50 Berger TM, Caduff JH, Gebbers JO. Fatal varicella-zoster virus antigen-positive giant cell arteritis of the central nervous system. *Pediatr Infect Dis J* 2000;19(7):653–656
- 51 Riou EM, Amlie-Lefond C, Echenne B, Farmer M, Sébire G. Cerebrospinal fluid analysis in the diagnosis and treatment of arterial ischemic stroke. *Pediatr Neurol* 2008;38(1):1–9
- 52 Wang JJ, Jiang LQ, He B, Shi KL, Li JW, Zou LP. The association of CTLA-4 and CD28 gene polymorphisms with idiopathic ischemic stroke in the paediatric population. *Int J Immunogenet* 2009;36(2):113–118
- 53 Enenstein J, Milbauer L, Domingo E, et al. Proinflammatory phenotype with imbalance of KLF2 and RelA: risk of childhood stroke with sickle cell anemia. *Am J Hematol* 2010;85(1):18–23
- 54 McQuillen PS, Barkovich AJ, Hamrick SE, et al. Temporal and anatomic risk profile of brain injury with neonatal repair of congenital heart defects. *Stroke* 2007;38(2, Suppl):736–741
- 55 Testai FD, Gorelick PB. Inherited metabolic disorders and stroke part 1: Fabry disease and mitochondrial myopathy, encephalopathy, lactic acidosis, and strokelike episodes. *Arch Neurol* 2010;67(1):19–24
- 56 Testai FD, Gorelick PB. Inherited metabolic disorders and stroke part 2: homocystinuria, organic acidurias, and urea cycle disorders. *Arch Neurol* 2010;67(2):148–153
- 57 Bernard TJ, Manco-Johnson MJ, Goldenberg NA, et al. The roles of anatomic factors, thrombophilia, and antithrombotic therapies in childhood onset arterial ischemic stroke. *Thromb Res* 2010
- 58 Kenet G, Lützkhoff LK, Albisetti M, et al. Impact of thrombophilia on risk of arterial ischemic stroke or cerebral sinovenous thrombosis in neonates and children: a systematic review and meta-analysis of observational studies. *Circulation* 2010;121:1795–1797
- 59 Lippi G, Franchini M, Montagnana M, Salvagno GL, Targher G, Guidi GC. Inherited and acquired risk factors for arterial ischemic stroke in childhood. *J Thromb Thrombolysis* 2009;27(2):239–248
- 60 Nowak-Göttl U, Langer C, Bergs S, Thedieck S, Sträter R, Stoll M. Genetics of hemostasis: differential effects of heritability and household components influencing lipid concentrations and clotting factor levels in 282 pediatric stroke families. *Environ Health Perspect* 2008;116(6):839–843
- 61 Munot P, De Vile C, Hemingway C, Gunny R, Ganesan V. Severe iron deficiency anaemia and ischaemic stroke in children. *Arch Dis Child* 2011;96(3):276–279
- 62 Hubail Z, Lemler M, Ramaciotti C, Moore J, Ikemba C. Diagnosing a patent foramen ovale in children: is transesophageal echocardiography necessary? *Stroke* 2011;42(1):98–101
- 63 Ramaswamy V, Mehta V, Bauman M, Richer L, Massicotte P, Yager JY. Decompressive hemicraniectomy in children with severe ischemic stroke and life-threatening cerebral edema. *J Child Neurol* 2008;23(8):889–894
- 64 Smith SE, Kirkham FJ, Deveber G, et al. Outcome following decompressive craniectomy for malignant middle cerebral artery infarction in children. *Dev Med Child Neurol* 2011;53(1):29–33. 10.1111/j.1469-8749.2010.03775.x
- 65 Amlie-Lefond C, Chan AK, Kirton A, et al; Thrombolysis in Pediatric Stroke (TIPS) Investigators. Thrombolysis in acute childhood stroke: design and challenges of the thrombolysis in pediatric stroke clinical trial. *Neuroepidemiology* 2009;32(4):279–286
- 66 Arnold M, Steinlin M, Baumann A, et al. Thrombolysis in childhood stroke: report of 2 cases and review of the literature. *Stroke* 2009;40(3):801–807
- 67 Grunwald IQ, Walter S, Shamdeen MG, et al. New mechanical recanalization devices – the future in pediatric stroke treatment? *J Invasive Cardiol* 2010;22(2):63–66
- 68 Bernard TJ, Goldenberg NA, Tripputi M, et al. Anticoagulation in childhood-onset arterial ischemic stroke with non-moyamoya arteriopathy: Findings from the Colorado and German (COAG) collaboration. *Stroke* 2009
- 69 Goldenberg NA, Bernard TJ, Fullerton HJ, Gordon A, deVeber G; International Pediatric Stroke Study Group. Antithrombotic treatments, outcomes, and prognostic factors in acute childhood-onset arterial ischaemic stroke: a multicentre, observational, cohort study. *Lancet Neurol* 2009;8(12):1120–1127
- 70 Bigi S, Fischer U, Wehrli E, et al. Acute ischemic stroke in children versus young adults. *Ann Neurol* 2011;70(2):245–254
- 71 Christerson S, Strömberg B. Stroke in Swedish children II: long-term outcome. *Acta Paediatr* 2010;99(11):1650–1656
- 72 Daseking M, Petermann F, Simonis A. [Behavioral disorders and psycho-social outcome after stroke in children]. *Fortschr Neurol Psychiatr* 2008;76(11):662–671
- 73 Eikemann A, Petermann F, Daseking M. [Attention deficit disorders after stroke in childhood]. *Z Kinder Jugendpsychiatr Psychother* 2008;36(6):419–426
- 74 Everts R, Pavlovic J, Kaufmann F, et al. Cognitive functioning, behavior, and quality of life after stroke in childhood. *Child Neuropsychol* 2008;14(4):323–338
- 75 Westmacott R, Askalan R, MacGregor D, Anderson P, Deveber G. Cognitive outcome following unilateral arterial ischaemic stroke in childhood: effects of age at stroke and lesion location. *Dev Med Child Neurol* 2010;52(4):386–393
- 76 Domi T, deVeber G, Shroff M, Kouzmitcheva E, MacGregor DL, Kirton A. Corticospinal tract pre-wallerian degeneration: a novel outcome predictor for pediatric stroke on acute MRI. *Stroke* 2009;40(3):780–787
- 77 Ganesan V, Prengler M, Wade A, Kirkham FJ. Clinical and radiological recurrence after childhood arterial ischemic stroke. *Circulation* 2006;114(20):2170–2177
- 78 Eleftheriou D, Ganesan V. Controversies in childhood arterial ischemic stroke and cerebral venous sinus thrombosis. *Expert Rev Cardiovasc Ther* 2009;7(7):853–861
- 79 Härtel C, Schilling S, Sperner J, Thyen U. The clinical outcomes of neonatal and childhood stroke: review of the literature and implications for future research. *Eur J Neurol* 2004;11(7):431–438
- 80 Pavlovic J, Kaufmann F, Boltshauser E, et al. Neuropsychological problems after paediatric stroke: two year follow-up of Swiss children. *Neuropediatrics* 2006;37(1):13–19