

Nasopharyngeal Masses Arising from Embryologic Remnants of the Clivus: A Case Series

Mirabelle Sajisevi¹ Jenny K. Hoang² Rose Eapen¹ David W. Jang¹

¹Division of Head and Neck Surgery & Communication Sciences, Department of Surgery, Duke University Medical Center, Durham, North Carolina, United States

²Department of Radiology, Duke University Medical Center, Durham, North Carolina, United States

Address for correspondence Mirabelle Sajisevi, MD, Division of Otolaryngology–Head and Neck Surgery, Department of Surgery, Duke University Medical Center, DUMC 3805 Durham, NC, 27710, United States (e-mail: Mirabelle.sajisevi@dm.duke.edu).

J Neurol Surg Rep 2015;76:e253–e257.

Abstract

Objectives This study aims to (1) discuss rare nasopharyngeal masses originating from embryologic remnants of the clivus, and (2) discuss the embryology of the clivus and understand its importance in the diagnosis and treatment of these masses.

Design and Participants This is a case series of three patients. We discuss the clinical and imaging characteristics of infrasellar craniopharyngioma, intranasal extraosseous chordoma, and canalis basilaris medianus.

Results Case 1: A 16-year-old male patient with a history of craniopharyngioma resection, who presented with nasal obstruction. A nasopharyngeal cystic mass was noted to be communicating with a patent craniopharyngeal canal. Histology revealed adamantinomatous craniopharyngioma. Case 2: A 43-year-old male patient who presented with nasal obstruction and headache. Computed tomography (CT) and magnetic resonance imaging revealed an enhancing polypoid mass in the posterior nasal cavity abutting the clivus. Histopathology revealed chondroid chordoma. Case 3: A 4-year-old female patient with a recurrent nasopharyngeal polyp. CT cisternogram showed that this mass may have risen from a bony defect of the middle clivus suggestive of canalis basilaris medianus.

Conclusions Understanding the embryology of the clivus is crucial when considering the differential diagnosis of a nasopharyngeal mass. Identification of characteristic findings on imaging is critical in the diagnosis and treatment of these lesions.

Keywords

- ▶ nasopharynx
- ▶ clivus
- ▶ endoscopic skull base surgery

Introduction

The differential diagnosis of nasopharyngeal masses is broad, with the most common being nasopharyngeal carcinoma. However, one special category of nasopharyngeal masses to consider is tumors originating from the clivus. The clivus, which includes a portion of the occipital and sphenoid bone, comprises the posterior border of the nasopharynx, and is an

area that contains a complex array of embryologic remnants. Each of these remnants can give rise to a nasopharyngeal mass with only subtle involvement of the clival bone. Careful examination of imaging studies may provide diagnostic clues for the clinician. Moreover, the embryologic origin of each tumor has important implications for treatment. In this case series, we discuss the clinical and imaging characteristics of patients with infrasellar craniopharyngioma, intranasal

received
February 14, 2015
accepted after revision
August 8, 2015
published online
October 25, 2015

DOI <http://dx.doi.org/10.1055/s-0035-1564603>.
ISSN 2193-6366.

© 2015 Georg Thieme Verlag KG
Stuttgart · New York

License terms



extrasosseous chordoma, and canalis basilaris medianus. We also review the embryology of the clivus to explain the pathogenesis of these entities.

Methods

Approval was obtained from the Duke University Medical Center Institutional Review Board. This is a case series of three patients. Each patient was evaluated and treated at the Duke University by the two senior authors (R. E. and D.W. J.). Clinical presentation, computed tomography (CT), and magnetic resonance imaging (MRI) characteristics, and treatment are discussed. A brief review of each lesion, as well as the embryology of the clivus is also presented (→Fig. 1).

Results

Case 1: Infrasellar Craniopharyngioma

A 16-year-old male patient with a history of craniopharyngioma resection at an outside institution several years earlier presented with nasal obstruction. On nasal endoscopy, there was a mass filling the nasopharynx and right posterior nasal cavity. CT and MRI revealed a large peripherally enhancing cystic mass occupying the nasopharynx and the right pterygopalatine fossa (→Fig. 2). There was no bony destruction of the clivus, but on CT the mass abutted a patent craniopharyngeal canal (→Fig. 2). Gross total resection of the mass, as well as the craniopharyngeal canal, was performed through a combined transnasal and transantral endoscopic approach. Histologic examination revealed adamantinomatous craniopharyngioma.

Case 2: Extrasosseous Chordoma

A 43-year-old male patient presented with a 1-year history of nasal obstruction and headache. On nasal endoscopy, there was a large polypoid mass filling the nasopharynx and the bilateral posterior nasal cavity. CT and MRI revealed a heterogeneously enhancing polypoid mass in the nasopharynx abutting the clivus without bony erosion or destruction (→Fig. 3). Intraoperatively, the mass was found to be origi-

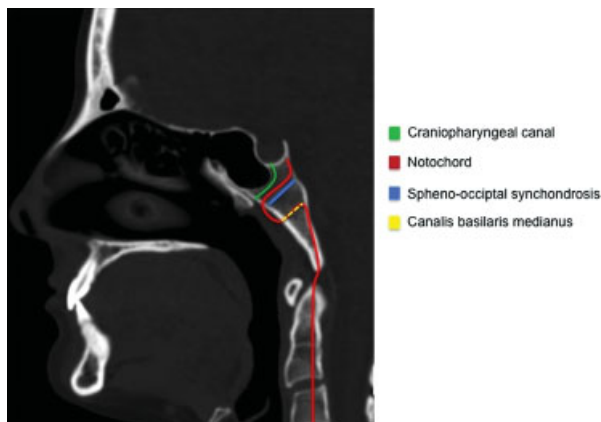

Fig. 1 Diagram of embryological structures of the clivus. (Image adapted from Galán et al.¹¹)

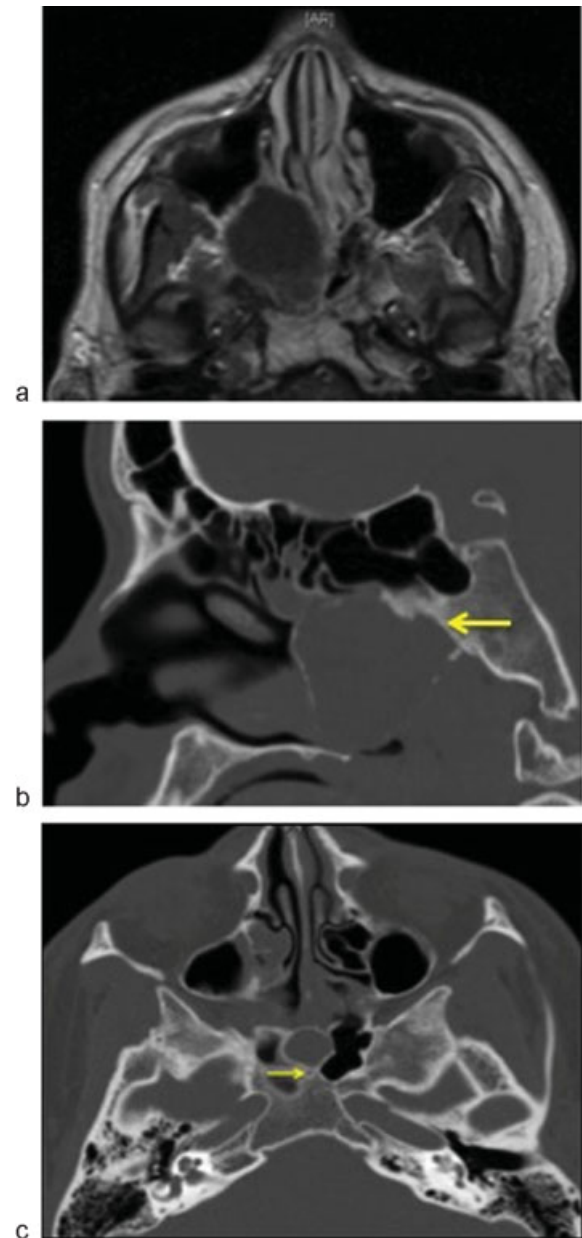

Fig. 2 (Case 1) Imaging of an infrasellar craniopharyngioma: (a) An enhanced T1-weighted MRI shows a mass in the nasopharynx eccentric to the right with peripheral enhancement. (b) A sagittal CT image revealing minimal sclerosis and remodeling of the clivus (arrow) without bony destruction. (c) On an axial CT image shows a patent craniopharyngeal canal (arrow). CT, computed tomography; MRI, magnetic resonance imaging.

nating from the clivus. Gross total resection, which included drilling of the clival attachment site, was performed endoscopically. Histopathological analysis revealed chondroid chordoma. The patient was subsequently referred for adjuvant treatment with proton beam radiation.

Case 3: Canalis Basilaris Medianus

A 4-year-old female patient presented with a recurrent nasopharyngeal polyp. She initially underwent adenoidectomy and pressure equalization tube placement for

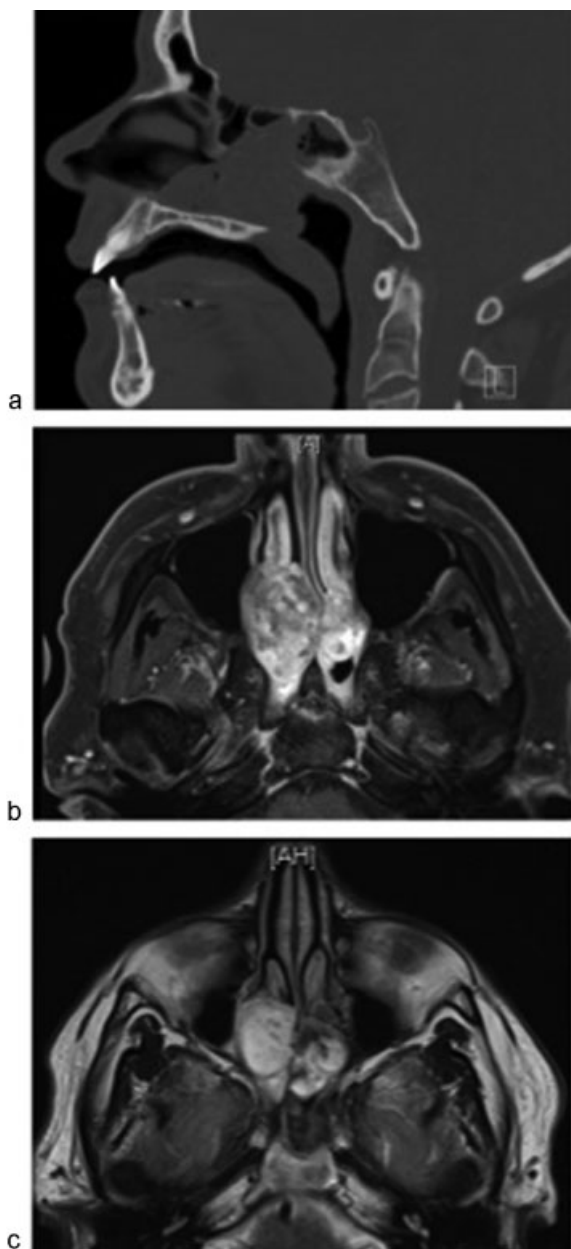

Fig. 3 (Case 2) Images of the intranasal extraosseous chordoma: (a) A sagittal CT image showing mass abutting sphenoid sinus and clivus without bony erosion. (b) An enhanced axial T1-weighted MRI demonstrating a heterogeneously enhancing mass in the posterior nasal cavity and nasopharynx. (c) An axial T2-weighted MRI demonstrating a hyperintense mass in the nasal cavity and low-intensity fibrous septa. CT, computed tomography; MRI, magnetic resonance imaging.

recurrent otitis media at an outside institution. After 2 months, she developed increased snoring and nasal congestion, and a nasopharyngeal polyp was noted and removed. Recurrence with resection of this polyp occurred three more times before she was referred to the Duke University Medical Center. She did not report rhinorrhea or meningitis. On examination, the adenoid pad was surgically resected, but there was a small, pale, polypoid nasopharyngeal mass. Because a meningocele was suspected, a CT cisternogram was performed, which revealed a soft

tissue mass possibly emanating from a bony defect of the middle clivus suggestive of canalis basilaris medianus (→ Fig. 4). However, there was no evidence of cerebrospinal fluid communication through this space on cisternogram or MRI. Following her final polypectomy, she did not experience any further clinical symptoms. There was no clinical or radiographical evidence for cerebrospinal fluid leak and no return of her nasopharyngeal polyposis.

Discussion

It is valuable to review the basic anatomy and embryology of the clivus. The clivus, which includes a portion of the occipital and sphenoid bone, slopes posteriorly from the base of the dorsum sellae to the foramen magnum.¹ It develops through the endochondral bone formation, in which a cartilaginous framework first develops and then resorbs with subsequent deposition of bone.^{1,2} Elongation of the clivus occurs at the sphenooptic synchondrosis which does not ossify until the age of 14 to 16 years.² The craniopharyngeal canal, notochord, and the canalis basilaris medianus are transient structures under normal

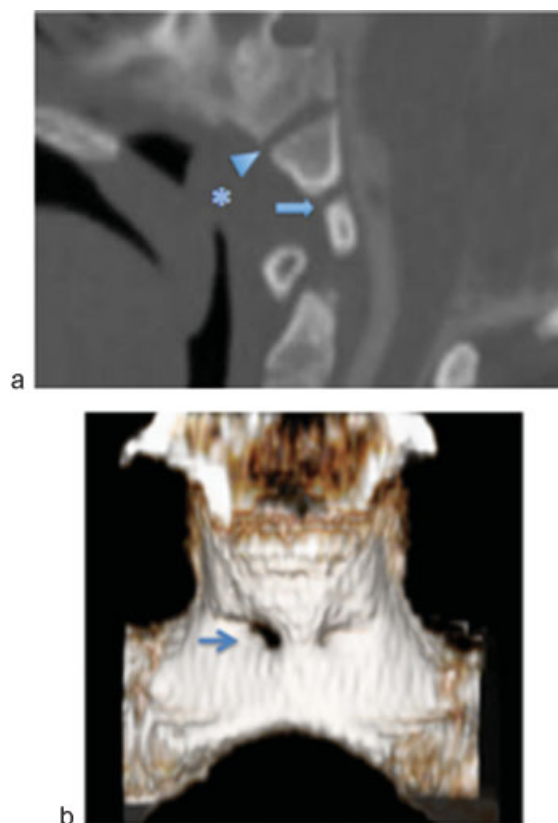

Fig. 4 (Case 3) Images of polypoid mass arising from the canalis basilaris medianus: (a) Sagittal CT scan showing a mass in the nasopharynx (asterisk) that abuts the canalis basilaris medianus (arrow) and the sphenooptic synchondrosis (arrowhead). (b) A CT surface rendered reformatted image shows a patent canalis basilaris medianus (arrow). CT, computed tomography; MRI, magnetic resonance imaging.

circumstances, but our three cases show pathology associated with persistence of these structures.

The craniopharyngeal canal is related to the development of the pituitary gland. Rathke pouch, which forms the anterior lobe of the pituitary gland, arises from the primitive stomodeum and extends cranially through the clivus toward the neural ectoderm during the 4th week of gestation, forming the craniopharyngeal canal.³ Normally, the craniopharyngeal canal is obliterated and the Rathke pouch loses its attachment with the stomodeum during the 8th week of gestation.³ The notochord is also closely associated with the clivus. It is a primitive cell line around which the skull base and axial skeleton develop.⁴ Rostrally, it courses intracranially then exits ventrally into the nasopharyngeal soft tissues through the canalis basilaris medianus before returning to an intracranial location. The sphenooctipital synchondrosis is located in between the craniopharyngeal canal and the canalis basilaris medianus and its remnant is typically visible on CT imaging (►Fig. 1).

Each case in our series underscores the clinical significance of an embryologic remnant of the clivus. Craniopharyngiomas arise from cellular remnants of the Rathke pouch and have a bimodal distribution.^{5,6} In children and adolescents, the histologic type is usually adamantinomatous with cyst formation and calcifications. In adults, they are more likely to be solid with papillary architecture on histology.⁶ Because of their close association with the Rathke pouch, craniopharyngiomas are typically suprasellar. However, infrasellar craniopharyngiomas originate from an unobliterated craniopharyngeal canal, which extends from the floor of the sella to the vomer.³ They have been reported in the nasopharynx where they are purely extracranial, mimicking a sinonasal mass as in our case.³ They are less likely to demonstrate contrast enhancement and calcification, as compared with the typical suprasellar craniopharyngioma.^{3,7} Careful examination of the CT scan can demonstrate communication between the nasopharyngeal mass and a patent craniopharyngeal canal. Management should include identification and resection of the entire craniopharyngeal canal.

The second case, an intranasal extraosseous chordoma, also demonstrates the complex embryologic anatomy of the clivus. Chordomas are rare malignant tumors of notochordal origin that generally occur at the sphenooctipital or sacral region of the axial skeleton.⁴ Histologically, chordomas are categorized as classical, chondroid, or dedifferentiated.⁸ Chondroid chordomas are the least aggressive of the three, while the dedifferentiated type is faster growing and more likely to metastasize.⁸ Chordomas are typically intracranial and present as a soft tissue mass with bony destruction of the clivus.⁹ On rare occasions, however, chordomas may arise in extraosseous locations such as the nasopharynx.⁴ This occurs because a portion of the notochord exits the medial basal canal and runs through the nasopharyngeal soft tissue. It is these extraosseous notochordal rests that are thought to give rise to intranasal extraosseous chordomas.⁴

On CT, chordomas appear as well-circumscribed, expansile soft tissue masses with irregular intratumoral calcifications.

On MRI, there is typically mild-to-moderate heterogeneous enhancement with “honeycomb” appearance. They also demonstrate hypointensity or isointensity on T1-weighted windows, and heterogeneous signal intensity on T2-weighted windows due to high fluid content of vacuolated cellular components.⁹ Fibrous septa can be seen as low signal intensity on T2 and are characteristic.⁹ As our case demonstrates, intranasal extraosseous chordomas may not exhibit any obvious involvement of the clivus on imaging. However, surgical resection should include the portion of the bony clivus at which this tumor originates.

The final case was clinically suspicious for a polyp arising from canalis basilaris medianus. The persistence of this structure is present in 2 to 3% of the patients.¹⁰ It is a well-defined channel originating on the intracranial surface of the midline basiocciput, thought to represent a passageway for remnants of the notochord or persistent emissary veins. These anatomical variants can be diagnosed on CT or MRI (►Fig. 4). Although they can be associated with intracranial communication and subsequent meningitis, they should not be considered in themselves a pathological anomaly.¹⁰ If there is a nasopharyngeal mass in a patient with a persistent canalis basilaris medianus, one should consider the possibility of a meningocele. Usually these are small and managed conservatively. If surgery for a canalis basilaris medianus meningocele is necessary, one should prepare for potential repair of a cerebrospinal fluid leak.

Conclusion

Nasopharyngeal masses can arise from embryological remnants of the clivus. Understanding the embryological anatomy of the clivus and key imaging findings is essential for suspecting the differentials of infrasellar craniopharyngiomas, nasopharyngeal chordomas, and meningoceles of the canalis basilaris medianus.

Conflict of Interest

None.

Financial Disclosures

None.

References

- Köksel T, Crocckard A. “Clivus” Through the eyes of the transoral surgeon. *Turk Neurosurg* 1990;1:146–150
- Hofmann E, Prescher A. The clivus: anatomy, normal variants and imaging pathology. *Clin Neuroradiol* 2012;22(2):123–139
- Nourbakhsh A, Brown B, Vannemreddy P, Lian T, Nanda A, Guthikonda B. Extracranial infrasellar ectopic craniopharyngioma: a case report and review of the literature. *Skull Base* 2010;20(6):475–480
- Nguyen RP, Salzman KL, Stambuk HE, Ahuja AT, Harnsberger HR. Extraosseous chordoma of the nasopharynx. *AJNR Am J Neuroradiol* 2009;30(4):803–807

- 5 Russel DS, Rubinstein LJ. Pathology of Tumors of the Nervous System. 7th ed. Boca Raton, FL: Taylor and Francis; 2006:723
- 6 Müller HL. Childhood craniopharyngioma—current concepts in diagnosis, therapy and follow-up. *Nat Rev Endocrinol* 2010;6(11): 609–618
- 7 Fitz CR, Wortzman G, Harwood-Nash DC, Holgate RC, Barry JF, Boldt DW. Computed tomography in craniopharyngiomas. *Radiology* 1978;127(3):687–691
- 8 Nibu Y, José-Edwards DS, Di Gregorio A. From notochord formation to hereditary chordoma: the many roles of Brachyury. *Biomed Res Int* 2013;2013(13):826435
- 9 Yan ZY, Yang BT, Wang ZC, Xian JF, Li M. Primary chordoma in the nasal cavity and nasopharynx: CT and MR imaging findings. *AJNR Am J Neuroradiol* 2010;31(2):246–250
- 10 Jacquemin C, Bosley TM, al Saleh M, Mullaney P. Canalis basilaris medianus: MRI. *Neuroradiology* 2000;42(2): 121–123
- 11 Galán SL, Díaz MM, Soler RM, et al. Notochord pathology in the cranio-cervical junction: chordomas. Echordosis physaliphora vs chordomas with low radiological aggressivity: a diagnostic challenge. Poster presented at: Annual Meeting of the European Congress of Radiology; March 6–10, 2014; Vienna, Austria. Poster C-2116