

Endoscope-Assisted Minimally Invasive Microsurgical Removal of a Medium-Sized Acoustic Neuroma (T3a) through a Retrosigmoid Mini-Craniotomy with Preservation of Hearing

Peter Kurucz^{1,2} Laszlo Barany³ Michael Buchfelder² Oliver Ganslandt¹

¹Department of Neurosurgery, Klinikum Stuttgart, Stuttgart, Germany

²Department of Neurosurgery, Friedrich-Alexander-Universität Erlangen-Nürnberg, Erlangen, Bayern, Germany

³Laboratory for Applied and Clinical Anatomy, Department of Anatomy, Histology and Embryology, Semmelweis University, Budapest, Hungary

Address for correspondence Peter Kurucz, MD, Department of Neurosurgery, Klinikum Stuttgart, Kriegsbergstrasse 60, Stuttgart 70174, Germany (e-mail: p.kurucz@klinikum-stuttgart.de).

J Neurol Surg B 2019;80(suppl S3):S276–S278.

Abstract

Keywords

- acoustic neuroma
- endoscope-assisted microsurgery
- minimally invasive
- keyhole approach
- retrosigmoid craniotomy

A 45-year-old male patient with reduced hearing in the right ear was diagnosed with a medium-sized (T3a) acoustic neuroma. The operation was performed through an individually tailored retrosigmoid mini-craniotomy. Endoscope-assisted microsurgical technique was applied to early detect the location of the facial and cochlear nerves as well as to look around the hidden corners during the surgery. The entire operation was performed without using brain retractors. The moderate intrameatal extension of the tumor and the use of angled endoscopes allowed to avoid the drilling of the internal auditory meatus. The lesion could be completely removed and the patient showed a satisfactory hearing recovery in the follow-up examinations 3 months after the surgery. The link to the video can be found at: <https://youtu.be/dAYLakih924>.



www.thieme.com/skullbasevideos

www.thieme.com/jnlsbvideos

received
April 22, 2018
accepted after revision
November 11, 2018
published online
February 18, 2019

DOI <https://doi.org/10.1055/s-0038-1677488>.
ISSN 2193-6331.

© 2019 Georg Thieme Verlag KG
Stuttgart · New York

License terms



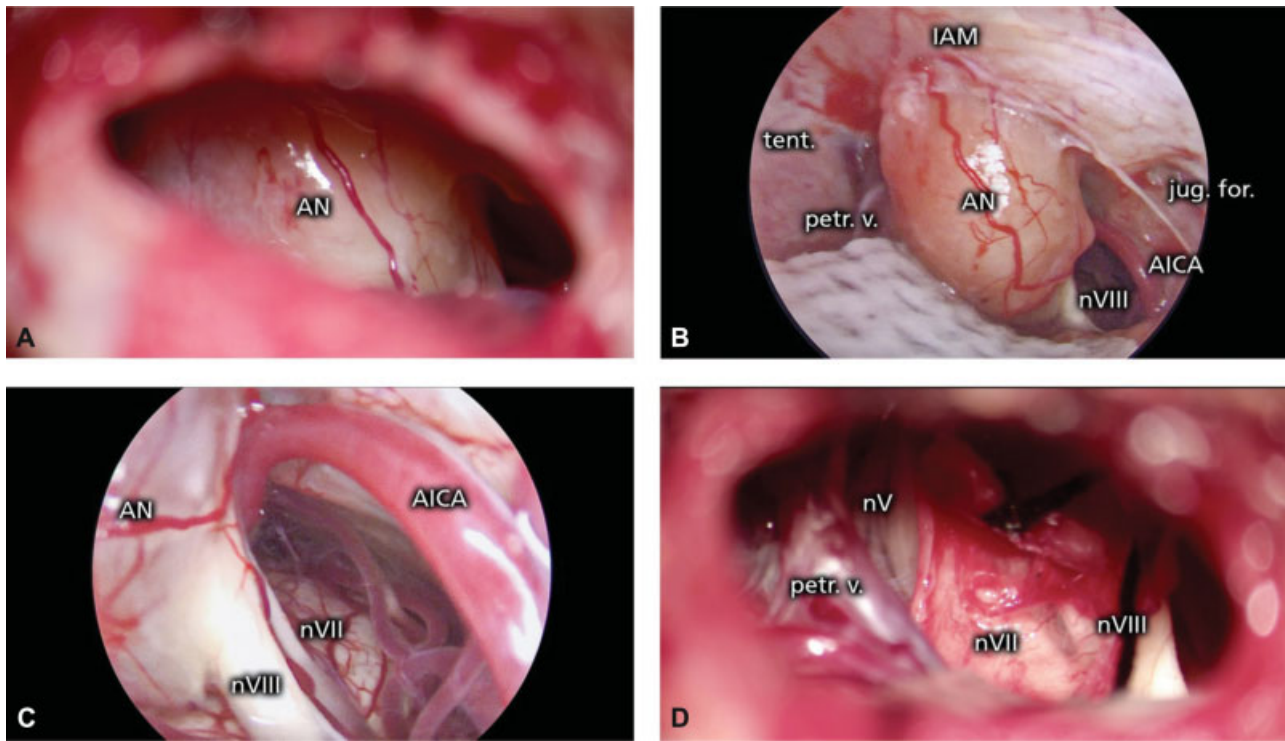

Fig. 1 Pre- and Postoperative MRI images. Preoperative CISS (A) and contrast-agent enhanced T1-weighted (B) MRI-scans showed a medium-sized (T3a) acoustic neuroma on the right side with slightly protrusion into the internal auditory canal. The cerebellopontine angle is filled by the tumor and the surface of the brainstem is in a gently contact with the lesion. The postoperative CISS (C) and contrast-agent enhanced T1-weighted (D) MRI-scans 3 months after the surgery verified the complete tumor removal.

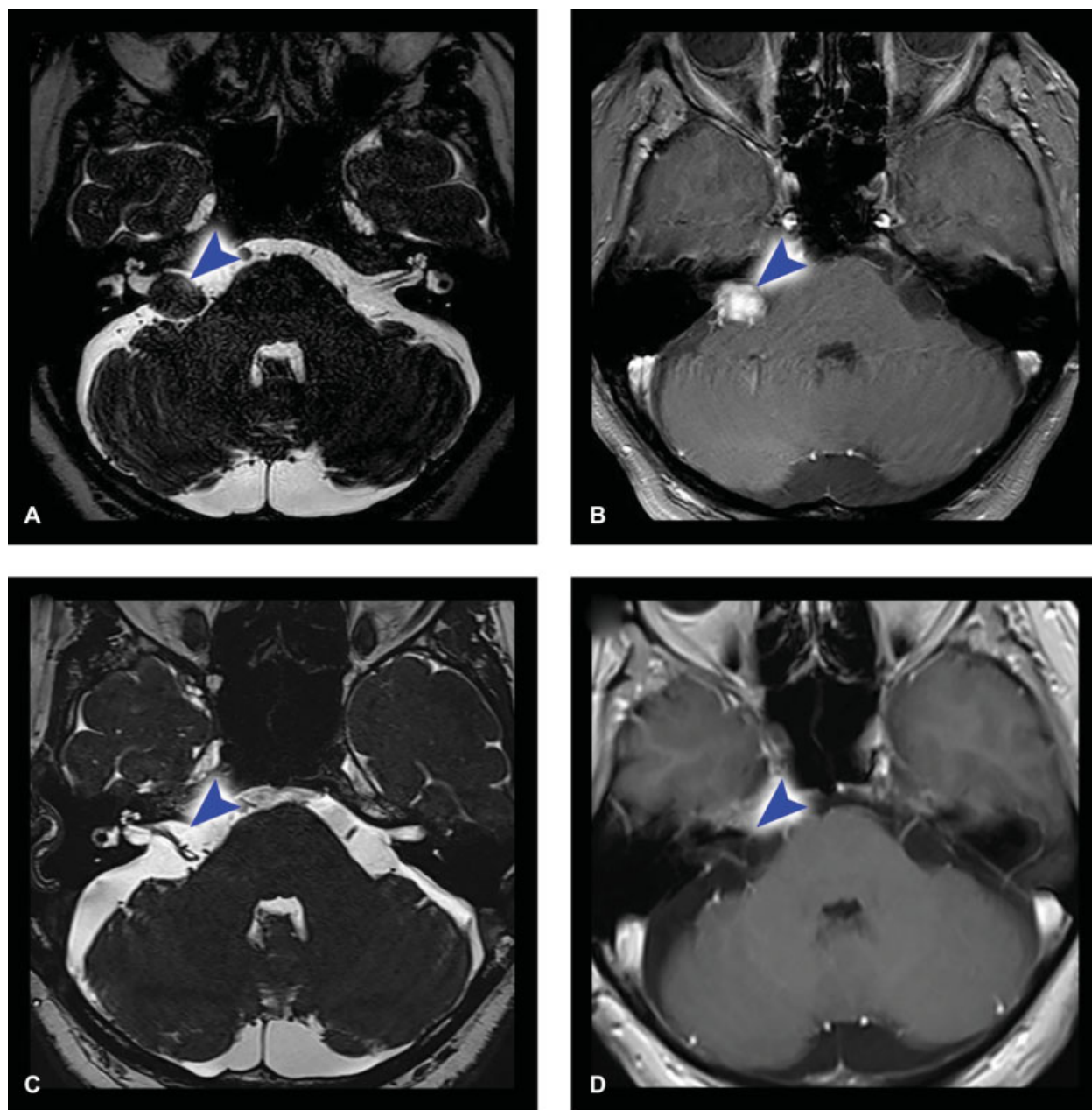

Fig. 2 Intraoperative photomicrographs. (A) Microscopic view of the tumor through the retrosigmoid mini-craniotomy. (B) Overview of the tumor and the surrounding anatomical structures through the 30 degree endoscope. (C) Detection of the cochlear and facial nerves with a 30 degree endoscope prior to the tumor resection. (D) Microscopic view of the operative field with the intact cochlear and facial nerves after complete resection of the tumor. AICA, anterior inferior cerebellar artery; AN, acoustic neuroma; IAM, internal auditory meatus; nV, trigeminal nerve; nVII, facial nerve; nVIII, cochlear nerve; petr. v., superior petrosal vein; tent, tentorium.

Conflict of Interest

None declared.