



Decoding the Onset of Intraoperative Normal Pressure Perfusion Breakthrough with Near-Infrared Spectroscopy and Jugular Venous Oxygen Saturation Catheter in a Case of Arteriovenous Malformation Surgery

Keta Thakkar¹ Jithumol T. Thomas¹ Ajay P. Hrishi¹ Manikandan Sethuraman¹

¹Division of Neuroanaesthesiology and Neurocritical Care, Department of Anaesthesiology, Sree Chitra Tirunal Institute for Medical Sciences and Technology, Trivandrum, Kerala, India

Address for correspondence Manikandan Sethuraman, MD, PDCC, Division of Neuroanaesthesiology and Neurocritical Care, Sree Chitra Tirunal Institute for Medical Sciences and Technology, Trivandrum 695011, Kerala, India (e-mail: kanmanisethu@gmail.com).

J Neuroanaesthesiol Crit Care 2022;9:47–49.

Abstract

Keywords

- ▶ multimodal monitoring
- ▶ near infrared spectroscopy
- ▶ hyperperfusion syndrome
- ▶ arteriovenous malformation

Multimodal monitoring can be a useful tool to design an appropriate anesthesia technique in the intraoperative period during the surgical excision of an intracerebral arteriovenous malformation (AVM). Intraoperatively, hyperperfusion syndrome can be attributed to causes like insufficient blood pressure control, occlusion of venous drainage before complete resection of arterial feeders, or inadequate hemostatic control of distended capillaries receiving arterial flow. We would like to highlight the potential role of near-infrared spectroscopy and jugular venous oxygen saturation catheter in detection of intraoperative normal perfusion pressure breakthrough and take necessary measures to prevent further insult with the help of this case report.

Introduction

Arteriovenous malformations (AVMs) are characterized by direct connection between feeding arteries and draining veins without an intervening capillary network, resulting in a low-resistant, high-pressure shunt.¹ Important factors associated with high incidence of normal pressure perfusion breakthrough (NPPB) include angiographic evidence of steal, large-sized AVM, high-shunt flow > 120 cm/s, low pulsatility index of < 0.5 on transcranial Doppler, impaired autoregulation, and low-cortical artery pressure before excision with sudden and excessive increase after excision.² Traditionally, a thermal blood flow monitor and a laser flowmeter has been used to detect this highly enigmatic complication.³ Near infrared spectroscopy (NIRS) being a

continuous, real-time, noninvasive monitor with a good temporal resolution is an attractive option for monitoring the trends of cerebral oxygenation status both intra- and postoperatively.^{4,5} Jugular venous oxygen saturation (SjvO₂) catheter provides information about the cerebral oxygen supply and demand and hence aid in physiologically guided management. Literature on the role of NIRS and SjvO₂ in diagnosis of NPPB following AVM resection is sparse and the role of such multimodal monitoring for detection of NPPB intraoperatively in AVM surgeries is not reported. Intraoperative detection of hyperperfusion syndrome in AVM surgeries can help in instituting interventions like selective flow modulation techniques by the neurosurgeon and induction of systemic hypotension by the neuroanesthesiologists. In our case, the sudden increase in bleeding from the AVM bed

published online
October 24, 2021

DOI <https://doi.org/10.1055/s-0041-1732831>
ISSN 2348-0548

© 2021. Indian Society of Neuroanaesthesiology and Critical Care. All rights reserved.

This is an open access article published by Thieme under the terms of the Creative Commons Attribution-NonDerivative-NonCommercial-License, permitting copying and reproduction so long as the original work is given appropriate credit. Contents may not be used for commercial purposes, or adapted, remixed, transformed or built upon. (<https://creativecommons.org/licenses/by-nc-nd/4.0/>).

Thieme Medical and Scientific Publishers Pvt. Ltd. A-12, 2nd Floor, Sector 2, Noida-201301 UP, India

along with increase in regional cerebral oxygen saturation (rSO₂) pointed toward onset of NPPB, despite no systemic hemodynamic change. We could institute methods to control the blood pressure (BP) and the bleeding could be controlled, with NIRS showing decrease following institution of therapy.

Case Report

A 17-year-old previously healthy gentleman presented to our hospital with a history of insidious onset of moderate-to-severe holocranial headache. His Glasgow coma scale (GCS) score was 15/15. MRI scan revealed a compact nidus AVM measuring 3.8 × 3 × 3.3 cm in the right postcentral gyrus and posterior part of the paracentral lobule, which is supplied by predominantly anterior parietal branches of the right middle cerebral artery and draining into the superior sagittal sinus through right frontal and parietal cortical veins (Spetzler–Martin grade III). Preoperative functional MRI (fMRI) showed the lesion was overlying the sensory blood oxygen level-dependent (BOLD) activation area of the left hand and a close relation (1 cm posterior) to the motor BOLD activation area of the left hand and legs. He was scheduled for excision of the AVM under general anesthesia in supine position.

After the application of ASA standard monitors, general anesthesia was induced with injection fentanyl, injection propofol titrated to loss of verbal response, and injection vecuronium to facilitate endotracheal intubation. Maintenance of anesthesia was done using sevoflurane with

oxygen: air (50:50) in volume-controlled ventilation with ventilation adjusted to maintain EtCO₂ of around 35 mm Hg. For neurological monitoring, NIRS sensors (Root O3 Monitor; Masimo Corporation, Irvine, CA) were applied bilaterally in the frontal region for monitoring rSO₂, and SjVO₂ catheter was inserted for repeated intermittent sampling and calculation of arteriovenous oxygen difference (AVDO₂) before and after the excision. Baseline NIRS values (rSO₂) were 64 on the right side and 68 on the left side, and the SjVO₂ value was 92% and AVDO₂ value was 0.8 mL/dl. Throughout the dissection phase, the NIRS was maintained ± 10% baseline. When the final arterial feeder and the sac were excised, there was a sudden increase in rSO₂ value of 98% on the right and 72% on the left (► Fig. 1). Simultaneously, the surgeons also noted sudden diffuse ooze from the bed of resected AVM which was difficult to control. There had been no change in the hemodynamics, anesthetic agents, ventilation status, and systemic factors that could explain the sudden change. Immediate diagnosis pointed toward occurrence of intraoperative cerebral hyperperfusion syndrome. The neurosurgeon was alerted for the same, and measures were taken to reduce the systolic BP from 120 mm Hg around 100 mm Hg with injection labetalol 5 to 10 mg boluses, requiring maximum dose of up to 25mg. After aggressive BP reduction, the rSO₂ value then came down to 77% on the right and 64% on the left, and AVDO₂ improved to 1.4 mL/dl with a SjVO₂ value of 80% (► Fig. 1). The oozing from the field decreased and the surgeons could achieve adequate hemostasis. Postoperatively, the patient was shifted to the ICU for strict BP control with



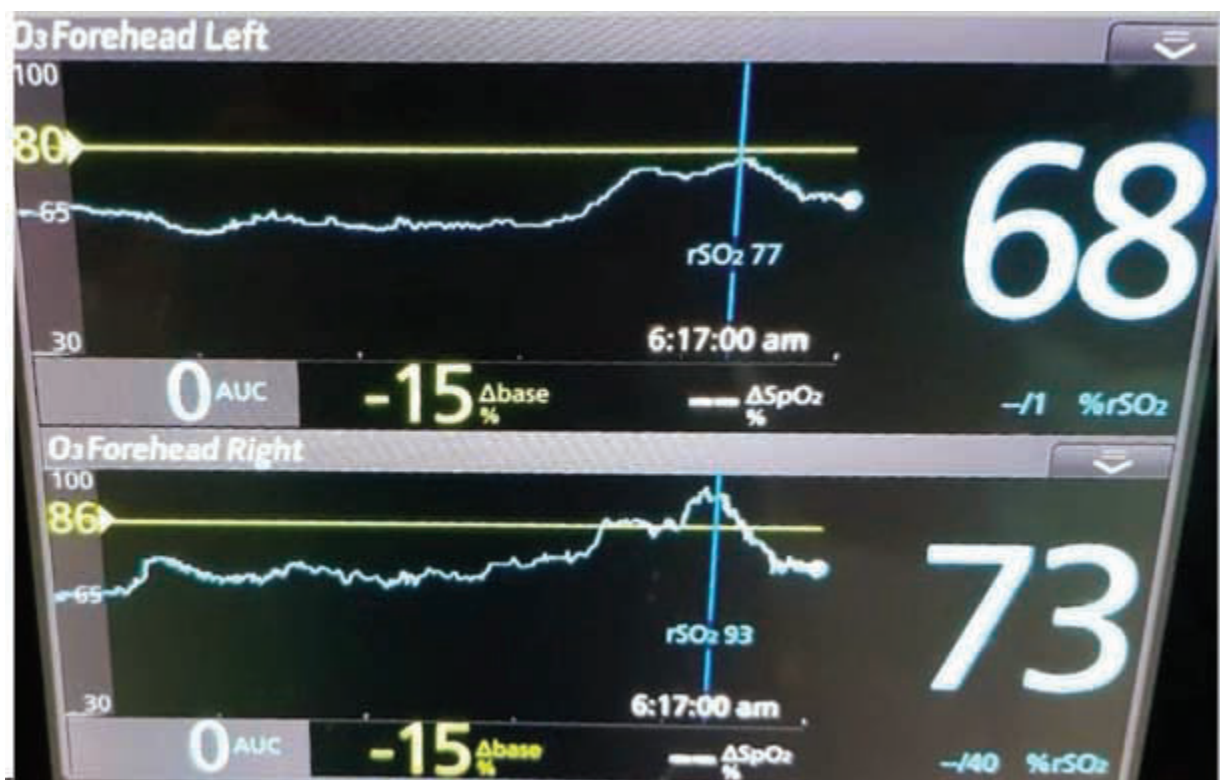

Fig. 1 Near-infrared spectroscopy (NIRS) showing acute rise in rSO₂ values to 93 on right side (operated side) intraoperatively compared with left side. After reducing the blood pressure (BP), the NIRS value corresponded to left side.

continuous NIRS monitoring. After a neurological assessment, the patient was extubated and was found to have no clinical neurological deficits.

Discussion

The surrounding regions of intracerebral AVM undergo profound hemodynamic alterations due to its chronically hypoperfused state and a disturbed autoregulation response.¹ Hence, a return to normal flow after AVM resection can have adverse consequences. After the feeding arteries have been occluded, the blood which was previously going to the low-resistance shunt will be diverted to the neighboring previously hypoperfused areas, resulting in hyperemic complications like NPPB and hemorrhagic events.² Intraoperative NPPB can lead to failure to achieve hemostasis, brain bulge, and neurological damage. However, perioperative diagnosis of NPPB is made, based on clinical suspicion of features like increased blood loss from AVM bed, hemodynamic fluctuations, brain bulge, operative site hematomas, etc. It is important to diagnose the condition intraoperatively to differentiate it from mimics like cerebral ischemia, bleeding from residual AVM, etc.

NIRS has emerged as a promising tool in obtaining continuous real-time information of the cerebral oxygenation and hemodynamics during neurovascular surgeries in the intraoperative period.⁶ NIRS measures the regional oxygenation from the frontal area, and so we used it as a continuous cerebral monitoring method for our patient who underwent frontoparietal AVM resection surgery.⁷ Cerebral AVMs can be associated with hemodynamic dysfunction or diaschisis, which can result in low cerebral blood flow (CBF) not only around AVM but also in distant areas which can be missed with a regional oxygenation monitor like NIRS.

We used SjVO₂ for monitoring the global cerebral oxygenation, for measuring the shunt flow ratio after resection of the AVM, and for monitoring the management of subsequent complication in the postoperative period. The usefulness of SjVO₂ catheter has been described in both surgical resection as well as embolization. An alarmingly high baseline SjVO₂ value of > 90% has been associated with large volume AVM and with cerebral steal, which was observed in our patient.⁸ Following the surgical resection, the SjVO₂ progressively declines which has been reported to be 24%. One prospective study described a mean decrease of 10% during partial embolization of 15 large supratentorial AVMs.⁹ In our patient, there was a high baseline SjVO₂ value of 92%, which remained as 90% even after a significant excision of the lesion. A combined use of NIRS and SjVO₂ for AVM resection procedure facilitated detection of operative site hematoma needing re exploration, where an abrupt increase in SjVO₂ value with an ipsilateral decrease in rSO₂ value, causing regional hypoxia in postoperative period, has been reported.¹⁰ In contrast, intraoperatively, we have noted abrupt increase in ipsilateral rSO₂ value, and no significant decrease in SjVO₂ value, immediately after AVM resection, which was associated with intraoperative bleeding, pointing toward a probable intraoperative NPPB. The AVDO₂ value was found to remain 0.8 mL/dl in this patient and increased to 1.4 ml/dl only after complete excision and BP

control. In such cases of clinical ambiguity, when a baseline high value of SjvO₂ can hinder with clinical judgement, NIRS, being a continuous, regional monitor with excellent temporal resolution of approximately 1 millisecond, can be useful to make a probable diagnosis of hyperperfusion syndrome.⁴ An acute and asymmetrical rise of rSO₂ to 98% on the operative site can point toward an elevated regional CBF due to hyperemic complications like NPPB and hemorrhagic events. Intraoperative rSO₂ value have been reliably used to identify patients at risk for hyperperfusion after carotid endarterectomy, which has a different pathophysiology,¹¹ but role of NIRS and SjVO₂ catheter in detection on intraoperative NPPB has not been reported. Our report shows that multimodal monitoring during AVM surgeries has high value in diagnosing and management of intraoperative occurrence of NPPB. The observed changes in NIRS and the perioperative events reported is an isolated observation and needs to be evaluated using a larger set of AVM patients undergoing neurosurgery.

Conflict of Interest

None declared.

References

- 1 Rangel-Castilla L, Spetzler RF, Nakaji P. Normal perfusion pressure breakthrough theory: a reappraisal after 35 years. *Neurosurg Rev* 2015;38(3):399–404
- 2 Miller C, Mirski M. Anesthesia considerations and intraoperative monitoring during surgery for arteriovenous malformations and dural arteriovenous fistulas. *Neurosurg Clin N Am* 2012;23(1):153–164
- 3 Tamaki N, Ehara K, Fujita K, Shirakuni T, Asada M, Yamashita H. Cerebral hyperperfusion during surgical resection of high-flow arteriovenous malformations. *Surg Neurol* 1993;40(1):10–15
- 4 Green DW, Kunst G. Cerebral oximetry and its role in adult cardiac, non-cardiac surgery and resuscitation from cardiac arrest. *Anaesthesia* 2017;72(Suppl 1):48–57
- 5 Arikian F, Vilalta J, Noguer M, Olive M, Vidal-Jorge M, Sahuquillo J. Intraoperative monitoring of brain tissue oxygenation during arteriovenous malformation resection. *J Neurosurg Anesthesiol* 2014;26(4):328–341
- 6 Calderon-Arnulphi M, Alaraj A, Amin-Hanjani S, et al. Detection of cerebral ischemia in neurovascular surgery using quantitative frequency-domain near-infrared spectroscopy. *J Neurosurg* 2007;106(2):283–290
- 7 Tanaka K, Yonekawa Y, Kaku Y, Kazekawa K. Arteriovenous malformation and diaschisis. *Acta Neurochir Wien* 1993;120(1-2):26–32
- 8 Wilder-Smith OH, Fransen P, de Tribolet N, Tassonyi E. Jugular venous bulb oxygen saturation monitoring in arteriovenous malformation surgery. *J Neurosurg Anesthesiol* 1997;9(2):162–165
- 9 Schneider GH, von Helden A, Lanksch WR, Unterberg A. Continuous monitoring of jugular bulb oxygen saturation in comatose patients—therapeutic implications. *Acta Neurochir Wien* 1995;134(1-2):71–75
- 10 Ajayan N, Hrishu AP, Nagendra V, Sethuraman M. Role of multimodal cerebral oximetry monitoring in the anesthetic management of a patient with high-grade intracranial arteriovenous malformation: a case report. *A A Pract* 2020;14(6):e011192
- 11 Pennekamp CWA, Immink RV, den Ruijter HM, et al. Near-infrared spectroscopy can predict the onset of cerebral hyperperfusion syndrome after carotid endarterectomy. *Cerebrovasc Dis* 2012;34(4):314–321