



Prognostic Significance of EMVI in Rectal Cancer in a Tertiary Cancer Hospital in India

Sayali Y. Pangarkar^{1,2} Akshay D. Baheti¹ Kunal A. Mistry^{1,2} Amit J. Choudhari^{1,2}
 Vasundhara R. Patil^{1,2} Ankita Ahuja^{1,2} Aparna N. Katdare^{1,2} Akshay B. Patil³ Vikas S. Ostwal^{2,4}
 Mukta R. Ramadwar^{2,5} Reena Z. Engineer^{2,6} Avanish P. Saklani^{2,7}

¹Department of Radio-diagnosis, Tata Memorial Centre, Mumbai, Maharashtra, India

²Homi Bhabha National Institute, Mumbai, Maharashtra, India

³Division of Clinical Research and Statistics, Tata Memorial Hospital, Mumbai, Maharashtra, India

⁴Department of Medical Oncology, Tata Memorial Centre, Mumbai, Maharashtra, India

⁵Department of Pathology Tata Memorial Centre, Mumbai, Maharashtra, India

Address for correspondence Akshay D. Baheti, MD, Department of Radio-diagnosis, Tata Memorial Hospital, Dr Ernest Borges Rd, Parel East, Parel, Mumbai, Maharashtra 400012, India (e-mail: akshaybaheti@gmail.com).

⁶Department of Radiation Oncology, Tata Memorial Centre, Mumbai, Maharashtra, India

⁷Department of Surgical Oncology, Tata Memorial Centre, Mumbai, Maharashtra, India

Indian J Radiol Imaging 2021;31:560–565.

Abstract

Background Presence of extramural venous invasion (EMVI) is a poor prognostic factor for rectal cancer as per literature. However, India-specific data are lacking.

Aim The aim of the study is to determine the prognostic significance of EMVI in locally advanced rectal cancer on baseline MRI.

Materials and Methods We retrospectively reviewed 117 MRIs of operable non-metastatic locally advanced rectal cancers in a tertiary cancer institute. Three dedicated oncoradiologists determined presence or absence of EMVI, and its length and thickness, in consensus. These patients were treated as per standard institutional protocols and followed up for a median period of 37 months (range: 2–71 months). Kaplan-Meier curves (95% CI) were used to determine disease-free survival (DFS), distant-metastases free survival (DMFS), and overall survival (OS). Univariate analysis was performed by comparing groups with log-rank test.

Results EMVI positive cases were 34/114 (29%). More EMVI-positive cases developed distant metastasis compared with EMVI-negative cases (14/34–41% vs. 22/83–26%). The difference, however, was not statistically significant ($p = 0.146$). After excluding signet-ring cell cancers ($n = 14$), EMVI showed significant correlation with DMFS ($p = 0.046$), but not with DFS or OS. The median thickness and length of EMVI was 6 and 14 mm, respectively in patients who developed distant metastasis, as compared with 5 and 11 mm in those who did not, although this difference was not statistically significant.

Conclusion EMVI is a predictor of distant metastasis in locally advanced non-metastatic, non-signet ring cell rectal cancers. EMVI can be considered another high-risk feature to predict distant metastasis.

Keywords

- ▶ extramural venous invasion
- ▶ MRI
- ▶ rectal cancer

DOI <https://doi.org/10.1055/s-0041-1736404>.
 ISSN 0971-3026.

© 2021. Indian Radiological Association. All rights reserved.

This is an open access article published by Thieme under the terms of the Creative Commons Attribution-NonDerivative-NonCommercial-License, permitting copying and reproduction so long as the original work is given appropriate credit. Contents may not be used for commercial purposes, or adapted, remixed, transformed or built upon. (<https://creativecommons.org/licenses/by-nc-nd/4.0/>)

Thieme Medical and Scientific Publishers Pvt. Ltd., A-12, 2nd Floor, Sector 2, Noida-201301 UP, India

Introduction

Colorectal cancer is a common cancer affecting the Indian population, with up to 30% being upfront metastatic.^{1,2} The signet ring cell variety of rectal carcinoma is particularly aggressive, with a high propensity for peritoneal metastasis and involvement of a younger age group.^{3,4} Although the worldwide incidence of this histologic variant is 1%, Indian population shows a higher incidence varying from 11 to 13% in different studies.^{2,5}

Extramural venous invasion (EMVI) i.e., spread of tumor into perirectal vessels, is an established risk factor for distant metastasis, with reduced disease-free survival (DFS) and overall survival (OS).⁶⁻⁸ Our literature search did not show any imaging study in the Indian population with regards to the significance of EMVI in rectal cancer. This would be interesting to see because of the frequently seen advanced disease at presentation and the higher proportion of signet ring cell cases in the Indian population, increasing the confounding factors for poor outcomes. Furthermore, while EMVI has prognostic significance, it is possible that patients with thicker and longer extent of involvement have a worse prognosis compared with patients with mild involvement.^{8,9} Thus, the objective of our study was to determine the prognostic significance of EMVI in rectal cancers in the Indian population, and to evaluate whether the length and thickness of involvement correlated with prognosis.

Materials and Methods

Subjects

This is an Institutional Review Board approved retrospective study. We identified 166 consecutive cases of operable non-metastatic pathologically proven rectal cancer from our colorectal disease management group database from the year 2011 to 2015. Patients presenting with non-metastatic rectal cancer and baseline MRI available were included in the study. MRI performed in outside institutes was included if DICOM images were available on PACS. Exclusion criteria were suboptimal image quality, patients that progressed during the neoadjuvant chemoradiation and did not undergo curative treatment, and patients lost to follow-up.

Clinical and Histopathology Data

The patient demographic data, histopathology, treatment, and follow-up details were extracted from the institutional electronic medical records. All definitive surgeries were performed by dedicated gastrointestinal oncosurgeons at our institute. All patients were treated with neoadjuvant chemoradiation (CTRT) followed by definitive surgery and were followed up for a median period of 37 months (range: 2–71 months).

Imaging and Image Analysis

MR images were acquired on 1.5T (GE Healthcare, Milwaukee, United States), 1.5T (Philips Medical Systems, Eindhoven, Netherlands), or 3T (GE Healthcare, Milwaukee, United States) machines in our institute using the institu-

tional rectal MRI protocol. This included large FOV (field of view) T1W and T2W axial, T2W sagittal sequences of the pelvis, small FOV thin section oblique axial T2W sequence perpendicular to the plane of the rectal tumor and oblique coronal T2W sequence parallel to the plane of the tumor. No intravenous contrast was administered as per institutional protocol. For contrast-enhanced MRI studies performed outside, the contrast-enhanced sequences were not assessed.

The images were retrospectively and systematically reviewed on Centricity PACS (GE Healthcare, Milwaukee, United States) workstation by three oncoradiologists in consensus, with 11, 9, and 4 years of experience, respectively, who were blinded to the histopathology findings and patient outcome. EMVI was identified by expansion or irregularity of vessels, loss of normal vascular flow void and intraluminal intermediate tumor signal intensity, contiguous or separate from the main tumor.¹⁰ EMVI was graded with a 0 to 4 scoring system as suggested by Jhaveri et al.¹¹ Score 0 denoted no vessel in vicinity of extramural tumor penetration, score 1 denoted vessels with normal caliber and without definite tumor signal intensity, score 2 denoted slightly expanded vessels without definite tumor signal intensity, score 3 denotes intermediate tumor signal intensity within expanded vessels, and score 4 denotes obvious irregular vessel contour or nodular expansion of vessel by definite tumor signal (► **Figs. 1** and **2**). For the purpose of calculation, scores 0 to 2 were considered negative for EMVI, while scores 3 and 4 were considered positive. The length and the thickness of the involved vessel were also recorded (► **Fig. 3**). Tumor within 1 mm of the mesorectal fascia was considered CRM (circumferential resection margin) positive.

Statistical Analysis

Statistical analysis was performed using SPSS (the statistical package for social sciences), IBM Corp, released 2017, IBM SPSS Statistics for Windows, Version 25.0. Armonk, NY: IBM Corp. Kaplan-Meier curves (95% CI) were used to determine DFS, distant-metastases free survival (DMFS), and OS. Univariate analysis was performed by comparing groups with log-rank test. All analysis was two sided and significance was set at *p*-value of 0.05.

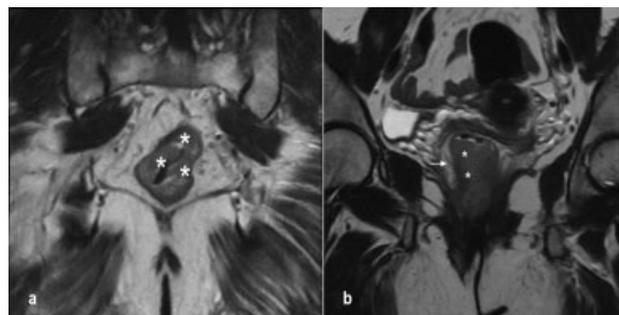

Fig. 1 (a) Coronal T2-weighted image showing rectal wall thickening (*) with no vessel in the vicinity of the tumor, Grade 0 EMVI. (b) Coronal T2-weighted image showing rectal tumor (*) with a normal caliber vessel in its vicinity (white arrow), Grade 1 EMVI, extramural venous invasion.

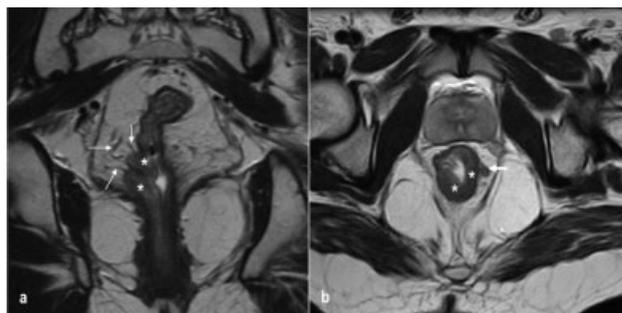

Fig. 2 (a) Coronal T2-weighted image showing rectal tumor (*) with a prominent normal-appearing vessel in its vicinity, Grade 2 EMVI. (b) Axial T2-weighted image showing rectal tumor (*) with an expanded vessel showing regular contour and tumor signal intensity within its lumen (white arrow), Grade 3 EMVI. EMVI, extramural venous invasion.



Fig. 3 Illustration showing measurement of maximum length (black double arrow) and thickness (white double arrow) of EMVI, extramural venous invasion.

Results

A total of 117 patients were included in the study (►Fig. 4). 45/117 (38.5%) cases were females and 72 (61.5%) were males with a median age of 51 years. The baseline characteristics of the patients are given in ►Table 1. EMVI was present in 34/117 (29%) cases and absent in 83 (71%) cases. Twelve patients had grade 3 EMVI and 22 had grade 4 EMVI. Overall,

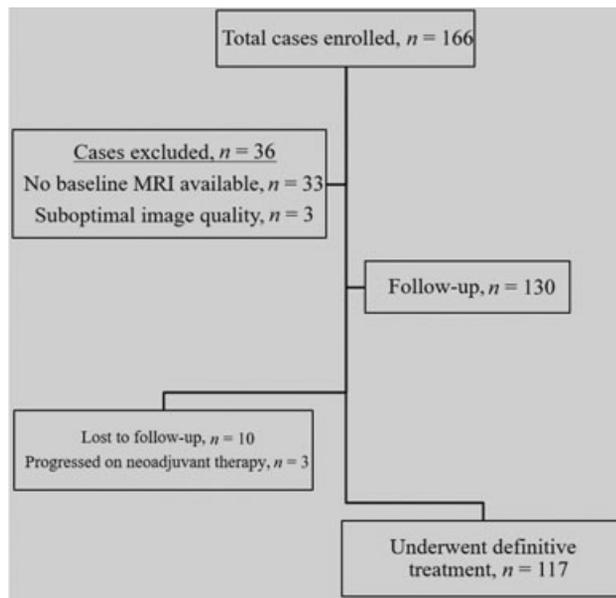

Fig. 4 Consort diagram of case selection.

Table 1 Baseline characteristics of primary tumor determined on MRI

Baseline characteristics	Stage	No. of patients out of n = 117
mrT stage	<T3	6 (5%)
	T3	91 (78%)
	T4	20 (17%)
mrN stage	N0	25 (21%)
	N1	51 (44%)
	N2	41 (35%)
mrCRM status	Positive	63 (53.9%)
	Negative	54 (46.1%)

36/117 (30%) developed distant metastasis. 15/117 (12.8%) developed local recurrence, with 8/15 of these also having distant metastasis (►Table 2). Three-year DFS and OS were 67 and 82%, respectively in EMVI positive cases, compared with 74 and 82% in EMVI negative cases. However, this did not reach statistical significance (►Table 3; ►Figs. 5 and 6).

Table 2 Distribution of EMVI positive and negative cases and their correlation to distant metastases, local recurrence, and survival

EMVI status	No. of cases	Grade of EMVI	No. of cases	Distant metastasis Grade-wise	Distant metastases (DM) Total	Local recurrence (LR) Total	Deaths total
Negative	83/117	0	24	7	22/83 (26%)	10/83 (12%)	11/83 (13%)
		1	49	10			
		2	10	5			
Positive	34/117	3	12	2	14/34 (41%)	5/34 (14.7%)	7/34 (20.5%)
		4	22	12			

Table 3 Three-year DFS and OS in EMVI positive and negative cases in entire study population and in the signet ring cell negative subset

Patients	EMVI	3-y DFS	p	3-y OS	p
All cases (n = 117)	Negative	74.2%	0.180	87%	0.211
	Positive	67.2%		82%	
Signet ring cell negative cases (n = 103)	Negative	79%	0.109	91%	0.22
	Positive	72%		88.6%	

Abbreviations: DFS, disease-free survival; EMVI, extramural venous invasion; OS, overall survival.

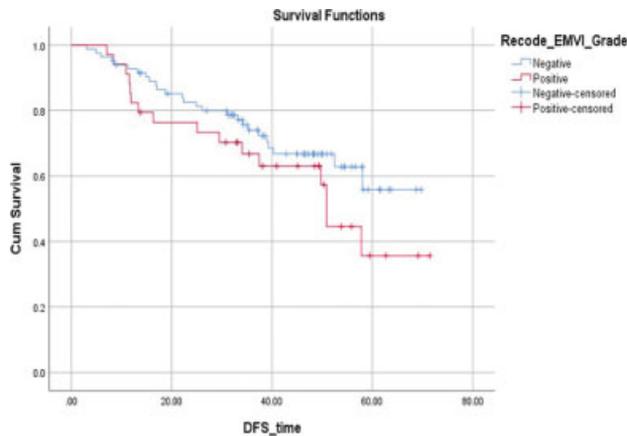

Fig. 5 Plot of Kaplan-Meier curve (95% CI) estimating disease free survival (DFS) in EMVI negative and positive cases in all patients (n = 117); p = 0.211. EMVI, extramural venous invasion.

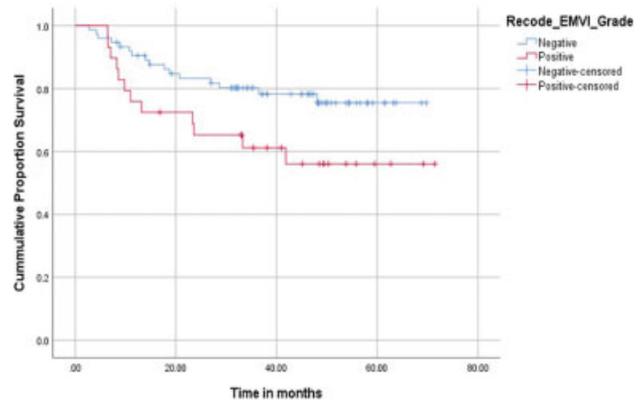

Fig. 7 Plot of Kaplan-Meier curve (95% CI) of distance metastasis free survival (DMFS) in EMVI negative and positive cases (in signet-ring cell negative cases, n = 103); p = 0.046. EMVI, extramural venous invasion.

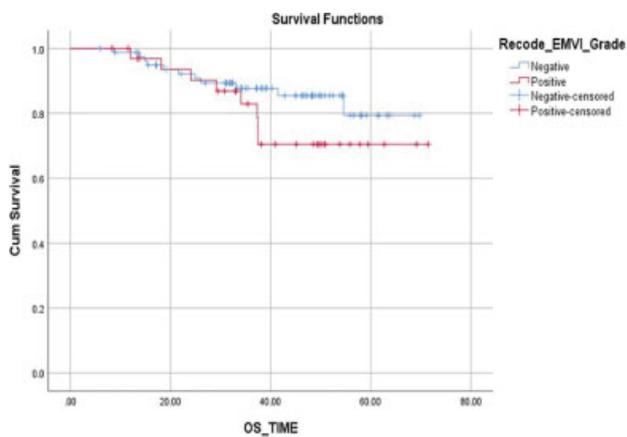

Fig. 6 Plot of Kaplan-Meier curve (95% CI) of overall survival (OS) in EMVI negative and positive cases in all patients (n = 117); p = 0.211. EMVI, extramural venous invasion.

Fourteen out of 34 (41%) EMVI-positive cases developed distant metastasis, compared with 22/83 (26%) EMVI-negative cases (►Table 2). The difference, however, was not statistically significant (p = 0.146). After excluding signet-ring cell positive cases (n = 14), presence of EMVI showed significant correlation with distant metastasis free survival (p = 0.046) (►Fig. 7), with 12/29 (41%) cases with EMVI developing metastases compared with 16/74 (22%) patients

without EMVI. However, there was no statistical difference in the overall DFS and OS (►Table 3).

The median thickness of EMVI was 6 mm and median length of EMVI was 14 mm in patients who developed distant metastasis, compared with 5 and 11 mm, respectively, in patients who did not develop distant metastasis. This was not statistically significant.

Discussion

MRI is the imaging modality of choice for staging and restaging of rectal cancer. The prognosis of rectal cancer in terms of survival and likelihood of recurrence depends on several factors such as histologic grade, T category, N category, CRM involvement, and EMVI.¹²⁻¹⁵

Traditionally, venous invasion was a histopathological concept.¹⁶ Many studies have shown pathological venous invasion to portend worse prognosis.^{17,18} A systematic review by Chand et al¹⁹ of 14 pathological studies demonstrates venous invasion and more specifically EMVI to be associated with worse survival. The 5-year survival ranged from 20 to 33% in EMVI positive cases to 45 to 73% in EMVI negative cases.^{16,20,21}

MRI has moderate sensitivity and good specificity for detecting EMVI.²² Multiple studies have demonstrated that mrEMVI correlates with worse prognosis.^{6,8,23-26} A recent meta-analysis of 1,262 patients demonstrated a prevalence of mrEMVI in about one-third patients, similar to our study.⁶

They found an almost fourfold increase in the risk of developing metastases in patients with mrEMVI present at baseline. Various studies demonstrate development of distant metastases in 6.7 to 23% mrEMVI negative cases compared with 24.5 to 55% in mrEMVI positive cases.^{8,24,27} Our India-specific data shows a similar trend, with 26% mrEMVI negative and 41% mrEMVI positive developing distant metastases. The percentage of mrEMVI negative patients developing subsequent metastatic recurrence is slightly higher than other studies; the reasons for this could include the higher incidence of signet cell tumors in the Indian population and possible relatively advanced tumors at the time of presentation.

Gu et al²⁸ found a 3-year DFS of 60% for mrEMVI scores 3 and 4 and 86% with mrEMVI scores 0 to 2. Similarly, in a study of 142 patients, Smith et al²⁵ observed a DFS of 35% at 3 years for patients with mrEMVI scores of 3 to 4, compared with 74% for those with mrEMVI 0 to 2. Our study results showed a 3-year DFS of 67% for EMVI 3 to 4 and 74% for EMVI grades 0 to 2, although this was not statistically significant.

There is mixed data with regards to correlation of mrEMVI with OS, with some studies not finding statistically significant correlation.^{28,29} While others demonstrating significantly worsened survival in mrEMVI positive patients,^{24,27} our study findings showed a 3-year OS of 82% for mrEMVI positive cases, which was lesser than the OS of 87% for mrEMVI negative patients, but not statistically significant.

India has a unique profile of rectal cancer presentation, with a high incidence of advanced cancers and aggressive signet ring tumors. In patients with such high-risk features at presentation, the degree of incremental worsening of prognosis due to the presence of mrEMVI is uncertain. We observed a nonsignificant trend to worsened prognosis in mrEMVI positive cases; the lack of significance could be due to the small numbers. EMVI showed significant correlation with DMFS ($p = 0.046$) when the signet ring cell cases were excluded, but again did not correlate with DFS or OS.

A pathological study has demonstrated strong correlation between venous invasion involving thick-walled veins rather than thin-walled veins with respect to the incidence of liver metastases.¹⁸ Bugg et al and Sohn et al^{8,9} demonstrated that involvement of larger caliber vessels (≥ 3 mm) by EMVI leads to increased risk of metastasis. We similarly hypothesized that increased thickness and length of involvement of perirectal vessels by EMVI could correlate with a higher risk of metastases (\rightarrow Fig. 8). We did not observe a significant difference in the median length and thickness of EMVI of patients who developed distant recurrence and those who did not, although the median length and thickness were slightly higher in the former group. Our numbers were small, and larger studies would be needed to evaluate this finding further.

Our study had a few limitations. It was a retrospective study, although the radiologists were blinded to the histopathology and final outcome. The sample size was small with a limited number of EMVI positive cases. There may also be a referral bias as ours is a tertiary care cancer. Our institute protocol does not include contrast-enhanced study for rectal

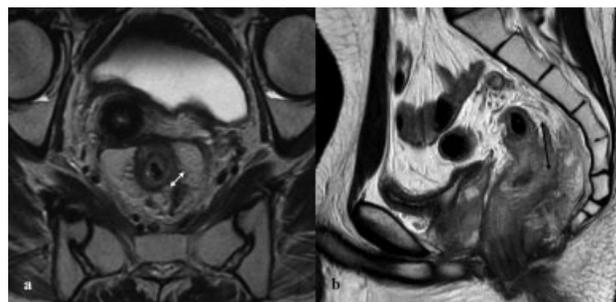

Fig. 8 (a) Axial T2-weighted image showing grade 4 EMVI (white double arrow), measuring 9 mm in thickness. (b) Sagittal T2-weighted image showing grade 4 EMVI (black double arrow), measuring 36 mm in length. EMVI, extramural venous invasion.

cancer cases. This is as per the Society of Abdominal Radiology (SAR) and the European Society of Gastrointestinal and Abdominal Radiology (ESGAR) guidelines. However, some studies do suggest better detection of EMVI using gadolinium contrast enhanced sequences.^{30–33} Jhaveri et al found that contrast-enhanced sequences helped in re-stratification of the equivocal Grade 2 EMVI cases which did not show overt tumor signal within a dilated vein. EMVI was seen as a partial or complete filling defect within the contrast-filled vessel lumen, which could then be re-classified as Grade 3 if present or Grade 1 if absent.^{11,34} The ESGAR panel opinion was that dynamic contrast enhanced sequence should be considered a research tool and not adopted in routine practice. The panel acknowledged that it may help in select cases to improve tumor conspicuity in the post-treatment setting and for the assessment of mucinous tumors.^{30–35}

In conclusion, we did not find a significant correlation between mrEMVI and DFS or OS in patients with non-metastatic disease at baseline, although a higher percentage of patients with EMVI developed distant recurrence compared with those without EMVI. Larger multicentric studies are needed to evaluate the significance of these findings. There was, however, a statistically significant worsening of DMFS in non-signet-ring cell cancers.

Financial Support and Sponsorship
None.

Conflict of Interest
None declared.

References

- 1 Consensus Document for Management of Colorectal Cancer ICMR, New Delhi; 2014:11–13
- 2 Patil PS, Saklani A, Gambhire P, et al. Colorectal cancer in India: an audit from a tertiary center in a low prevalence area. *Indian J Surg Oncol* 2017;8(04):484–490
- 3 Nitsche U, Zimmermann A, Späth C, et al. Mucinous and signet-ring cell colorectal cancers differ from classical adenocarcinomas in tumor biology and prognosis. *Ann Surg* 2013;258(05):775–782, discussion 782–783
- 4 Chew MH, Yeo SA, Ng ZP, et al. Critical analysis of mucin and signet ring cell as prognostic factors in an Asian population of 2,764

- sporadic colorectal cancers. *Int J Colorectal Dis* 2010;25(10):1221–1229
- 5 Tamhankar AS, Ingle P, Engineer R, Bal M, Ostwal V, Saklani A. Signet ring colorectal carcinoma: do we need to improve the treatment algorithm? *World J Gastrointest Oncol* 2016;8(12):819–825
 - 6 Siddiqui MRS, Simillius C, Hunter C, et al. A meta-analysis comparing the risk of metastases in patients with rectal cancer and MRI-detected extramural vascular invasion (mrEMVI) vs mrEMVI-negative cases. *Br J Cancer* 2017;116(12):1513–1519
 - 7 Bhangu A, Fitzgerald JE, Slesser A, Northover JM, Faiz O, Tekkis P. Prognostic significance of extramural vascular invasion in T4 rectal cancer. *Colorectal Dis* 2013;15(11):e665–e671
 - 8 Bugg WG, Andreou AK, Biswas D, Toms AP, Williams SM. The prognostic significance of MRI-detected extramural venous invasion in rectal carcinoma. *Clin Radiol* 2014;69(06):619–623
 - 9 Sohn B, Lim JS, Kim H, et al. MRI-detected extramural vascular invasion is an independent prognostic factor for synchronous metastasis in patients with rectal cancer. *Eur Radiol* 2015;25(05):1347–1355
 - 10 Smith NJ, Shihab O, Arnaout A, Swift RI, Brown G. MRI for detection of extramural vascular invasion in rectal cancer. *AJR Am J Roentgenol* 2008;191(05):1517–1522
 - 11 Jhaveri KS, Hosseini-Nik H, Thipphavong S, et al. MRI detection of extramural venous invasion in rectal cancer: correlation with histopathology using elastin stain. *AJR Am J Roentgenol* 2016;206(04):747–755
 - 12 Griffin MR, Bergstralh EJ, Coffey RJ, Beart RW Jr, Melton LJ III. Predictors of survival after curative resection of carcinoma of the colon and rectum. *Cancer* 1987;60(09):2318–2324
 - 13 Compton CC, Greene FL. The staging of colorectal cancer: 2004 and beyond. *CA Cancer J Clin* 2004;54(06):295–308
 - 14 Balch GC, De Meo A, Guillem JG. Modern management of rectal cancer: a 2006 update. *World J Gastroenterol* 2006;12(20):3186–3195
 - 15 Taylor FG, Swift RI, Blomqvist L, Brown G. A systematic approach to the interpretation of preoperative staging MRI for rectal cancer. *AJR Am J Roentgenol* 2008;191(06):1827–1835
 - 16 Talbot IC, Ritchie S, Leighton MH, Hughes AO, Bussey HJ, Morson BC. The clinical significance of invasion of veins by rectal cancer. *Br J Surg* 1980;67(06):439–442
 - 17 Shirouzu K, Isomoto H, Kakegawa T, Morimatsu M. A prospective clinicopathologic study of venous invasion in colorectal cancer. *Am J Surg* 1991;162(03):216–222
 - 18 Horn A, Dahl O, Morild I. Venous and neural invasion as predictors of recurrence in rectal adenocarcinoma. *Dis Colon Rectum* 1991;34(09):798–804
 - 19 Chand M, Siddiqui MR, Swift I, Brown G. Systematic review of prognostic importance of extramural venous invasion in rectal cancer. *World J Gastroenterol* 2016;22(04):1721–1726
 - 20 Bokey EL, Chapuis PH, Dent OF, et al. Factors affecting survival after excision of the rectum for cancer: a multivariate analysis. *Dis Colon Rectum* 1997;40(01):3–10
 - 21 Harrison JC, Dean PJ, el-Zeky F, Vander Zwaag R. From Dukes through Jass: pathological prognostic indicators in rectal cancer. *Hum Pathol* 1994;25(05):498–505
 - 22 Kim TH, Woo S, Han S, Suh CH, Vargas HA. The diagnostic performance of MRI for detection of extramural venous invasion in colorectal cancer: a systematic review and meta-analysis of the literature. *AJR Am J Roentgenol* 2019;213(03):575–585
 - 23 Hunter CJ, Garant A, Vuong T, et al. Adverse features on rectal MRI identify a high-risk group that may benefit from more intensive preoperative staging and treatment. *Ann Surg Oncol* 2012;19(04):1199–1205
 - 24 Zhang XY, Wang S, Li XT, et al. MRI of extramural venous invasion in locally advanced rectal cancer: relationship to tumor recurrence and overall survival. *Radiology* 2018;289(03):677–685
 - 25 Smith NJ, Barbachano Y, Norman AR, Swift RI, Abulafi AM, Brown G. Prognostic significance of magnetic resonance imaging-detected extramural vascular invasion in rectal cancer. *Br J Surg* 2008;95(02):229–236
 - 26 Seehaus A, Vaccaro C, Quadrelli M, et al. Magnetic resonance and extramural vascular invasion in patients with rectal cancer and liver metastases. *Acta Gastroenterol Latinoam* 2015;45(01):31–36
 - 27 van den Broek JJ, van der Wolf FSW, Heijnen LA, Schreurs WH. The prognostic importance of MRI detected extramural vascular invasion (mrEMVI) in locally advanced rectal cancer. *Int J Colorectal Dis* 2020;35(10):1849–1854
 - 28 Gu C, Yang X, Zhang X, et al. The prognostic significance of MRI-detected extramural venous invasion, mesorectal extension, and lymph node status in clinical T3 mid-low rectal cancer. *Sci Rep* 2019;9(01):12523
 - 29 Sun Y, Li J, Shen L, Wang X, Tong T, Gu Y. Predictive value of MRI-detected extramural vascular invasion in stage T3 rectal cancer patients before neoadjuvant chemoradiation. *Diagn Interv Radiol* 2018;24(03):128–134
 - 30 Intven M, Reerink O, Philippens ME. Dynamic contrast enhanced MR imaging for rectal cancer response assessment after neoadjuvant chemoradiation. *J Magn Reson Imaging* 2015;41(06):1646–1653
 - 31 Kim SH, Lee JM, Gupta SN, Han JK, Choi BI. Dynamic contrast-enhanced MRI to evaluate the therapeutic response to neoadjuvant chemoradiation therapy in locally advanced rectal cancer. *J Magn Reson Imaging* 2014;40(03):730–737
 - 32 Alberda WJ, Dassen HP, Dwarkasing RS, et al. Prediction of tumor stage and lymph node involvement with dynamic contrast-enhanced MRI after chemoradiotherapy for locally advanced rectal cancer. *Int J Colorectal Dis* 2013;28(04):573–580
 - 33 Jhaveri KS, Hosseini-Nik H. MRI of rectal cancer: an overview and update on recent advances. *AJR Am J Roentgenol* 2015;205(01):W42–55
 - 34 Ale Ali H, Kirsch R, Razaz S, et al. Extramural venous invasion in rectal cancer: overview of imaging, histopathology, and clinical implications. *Abdom Radiol (NY)* 2019;44(01):1–10
 - 35 Beets-Tan RGH, Lambregts DMJ, Maas M, et al. Magnetic resonance imaging for clinical management of rectal cancer: Updated recommendations from the 2016 European Society of Gastrointestinal and Abdominal Radiology (ESGAR) consensus meeting. *Eur Radiol* 2018;28(04):1465–1475