

Intracranial MRI Findings in a Patient with *FBXO11*-Related Disorder

Vishal Chandra¹  Anjali Aggarwal²  Amanda Moen³  Sasha Strul⁴  Can Özütemiz⁵ 

¹ College of Liberal Arts, University of Minnesota, Minneapolis, Minnesota, United States

² Division of Genetics and Metabolism, Department of Pediatrics, University of Minnesota, Minneapolis, Minnesota, United States

³ Division of Pediatric Neurology, Department of Neurology, University of Minnesota, Minneapolis, Minnesota, United States

⁴ Department of Ophthalmology and Visual Neurosciences, University of Minnesota Medical School, University of Minnesota, Minneapolis, Minnesota, United States

Address for correspondence Can Özütemiz, MD, Department of Radiology, University of Minnesota, MMC 292, 420 Delaware St. SE Minneapolis, MN 55455, United States (e-mail: ozutemiz@umn.edu).

⁵ Department of Radiology, University of Minnesota, Minneapolis, Minnesota, United States

J Pediatr Neurol

Abstract

Keywords

- ▶ *FBXO11*
- ▶ brain
- ▶ MRI
- ▶ radiology

FBXO11-related intellectual developmental disorder with dysmorphic facies and behavioral abnormalities is a rare genetic disorder. Brain magnetic resonance imaging (MRI) findings associated with this disorder have been sparsely described in literature. This case report describes and depicts brain MRI of a patient with *FBXO11*-related disorder. The radiologic findings within this report aim to improve the knowledge of the radiologists and clinicians in the detection of this rare condition.

Introduction

FBXO11-related intellectual developmental disorder with dysmorphic facies and behavioral abnormalities (IDDFBA) (Online Mendelian Inheritance in Man 618089) is a rare genetic condition.¹ Associated brain magnetic resonance imaging (MRI) findings have only been described in a few select papers. In the largest cohort study described by Jansen et al in 2019, brain imaging was performed in 17/24 individuals identified with de novo disease-causing variants within the *FBXO11* gene. In this article, six patients had ventriculomegaly, and in three patients, brain abnormalities such as hypoplasia of the anterior pituitary, bilateral hippocampal malformations, borderline large cerebellum, Chiari 2 malformation, and syringomyelia were reported.¹ In the second largest cohort study describing 20 patients, 12 had brain MRI, and reduced white matter volume was reported in three patients.² In another case report, microcephaly and periventricular hyperintensities with dilatation of the frontal and temporal sulci were reported.³ However, no radiologic imaging was included in these papers, and to our knowledge, no

other radiologic resource exists in the literature that visually represents the central nervous system findings of patients with IDDFBA.

In this case report, we describe brain MRI findings in a 4-year old with a pathogenic variant in *FBXO11* with typical clinical findings and distinct abnormalities involving the subcortical white matter of the entorhinal and perirhinal cortex of the parahippocampal gyri and optic radiations. To our knowledge, this is the first detailed description of brain MRI findings and can aid clinicians and radiologists in the diagnosis of this rare, highly variable genetic disorder.

Case Description

We describe a 4-year-old male who was born via spontaneous vaginal delivery at 39 weeks' gestation. Birth length was 53 cm, birth weight was 2.8 kg, birth head circumference (occipital frontal circumference [OFC]) was 34 cm, and Apgar scores were 7, 8. Pregnancy history was unremarkable, and the family history was noncontributory. He had failure to

received

May 25, 2023

accepted after revision

July 18, 2023

© 2023, Thieme. All rights reserved.
Georg Thieme Verlag KG,
Rüdigerstraße 14,
70469 Stuttgart, Germany

DOI <https://doi.org/10.1055/s-0043-1772491>
ISSN 1304-2580.

thrive since birth. Growth parameters were: weight 5.9 kg (0.01th percentile), length 66.7 cm (6.6th percentile), and OFC 41.9 cm (1st percentile). He had global hypotonia, global developmental delay with early atypical autism spectrum disorder, self-injurious behavior, strabismus, recurrent otitis media, and mild conductive hearing loss. Physical exam features included arched/thick eyebrows, long eyelashes, depressed and wide nasal bridge, anteverted nares, smooth/long philtrum, short neck, and hypoplastic scrotum. Trio exome sequencing revealed a de novo pathogenic variant c.2060 G > A in *FBXO11* (NM_001190274.1). Genetics testing revealed a maternally inherited 754 kb copy number gain of uncertain clinical significance in 3p26.1.

The patient had abnormal eye movements, lack of depth perception, and strabismus. He underwent two strabismus surgeries. He did not have a visual field deficit as determined by confrontational visual fields performed at age 3. At the age of 4, the patient presented to the emergency room with seizures consisting of altered awareness, eye deviation, rigidity, and low amplitude shaking. Treatment was initiated with levetiracetam; however, the seizures continued to recur. Seizure semiology included him tensing up when standing, falling over, and then having full body tonic-clonic movements with arms flexed at the chest and eyes rolling back. Electroencephalogram (EEG) was notable for multifocal epileptiform activity in the left centroparietal region and right posterior quadrant. Seizures were captured on EEG and were indicative of generalized activity at onset. Due to concern for possible generalized epilepsy, he was started on valproic acid and weaned off levetiracetam with subsequent improvement in seizure frequency.

A brain MRI with seizure protocol was performed as part of his epilepsy evaluation, and the scan showed global microcephaly. Although the myelination was appropriately completed for 4 years of age, there was generalized paucity of the supratentorial white matter. There was associated proportionate mild dilatation of sulci and lateral ventricles. Imaging of the hippocampus revealed disproportionately dilated temporal horns with complete loss of subcortical white matter underneath the entorhinal and perirhinal cortex of the parahippocampal gyri with a unique appearance of the temporal horns, occupying entirely the vicinity of ventral parahippocampal subcortical U-fibers (►Fig. 1). There was no atrophy, abnormal signal, or malrotation of the hippocampal gray matter. On the oblique coronal T2 and fluid-attenuated inversion recovery, there was bilateral symmetric focal abnormal T2 hyperintense signal and discontinuation of the white matter tracts in the posterior medial aspect of the temporal stem, corresponding to the vicinity of posterior Meyer's loop of the optic radiations. The sella turcica was slightly shallow with borderline small pituitary gland. Pituitary stalk and posterior pituitary bright spots were preserved. There was no midline or cortical congenital anomaly. The brainstem was relatively normal sized, and no Chiari malformation was noted. Diffusion-weighted images and susceptibility-weighted images were unremarkable. Retrospective review of prior radiologic exams was performed. Previous brain MRI obtained at the age of 9 months

due to global developmental delay showed similar findings (►Fig. 2). A spine MRI obtained at the age of 2 years was normal.

Discussion

F-box protein 11 is part of the F-box protein group, which comprises one of four subunits of SCFs or SKP1-cullin-F-box, which is an ubiquitin protein ligase complex. This complex plays an important role in promoting the degradation of many cellular proteins. F-box protein 11 is important for the substrate-recognition component of this larger complex.¹

IDDFBA is caused by heterozygous pathogenic/likely pathogenic variants in the *FBXO11* gene. Gregor et al and Fritzen et al reported 20 and 2 patients, respectively, with IDDFBA. In the Gregor et al paper, only 12 cases had a brain MRI and overall, three had small cerebral volume.² In one case, periventricular hyperintensities were reported by Fritzen et al.³ Most recently, 24 additional individuals were reported by Jansen et al. Brain imaging was performed in 17 patients, and ventriculomegaly was seen in 6 of them. These were all clinical papers without any imaging content and brain MRI findings were limited per their description. It is also important to note that there were a small number of reports of IDDFBA linked to a novel *FBXO11* variant that described an absence of brain MRI abnormalities.⁴

The radiologic imaging in our case displays the following abnormalities: microcephaly, low supratentorial white matter volume, dilated lateral ventricles with abnormal looking medial temporal lobes and particular involvement of the subcortical U-fibers underneath the entorhinal and perirhinal cortices, abnormal optic radiations, and borderline small pituitary gland (►Fig. 1). Jansen et al also described anterior pituitary hypoplasia and bilateral hippocampal malformations in three of their patients.¹ Additional radiologic findings such as borderline large cerebellum, Chiari 2 malformation, and syringomyelia were also reported with the *FBXO11*-related disorder.¹ However, we did not observe these findings in our case. Although there was no dysmyelination pattern, there was a supratentorial dominant low white matter volume which explains the ventriculomegaly without hydrocephalus.

In the eight cases by Gregor et al, and two cases by Fritzen et al, there was a clinical history of strabismus at an early age, similar to our patient. Fritzen et al reported abnormal T2 hyperintense signal in the periventricular region on MRI in one of their patients with strabismus. Unfortunately, those MRI images were not provided for review. Temporal lobe lesions/insults such as anterior temporal lobe resection to treat epilepsy can cause visual field deficit, more specifically contralateral superior quadrantanopia (a "pie in the sky" defect) by damaging the Meyer's loop.^{5,6} Although there was no definite diagnosis of visual field deficit in our case, determination of visual field deficits is difficult in small children, and in our case, MRI shows bilateral symmetric circumscribed T2 hyperintense lesions within the vicinity of the Meyer's loop of optic radiations. Another possibility is partial affection of these white matter

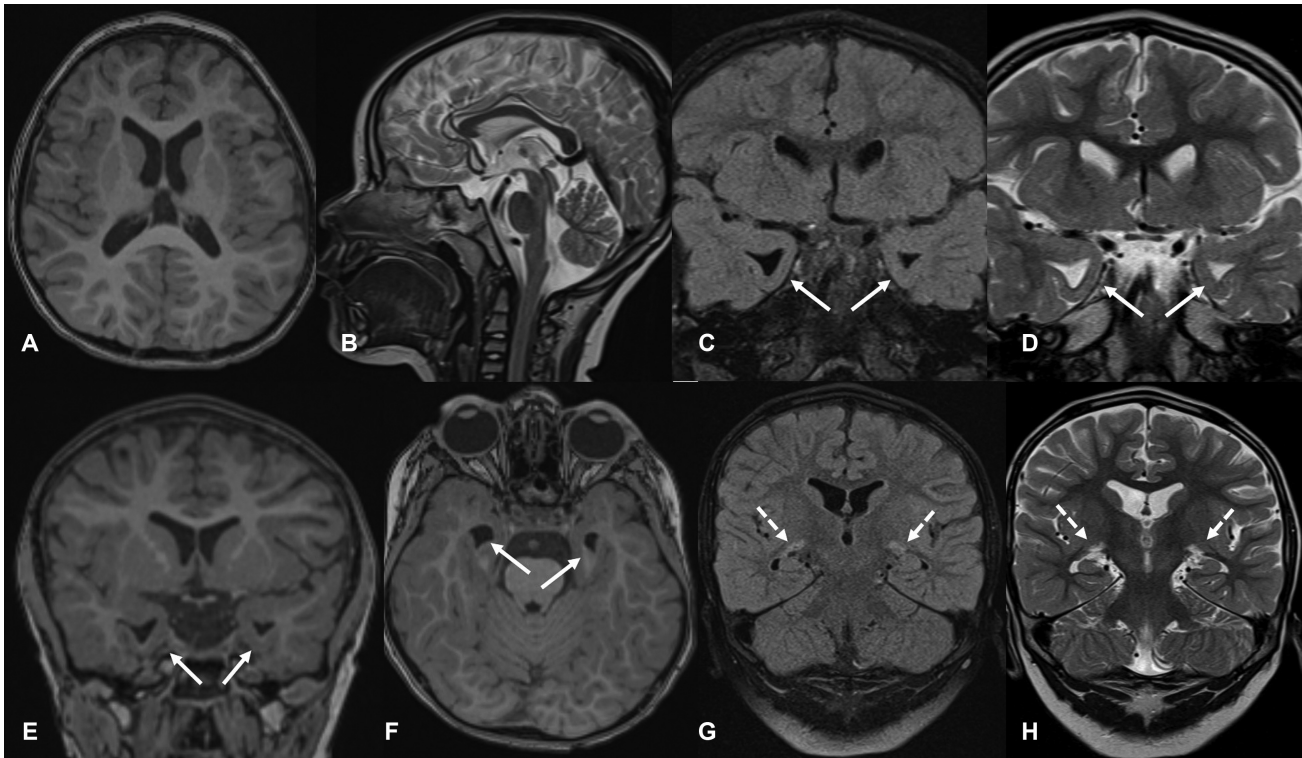

Fig. 1 Dedicated brain magnetic resonance imaging (MRI) obtained at the age of 4 years. (A) Axial T1 shows mild ventriculomegaly with paucity of the white matter. (B) Sagittal T2 shows microcephaly with normal midline structures but mild hypoplasia of the sella and pituitary gland. Oblique coronal fluid-attenuated inversion recovery (FLAIR) (C), T2 (D), T1 (E), and axial T1 (F) shows asymmetrically dilated temporal horns with absent subcortical U-fibers immediately underneath the entorhinal and perirhinal cortex of the ventral parahippocampal gyri (solid white arrows), different than rest of the brain. Oblique coronal FLAIR (G) and T2 (H) slices show bilateral circumscribed T2 hyperintense white matter lesions in the vicinity of bilateral Meyer's loop of the optic radiation (dashed white arrows).

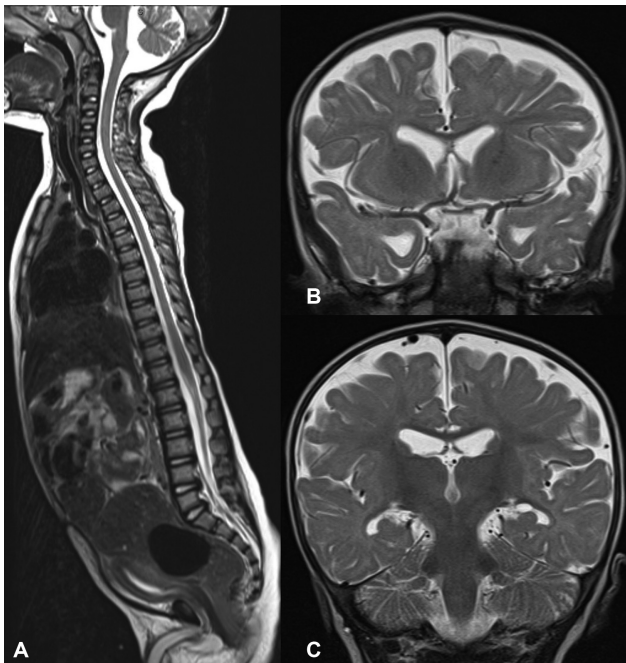

Fig. 2 Retrospective review of prior imaging. Sagittal T2 images of the whole spine at age of 2 years was unremarkable (A). Coronal T2 images obtained at the age of 9 months showed similar findings in the subcortical white matter underneath the entorhinal and perirhinal cortex of the ventral parahippocampal gyri and Meyers loop when correlated with **Fig. 1** (B, C).

tracts without a severe vision defect. There is also evidence that in some cases of perinatal central nervous system insults there may not be the expected corresponding visual defect, perhaps secondary to plasticity of the forming visual system.^{7,8}

Epilepsy can be associated with structural etiologies such as congenital cortical malformations, tumors, intracranial hemorrhage, vascular anomalies, or hippocampal anomalies.⁹ In our patient, there was no congenital cortical anomaly. While the cortical gray matter of the hippocampi showed normal signal on multiple sequences, there was a unique disproportionate dilation of the temporal horns extending to the subcortical U-fibers of the ventral hippocampal gyri, and poor white matter volume along the parahippocampal gyri, which was not seen elsewhere in the brain. Therefore, this imaging finding may be a unique feature of this specific gene mutation and may place the patient at risk for focal seizures arising from the temporal lobe; however, the patient's EEG evaluation is not diagnostic of temporal lobe epilepsy. Another possibility is that the myelination of the white matter tracts at this region could be further delayed as the temporal lobe is the last region to become myelinated; however, this possibility is considered much less likely given the myelination was completed at the age of 4 in the remainder of the temporal lobe as seen in **Fig. 1**. Thus, the underlying pathophysiology of epilepsy in *FBXO11*-related IDFFBA disorder remains unclear.

Gregor et al describe 20 patients with de novo variants in *FBXO11*. Of those patients, three had epilepsy consisting of generalized tonic-clonic seizures (15%). Of those patients with epilepsy, all but one had a missense mutation.² Our patient has a missense mutation, a c.2060 G > A; however, this exact mutation did not occur in the previously reported cohort. The clinical observations for the seizures of the patient in this study seem to align with typical epileptic events experienced by patients with a missense mutation in *FBXO11* according to the Gregor et al study.

Levetiracetam is a broad-spectrum antiseizure medication; however, it was not effective at controlling the patient's epilepsy as monotherapy. Valproic acid is generally known as an extremely effective medication for primarily generalized seizures, including generalized tonic-clonic seizures, such as those seen with temporal lobe epilepsy. The findings of generalized discharges at seizure onset on EEG as well as the report of primarily generalized seizures at onset in this patient cohort in the literature may suggest that epilepsy in this disorder could not be secondary to the observed temporal lobe finding described in this patient, but it could be related to an unknown mechanism.

As we discussed above, there is a variability in the radiologic findings described in *FBXO11*-related IDDFBA condition and these findings are not well demonstrated or documented in the literature. Therefore, some of the subtle findings we have described here in this article may have been missed or underestimated during diagnostic workup of some subjects with this rare entity. Perhaps, advanced imaging methods such as tractography or higher resolution MRI exams may provide further evidence in the structural alterations in the brain. Based on the limited information, there may be an imaging variability in these individuals. Still, the imaging findings described here may correspond to some of the neurologic disorders we see in these subjects, particularly involvement of the medial temporal lobe may partly explain seizure activity, and poor white matter volume particularly involving the entorhinal and perirhinal gyri may explain behavioral abnormalities and intellectual disabilities seen in these subjects. It is unknown how exactly the mutation causes these structural changes in the brain. However, as these genetic mutations cause permanent constitutional alterations in the brain morphology, treatment is targeted to symptoms, such as management of seizures, behavioral therapies, or ophthalmological interventions.

This report demonstrates brain MRI findings in a patient with a *FBXO11*-related IDDFBA. To our knowledge, this is the first detailed radiologic description demonstrating possible associated abnormalities in the ventral parahippocampal gyri and inferior medial optic radiations, known as Meyer's loop. While these imaging abnormalities may not be specific to this condition, the imaging abnormalities described in this case report may correspond with certain clinical features and may guide other radiologists and clinicians in the future to better identify or examine this uncommon disorder and help supportive treatment.

Conflict of Interest

None declared.

References

- 1 Jansen S, van der Werf IM, Innes AM, et al. De novo variants in *FBXO11* cause a syndromic form of intellectual disability with behavioral problems and dysmorphisms. *Eur J Hum Genet* 2019; 27(05):738–746
- 2 Gregor A, Sadleir LG, Asadollahi R, et al; University of Washington Center for Mendelian Genomics DDD Study. De novo variants in the F-box protein *FBXO11* in 20 individuals with a variable neurodevelopmental disorder. *Am J Hum Genet* 2018;103(02): 305–316
- 3 Fritzen D, Kuechler A, Grimm M, et al. De novo *FBXO11* mutations are associated with intellectual disability and behavioural anomalies. *Hum Genet* 2018;137(05):401–411
- 4 Lee CG, Seol CA, Ki CS. The first familial case of inherited intellectual developmental disorder with dysmorphic facies and behavioral abnormalities (IDDFBA) with a novel *FBXO11* variant. *Am J Med Genet A* 2020;182(11):2788–2792
- 5 Kier EL, Staib LH, Davis LM, Bronen RA. MR imaging of the temporal stem: anatomic dissection tractography of the uncinate fasciculus, inferior occipitofrontal fasciculus, and Meyer's loop of the optic radiation. *AJNR Am J Neuroradiol* 2004;25(05):677–691
- 6 Yogarajah M, Focke NK, Bonelli S, et al. Defining Meyer's loop-temporal lobe resections, visual field deficits and diffusion tensor tractography. *Brain* 2009;132(Pt 6):1656–1668
- 7 Werth R. Visual functions without the occipital lobe or after cerebral hemispherectomy in infancy. *Eur J Neurosci* 2006;24(10):2932–2944
- 8 Amicuzi I, Stortini M, Petrarca M, et al. Visual recognition and visually guided action after early bilateral lesion of occipital cortex: a behavioral study of a 4.6-year-old girl. *Neurocase* 2006;12(05):263–279
- 9 Guerrini R, Raffaello C, Montanaro D. 22.3.3 Temporal Lobe Epilepsy Due to Hippocampal Sclerosis. In: Tortori-Donati P, Rossi A, ed. *Pediatric Neuroradiology Brain*, 2005 edition. Berlin: Springer; 2005:1014–1019