

Watermelon Stomach Seen by Wireless-Capsule Endoscopy

M. Mascarenhas-Saraiva, L. Lopes,
A. Mascarenhas-Saraiva
Digestive Endoscopy and Motility Unit,
Trindade Hospital, Porto, Portugal

Corresponding Author

M. Mascarenhas-Saraiva, M.D., Ph.D.
Digestive Endoscopy and Motility Unit
Trindade Hospital
Rua Trindade 115
4000-541 Porto
Portugal
Fax: + 351-22-3390-732
E-mail: miguelms@manoph.pt

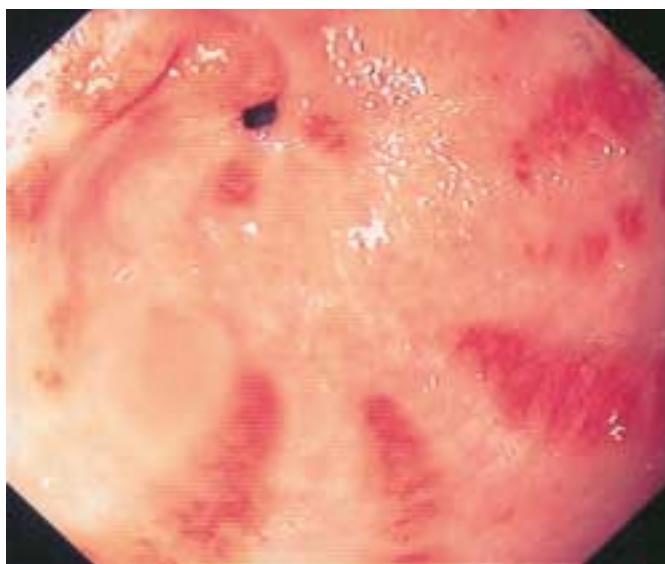

Figure 1 A 51-year-old man with iron-deficiency anemia underwent an upper digestive endoscopy which revealed a watermelon stomach, i.e. linear red streaks running longitudinally in the gastric antrum.

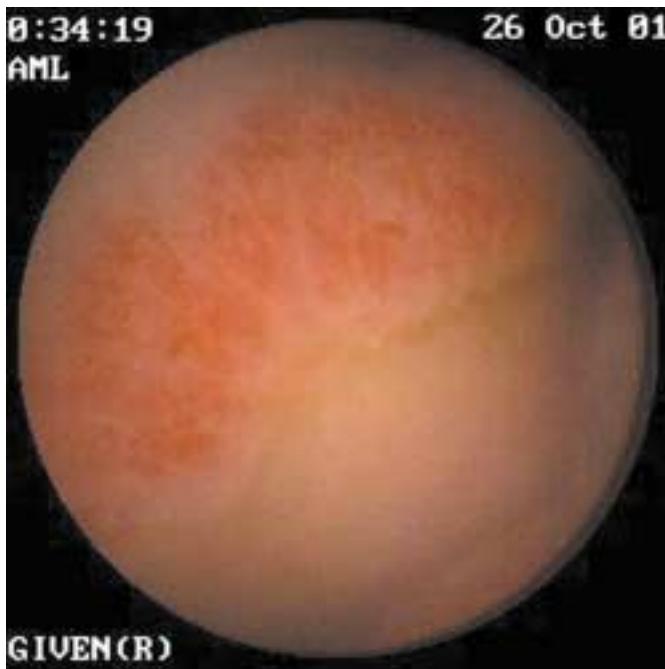

Figure 2 To evaluate concomitant sources of bleeding, ileocolonoscopy and wireless-capsule endoscopy were performed. Ileocolonoscopy showed normal findings. Capsule endoscopy showed linear red streaks in the stomach running longitudinally in the gastric antrum, as was expected; in the jejunum there were two small angiodyplasias. This is the first image of a watermelon stomach seen by wireless-capsule endoscopy. All the red streaks were coagulated using argon plasma, in a single session.