

Retinal amyloid angiopathy

Angiopatia amiloide retiniana

Alex Tiburtino MEIRA¹, Mario Teruo SATO², Naoye SHIOKAWA², Hélio Afonso Ghizoni TEIVE³

A 57-year-old male with previous myocardiopathy, polyneuropathy, bilateral cataract, and autonomic dysfunction had a family history of Familial Amyloid Polyneuropathy (FAP)^{1,2}. When he was 55 years old, he underwent a genetic testing, which detected a deleterious heterozygous mutation c.325G>A, Glu109Lys, on exon 3 of the Transthyretin gene, for the diagnosis

of FAP³. He was treated with Vyndaqel® (tafamidis meglumine) and amiodarone. He developed reduction of visual acuity in the right eye and floaters. Physical examination found that he had visual acuity of 20/40 (OD) and 20/25 (OS), with altered campimetry only in OD. The neuro-ophthalmological evaluation is provided in Figures 1-4. Laboratory testing excluded other



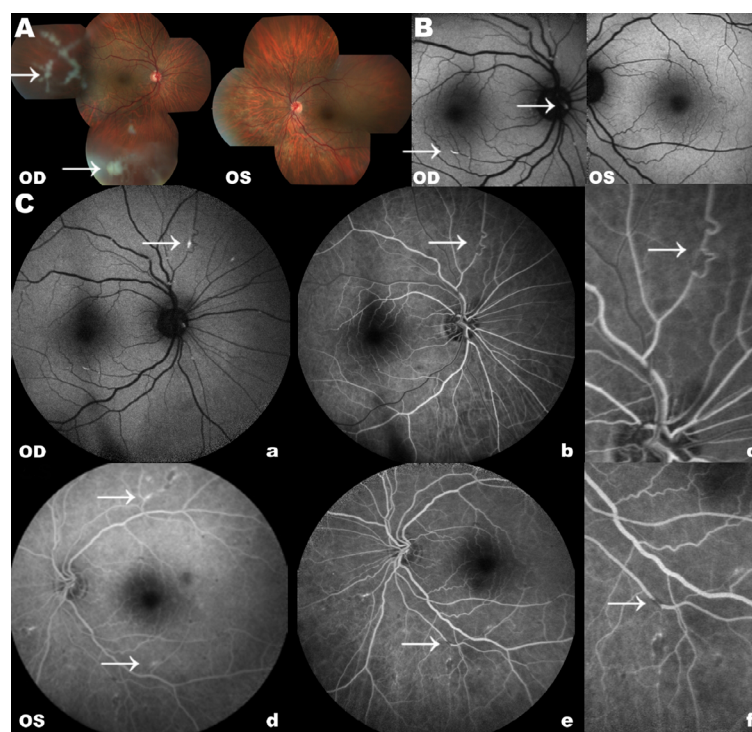

OD: right eye; OS: left eye; FAF: fundus autofluorescence; arrow: alterations.

Figure 1. A: Retinography showing vitreous opacity in temporal periphery in OD. It was normal in the OS. **B:** FAF images show hyper autofluorescence whitish deposit above the optic disk and in the superior and inferior vascular arcades of the OD. The FAF was normal in the OS. **C:** Fluorescein angiography: **a** – whitish deposit in the nasal superior retina; **b** – superior peripheral vascular tortuosity, collateral secondary to arterial occlusion; **c** – detail of figure **b**; **d** – whitish deposit in the superior and inferior (hyper autofluorescence) temporal vascular arcades; **e** – arterial retinal occlusion in the inferior periphery in the OS; and **f** – detail of figure **e**.

¹Universidade Federal da Paraíba, Departamento de Medicina Interna, Serviço de Neurologia, João Pessoa PB, Brazil.

²Universidade Federal do Paraná, Departamento de Oftalmologia, Serviço de Oftalmologia, Curitiba PR, Brazil.

³Universidade Federal do Paraná, Departamento de Medicina Interna, Serviço de Neurologia, Curitiba PR, Brazil.

ATM <https://orcid.org/0000-0002-6685-7491>; MTS <https://orcid.org/0000-0001-7041-3255>; NS <https://orcid.org/0000-0001-5553-8551>; HAGT <https://orcid.org/0000-0003-2305-1073>

Correspondence: Alex T. Meira; Email: alex.m.meira@gmail.com.

Conflicts of interest: There is no conflict of interest to declare.

Authors' contributions: ATM: data curation, methodology, supervision, validation, visualization, writing-original draft, writing-review & editing; MTS: data curation, formal analysis, investigation, methodology, resources, supervision, validation, visualization, writing-review & editing; NS, HAGT: conceptualization, data curation, funding acquisition, investigation, methodology, resources, supervision, validation, visualization, writing-review & editing.

Received on July 22, 2021; Received in its final form on October 03, 2021; Accepted on October 12, 2021.

hematological abnormalities. The final diagnosis was retinal amyloid angiopathy secondary to FAP. Ocular manifestations in FAP are rare; nevertheless, neurologists should investigate visual symptoms in patients with FAP. Retinal amyloid angiopathy is even rarer, but is a sight-threatening complication. Neurologists should assess the visual acuity, the intraocular pressure, vessel tortuosity, collaterals, or scalloped pupils,

promptly indicating an ophthalmological evaluation⁴. Recent progress in the neuro-ophthalmological evaluation indicated that retinal amyloid angiopathy is more frequent than previously reported⁴. Therefore, neurologists should be aware of this complication in patients with FAP, especially in those presenting vitreous amyloidosis or longer duration of the disease⁵.

References

1. Adams D, Suhr OB, Hund E, Obici L, Tournev I, Campistol JM, et al. First European consensus for diagnosis, management, and treatment of transthyretin familial amyloid polyneuropathy. *Curr Opin Neurol*. 2016 Feb;29 (1 Suppl 1):S14-26. <https://doi.org/10.1097/WCO.0000000000000289>
2. Plante-Bordeneuve V. Transthyretin familial amyloid polyneuropathy: an update. *J Neurol*. 2018 Apr;265(4):976-83. <https://doi.org/10.1007/s00415-017-8708-4>
3. Nakamura M, Asl KH, Benson MD. A novel variant of transthyretin (Glu89Lys) associated with familial amyloidotic polyneuropathy. *Amyloid*. 2000 Mar;7(1):46-50. <https://doi.org/10.3109/13506120009146824>
4. Latasiewicz M, Sala-Puigdollers A, Gonzalez-Ventosa A, Milla E, Civera AA. Multimodal retinal imaging of familial amyloid polyneuropathy. *Ophthalmic Genet*. 2019 Oct 2;40(5):407-20. <https://doi.org/10.1080/13816810.2019.1666413>
5. Beirão NM, Miranda V, Beirão I, Costa PP, Torres P. The use of intravitreal ranibizumab to treat neovascular glaucoma because of retinal amyloid angiopathy in familial amyloidosis transthyretin v30m related. *Retin Cases Brief Rep*. 2013 Winter;7(1):114-6. <https://doi.org/10.1097/ICB.0b013e3182681259>