

# Flagellate erythema induced by bleomycin toxicity

L. Appaji, C. Vasu Reddy<sup>1</sup>,  
B. S. Aruna Kumari, M. Padma

Departments of Pediatric Oncology,  
and <sup>1</sup>Surgical Oncology, Kidwai  
Memorial Institute of Oncology,  
Bangalore, Karnataka, India

## Address for correspondence:

Dr. L. Appaji,  
Department of Paediatric Oncology,  
Kidwai Memorial Institute of Oncology,  
Bangalore, Karnataka, India.  
E-mail: vasureddyc@gmail.com

## ABSTRACT

Bleomycin is a chemotherapeutic antibiotic used in various malignancies. Its toxicity is mainly lung and skin with marrow sparing effect. Here we would like to describe a characteristic skin reaction developed because of bleomycin in a case of intracranial germ cell tumor. Flagellate erythema which is a self-limiting toxic reaction can cause residual hyperpigmentation.

**Key words:** *Bleomycin, flagellate erythema, hyperpigmentation, skin toxicity*

## CASE

A 15-year-old boy diagnosed as intracranial germ cell tumor underwent surgery, followed by cranial radiotherapy (45 Gy) and later treated with Bleomycin, Etoposide and Cisplatin(BEP) regimen. After third cycle of chemotherapy, he developed asymptomatic erythematous rashes over the back, chest and thighs, which later subsided with persistence of hyperpigmentation [Figure 1].

Bleomycin is a chemotherapeutic antibiotic associated with various skin related toxicities such as Raynaud's phenomenon, flagellate erythema, and sclerodermoid reaction. In the acute stage they are erythematous rashes later may persist as hyperpigmentation marks.<sup>[1]</sup> Other conditions which may be associated with flagellate erythema are docetaxel, adult Still's disease, dermatomyositis and ingestion of shiitake mushrooms.<sup>[2]</sup> During the acute



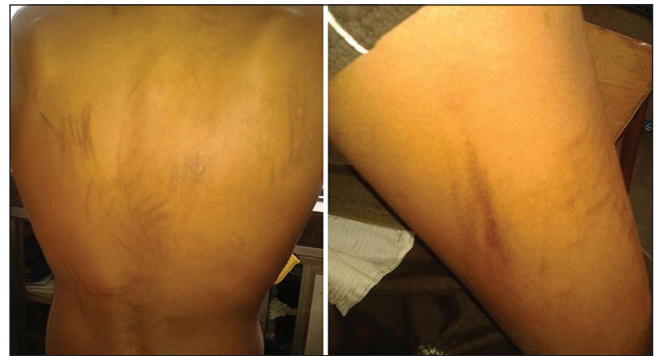

**Figure 1:** Hyperpigmentation of flagellate erythematous rash over the back and thigh

phase, topical with or without oral steroids may reduce symptoms.

## REFERENCES

1. Mowad CM, Nguyen TV, Elenitsas R et al. Bleomycin-induced flagellate dermatitis: A clinical and histopathological review. *Br J Derm* 1994;131:700-2.
2. AJ Fyfe, P McKay. Toxicities associated with bleomycin. *J R Coll Physicians Edinb* 2010;40:213-5.

**How to cite this article:** Appaji L, Reddy CV, Aruna Kumari BS, Padma M. Flagellate erythema induced by bleomycin toxicity. *Indian J Med Paediatr Oncol* 2013;34:334.

**Source of Support:** Nil, **Conflict of Interest:** None declared.

## Access this article online

### Quick Response Code:



Website:  
www.ijmpo.org

DOI:  
10.4103/0971-5851.125265