

Imaging spectrum of gastrointestinal stromal tumor

Binit Sureka,

Mahesh Kumar Mittal,

Aliza Mittal, Mukul Sinha,

Brij Bhushan Thukral

Department of Radiodiagnosis,
Vardhman Mahavir Medical
College and Safdarjung Hospital,
New Delhi, India

Address for correspondence:

Dr. Binit Sureka,
Department of Radiodiagnosis
and Imaging, Vardhman Mahavir
Medical College and Safdarjung
Hospital, New Delhi - 110 029, India.
E-mail: binit sureka@hotmail.com

ABSTRACT

Gastrointestinal stromal tumors (GISTs) were first described by Clark and Mazur in 1983 for smooth muscle neoplasms of the gastrointestinal tract differentiating them from leiomyoma, leiomyosarcomas and neurogenic tumors. GISTs can arise from the bowel, peritoneum, omentum or retroperitoneum. This article reviews the computed tomography imaging features of primary GISTs, response to treatment and highlights data on predicting the outcome to chemotherapeutic drugs on imaging.

Key words: *Bowel, exophytic, gastrointestinal stromal tumor, mass*

INTRODUCTION

Gastrointestinal stromal tumors (GISTs) are special group of tumors arising from interstitial cells of Cajal, that express a tyrosine kinase growth factor receptor, also called KIT protein-CD117 and CD34 found in chromosome 4. The expression of this unique protein allows unchecked growth of tumor, which is also resistance to apoptosis. These tumors are different from leiomyoma, leiomyoblastoma and leiomyosarcomas. Before 1983, GISTs were misdiagnosed as smooth muscle tumors because on light microscopy these tumors share many features.

DISCUSSION

Gastrointestinal stromal tumors most affects people of age group 40-70 years old. Male to female incidence is now considered to be equal. Statistically, between 5000 and 10,000 people develop this tumor worldwide with nearly 1000-2000 new cases/year in the United States. GISTs accounts for 1-3% of all gastrointestinal tumors. GISTs can involve the gastrointestinal tract anywhere from

esophagus to anus — stomach (37-70%), small bowel (20-33%), duodenum (9%), anorectum (5-7%), colon (4%) and esophagus (<2%) [Figures 1-5].^[1] Other atypical locations are omentum, mesentery and retroperitoneum [Figures 6-8].^[2] The histologic classification is based on the predominant cell type — spindle cell, epithelioid cell or mixed cell type. The spindle cell type accounts for about 75% of GISTs and is also the most common type of GIST at other sites.

On imaging, GISTs may be submucosal, intramural or subserosal. Findings on barium studies are often subtle

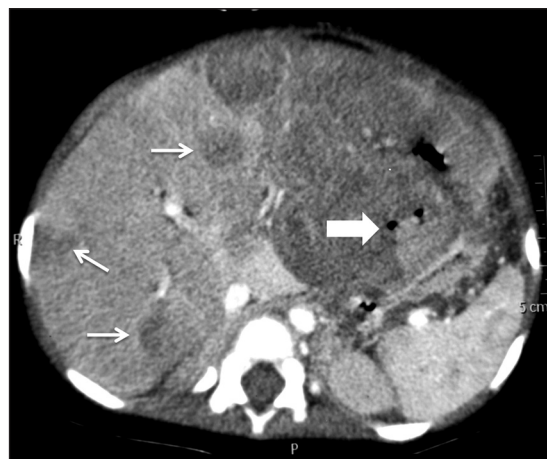

Figure 1: Malignant stomach gastrointestinal stromal tumors in a 27-year-old female — axial contrast-enhanced computed tomography image showing large predominantly exophytic mass lesion arising from stomach (arrowhead) with multiple hypodense liver metastasis (arrows)

Access this article online

Quick Response Code:



Website:
www.ijmpo.org

DOI:
10.4103/0971-5851.138964



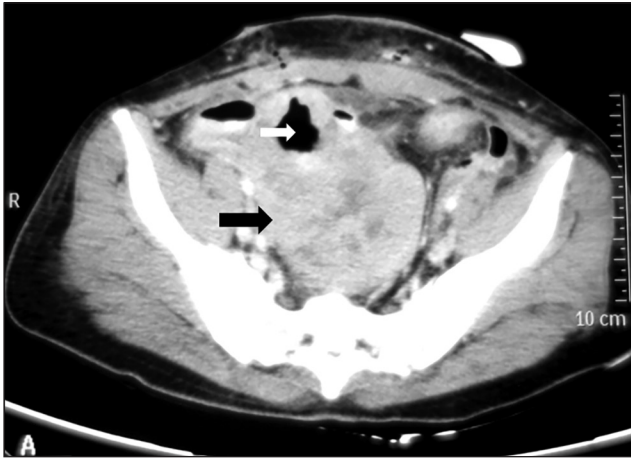

Figure 2: Ileal gastrointestinal stromal tumor in a 45-year-old male — axial contrast-enhanced computed tomography image showing heterogeneously enhancing exophytic mass lesion (black arrowhead) arising from ileal loop causing mild aneurysmal dilatation (white arrowhead)

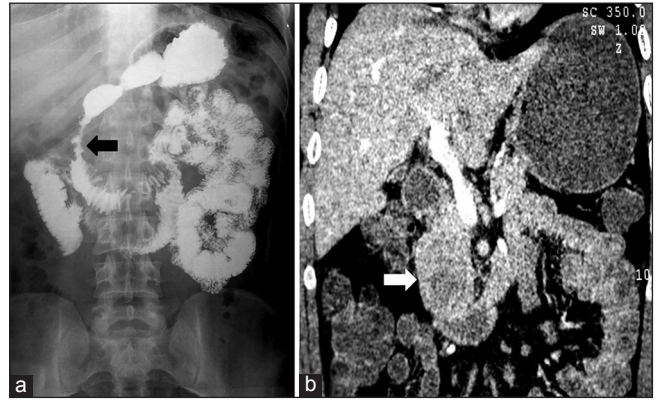

Figure 3: Duodenal gastrointestinal stromal tumors in a 45-year-old male — (a) barium meal follow through spot image showing widening of C-loop of duodenum with mucosal irregularity (arrowhead) and ulcerations (b) coronal contrast-enhanced computed tomography image showing heterogeneously enhancing mass lesion in second part of duodenum (white arrowhead) having intraluminal as well as subserosal component without proximal obstruction

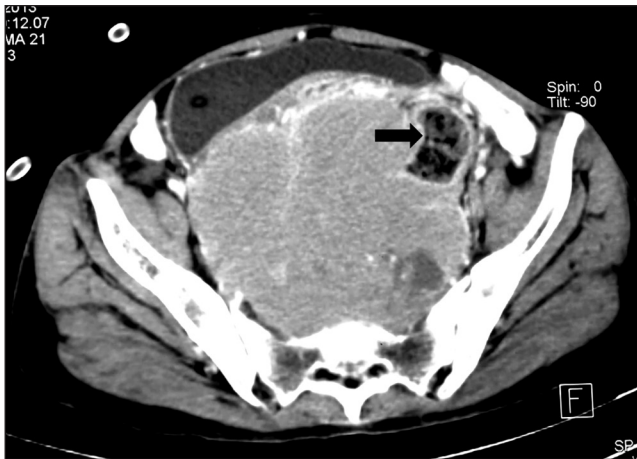

Figure 4: Rectal gastrointestinal stromal tumors in a 50-year-old female — axial contrast-enhanced computed tomography showing heterogeneously enhancing exophytic mass lesion arising from the rectal wall (arrowhead)

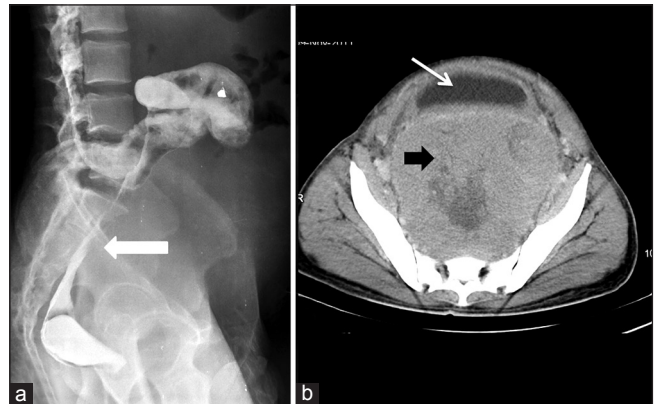

Figure 5: Rectal gastrointestinal stromal tumors in a 49-year-old male — (a) barium enema spot image lateral view showing extrinsic impression on rectal wall (arrowhead) (b) axial contrast-enhanced computed tomography image showing heterogeneously enhancing necrotic mass in pelvis (black arrowhead) displacing the urinary bladder (arrow) anteriorly

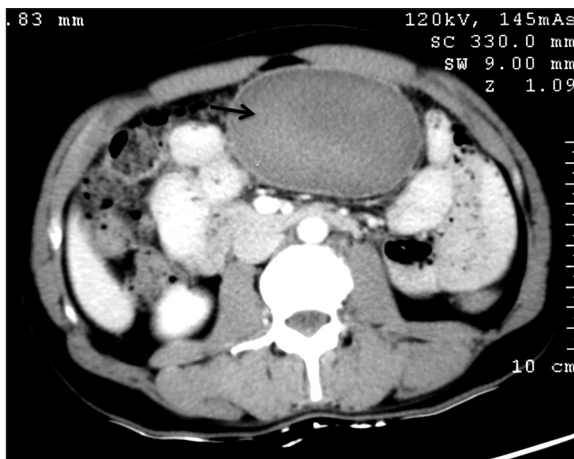

Figure 6: Omental gastrointestinal stromal tumors in a 44-year-old male — axial contrast-enhanced computed tomography image showing well-defined homogeneously enhancing mass (arrow) in the omentum displacing the bowel loops

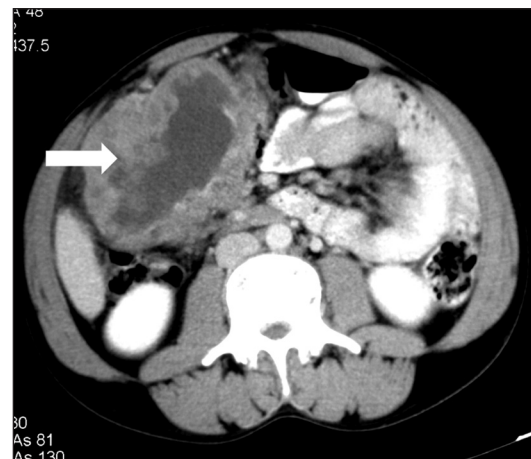

Figure 7: Peritoneal gastrointestinal stromal tumors in a 40-year-old male — axial contrast-enhanced computed tomography image showing large heterogeneously enhancing mass lesion (arrowhead) with necrosis in the peritoneal cavity

than seen on computed tomography (CT) as majority of them are exophytic in nature. On CT, small GISTs are usually well-defined, solid mass showing homogenous enhancement [Figure 9]. Calcifications may occasionally be present. Large tumors show areas of hemorrhage, cystic/necrotic areas and heterogeneous enhancement. Neovascularity may be seen within the tumor after contrast administration [Figure 10]. Thrombosis of mesenteric vessels is uncommon. Rarely, these tumors may be entirely cystic [Figure 11]. Cavitary nature with air and contrast within the mass is suggestive of mucosal ulceration with fistulous communication of necrotic cavity with the bowel lumen [Figure 12].^[3,4] Collection of air in the nondependent aspect of larger cavitating tumors with necrosis is known as the “*Toricelli-Bernouilli*” crescentic necrosis sign [Figure 13].^[5] Uncommon features with GIST are presence of ascites, lymphadenopathy, intestinal obstruction and metastases

in lungs [Figure 14]. Crucial role lies in differentiation of benign versus malignant GISTs. Features associated with poor prognosis include distal location, size and high mitotic activity with the exception of esophageal GISTs.^[6] Benign lesions are usually <2 cm, whereas malignant lesions are >5 cm.^[7] Smaller tumors should be classified as lower risk for malignancy rather than as benign. Tumor necrosis, cystic change, nuclear atypia, tumor vascularity, and degree of staining for CD117 are unreliable predictors of malignancy.^[8] Metastases are most common in the liver, mesentery, and peritoneum [Figure 15].^[9,10] Calcification is usually seen in metastases after specific chemotherapy.

Complete surgical excision is the treatment of choice. Unlike carcinomas, resection of GISTs does not require

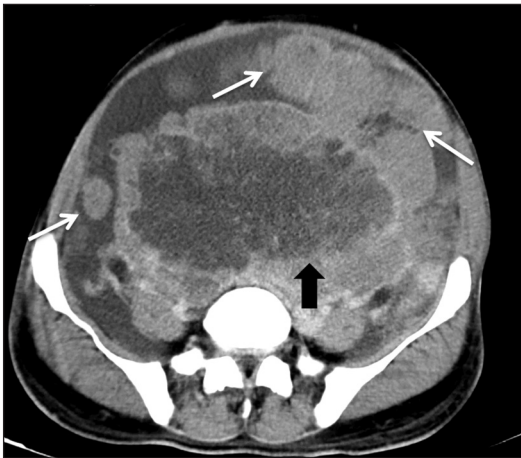

Figure 8: Retroperitoneal gastrointestinal stromal tumors in 40-year-old male — axial contrast-enhanced computed tomography image showing large heterogeneously enhancing necrotic mass lesion (arrowhead) in the retroperitoneum with peritoneal deposits (arrow)

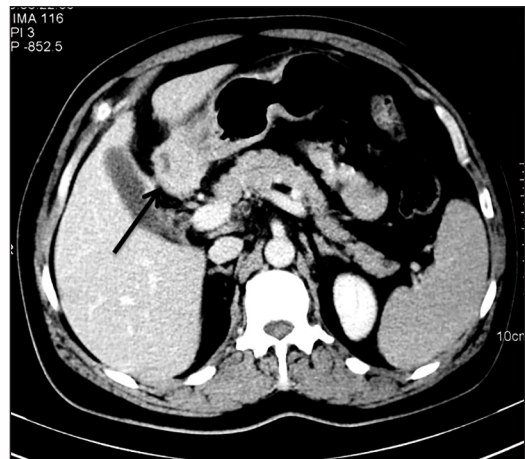

Figure 9: Pyloric gastrointestinal stromal tumors in a 47-year-old male — axial contrast-enhanced computed tomography image showing relatively homogeneously enhancing mass (arrow) in pylorus of stomach with necrotic center having submucosal as well as intramural component



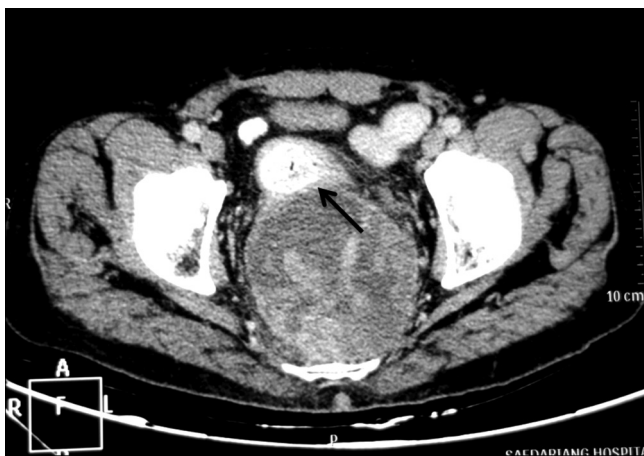

Figure 10: Rectal gastrointestinal stromal tumors in 68-year-old male — axial contrast-enhanced computed tomography image showing exophytic heterogeneously enhancing mass lesion arising from rectal wall (arrow) with areas of necrosis

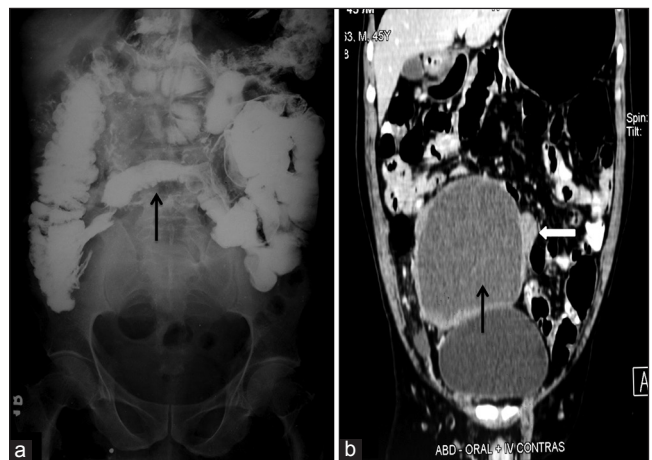

Figure 11: Cystic gastrointestinal stromal tumors in a 51-year-old male — (a) barium meal follow through spot image showing displacement of terminal ileal loops (arrow) with extrinsic impression and obtuse angles (b) coronal contrast-enhanced computed tomography image showing cystic mass (arrow) arising from the ileal loop (arrowhead)



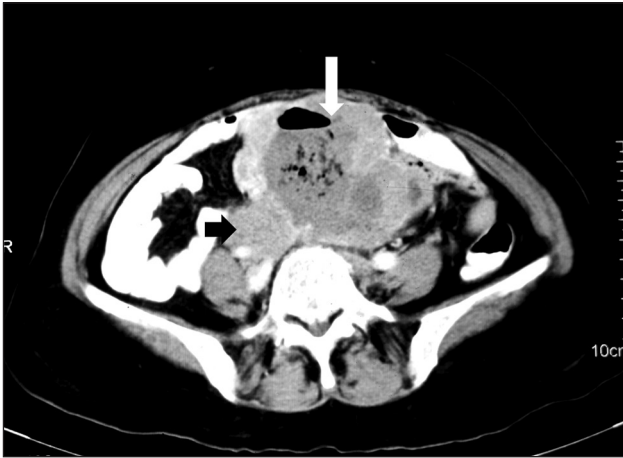

Figure 12: Malignant small bowel gastrointestinal stromal tumors with lymphadenopathy — axial contrast-enhanced computed tomography image showing large cavitating exophytic mass lesion arising from small bowel (white arrowhead) with right iliac lymph node (black arrowhead)

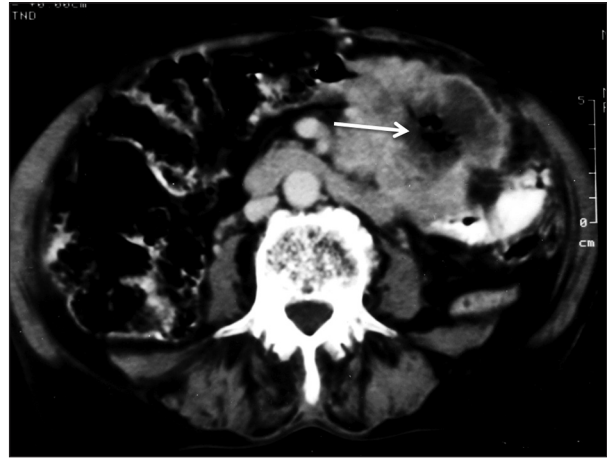

Figure 13: Small bowel gastrointestinal stromal tumors in a 70-year-old female — axial contrast-enhanced computed tomography image showing exophytic mass arising from jejunal loop with necrosis and air within the tumor (arrow) — “Torricelli-Bernouilli” sign



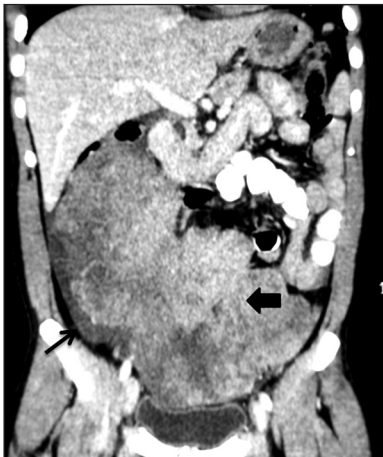

Figure 14: Peritoneal gastrointestinal stromal tumors with mild ascites in 52-year-old male — coronal contrast-enhanced computed tomography image showing heterogeneously enhancing peritoneal mass (arrowhead) with minimal ascites (arrow)

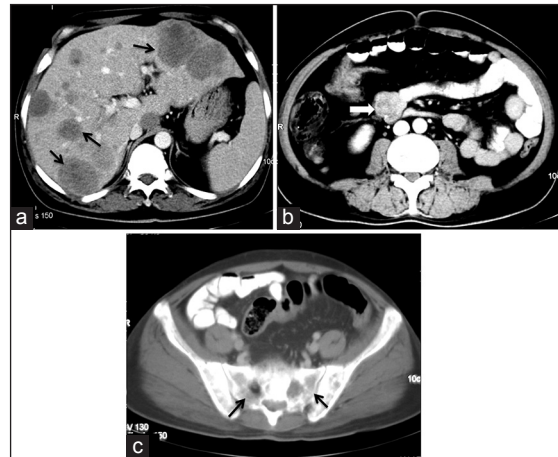

Figure 15: Malignant small bowel gastrointestinal stromal tumors in 45-year-old male — (a) contrast-enhanced computed tomography (CECT) showing multiple liver metastases (arrows) (b) axial CECT image showing heterogenous mass lesion with exophytic component (arrowhead) arising from jejunal loop (c) CECT bone window showing bony metastases (arrows)

wide bowel excision or lymphadenectomy as these tumors usually do not show lymph node metastases.^[8] However, despite apparently complete resection with clear margins, the recurrence rate is high. Chemotherapy with imatinib mesylate, a tyrosine kinase inhibitor has been found to be highly effective in treatment of metastatic GIST. Imatinib mesylate has revolutionized the management of GIST. Now it is often used as the first-line treatment for unresectable, metastatic, or recurrent GIST. Although complete responses are rare, a large majority of patients with metastatic or inoperable GIST have either a partial response or disease stabilization after starting imatinib. Median survival rates have gone from <2 years to >5 years since the advent of imatinib therapy.^[11] Role of imaging also lies in response evaluation of patients treated with imatinib. Response to imatinib is characterized by decreased enhancement, resolution of the enhancing tumor nodules

and a decrease in tumor neovascularity [Figures 16-20]. These changes are usually seen within 1-month of initiation of chemotherapy. Initially, tumors may enlarge during treatment due to intratumoral hemorrhage and myxoid degeneration. Enlargement with an overall decrease in tumor enhancement suggests a favorable response. Presence of new enhancing nodules within the tumor is consistent with recurrence.^[12]

Choi *et al.* have demonstrated that a decrease in tumor size of >10% or a decrease in tumor density of >15% had a sensitivity of 97% and a specificity of 100% in detecting patients with good response to treatment with imatinib evaluated by positron emission tomography (PET)-CT in metastatic GIST.^[13] A short-term follow-up by CT

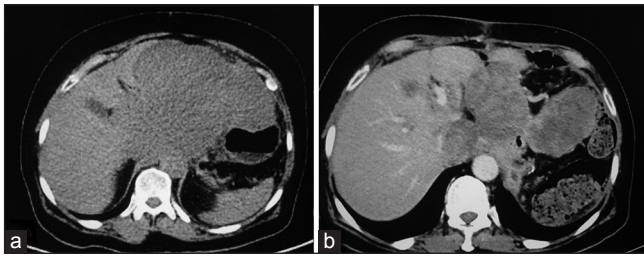

Figure 16: Malignant metastatic stomach gastrointestinal stromal tumors posttreatment — (a) Axial noncontrast computed tomography scan showing heterogeneous mass arising from stomach and abutting the liver (b) posttreatment the mass shows heterogeneous enhancement with significant decrease in size

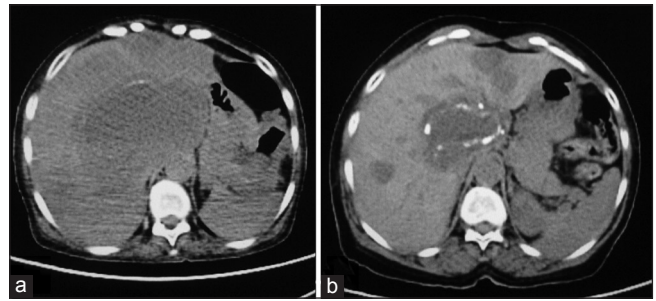

Figure 17: Metastatic gastrointestinal stromal tumors posttreatment — (a) axial noncontrast computed tomography scan showing multiple metastasis in liver (b) Posttreatment calcification is seen within the metastatic lesions with reduction in size

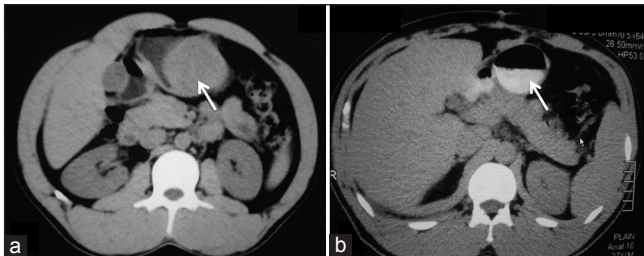

Figure 18: Submucosal stomach gastrointestinal stromal tumors (GISTs) postsurgery — (a) axial contrast-enhanced computed tomography showing homogeneously enhancing (arrow) stomach GIST (b) postsurgery, there is complete resection of the tumor with no evidence of recurrence (arrow)

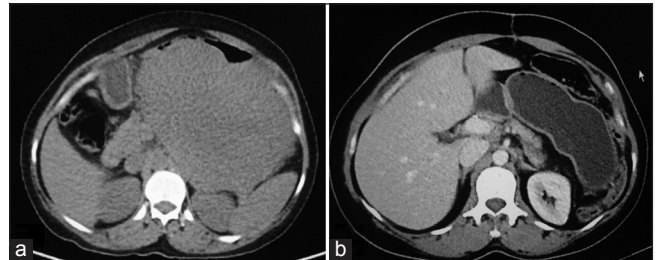

Figure 19: Submucosal stomach gastrointestinal stromal tumors (GISTs) postsurgery — (a) axial contrast-enhanced computed tomography showing homogeneously enhancing stomach GIST (b) Postsurgery, there is complete resection of the tumor with no evidence of recurrence

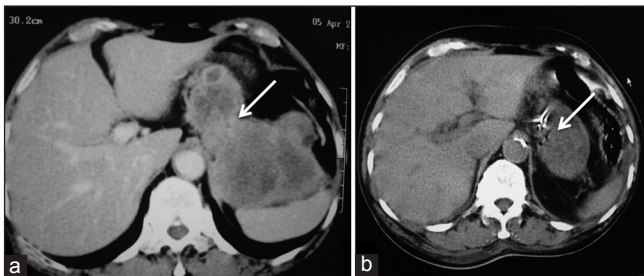

Figure 20: Stomach gastrointestinal stromal tumors (GIST) postsurgery — (a) axial contrast-enhanced computed tomography showing heterogeneously enhancing (arrow) stomach GIST (b) postsurgery, there is significant decrease in size with residual tumor showing minimal enhancement (arrow)

scan can be done at 1-month if PET is not available. GISTs are associated with Carney’s triad, adrenocortical adenoma, ulcerative colitis, esophageal leiomyoma, and neurofibromatosis.^[10]

CONCLUSION

Gastrointestinal stromal tumors are a unique and special group of mesenchymal tumors that predominantly exhibit an altered oncogene — kit (CD117). With the availability of specific molecular therapy, radiologists can often timely predict the correct diagnosis of a large exophytic bowel mass, which may show necrosis or hemorrhage.

Radiologic appearances can change drastically after therapy and knowledge of such imaging features is beneficial to oncologists in managing these patients.

REFERENCES

1. Miettinen M, Sarlomo-Rikala M, Lasota J. Gastrointestinal stromal tumours. *Ann Chir Gynaecol* 1998;87:278-81.
2. Sripathi S, Rajagopal K, Srivastava RK, Ayachit A. CT features, mimics and atypical presentations of gastrointestinal stromal tumor (GIST). *Indian J Radiol Imaging* 2011;21:176-81.
3. King DM. The radiology of gastrointestinal stromal tumours (GIST). *Cancer Imaging* 2005;5:150-6.
4. Patnaik S, Jyotsnarani Y, Rammurti S. Radiological features of metastatic gastrointestinal stromal tumors. *J Clin Imaging Sci* 2012;2:43.
5. Sandrasegaran K, Rajesh A, Rydberg J, Rushing DA, Akisik FM, Henley JD. Gastrointestinal stromal tumors: Clinical, radiologic, and pathologic features. *AJR Am J Roentgenol* 2005;184:803-11.
6. Rudolph P, Chiaravalli AM, Pauser U, Oschlies I, Hillemanns M, Gobbo M, *et al.* Gastrointestinal mesenchymal tumors — immunophenotypic classification and survival analysis. *Virchows Arch* 2002;441:238-48.
7. DeMatteo RP. The GIST of targeted cancer therapy: A tumor (gastrointestinal stromal tumor), a mutated gene (c-kit), and a molecular inhibitor (STI571). *Ann Surg Oncol* 2002;9:831-9.
8. Berman J, O’Leary TJ. Gastrointestinal stromal tumor workshop. *Hum Pathol* 2001;32:578-82.
9. Levy AD, Remotti HE, Thompson WM, Sobin LH, Miettinen M. Gastrointestinal stromal tumors: Radiologic features with pathologic correlation. *Radiographics* 2003;23:283-304, 456.

10. Ludwig DJ, Traverso LW. Gut stromal tumors and their clinical behavior. *Am J Surg* 1997;173:390-4.
11. Blanke CD, Demetri GD, von Mehren M, Heinrich MC, Eisenberg B, Fletcher JA, *et al.* Long-term results from a randomized phase II trial of standard-versus higher-dose imatinib mesylate for patients with unresectable or metastatic gastrointestinal stromal tumors expressing KIT. *J Clin Oncol* 2008;26:620-5.
12. Hong X, Choi H, Loyer EM, Benjamin RS, Trent JC, Charnsangavej C. Gastrointestinal stromal tumor: Role of CT in diagnosis and in response evaluation and surveillance after treatment with imatinib. *Radiographics* 2006;26:481-95.
13. Choi H, Charnsangavej C, Faria SC, Macapinlac HA, Burgess MA, Patel SR, *et al.* Correlation of computed tomography and positron emission tomography in patients with metastatic gastrointestinal stromal tumor treated at a single institution with imatinib mesylate: Proposal of new computed tomography response criteria. *J Clin Oncol* 2007;25:1753-9.

How to cite this article: Sureka B, Mittal MK, Mittal A, Sinha M, Thukral BB. Imaging spectrum of gastrointestinal stromal tumor. *Indian J Med Paediatr Oncol* 2014;35:143-8.
Source of Support: Nil, **Conflict of Interest:** None declared.

Announcement

PRINCIPAL AMRITLAL PARIKH GRANT (PAPG)

ISMPO is now inviting applications for the '**Principal Amritlal Parikh Grant (PAPG)**'. The Grant honours a young medical oncologist from India (age ≤ 40 years as on 31.12.2014) whose debate presentation is adjudged to be the best at the Annual ISMPO Meeting to be held in Kolkata on 26 – 28 December, 2014. The awardee will be conferred a Medal along with a Grant. For detailed information please visit www.ismpo.org. **Last date of application for intent to participate: 30.10.2014 (Midnight).**

Important Meeting dates in 2014		
Meeting	Venue	Contact
31 st ICON Meeting, 12-14 th Sept	Bhopal	Tarini73@rediffmail.com
9 th SFO Meeting, 28 th -30 th Nov	Gurgaon, NCR	saarconology14@gmail.com
APNET, 30 th Nov-1 st Dec	Cochin	apnets2014@gmail.com
UA ECC, 30 th Oct -1 st Nov	Dubai	uaecancercongress@mci-group.com
ISMPOCON, 26 - 28 th Dec	Kolkata	ismpocon2014@gmail.com