

Neoadjuvant chemotherapy in advanced epithelial ovarian cancer: A survival study

Upasana Baruah,
Debabrata Barmon,
Amal Chandra Kataki,
Pankaj Deka,
Munlima Hazarika¹,
Bhargab J. Saikia¹

Departments of Gynaecologic
Oncology and ¹Medical Oncology,
Dr. B. Borooah Cancer Institute
(RCC), Guwahati, Assam, India

Address for correspondence:

Dr. Upasana Baruah,
Dr. B. Borooah Cancer Institute
(RCC), Gopinath Nagar,
Guwahati - 781 016, Assam, India.
E-mail: drupasana@rediffmail.com

ABSTRACT

Context: Patients with advanced ovarian cancer have a poor prognosis in spite of the best possible care. Primary debulking surgery has been the standard of care in advanced ovarian cancer; however, it is associated with high mortality and morbidity rates as shown in various studies. Several studies have discussed the benefit of neoadjuvant chemotherapy in patients with advanced ovarian cancer. **Aims:** This study aims to evaluate the survival statistics of the patients who have been managed with interval debulking surgery (IDS) from January 2007 to December 2009. **Materials and Methods:** During the period from January 2007 to December 2009, a retrospective analysis of 104 patients who underwent IDS for stage IIIC or IV advanced epithelial ovarian cancer at our institute were selected for the study. IDS was attempted after three to five courses of chemotherapy with paclitaxal (175 mg/m²) and carboplatin (5-6 of area under curve). Overall survival (OS) and progression free survival (PFS) were compared with results of primary debulking study from existing literature. OS and PFS rates were estimated by means of the Kaplan-Meier method. Results were statistically analyzed by IBM SPSS Statistics 19. **Results:** The median OS was 26 months and the median PFS was 18 months. In multivariate analysis it was found that both OS and PFS was affected by the stage, and extent of debulking. **Conclusions:** Neoadjuvant chemotherapy, followed by surgical cytoreduction is a promising treatment strategy for the management of advanced epithelial ovarian cancers.

Key words: *Interval debulking surgery, neoadjuvant chemotherapy, ovarian cancer, primary debulking surgery*

INTRODUCTION

Treatment of advanced stage epithelial ovarian cancer still remains a challenge. The currently accepted management of advanced stage ovarian cancer is primary debulking surgery (PDS) followed by chemotherapy.^[1-4] Many studies have shown that PDS is associated with high mortality and morbidity rates.^[5-8] The morbidity is particularly higher in patients with extensive intraabdominal disease and poor general condition of the patients. It is noteworthy to mention that most patients who presents to our institution are poor, nutritionally deprived and frail and hence cannot tolerate the stress of prolonged surgery. Several studies have discussed the benefit of neoadjuvant chemotherapy (NACT) in patients with advanced ovarian cancer.^[9-14]

Interval debulking surgery (IDS) is the standard of care at our center for patients with advanced epithelial ovarian cancer. In the present study, we have presented the survival statistics of 104 patients who have been managed with IDS from January 2007 to December 2009.

MATERIALS AND METHODS

This was a retrospective study conducted in Dr B Borooah Cancer Institute, which caters to the entire cancer patient population of north eastern India. As reported in the Population Based Cancer Registries 2009-2011, the incidence of ovarian cancer was highest in the Kamrup urban district where this hospital is situated.^[15] From January 2007 to December 2009, 104 patients who underwent IDS for stage IIIC or IV advanced ovarian epithelial cancer were selected for the study. Only those patients who had completed NACT were included for the study. Patients with poor nutritional status were routinely advised nutritional supplementation in consultation with a dietician. IDS was attempted after three to five courses of chemotherapy with paclitaxal (175 mg/m²) and carboplatin (5-6 of area under curve). Optimal cytoreduction was taken

Access this article online

Quick Response Code:



Website:
www.ijmpo.org

DOI:
10.4103/0971-5851.151781

as macroscopic disease <1 cm. Diagnosis was based on previous histopathology report of a biopsy specimen. If a biopsy specimen was not available, fine needle aspiration cytology of the ascitic fluid, metastatic disease or tru-cut biopsy of metastatic lesion was used. Tumor marker included CA 125 level. To rule out primary gastrointestinal (GI) tumors carcinoembryonic antigen (CEA), CA 125 to CEA ratio, CA 19.9, upper GI endoscopy and colonoscopy was done. Routine blood tests included complete blood count, liver function test, blood urea and serum creatinine. Radiologically contrast enhanced computerized tomography (CECT) abdomen and pelvis was used for staging advanced disease. The response to NACT was evaluated by clinical examination, serum CA 125 level, and CECT scan. Standard surgical procedure involved peritoneal washings, total abdominal hysterectomy with bilateral salpingo-oophorectomy, supracolic omentectomy. Formal retroperitoneal lymph node dissection was not performed in the patients and only nodal sampling of suspicious nodes was done. Cases with deposits in the porta hepatis, dense tumor deposits in the pouch of Douglas with infiltration into the rectal wall, extensive mesenteric deposits underwent suboptimal surgery. At the completion of adjuvant chemotherapy patients were again reassessed clinically, radiologically and by serum CA 125 estimation. Patients were kept on regular follow-up with history and clinical examination, CA 125 every 3 months and CECT scan every 6 months. The minimum follow-up period was 4 years. The primary end point of the study was overall survival (OS) and secondary end point was progression free survival (PFS). Survival was measured in months and estimated by means of the Kaplan-Meier method. The association between the explanatory variables (age, menopausal status, stage at presentation, grade, size of tumor, degree of cytoreduction) was assessed by cox-regression (unifunctional) and results were presented as hazard ratio and 95% confidence interval (CI). Results were considered as statistically significant when the two tailed $P < 0.05$. Results of survival were compared with existing survival studies. They were statistically analyzed by IBM SPSS Statistics 19 (Armonk, NY: IBM Corp.).

RESULTS

A total of 104 patients with advanced epithelial ovarian cancer who underwent IDS between January 2007 and December 2009 were followed-up till December 2013 and PFS and OS was determined. Clinical characteristics of the patients are presented in Table 1. All patients had received platinum-paclitaxel based chemotherapy. The median number of NACT cycles was 3 (range 3-5). Grade I hematological toxicity was observed in 28.84% of cases, Grade II in 5.7% of cases and Grade III in

1.92% of patients. There was no Grade IV hematological toxicity. Grade I GI toxicity was noted in 19.23% patients and Grade II in 3.8% of cases. No Grade III or IV GI toxicity was noted. Overall response to NACT was 95.19%. 19 patients had complete response (18.26%) and 80 patients (76.92%) had partial response to NACT. IDS was performed using a midline incision including: Hysterectomy ($n = 102$), salpingo-oophorectomy ($n = 96$), appendicectomy ($n = 7$) bowel resection anastomosis ($n = 6$), repair of bladder ($n = 4$), lymphadenectomy (pelvic: $N = 7$: paraaortic: $N = 4$ patients) [Table 2].

Postoperative complications were observed in 6 patients (5 had stitch line abscess requiring secondary suturing and 1 developed postoperative pneumonia. All the patients recovered from these complications. Average blood loss

Table 1: Baseline demography and clinical characteristics

Age, years (median [range])	41 (30-70)
Median hemoglobin level	9.6 gm/dL (7 gm/dL-11.2 gm/dL)
Disease stage (no of cases/ percentage)	
IIIC	88 (84.6 %)
IV	16 (15.4 %)
Tumor grade	
1	8 (7.7 %)
2	35 (33.7 %)
3	61 (58.7 %)
Histological subtypes (no of cases)	
Serous	90
Mucinous	2
Endometrioid	3
Clear cells	3
Undifferentiated	6
Chemotherapy	
Median courses of first line chemotherapy (range)	
Preoperative (debulking surgery) chemotherapy	3 (3-5) months
Postoperative (debulking surgery) chemotherapy	3 (2-3) months

Table 2: Characteristics of debulking surgery

Complication of surgery	No (%)
Bowel resection	6 (5.7)
Permanent enterostomy	0 (0)
Repair of bladder	4 (3.84)
Blood transfusion	43 (41.34)
Stitch line abscess	6 (5.76)
Postoperative pneumonia	1 (0.96)
Complications requiring a second surgery	0 (0)
Hospitalization in Intensive Unit Care	0 (0)
Median length of hospitalization in days (range)	10 (6-14)

was 350 ml (range = 150-800 ml). Forty-three patients received blood transfusion due to preexisting anemia and not because of blood loss. The median time period between IDS and adjuvant chemotherapy was 31.5 days (range 21-45 days). On assessment of the survival the median OS time was 26 months [Figure 1] (CI: 24.47-27.52) and the median PFS was 18 months (CI: 12.73-23.26) [Figure 2].

In cox-regression analysis, it was found that both OS and PFS were affected by the stage, and degree of debulking [Figures 3 and 4]. The median OS for stage IIIC cancer at the time of presentation was 26 months, whereas stage IV cancer it was 16 months ($P = 0.001$). The median PFS stage IIIC cancer at the time of presentation was 18 months whereas stage IV cancer it was 4 months ($P = 0.002$). The OS for patients undergoing optimal cytoreduction (<1 cm) was 26 months, whereas it was 12 months for suboptimal cytoreduction ($P = 0.001$). The median PFS for optimal cytoreduction (<1 cm) was 18 months, whereas it was 4 months for suboptimal cytoreduction ($P = 0.014$).

DISCUSSION

Ovarian cancer usually presents in advanced stages with an overall 5 years survival rate of <40% even in developed countries.^[16] It continues to be a disease of bad prognosis with high morbidity mortality.^[5-8] Malnutrition is observed in up to 67% of patients with ovarian cancer.^[17] This adds up to the high prevalence of nutritional anemia prevalent in developing countries resulting in poor surgical performance status.^[18,19] The median hemoglobin level of our patients was 9.6 g/dL [Table 1]. Such patients therefore cannot tolerate the stress of prolonged aggressive surgery. Even though PDS has been considered the gold standard of advanced epithelial ovarian cancer, the serious morbidity associated with such surgeries as reported is as high as 43%.^[5-8] In addition, due to bulky disease in advanced ovarian cancer, optimal cytoreduction is possible in <50% of the cases.^[14,16,20] NACT aims at obtaining optimum cytoreduction by means of less aggressive surgery. It thus contributes to a decreased postoperative morbidity and hospital stay and improves the patient's ability to

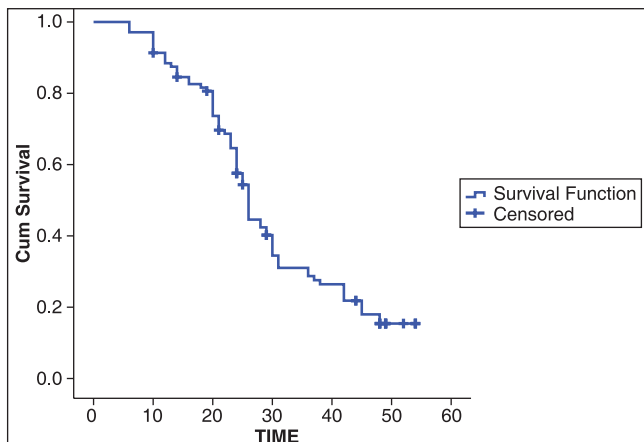

Figure 1: Overall survival in months

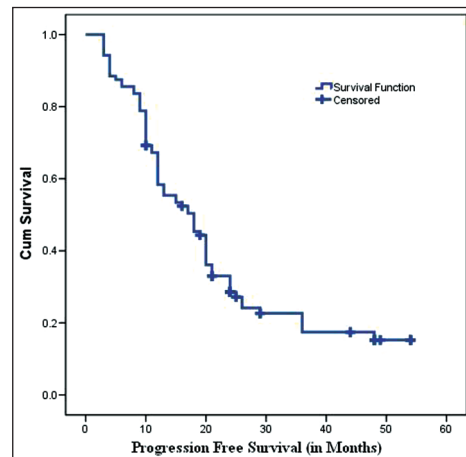

Figure 2: Progression free survival in months

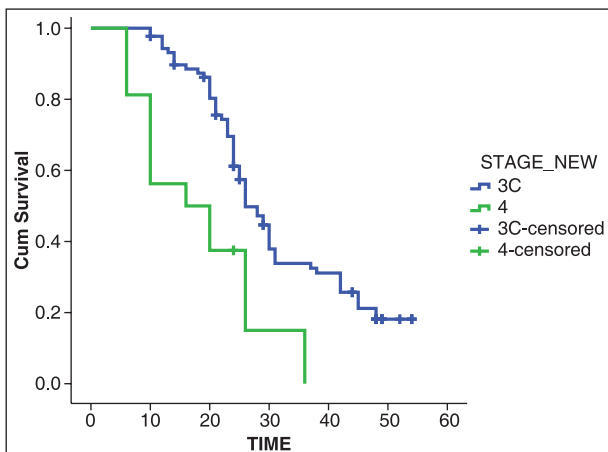

Figure 3: Overall survival in months (stage)

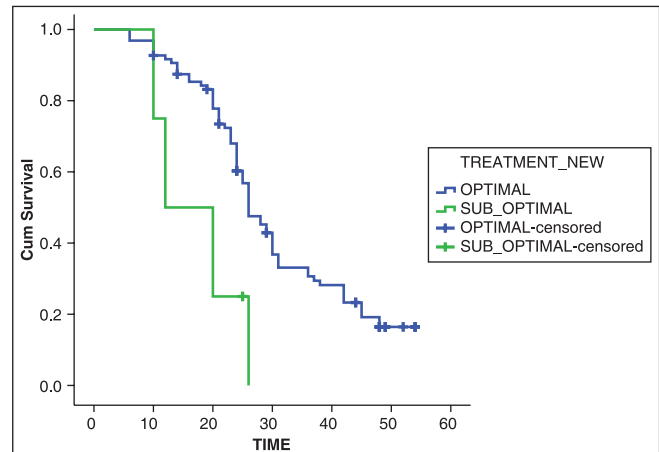

Figure 4: Overall survival in months (degree of debulking)

Table 3: Comparison table

Name of study	Type of study	Number of patients		PFS (months)		OS (months)	
		PDS	IDS	PDS	IDS	PDS	IDS
Morice <i>et al.</i> ^[22] (24 months follow-up)	Prospective trial with historic control (case control study)	34	34	14	13	26	22
Kumar <i>et al.</i> ^[20] (42 months follow-up)	Prospective RCT	62	66	15	15	42	41
Vergote <i>et al.</i> ^[14] (4.7 years follow-up)	Prospective RCT	336	334	12	12	29	30
MRC CHORUS ^[21] trial	Prospective RCT	276	274	10.3	11.7	22.8	24.5
Present study (48 months follow-up)	Retrospective	X	104	X	18	X	26

PDS – Primary debulking surgery; IDS – Interval debulking surgery; RCT – Randomized controlled trial; OS – Overall survival; PFS – Progression free survival

tolerate postoperative adjuvant chemotherapy. Out of 104 patients who had undergone interval debulking, optimal cytoreduction was achieved in 92.3% of patients in our study. This was consistent with the results of increased optimal cytoreduction rates in patients with interval debulking found by Vergote *et al.* who found that optimal cytoreduction (<1 cm) was higher (80.6%) in patients undergoing interval cytoreduction as compared to primary surgery (41.6%). Similar results were also found in other studies.^[14,20,21] Our patients also had less intraoperative and postoperative complications. Bowel resection and anastomosis was done in only 5.7% and repair of bladder in 3.84%. These findings were similar to the lower incidence of intraoperative morbidity in patients undergoing interval debulking in other studies.^[14,20] OS and PFS in our study was 26 months and 18 months respectively similar to the survival in patients undergoing interval debulking in the study by Vergote *et al.*, Morice *et al.* and CHORUS trials.^[14,21,22] OS in our study was however low when it was compared to the study by Kumar *et al.*^[20] who found an OS of 41 months in patients undergoing IDS. On the other hand PFS was found to be slightly better (18 vs. 15 months). This might be explained due to the initial response to NACT, followed by greater degree of optimal cytoreduction, which reflected on the PFS. On the other hand, poor OS as compared to the PFS might be due to the fact that most of the patients did not receive second line chemotherapy. This was either due to nonaffordability of the second line drugs or poor performance status of these patients at the time of relapse. A comparison between these studies is shown in Table 3. The OS and PFS in our study was found to be affected by degree of debulking, which was also found in other studies.^[14,21-24] We have also found that OS and PFS was significantly less in patients who were stage IV at the time of presentation reflecting the poor long term prognosis of these patients in spite of initial response to chemotherapy.^[25]

CONCLUSION

Our study has shown that NACT is a promising approach in Indian patients with advanced ovarian cancer as a significant

number of patients respond to it leading to increased optimal cytoreduction. This has resulted in comparable survival for patients without increased morbidity and greater percentage of patients being able to undergo optimal cytoreduction.

REFERENCES

1. Wright JD, Herzog TJ, Powell MA. Morbidity of cytoreductive surgery in the elderly. *Am J Obstet Gynecol* 2004;190:1398-400.
2. Michel G, De Iaco P, Castaigne D, el-Hassan MJ, Lobreglio R, Lhommé C, *et al.* Extensive cytoreductive surgery in advanced ovarian carcinoma. *Eur J Gynaecol Oncol* 1997;18:9-15.
3. Hoskins WJ, McGuire WP, Brady MF, Homesley HD, Creasman WT, Berman M, *et al.* The effect of diameter of largest residual disease on survival after primary cytoreductive surgery in patients with suboptimal residual epithelial ovarian carcinoma. *Am J Obstet Gynecol* 1994;170:974-9.
4. Eisenkop SM, Friedman RL, Wang HJ. Complete cytoreductive surgery is feasible and maximizes survival in patients with advanced epithelial ovarian cancer: A prospective study. *Gynecol Oncol* 1998;69:103-8.
5. Guidozzi F, Ball JH. Extensive primary cytoreductive surgery for advanced epithelial ovarian cancer. *Gynecol Oncol* 1994;53:326-30.
6. Shimada M, Kigawa J, Minagawa Y, Irie T, Takahashi M, Terakawa N. Significance of cytoreductive surgery including bowel resection for patients with advanced ovarian cancer. *Am J Clin Oncol* 1999;22:481-4.
7. Donato D, Angelides A, Irani H, Penalver M, Averette H. Infectious complications after gastrointestinal surgery in patients with ovarian carcinoma and malignant ascites. *Gynecol Oncol* 1992;44:40-7.
8. Chi DS, Zivanovic O, Levinson KL, Kolev V, Huh J, Dottino J, *et al.* The incidence of major complications after the performance of extensive upper abdominal surgical procedures during primary cytoreduction of advanced ovarian, tubal, and peritoneal carcinomas. *Gynecol Oncol* 2010;119:38-42.
9. Kayikçioğlu F, Köse MF, Boran N, Caliskan E, Tulunay G. Neoadjuvant chemotherapy or primary surgery in advanced epithelial ovarian carcinoma. *Int J Gynecol Cancer* 2001;11:466-70.
10. Kuhn W, Rutke S, Späthe K, Schmalfeldt B, Florack G, von Hundelshausen B, *et al.* Neoadjuvant chemotherapy followed by tumor debulking prolongs survival for patients with poor prognosis in International Federation of Gynecology and Obstetrics Stage IIIC ovarian carcinoma. *Cancer* 2001;92:2585-91.
11. Ansquer Y, Leblanc E, Clough K, Morice P, Dauplat J, Mathevet P, *et al.* Neoadjuvant chemotherapy for unresectable ovarian carcinoma: A French multicenter study. *Cancer* 2001;91:2329-34.

12. Redman CW, Warwick J, Luesley DM, Varma R, Lawton FG, Blackledge GR. Intervention debulking surgery in advanced epithelial ovarian cancer. *Br J Obstet Gynaecol* 1994;101:142-6.
13. van der Burg ME, van Lent M, Buyse M, Kobienska A, Colombo N, Favalli G, *et al.* The effect of debulking surgery after induction chemotherapy on the prognosis in advanced epithelial ovarian cancer. *Gynecological Cancer Cooperative Group of the European Organization for Research and Treatment of Cancer. N Engl J Med* 1995;332:629-34.
14. Vergote I, Tropé CG, Amant F, Kristensen GB, Ehlen T, Johnson N, *et al.* Neoadjuvant chemotherapy or primary surgery in stage IIIC or IV ovarian cancer. *N Engl J Med* 2010;363:943-53.
15. Comparisons of Age Adjusted Incidence Rates (AAR) of all PBCRs of OVARY (ICD-10: C56). In: *Three Year Report of Population Based Cancer Registries 2009-2011*. Bangalore: NCDIR-NCRP (ICMR) Publication; 2013. p. 56.
16. Heintz AP, Odicino F, Maisonneuve P, Quinn MA, Benedet JL, Creasman WT, *et al.* Carcinoma of the ovary. FIGO 26th annual report on the results of treatment in gynecological cancer. *Int J Gynaecol Obstet* 2006;95:S161-92.
17. Laky B, Janda M, Bauer J, Vavra C, Cleghorn G, Obermair A. Malnutrition among gynaecological cancer patients. *Eur J Clin Nutr* 2007;61:642-6.
18. Chellan R, Paul L. Prevalence of iron-deficiency anaemia in India: Results from a large nationwide survey. *J Popul Soc Stud* 2010;19:59-80.
19. Di Maio M, Pisano C, Tambaro R, Greggi S, Casella G, Laurelli G, *et al.* The prognostic role of pre-chemotherapy hemoglobin level in patients with ovarian cancer. *Front Biosci* 2006;11:1585-90.
20. Kumar L, Hariprasad R, Kumar S, Bhatla N, Thulkar S, Shukla NK. Neo-adjuvant chemotherapy in advanced epithelial ovarian cancer (EOC): A prospective, randomized study. *Indian J Med Paediatr Oncol* 2009;30:15.
21. Kehoe S, Hook J, Nankivell M, Gordon CJ, Henry CK, Tito L, *et al.* Chemotherapy or Upfront Surgery for Newly Diagnosed Advanced Ovarian Cancer: Results from the MRC CHORUS Trial 2013 ASCO Annual Meeting. Abstract 5500. Presented; June 1, 2013.
22. Morice P, Brehier-Ollive D, Rey A, Atallah D, Lhommé C, Pautier P, *et al.* Results of interval debulking surgery in advanced stage ovarian cancer: An exposed-non-exposed study. *Ann Oncol* 2003;14:74-7.
23. Bristow RE, Tomacruz RS, Armstrong DK, Trimble EL, Montz FJ. Survival effect of maximal cytoreductive surgery for advanced ovarian carcinoma during the platinum era: A meta-analysis. *J Clin Oncol* 2002;20:1248-59.
24. du Bois A, Reuss A, Pujade-Lauraine E, Harter P, Ray-Coquard I, Pfisterer J. Role of surgical outcome as prognostic factor in advanced epithelial ovarian cancer: A combined exploratory analysis of 3 prospectively randomized phase 3 multicenter trials: By the Arbeitsgemeinschaft Gynaekologische Onkologie Studiengruppe Ovarialkarzinom (AGO-OVAR) and the Groupe d'Investigateurs Nationaux Pour les Etudes des Cancers de l'Ovaire (GINECO). *Cancer* 2009;115:1234-44.
25. Bonnefoi H, A'Hern RP, Fisher C, Macfarlane V, Barton D, Blake P, *et al.* Natural history of stage IV epithelial ovarian cancer. *J Clin Oncol* 1999;17:767-75.

How to cite this article: Baruah U, Barmon D, Katakai AC, Deka P, Hazarika M, Saikia BJ. Neoadjuvant chemotherapy in advanced epithelial ovarian cancer: A survival study. *Indian J Med Paediatr Oncol* 2015;36:38-42.

Source of Support: Nil, **Conflict of Interest:** None declared.