

Endometrial stromal sarcoma: A review of the literature

Geetha Puliyaath,

M. Krishnan Nair¹

Department of Obstetrics and Gynaecology, SUT Academy of Medical Sciences, Trivandrum, ¹SUT Institute of Oncology, Pattom, Trivandrum, Kerala, India

Address for correspondence:

Dr. Geetha Puliyaath,
Department of Obstetrics and Gynaecology, SUT Academy of Medical Sciences, Vattappara, Vencode, Trivandrum - 695 028, Kerala, India.
E-mail: pgeetha98@yahoo.co.in

ABSTRACT

Endometrial stromal sarcomas are rare malignant tumors of the uterus, and most of the information available in literature is based on small series or case reports. A proper preoperative diagnosis is difficult and in most cases the diagnosis is confirmed after hysterectomy for a presumed benign disease. Endometrial sampling, ultrasound, and magnetic resonance imaging can provide diagnostic clues. Total hysterectomy with bilateral salpingo-oophorectomy is the main line of management and for early disease complete cure is a reality. Ovarian conservation may be possible in young women with early stage disease and the role of lymphadenectomy is controversial. Adjuvant hormone therapy in the form of progesterone, gonadotropinreleasing hormone analogues, and aromatase inhibitors are found to be effective in preventing recurrences. Hormone therapy, radiotherapy and surgical excision of the metastasis are recommended for recurrences.

Key words: Endometrial stromal sarcoma, malignant uterine tumor, uterine sarcoma

INTRODUCTION

Endometrial stromal sarcomas (ESS) are very rare malignant tumors that make around 0.2% of all uterine malignancies. They resemble endometrial stromal cells in the proliferative stage. The annual incidence of ESS is 1–2 per million women. Compared to other uterine malignancies, ESS affects younger women and the mean age is 42 to 58 years.^[1] They account for less than 10% of the uterine mesenchymal neoplasm and 10 to 25% of affected women are premenopausal.^[1] ESS is an indolent tumor with local recurrences and distant metastasis can occur even 20 years after initial diagnosis.

Cytogenetics

The origin and biology of stromal sarcomas are poorly understood. Recently, a specific translocation t(7;17) (p15;q21) with involvement of two zinc finger genes juxtaposed with another zinc finger protein 1 and joint juxtaposed with another Zinc protein 1 was described in most of the ESS.^[2] There is a relation between chromosomal aberrations and endometrial sarcomas.

Chromosomal deletion on 7p was the most common finding (55.6%) in ESS and may play a role in tumor development and progression.^[3] These tumors are diploid with a low S-phase fraction.^[1]

PATHOLOGY

The pathogenesis of ESS is unknown, but exposure to tamoxifen, unopposed estrogens, and conditions such as polycystic disease of ovary are implicated.^[4] In the latest 2003 WHO classification, endometrial stromal tumors are divided into (a) endometrial stromal nodule (ESN). (b) Low-grade endometrial stromal sarcoma (LGESS) or ESS. (c) Undifferentiated endometrial or uterine sarcoma (UES). In this classification the differentiation between low-grade and undifferentiated tumors is not made on mitotic count but on the basis of nuclear pleomorphism and necrosis. The features of these tumors are described below in the following Table 1 and Figure 1.

The traditional classification of ESS into low-grade and high-grade categories has fallen out of favor, and high-grade tumors without recognizable evidence of a definite endometrial stromal phenotype are now termed undifferentiated endometrial sarcomas (UES) instead of high-grade ESS. UES represents a high-grade sarcoma that lacks specific differentiation and bears no histological resemblance to endometrial stroma and therefore the term ESS is now considered best restricted to neoplasm that are formally referred to as low-grade ESS. Therefore, in the

Access this article online

Quick Response Code:



Website:
www.ijmpo.org

DOI:
10.4103/0971-5851.96960

Table 1: The 2003 classification of endometrial stromal tumors^[1]

Classification	Type	Histopathology
a	Endometrial stromal nodule	Well circumscribed, soft, nonencapsulated neoplasm. Tan to yellow cut surface M/E-non infiltrating border Lobulated or finger like projections into the myometrium that are less than 3 mm and less than 3 in number No vascular invasion
b	Low-grade endometrial stromal sarcoma or endometrial stromal sarcoma	Irregular nodular growth involving the endometrium with varying degrees of permeation to myometrium including worm like plugs of tumor that fill the myometrial veins often extending to parametrial veins Proliferation of uniformly small cells closely resembling those of endometrial stroma in the proliferative stage. The cells have scanty cytoplasm, oval to round nuclei, and inconspicuous nucleoli. Significant atypia and pleomorphism are absent. Mitotic activity is usually less than 5/10 high-power fields [Figure 1]
c	Undifferentiated endometrial/uterine sarcoma	Polypoid, fleshy, grey to yellow endometrial masses and often show prominent hemorrhage and necrosis Marked cellular atypia and abundant mitotic activity, often including atypical forms They lack the typical growth pattern and vascularity of low grade ESS and displace the myometrium in contrast to the infiltrative pattern of low-grade ESS They resemble the sarcomatous component of carcino sarcoma

ESS - Endometrial stromal sarcoma

review article ESS is used for previous LGESS and UES is used for previous high-grade endometrial stromal sarcoma (HGESS). Since myometrial and vascular invasion are the two features that help us to differentiate ESS from ESN and the UES resembles the sarcomatous component of carcino sarcoma, extensive sampling of the tissues is required for confirmation of diagnosis.^[5]

DIAGNOSIS

The usual clinical presentation of ESS is abnormal uterine bleeding that occurs in about 90% of women and 70% cases show uterine enlargement. They can present with pelvic pain and dysmenorrhoea. An asymptomatic ESS occurs in 25% individuals. About 30 to 50% of the ESS

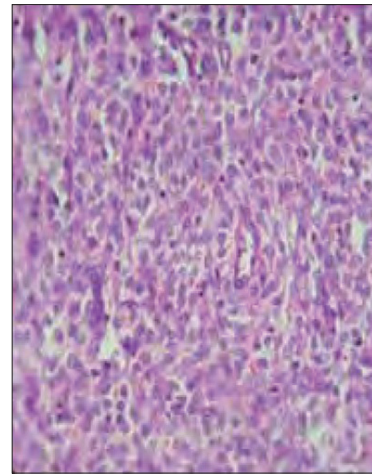

Figure 1: Endometrial stromal sarcoma uniform oval or spindle shaped neoplastic cells invading myometrium

has extra uterine spread at the time of the diagnosis.^[1] Although the main tumor mass is almost always intramyometrial, most ESS involve the endometrium and uterine curettage may be helpful in preoperative diagnosis.^[6,7] However, when the lesion is completely within the myometrium, the scrapings may not be helpful. Due to the great similarity of ESS with normal endometrium, it may be impossible to diagnose it with certainty on curettage fragments, and the definitive diagnosis can be made only on a hysterectomy specimen. Rarely ESS is initially present at an extra uterine site, most commonly the ovary. It can be a primary or metastatic lesion often from an occult tumor of the endometrium or from a previously undiagnosed case where a hysterectomy was done for a benign leiomyoma of the uterus.

Radiology

Ultrasound imaging is not reliable and can lead for the incorrect diagnosis of adenomyosis or uterine leiomyoma. Trans vaginal color Doppler shows low impedance flow compared to other benign tumors. Magnetic resonance imaging can be useful for a preoperative diagnosis. The important imaging feature that suggests ESS is the presence of bands of low-signal intensity within the area of myometrial invasion. This is due to the worm-like permeation of tumor cells into the myometrium. Another feature is continuous extension of the lesion into the adjacent structures along the vessels, fallopian tubes, ligaments, and the ovaries.^[8,9]

Immunohistochemistry

Immunohistochemistry will help in the detection of tumor markers specific for ESS. CD10 is a cell-surface neutral endopeptidase, seen originally on immature lymphoid cells. Recently, CD10 expression has been shown in several nonhematopoietic neoplasm, including endometrial stromal sarcomas. Strong and/or diffuse positivity for CD10 is

found in ESS, which are helpful in distinguishing these tumors from histological mimics like cellular leiomyoma that are generally negative.^[10] However, literature search did not show the utility of CD10 for a preoperative diagnosis. Immunomarkers such as desmin, h-caldesmon, oxytocin receptors, CD10, and inhibin are useful in distinguishing cellular leiomyoma. They express h-caldesmon, desmin, and oxytocin receptors while CD10 and inhibin expression is a feature of ESS.^[11] ESS is almost always positive for both estrogen and progesterone receptors.

Differential diagnosis

This includes several soft-tissue neoplasms demonstrating arborizing vasculature, highly cellular leiomyoma, cellular endometrial polyp, low-grade mullarian adenocarcinoma, and adenomyosis.^[3] Extra genital ESS may be confused with gastrointestinal stromal tumors, hemangiopericytoma, lymphangiomyomatosis, or mesenchymal cystic hamartoma of the lung.^[12,13] ESS of the ovary is difficult to distinguish from sex-cord stromal tumors.

Prognostic factors

The prognosis is primarily dependent on the stage of the disease at the time of detection. The International Federation of Gynecology and Obstetrics (FIGO) staging [Table 2] for uterine sarcoma is used to stage ESS.^[14]

Prognostic factors are still controversial. Clinical factors such as age, race, parity, menopausal status, and pathological factors including tumor size, tumor stage, nuclear atypia, mitotic activity, tumor necrosis, lymphovascular space invasion, DNA ploidy proliferative activity, and expression of hormone receptors have been explored with varying outcomes. In multivariate analysis, older patients (age more than 50 years), black race, advanced stage, lack of primary surgery, nodal metastasis, high mitotic count more than 5 per 10 high-power fields, CD10 negative or low expression and lack of estrogen and progesterone receptors were independent prognostic factors for poor survival.^[15,16] ESS and UES represent two distinct clinical entities and tumor's classification may be the most important prognostic factor.^[7] However, ESS has a better life expectancy than other sarcomas.

Treatment

As for other sarcomas surgery is the most effective treatment for ESS. The efficacy of adjuvant therapy is not proven.

Surgery

Survival in patients with UES (previously called high-grade endometrial stromal sarcoma) appears to be related to the extent of residual disease after initial surgery and would suggest the necessity for aggressive cytoreduction as a main

Table 2: FIGO staging for uterine sarcomas (2009)

Stage definition	
Leiomyosarcomas and endometrial stromal sarcomas*	
I	Tumor limited to uterus
IA	Less than or equal to 5 cm
IB	More than 5 cm
II	Tumor extends beyond the uterus, within the pelvis
IIA	Adnexal involvement
IIB	Involvement of other pelvic tissues
III	Tumor invades abdominal tissues (not just protruding into the abdomen)
IIIA	One site
IIIB ₁	More than one site
IIIC	Metastasis to pelvic and/or para-aortic lymph nodes
IV	
IVA	Tumor invades bladder and/or rectum
IVB	Distant metastasis
Adenosarcomas	
I	Tumor limited to uterus
IA	Tumor limited to endometrium and endocervix with no myometrial invasion
IB	Less than or equal to half myometrial invasion
IC	More than half myometrial invasion
II	Tumor extends beyond the uterus, within the pelvis
IIA	Adnexal involvement
IIB	Tumor extends to extrauterine pelvic tissue
III	Tumor invades abdominal tissues (not just protruding into the abdomen)
IIIA	One site
IIIB	More than one site
IIIC	Metastasis to pelvic and/or para-aortic lymph nodes
IV	
IVA	Tumor invades bladder and/or rectum
IVB	Distant metastasis
Carcinosarcomas	
	Carcinosarcomas should be staged as carcinoma of the endometrium

*Note: Simultaneous endometrial stromal sarcomas of the uterine corpus and ovary/pelvis in association with ovarian/pelvic endometriosis should be classified as independent primary tumors

modality of treatment. However, the role of debulking surgery for ESS (formally known as "low-grade ESS") remains unclear.^[17] Immunohistochemical studies indicate a rich expression of estrogen and progesterone receptors (ER and PgR), and evidence shows that these tumors are hormonally responsive. Therefore, the standard surgical treatment considered total hysterectomy, with bilateral salpingo-oophorectomy, and hormone replacement therapy is contraindicated postoperatively.^[18,19] However, various studies have shown bilateral salpingo-oophorectomy did not appear to affect time for recurrence or overall survival in stage-I ESS.^[20-24] Considering the adverse effects of early surgical menopause, retention of ovarian function may be an option for premenopausal women with stage-I ESS.^[25] In

all other stages, total hysterectomy with bilateral salpingo-oophorectomy is recommended. There is a high rate of lymph node involvement reported in ESS. One study by Chan *et al.* showed nearly 10% of those who underwent lymph node dissection had nodal metastases, and they recommend lymphadenectomy for both prognostic and treatment purposes of ESS.^[24] In addition, patients with positive nodal metastasis at the time of lymphadenectomy had significantly poorer survival (35.3%) compared with those with negative nodes (80.1%). Other studies also showed a higher rate of lymph node involvement in ESS.^[26-29] Therefore, lymph node dissection clearly provides prognostic information and treatment guidance; however, the potential therapeutic value of lymph node dissection remains to be determined.

Adjuvant therapy

For stage-I ESS, only postoperative observation is required. Hormone therapy may be an option in stage II to IV/ recurrence/unresectable tumors' postoperative hormone therapy with or without tumor directed radiotherapy (RT) [Figure 2].^[30]

Hormone therapy

Hormone therapy has shown to be effective in ESS because of estrogen and progesterone receptors in it. Hormones include megestrol/medroxy progesterone, gonadotropin releasing hormone (GnRH) analogues, and aromatase inhibitors.^[30] The mechanism of action of progestins is to bind progesterone receptors and down regulate gene transcription leading to decreased endometrial gland and stromal proliferation. GnRH agonists down regulate GnRH receptors in the anterior pituitary leading to a hypoestrogenic state. Estrogen deprivation is most specifically achieved using inhibitors that block the last stage in the biosynthetic sequence, that is, the conversion of androgens to estrogens by the aromatase enzyme. The new generation aromatase inhibitors such as letrozole, when given orally, inhibits peripheral aromatase and causes a marked reduction in circulating estrogens. ESS shows expression of aromatase enzyme and aromatase inhibitors such as letrozole and anastrozole can be used as adjuvant treatment.^[31] Many case reports showed a disease free period of more than 10 years was obtained when treated with aromatase inhibitors after initial surgery.^[32,33] In a

study by Chu and colleagues, 75% of patients with stage-I disease did not recur if treated with adjuvant megestrol compared to 29% of similarly staged patients who did not receive adjuvant megestrol.^[34] They recommend adjuvant megestrol 160 mg daily. Monthly intramuscular injections of leuprolide 7.5 mg can be given either alone or in combination with progesterone. The effective duration of preventive hormonal therapy is still undetermined. Various factors have been shown to influence hormone responsiveness. These are concentration of the sex steroid receptor, and relative expression of the progesterone receptor (PR) isoforms (PR-A and PR-B). The receptor concentration and the predominant isoform may vary in ESS originating in the uterus versus extra uterine sites, such as to make the latter less hormone responsive.^[35-38] Tamoxifen, as well as hormonal replacement therapy containing estrogens are contraindicated in patients after treatment of ESS.^[17,39-41] Advanced/metastatic ESS also can be treated with antioestrogen therapy, with an aromatase inhibitor or progestagen.^[18] Maluf FC and Petal S suggest a dose of 2.5 mg letrozole daily for recurrent cases of ESS.^[42] Due to the rarity of ESS, it is difficult to conduct prospective randomized clinical trials for determining the optimal treatment regimen. Treatment has been defined by the experience gained from retrospective case series and case reports.

Radiotherapy

RT in the form of brachytherapy with or without pelvic radiation can be used as adjuvant therapy. This will be useful for control of local recurrences but with limited effect on surveillance.^[29,30] It is not recommended routinely in FIGO stage-I and stage-II disease. However, radiotherapy can be considered for advanced or recurrent cases.^[18,43]

Recurrent disease

Recurrences develop in one-third to one-half of patients with ESS and usually are limited to the pelvis and lower genital tract. Distant metastasis to lungs may occur after several years.^[44,45] A growth stimulus by estrogens on residual tumor cells may contribute to recurrence. After oophorectomy, estrogens produced by peripheral tissues or exogenous administration in the form of hormone replacement therapy may be a reason for recurrences.^[46] There is currently no standard therapy for patients with recurrent disease. Recurrent ESS has been treated with hormone therapy, radiation, surgical re-excision, or a combination of these modalities.^[47] There are few case reports where the recurrent ESS was treated with etoposide, cyclophosphamide, and doxorubicin.^[48] Even though chemotherapy is a mode of treatment in undifferentiated endometrial sarcoma, data supporting their efficiency in the case of recurrence of ESS are limited.

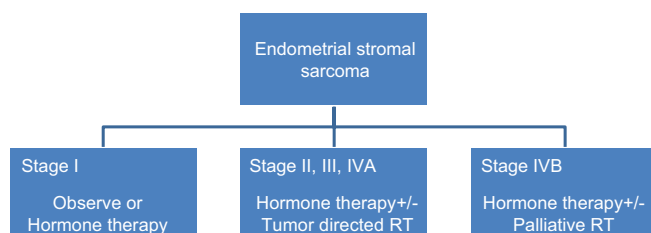

Figure 2: Adjuvant therapy

Follow-up and survival rates

At FIGO stage I, the 5-year survival rate for ESS is 54% to nearly 100% and at stage-II it is 30%. For advanced disease (stage III and IV) the survival is only 11%. As these tumors have a tendency for late recurrence, long-term follow up is essential. It shall be once in 3 months for the first year and half-yearly for next 4 years. Thereafter annual follow up is recommended. Because of concern about radiation exposure, frequent routine asymptomatic surveillance imaging is not recommended after primary treatment.^[29] The relapse free survival depends on the tumor stage, myometrial invasion, adjuvant treatment, and bilateral salpingo-oophorectomy.^[49,50]

CONCLUSION

ESS is a rare uterine tumor. Because of the large variation in pathologic characteristics, combined with scarcity of patients, there is insufficient information about an optimal management. Study on prognostic factors is also not satisfactory. Hormone therapy is a new promising adjuvant treatment modality. Multianalysis from a large group of patients is necessary for predicting prognosis and to define proper treatment of endometrial stromal sarcoma.

REFERENCES

- Tavassoli FA, Devilee P. WHO Classification of Pathology and genetics of tumours of the breast and female genital organs. In: Tavassoli FA, Devilee P, editors, Lyon, France: IARC Press; 2003. p. 233-6.
- Micci F, Panagopoulos I, Bjerkehagen B, Heim S. Consistent rearrangement of chromosomal band 6p21 with generation of fusion genes JAZF1/PHF1 and EPC1/PHF1 in endometrial stromal sarcoma. *Cancer Res* 2006;66:107-12.
- Halbwed I, Ullmann R, Kremser ML, Man YG, Moud NI, Lax S, *et al.* Chromosomal alterations in low-grade endometrial stromal sarcoma and undifferentiated endometrial sarcoma as detected by comparative genomic hybridization. *Gynecol Oncol* 2005;2:582-7.
- Cohen I. Endometrial pathologies associated with postmenopausal tamoxifen treatment. *Gynecol Oncol* 2004;2:256-66.
- Nicolas ML, Cathro HP, Kerr SE, Stelow EB. Cytomorphologic features of low-grade endometrial stromal sarcoma. *AJR Am J Clin Pathol* 2007;128:265-71.
- Ganjoei TA, Behtash N, Shariat M, Low AM. Grade endometrial stromal sarcoma of uterine corpus: A clinicopathological and survey study in 14 cases. *World J Surg Oncol* 2006;4:50.
- Jin Y, Pan L, Wang X, Dai Z, Huang H, Guo L, *et al.* Clinical characteristics of endometrial stromal sarcoma from an academic medical hospital in China. *Int J Gynecol Cancer* 2010;20:1535-9.
- Toprak U, Paaolu E, Karademir MA, Gülbay M. Sonographic, CT, and MRI findings of endometrial stromal sarcoma located in the myometrium and associated with peritoneal inclusion cyst. *AJR Am J Roentgenol* 2004;182:1531-3.
- Oliva E, Clement B, Young RH. Endometrial stromal tumours: An update on a group of tumours with a protean phenotype. *Adv Anat Pathol* 2000;7:257-81.
- Chu PG, Arber DA, Weiss LM, Chang KL. Utility of CD10 in distinguishing between endometrial stromal sarcoma and uterine smooth muscle tumors: An immunohistochemical comparison of 34 cases. *Mod Pathol* 2001;14:465-71.
- Zhu XQ, Shi YF, Cheng X, Zhao CL, Wu YZ. Detail immunohistochemical markers in differential diagnosis of endometrial stromal sarcoma and cellular leiomyoma. *Gynaecol Oncol* 2004;92:71-9.
- Agoff SN, Grieco VS, Garcia R, Gown AM. Immunohistochemical distinction of endometrial stromal sarcoma and cellular leiomyoma. *Appl Immunohistochem Mol Morphol* 2001;9:164-9.
- Sumathi VP, McCluggage WG. CD 10 is useful in demonstrating endometrial stroma at ectopic sites and in confirming a diagnosis of endometriosis. *J Clin Pathol* 2002;55:391-2.
- D'Angelo E, Prat J. Uterine sarcomas: A review. *Gynecol Oncol* 2010;116:131-9.
- Lai CH, Wu YC, Wu TI, Hsueh S, Chou HH, Chang TC. Prognostic factors and long term outcome for uterine endometrial stromal sarcoma. *J Clin Oncol* 2005;23:9057.
- Chan JK, Kawar NM, Shin JY, Osann K, Chen LM, Powell CB, *et al.* Endometrial stromal sarcoma: A population based analysis. *Br J Cancer* 2008;99:1210-5.
- Leath CA 3rd, Huh WK, Hyde J Jr, Cohn DE, Resnick KE, Taylor NP, *et al.* A multi-institutional review of outcomes of endometrial stromal sarcoma. *Gynecol Oncol* 2007;105:630-4.
- Grimer R, Judson I, Peake D, Seddon B. Guidelines for the management of soft tissue sarcomas. *Sarcoma* 2010;2010:506182.
- Gadducci A, Cosio S, Romanini A, Genazzani AR. The management of patients with uterine sarcoma: A debated clinical challenge. *Crit Rev Oncol Hematol* 2008;65:129-42.
- Li AJ, Giuntoli RL 2nd, Drake R, Byun SY, Rojas F, Barbuto D, *et al.* Ovarian preservation in stage I low-grade endometrial stromal sarcomas. *Obstet Gynecol* 2005;106:1304-8.
- Amant F, De Knijf A, Van Calster B, Leunen K, Neven P, Berteloot P, *et al.* Clinical study investigating the role of lymphadenectomy, surgical castration, and adjuvant hormonal treatment in endometrial stromal sarcoma. *Br J Cancer* 2007;97:1194-9.
- Gadducci A, Sartori E, Landoni F, Zola P, Maggino T, Urgesi A, *et al.* Endometrial stromal sarcoma: Analysis of treatment failures and survival. *Gynecol Oncol* 1996;63:247-53.
- Chu MC, Mor G, Lim C, Zheng W, Parkash V, Schwartz PE. Low-grade endometrial stromal sarcoma: Hormonal aspects. *Gynecol Oncol* 2003;90:170-6.
- Chan JK, Kawar NM, Shin JY, Osann K, Chen LM, Powell CB, *et al.* Endometrial stromal sarcoma: A population-based analysis. *Br J Cancer* 2008;99:1210-5.
- Li AJ, Giuntoli RL 2nd, Drake R, Byun SY, Rojas F, Barbuto D, *et al.* Ovarian preservation in stage I low-grade endometrial stromal sarcomas. *Am J Obstet Gynecol* 2005;106:1304-8.
- Goff BA, Rice LW, Fleischhacker D, Muntz HG, Falkenberry SS, Nikrui N, *et al.* Uterine leiomyosarcoma and endometrial stromal sarcoma: Lymph node metastases and sites of recurrence. *Gynecol Oncol* 1993;50:105-9.
- Reich O, Winter R, Regauer S. Should lymphadenectomy be performed in patients with endometrial stromal sarcoma? *Gynecol Oncol* 2005;97:982; author reply 982-3.
- Riopel J, Plante M, Renaud MC, Roy M, Têtu B. Lymph node metastases in low-grade endometrial stromal sarcoma. *Gynecol Oncol* 2005;96:402-6.
- Shah JP. Lymphadenectomy and ovarian preservation in low-grade endometrial stromal sarcoma. *Obstet Gynecol* 2008;112:1102-8.
- NCCN clinical practice guidelines in oncology. Soft tissue sarcoma. Version 2. 2011. National Comprehensive Cancer Network, Inc.;2011.
- Reich O, Regauer S. Aromatase expression in low-grade endometrial stromal sarcomas: An immunohistochemical study. *Mod Pathol* 2004;17:104-8.

32. Spano JP, Soria JC, Kambouchner M, Piperno-Neuman S, Morin F, Morere JF, *et al.* Long-term survival of patients given hormonal therapy for metastatic endometrial stromal sarcoma. *Med Oncol* 2003;20:87-93.
33. Alkasi O, Meinhold-Heerlein I, Zaki R, Fasching P, Maass N, Jonat W, *et al.* Long-term disease-free survival after hormonal therapy of a patient with recurrent low grade endometrial stromal sarcoma: A case report. *Arch GynecolObstet* 2009;279:57-60.
34. Chu MC, Chu, Mor G, Lim C, Zheng W, Prakash V, Schwart PE. Low-grade endometrial stromal sarcoma: Hormonal aspects. *Gynaec Oncol* 2003; 90:170-6.
35. Navarro D, Cabrera JJ, León L, Chirino R, Fernández L, López A, *et al.* Endometrial stromal sarcoma expression of estrogen receptors, progesterone receptors and estrogen-induced spr27 (24K) suggests hormone responsiveness. *J Steroid Biochem Mol Biol* 1992;41:589-96.
36. Reich O, Regauer S. Hormonal therapy of endometrial stromal sarcoma. *Curr Opin Oncol* 2007;19:347-52.
37. Garg G, Awoniyi O, Awonuga, Eugene P, Toy. Primary extrauterine endometrial stromal sarcoma: Response to hormone therapy. *Rare Tumors* 2009;1:2.
38. Linder T, Pink D, Kretschmar A. Hormone treatment of endometrial stromal sarcomas: A possible indication for aromatase inhibitors. *J Clin Oncol* 2005;23(Suppl):9057.
39. Pink D, Lindner T, Mrozek A. Harm or benefit of hormonal treatment in metastatic low-grade endometrial stromal sarcoma: Single center experience with 10 cases and review of the literature. *Gynecol Oncol* 2006;1013:464-9.
40. Casali PG, Blay JY. Soft tissue sarcomas: ESMO clinical practice guidelines for diagnosis, treatment and follow-up. *Ann Oncol* 2010;21:198-203.
41. Reich O, Regauer S. Estrogen replacement therapy and tamoxifen are contraindicated in patients with endometrial stromal sarcoma. *Gynecol Oncol* 2006;102:413-4.
42. Maluf FC, Sabbatini P, Schwartz L, Xia J, Aghajanian C. Endometrial stromal sarcoma: Objective response to letrozole. *Gynaec Oncol* 2001;82:384-8.
43. Weitmann HD, Knocke TM, Kucera H, Pötter R. Radiation therapy in the treatment of stromal sarcoma. *Int J Radiat Oncol Biol Phys* 2001;41:739-48.
44. Reich O, Nogales FF, Regauer S. Gonadotropin-releasing hormone receptor expression in endometrial stromal sarcomas: An immunohistochemical study. *Mod Pathol* 2005;18:573-6.
45. Kim GY, Sung P, Han J, Park JO, Lee KS. Pulmonary metastases of uterine endometrial stromal sarcoma: Diffuse micronodular and ground glass opacities: A case report. *J Korean Med Sci* 2004;19:901-3.
46. Ihnen M, Mahner S, Jänicke F, Schwarz J. Current treatment options in uterine endometrial stromal sarcoma: Report of a case and review of the literature. *Int J Gynecol Cancer* 2007;17:957-63.
47. Dupont NC, DiSaia PJ. Recurrent endometrial stromal sarcoma: Treatment with a progestin and gonadotropin releasing hormone agonist. *Sarcoma* 2010;2010:353679.
48. Lin YC, Kudelka AP, Tresukosol D, Malpica A, Carrasco CH, Lawrence DD, *et al.* Prolonged stabilization of progressive endometrial stromal sarcoma with prolonged oral etoposide therapy. *Gynecol Oncol* 1995;58:262-5.
49. Malouf GG, Duclos J, Rey A, Duvillard P, Lazar V, Haie-Meder C, *et al.* Impact of adjuvant treatment modalities on the management of patients with stages I-II endometrial stromal sarcoma. *Ann Oncol* 2010;21:2102-6.
50. Bodner K, Adler BB, Obermair A, Windbichler G, Petru E, Mayerhofer S, *et al.* Prognostic parameters in endometrial stromal sarcoma: A clinicopathologic study in 31 patients. *Gynecol Oncol* 2001;81:160S-5S.

How to cite this article: Puliyath G, Nair MK. Endometrial stromal sarcoma: A review of the literature. *Indian J Med Paediatr Oncol* 2012;33:1-6.

Source of Support: Nil, **Conflict of Interest:** None declared.

Announcement

Android App



Download
**Android
application**

FREE

A free application to browse and search the journal's content is now available for Android based mobiles and devices. The application provides "Table of Contents" of the latest issues, which are stored on the device for future offline browsing. Internet connection is required to access the back issues and search facility. The application is compatible with all the versions of Android. The application can be downloaded from <https://market.android.com/details?id=comm.app.medknow>. For suggestions and comments do write back to us.