

Fourth ventricular meningioma in an adult: Case report and review of the literature

Rajendra Shrestha, Zhang Yue-Kang, You Chao

Department of Neurosurgery, West China Hospital, Sichuan University, 37 Guo Xue Xiang, Wuhou District, Chengdu, China

ABSTRACT

Meningiomas are one of the most common clinical entities in everyday neurosurgical practice. Most meningiomas are extra-axial dural-based lesions. They typically occur along intradural venous sinuses, at the confluences of multiple cranial sutures and also others sites where arachnoid granulations and arachnoid cell rests occur. Most of these tumors also do occur within the lateral ventricles than third ventricle but they are exceptional in fourth ventricle thought to arise from the choroid plexus without dural attachment. Here we present two cases of fourth ventricle meningiomas.

Key words: Fourth ventricle, meningioma, surgery

INTRODUCTION

Meningiomas are the most common nonglial primary brain tumor and the most common intracranial extraaxial neoplasm. They account for 14.3%–19% of all primary intracranial tumors.^[1] Intraventricular meningiomas are rare, representing 0.5%–3% of all intracranial meningiomas. Among them, it finds 80% in lateral ventricles, 15% in the third ventricle, and 5% in the fourth ventricle.^[2] They are basically adult tumors and are roughly twice as common in women as men (1.8:1). Although there are numerous case reports of meningioma in the literature, but fourth ventricles meningiomas are rare. Here, we reviewed the literature with fourth ventricle meningioma.

CASE REPORTS

Case 1

A 56-year-old male was presented with unsteady gait for 6 months and history of progressive headache and dizziness for 1 year. Pain was not serious initially, but it was radiated from right scalp into right face and eye,

accompanied with neck stiffness, double vision. The physical examination disclosed obesity, and the neurologic evaluation did not reveal any impairment. A magnetic resonance imaging (MRI) scan showed an enhancing well-defined (3.7×3.3×3.3) lesion within the fourth ventricle with mild hydrocephalus [Figures 1a and b]. A midline posterior fossa craniotomy was performed, and a microsurgical total resection was achieved. No attachment to the fourth ventricle wall was clearly identified. The postoperative course was uneventful. No adjuvant therapy was done. A postoperative MRI revealed no evidence of residual tumor [Figures 2a and b].

Case 2

A 62-year old right-handed man presented with headache, dizziness for one year. It was aggravated with unsteady gait for 6 months. The physical examination disclosed obesity, and the neurologic evaluation revealed cerebellar function test abnormality. An MRI scan showed an enhancing mass lesion in the fourth ventricle [Figures 3a and b]. A midline posterior fossa craniotomy was achieved and tumor was resected in total. Post operatively patient was managed in the intensive care unit. Histopathological examination confirmed fourth ventricle fibroblastic meningioma [Figure 4]. The postoperative period was uneventful.

DISCUSSION

Even, meningioma is a common tumor of the central nervous system in adults; fourth ventricle meningioma (FVM) was first described and surgically removed

Access this article online	
Quick Response Code:	Website: www.ijns.in
	DOI: 10.4103/2277-9167.102294

Address for correspondence: Prof. You Chao, Department of Neurosurgery, West China Hospital, Sichuan University, 37 Guo Xue Xiang, Wuhou District, Chengdu 610041, China. E-mail: youchaowch@gmail.com

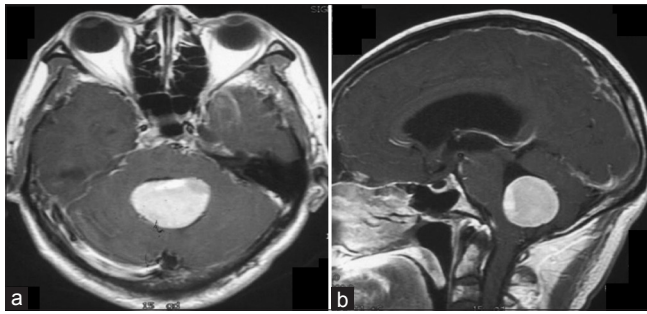

Figure 1: Case 1 (a) axial and (b) sagittal T1-weighted contrast-enhanced MRI show an intense enhancement of a well-defined rounded mass in the fourth ventricle with homogenous signal

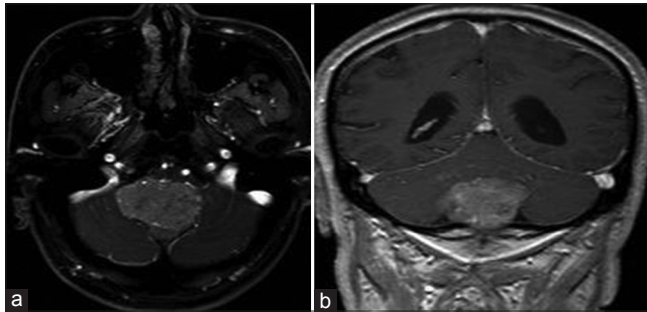

Figure 3: Case 2 (a) axial and (b) coronal T1-weighted contrast-enhanced MRI show an intense enhancement of rounded mass in the fourth ventricle with heterogeneous intermediate signal

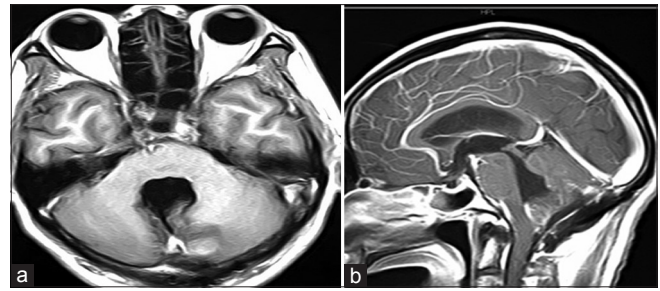

Figure 2: Case 1—Postoperative (a) axial and (b) sagittal T1-weighted contrast enhanced MRI images show fourth ventricle without any sign of tumor residual and recurrence

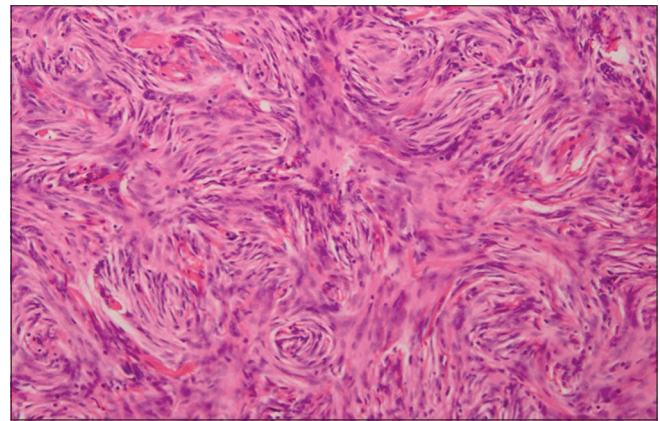

Figure 4: Case 2—Histopathological examination showing a well differentiated meningioma with lobulated pattern, whorls and no signs of anaplasia (Haematoxylin and Eosin x200)

by Sachs in 1983.^[3-9] Intraventricular meningiomas (IVM) mainly occurs in the lateral ventricles but rarely located strictly within the fourth ventricle. It sometime remains asymptomatic throughout the patient's life. In 1963, Abraham and chandy^[10] and later Hoffman *et al.* classified posterior fossa meningiomas without dural attachment as Type I: meningiomas that arise from the choroidal plexus of the fourth ventricle and locate entirely inside ventricular cavity, Type II: meningiomas that arise from the inferior tela choroidea and partially located cerebellar hemisphere, and Type III: meningiomas located within the cisterna magna but not implanted in the duramater. Our both cases represent to the Type I of this classification. To our best knowledge, 30 patients were found to have fourth ventricle meningiomas in the literatures^[3-10] [Table 1]. Among these 30 patients, 7 were younger than 20, and 10 patients over 50 years old. The mean age was 42 years, with a range of 14–72 years. Including our cases, 61% of patients were female (17) and 40% were male (11).

There is no specific clinical feature to the intraventricular located tumor. Headache is most common presentation with raised intracranial pressure. Sometime, intensity of headache may increase with postural change as pendulated tumor leads to CSF flow obstruction. There may be mild papilledema and cerebellar signs such as

ataxia and dysmetria, progressive cognitive changes, early memory loss. Other features including seizures, visual field defects, sensory impairment and motor weakness are attributed to mass effect on surrounding structures. The clinical symptoms are usually progressive with duration of time.^[3-7]

The differential diagnosis for meningioma in fourth ventricle includes arachnoid cysts, epidermoid cysts, dermoid cysts, medulloblastoma, and astrocytoma. It is difficult to differentiate because of the rarity of the tumor and its atypical radiological feature. However, combination of heterogeneous enhancement on MRI, anatomical detail and ill-defined margin with tumor extent, may be useful clues for the prospective diagnosis of meningioma in this location. On CT scan, an arachnoid cyst appears as a smooth, noncalcified, extra-axial, nonenhancing lesion with a density identical to that of CSF. On MRI, the lesion appears sharply demarcated and extra-axial; it displaces or deforms adjacent brain. The cyst has no internal architecture and does not demonstrate significant contrast enhancement. A dermoid cyst appears on CT scan as a clearly demarcated, round, hypodense lesion with foci of calcification. The signal on MRI is determined by the

Table 1: Summary of 4th ventricle meningiomas in the literatures

Cases	Authors	Year	Sex	Age	Pathology	Treatment approach
1	Sachs <i>et al.</i>	1938	F	38	Fibroblastic	Total resection
2	Schaerer and Woolsey <i>et al.</i>	1950	F	42	Fibroblastic	Total resection
3	Vogel and Stevenson <i>et al.</i>	1950	M	65	Meningothelial	Autopsy finding
4	Haas and Ritter <i>et al.</i>	1954	M	41	Fibroblastic	Autopsy finding
5	Hoffman <i>et al.</i>	1970	F	44	Transitional	Total resection
6	Hoffman <i>et al.</i>	1970	F	42	Transitional	Total resection
7	Rodriguez-Carbajal <i>et al.</i>	1974	F	32	Meningothelial	Total resection
8	Rodriguez-Carbajal <i>et al.</i>	1974	F	49	Meningothelial	Sub-total
9	Gokalp <i>et al.</i>	1981	F	30	Psammomatous	Total resection
10	Giromini <i>et al.</i>	1981	F	14	Endotheliomatous	Total resection
11	Tsuboi <i>et al.</i>	1983	F	30	Fibroblastic	Total resection
12	Nagata <i>et al.</i>	1983	F	52	Fibroblastic	Total resection
13	Matsumara <i>et al.</i>	1988	M	62	Fibroblastic	Total resection
14	Ceylan <i>et al.</i>	1992	M	48	Meningothelial	Total resection
15	Lima-de-Freitas <i>et al.</i>	1994	F	32	Meningothelial	Total resection
16	Iseda <i>et al.</i>	1997	F	47	Transitional	Total resection
17	Cummings <i>et al.</i>	1999	M	72	Fibroblastic	Total resection
18	Chaskis <i>et al.</i>	2001	M	72	Fibroblastic	Total resection
19	Akimoto <i>et al.</i>	2001	F	72	Transitional	Total resection
20	Carlotti <i>et al.</i>	2003	F	28	Clear cell	Total resection
21	Carlotti <i>et al.</i>	2003	F	23	Clear Cell	Total resection
22	Makhmudov <i>et al.</i>	2003	F	NA	NA	Total resection
23	Bhatoe <i>et al.</i>	2006	NA	NA	Fibroblastic	Total resection
24	Bhatoe <i>et al.</i>	2006	NA	NA	Meningothelial	Total resection
25	Bertalanffy <i>et al.</i>	2006	NA	NA	NA	Total resection
26	Liu <i>et al.</i>	2006	NA	NA	NA	Total resection
27	Epsari <i>et al.</i>	2006	F	20	Chordoid	Total resection
28	Alver <i>et al.</i>	2009	M	61	Fibroblastic	Total resection
29	Wind <i>et al.</i>	2010	M	23	chordoid	Total resection
30	Burgan <i>et al.</i>	2010	M	14	Clear cell	Total resection
31	Our case	2011	M	56	Fibroblastic	Total resection
32	Our case	2011	M	62	Fibroblastic	Total resection

NA – Not available

relative amount of hair follicles, sebum and water in individual cysts. Cysts typically have high signal intensity on T1-weighted sequences due to their lipid content, and heterogeneous signal intensity on T2-weighted sequences due to their mixed composition. Their capsule is generally thicker than those of epidermoid cysts and often contains calcifications, hair, and even teeth. Diagnosis of epidermoid tumor through CT alone is difficult. On T1-weighted MRI, epidermoid cysts generally appear hypointense, whereas T2-weighted MRI demonstrates a hyperintense lesion. However, this presentation has been shown to be somewhat variable depending upon the cystic contents. Typically, cholesterol inclusions are in a solid state and appear hypointense on T1-weighted MRI. Although CT is superior to MRI in detecting associated intratumoral calcifications, MRI is more sensitive in the detection of medulloblastomas and the determination of the relationship of the tumor to central nervous system structures, especially the

brain stem. On MRI, medulloblastomas usually have a T2 signal similar to or lower than the cerebellar cortex. It will have cystic or necrotic areas in up to 40% of cases and over 90% of tumors will have some degree of contrast enhancement, usually homogeneous.^[11] Choroid plexus papillomas (CPP) are usually isodense or hyperdense intraventricular masses on unenhanced CT scans. The uncalcified portions of CPPs appear isointense or hypointense to normal brain parenchyma on T1-weighted images and hyperintense on T2-weighted images. Contrast enhancement on MRI tends to be uniform and intense, and flow voids are common. Fourth ventricular CPPs will appear markedly calcified, whereas ependymomas will not.^[12] Hemangioblastomas has four parts: simple cystic, macro cystic, solid and microcystic solid. On CT, the cyst fluid has a higher density than that of CSF. Moreover, solid tumors and peripheral mural nodules of cystic tumors are isodense with brain tissue and show marked homogenous contrast enhancement.

The solid part of the tumor is usually hypointense or isointense on a T1-weighted MRI. The solid part shows diffuse enhancement with contrast medium and the cystic part is hyperintense on T2-weighted images.^[13] However, the diagnosis can be suspected through CT or MRI scan, it can only be confirmed by histopathological examination.

FVMs may be managed conservatively or treated with surgery or radiosurgery. Radiosurgery may be recommended for patients who are not candidates for general anesthesia or who refuse surgical intervention, although the intraventricular location poses distinct limitations to this technique. It is an effective form of treatment with control rates ranging from 85% to 98%.^[14,15] However, this is only appropriate for tumors with a size of 1.5–2 cm. Some authors mention that it is useful mainly in recurrences or residual tumors since most of the primary IVMs attain a large size before they are detected.^[2] The goal of surgery is to obtain complete surgical resection of these relatively benign tumors to provide cure without postoperative deficits. Surgery is challenging as these lesions are often large, deeply situated, often in close proximity to important vascular structures. Fourth ventricular tumors are supplied by the PICA which may be accessed immediately following vermian splitting on either side of the brain stem. Intraoperative neurophysiological monitoring is an important for the FVMs surgery. This monitoring helps prevent operative injury of cranial nerves and the brain stem. It also helps decrease postoperative complications. Electromyographic monitoring of the vagal, accessory, and hypoglossal nerves should be done ipsilateral to the lesion, or bilaterally when necessary. In our both cases, we resected under microscopic and intraoperative neurophysiological monitoring. Reviewing the cases in the literature, including our cases, total resection was achieved in all except only one case (case-8 in Table 1). Total excision should be the aim as partial tumor resection may cause the tumor to bleed at a later date; sequestration of CSF may increase the chances of herniation, and the well-defined tumor-ependymal plane is usually lost during the second surgery. The wide range of mortality during surgery for FVMs reported in the literature,^[3-9] illustrates the vital role played by surgical experience and a thorough knowledge of the anatomy in excising these lesions. Most FVMs have a benign pathology, and surgical cure is expected. Complete excision was achieved in all patients in our series, without evidence of recurrence to date.

CONCLUSION

In contrast to posterior fossa meningiomas lying completely within the fourth ventricle, the total resection of purely intraventricular meningiomas can be obtained successfully with low operative risk and an excellent outcome under microscopic and intraoperative neurophysiological monitoring.

REFERENCES

- Greenberg MS. Handbook of Neurosurgery: Meningiomas; 7th ed. New York: Thieme; 2010. p. 613.
- Lyngdoh BT, Giri PJ, Behari S, Banerji D, Chhabra DK, Jain VK. Intraventricular meningiomas: A surgical challenge. *J Clin Neurosci* 2007;14:442-8.
- Chaskis C, Buisseret T, Michotte A, D'Haens J. Meningioma of the fourth ventricle presenting with intermittent behaviour disorders: a case report and review of the literature. *J Clin Neurosci* 2001;8:59-62.
- Cantore G, Ciappetta P, Delfini R, Raco A. Meningiomas of the posterior cranial fossa without dural attachment. *Surg Neurol* 1986;25:127-30.
- Delfini R, Capone R, Ciappetta P, Domenicucci M. Meningioma of the fourth ventricle: A case report. *Neurosurg Rev* 1992;15:147-9.
- Alver I, Abuzayed B, Kafadar AM, Muhammedrezai S, Sanus GZ, Akar Z.: Primary fourth ventricular meningioma: Case report and review of the literature. *Turk Neurosurg* 2011;21:249-53.
- Wind JJ, Jones RV, Roberti F. Fourth ventricular chordoid meningioma. *J Clin Neurosci* 2010;17:1301-3.
- Burgan OT, Bahl A, Critcher V, Zaki HS, McMullan PJ, Sinha S. Clear cell meningioma of the fourth ventricle in a child: A case report and literature review. *Pediatr Neurosurg* 2010;46:462-5.
- Tsuboi K, Nose T, Maki Y. Meningioma of the fourth ventricle: A case report. *Neurosurgery* 1983;13:163-6.
- Abraham J, Chandy J. Meningiomas of the posterior fossa without dural attachment: A case report. *J Neurosurg* 1963;20:177-9.
- Packer RJ. Childhood medulloblastoma: progress and future challenges. *Brain Dev* 1999;21:75-81.
- Shin JH, Lee HK, Jeong AK, Park SH, Choi CG, Suh DC. Choroid plexus papilloma in the posterior cranial fossa MR, CT, and angiographic findings. *Clin Imaging* 2001; 25:154-62.
- Koeller KK, Sandberg GD. From the archives of the AFIP. Cerebral intraventricular neoplasms: Radiologic-pathologic correlation. *Radiographics* 2002; 22:1473-505.
- Lee JY, Niranjana A, McInerney J, Kondziolka D, Flickinger JC, Lunsford LD. Stereotactic radiosurgery providing long-term tumor control of cavernous sinus meningiomas. *J Neurosurg* 2002; 97:65-72.
- Pollock BE, Stafford SL, Utter A, Giannini C, Schreiner SA. Stereotactic radiosurgery provides equivalent tumor control to simpsons grade 1 resection for patients with small- to-medium-sized meningiomas. *Int J Radiat Oncol Biol Phys* 2003; 55: 1000-5.

How to cite this article: Shrestha R, Yue.Kang Z, Chao Y. Fourth ventricular meningioma in an adult: Case report and review of the literature. *Indian J Neurosurg* 2012;1:161-4.

Source of Support: Nil, **Conflict of Interest:** None declared.