TRENDS IN HORMONAL THERAPY IN PROSTATE CANCER Review Article

Emerging potential of parenteral estrogen as androgen deprivation therapy for prostate cancer

Syed Imran Ali Shah

Abstract

Androgen deprivation therapy (ADT) is a key management strategy for prostate cancer (PC), achieved commonly by administration of luteinizing hormone-releasing hormone agonist (LHRHa), ADT markedly suppresses both male and female sex hormones which results in "castration syndrome", a constellation of adverse events such as muscle weakness, impairment of glucose and lipid metabolism, impotence, osteoporosis, and fractures. Recent evidence suggests that estrogen, in the parenteral form, may emerge as an alternative to LHRHa as it offers potential benefits of arresting PC growth as well as avoiding some of the estrogen deficiency related toxicities of LHRHa by maintaining endogenous levels of estrogen.

Key words: Androgen deprivation therapy, parenteral estrogen, prostate cancer

Introduction

Prostate cancer (PC) is the most common malignancy and the second most common cause of cancer death affecting men in the western world.^[1] PC incidence has risen rapidly in Asia where people are known to have the lowest risk of this disease. Factors responsible for this rapid rise include aging population, westernized dietary habits, and increasing use of prostate-specific antigen (PSA) testing.^[2] Prostate cells, normal or cancerous, are dependent upon androgens for survival and growth. Consequently, androgen deprivation therapy (ADT) (commonly called hormone therapy) is the mainstay of PC treatment. Surgical or medical interventions resulting in the reduction of testosterone or blockade of the androgen receptor are referred to as ADT. ADT was initially achieved by orchiectomy as the testes are the principal source of circulating androgens (producing nearly 95% of total); the remaining 5% are produced by the adrenal glands. Luteinizing hormone-releasing hormone agonist (LHRHa) is the most widely administered contemporary ADT modality usually offered following a diagnosis of advanced (incurable) disease either at presentation, following failure of radical therapy with curative intent and as adjuvant or neo-adjuvant to radical radiotherapy for localized disease.^[3] This review focuses on the potential of parenteral estrogen as an alternative option to LHRHa for ADT.

Luteinizing Hormone-Releasing Hormone Agonist and Castration Syndrome

Introduced in the 1980s, LHRHa acts by down-regulating gonadotrophin receptors in the pituitary, thereby causing central hypogonadism [Figure 1]. However, initial exposure to LHRHa leads to a "testosterone flare", which can exacerbate symptoms in a few patients like worsening bone pain from skeletal metastasis. The flare phenomenon is blocked by giving anti-androgens, a week before administering LHRHa.^[4] Contemporary LHRHa as ADT delivers up to a 95% reduction in endogenous testosterone levels, which in turn results in suppression of endogenous estrogen (by about 80%) as it is derived from testosterone.^[5]

The iatrogenic hypogonadism resulting from LHRHa therapy causes unwanted side effects including sarcopenia, anemia



Department of Surgery and Cancer, Faculty of Medicine, Imperial College London, London W12 ONN, United Kingdom **Correspondence to:** Dr. Syed Imran Ali Shah, E-mail: s.shah10@imperial.ac.uk and erectile dysfunction (from testosterone deficiency) and osteoporosis (with high risk of fractures), hot flushes and probably, cognitive impairment (menopausal symptoms from estrogen deficiency) [Figure 2].^[6] These LHRHa toxicities are labeled as "castration syndrome" which has a huge impact not only upon the quality-of-life (QOL) but also on the overall cost of treating PC and on the health economy.^[7]

Oral Estrogen

Long before the advent of LHRHa, diethylstilbestrol (DES), a synthetic oral estrogen, was the first pharmacological agent used as an effective and inexpensive ADT for PC. DES acts by lowering androgen production via a negative feedback loop affecting the hypothalamic-pituitary-testicular axis [Figure 1]. The Veterans Administration Cooperative Urological Research Group (VACURG) conducted a series of randomized clinical trials between 1960 and 1975, comparing surgical orchiectomy, DES, and combination of both for the treatment of newly diagnosed PC.^[8] Despite showing greater efficacy than orchiectomy, DES was discontinued from routine clinical use as results from the VACURG trials showed that DES caused cardiovascular (CVS) toxicity in up to 35% of patients with 15% experiencing a thromboembolic event. CVS mortality was shown to be lower after therapy with low dose DES (1 mg) as compared to high dose DES (5 mg) without any change in oncological effect. More recently, fosfestrol, another synthetic estrogen, was shown to be effective in controlling castration-resistant PC in terms of declining PSA levels but its toxicity profile needs elaboration.^[9]

It is now known that the thromoboembolic and CVS complications of oral estrogen are a consequence of direct exposure of the liver to high concentrations of estrogen through the portal circulation which leads to hepatic overexpression of proteins, including those involved in coagulation.^[10]

Parenteral Estrogen

Parenteral estrogen appears to be a more suitable alternative to both LHRHa and oral estrogen in the treatment of PC. Research over the last two decades suggests that parenteral administration of estrogen as ADT (intramuscular or transdermal) avoids first-pass through the liver, thereby avoiding hepatic induction of pro-coagulant proteins and circumventing the CVS toxicity. Several recent studies have demonstrated that castrate levels of testosterone for PC growth arrest can be achieved by this strategy, with little effect on hemostatic profile [Table 1].

A series of studies was conducted by the Scandinavian PC Group (SPCG) using polyestradiol phosphate (PEP) administered

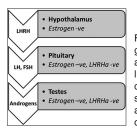

Figure 1: Inhibition of hypothalamic-pituitarygonadal axis; estrogen inhibits testicular androgen production by negative feedback, luteinizing hormone-releasing hormone agonist down-regulates anterior pituitary receptors and suppresses release of luteinizing hormone and follicle-stimulating hormone, subsequently diminishing androgen formation in testes

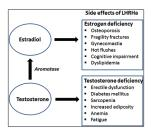

Figure 2: Luteinizing hormone-releasing hormone agonist-induced hypogonadism causes adverse effects related to both testosterone and estrogen deficiencies

Table 1: Characteristics of recent studies on parenteral estrogen for treating prostate cancer

| Study title and design | Estrogen type | Patient number | Median follow-up | Toxicity outcomes |
|---|------------------------------------|----------------|------------------|--|
| SPCG-5, randomized clinical trial | Intramuscular PEP versus CAB | <i>n</i> =910 | 18.5 months | No significant difference between groups in terms of overall and CVS mortalities |
| Ockrim et al. pilot study | Transdermal estradiol | <i>n</i> =20 | 12 months | No significant CVS toxicity from baseline |
| PATCH Phase II Stage 1, randomized clinical trial | Transdermal estradiol versus LHRHa | <i>n</i> =254 | 19 months | Similar rates of CVS events in the trial arms |

SPCG=Scandinavian Prostate Cancer Group, PATCH=Prostate Adenocarcinoma TranCutaneous Hormones, PEP=Polyestradiol phosphate, CAB=Combined androgen blockade, LHRHa=Luteinizing hormone-releasing hormone agonist, CVS=Cardiovascular

intramuscularly. In the largest SPCG trial (n = 910), no significant difference was observed in progression-free survival, overall or disease-specific survival and CVS mortality between the two groups of PC patients randomized to receive either combined androgen blockade (LHRHa/orchiectomy plus anti-androgen) or intramuscular estrogen (PEP 240 mg).^[11]

Topical Estrogen

Topical application of estrogen as a transdermal patch, gel or cream has potential advantages over other injections as it can be conveniently self-administered and readily withdrawn if toxicities occur. Ockrim *et al.* used transdermal estrogen (estradiol skin patches) in a small study (n = 20) on hormone naïve patients with advanced PC. Castrate levels of testosterone and effective tumor response (decrease in PSA levels) were achieved without significant CVS toxicity as seen with oral estrogen administration.^[12] Recent results from the first stage of the phase II randomized clinical trial Prostate Adenocarcinoma TransCutaneous Hormone (PATCH) comparing LHRHa with transdermal estrogen patches in men with locally advanced or metastatic PC showed similar rates of CVS events in both arms. The rates of testosterone suppression were also similar in the two trial arms.^[13]

Potential Benefits of Parenteral Estrogen

With parenteral estrogen, there is a benefit of not only treating the cancer (by suppressing testosterone to castrate levels), but also of maintaining endogenous levels of estrogen (through exogenous estrogen replacement), potentially avoiding menopausal symptoms.^[14] Estrogen receptors are present in brain regions that mediate cognitive functions including memory.^[15] Estrogen has an integral role in maintaining bone health through its anti-resorptive actions mediated by estrogen receptors.^[16] Atheroprotective role of estrogen has also been suggested which may be mediated through the improvement in lipid profile (reduced low-density lipoprotein and elevated high-density lipoprotein [HDL]) seen with estrogen.^[17] Some of these beneficial effects of estrogen have been widely studied in females particularly the setting of the menopause, but very little work has been done in men suffering from PC.^[18,19]

In a study of men treated with transdermal estrogen patches for newly diagnosed locally advanced or metastatic PC, Ockrim 96 *et al.* showed that of 12 baseline osteoporotic/osteopenic regions (in five patients), four showed improvement based on the World Health Organization grading after a year of therapy and bone mineral density increased at all measured sites over time.^[20] None of the patients on intramuscular PEP in the SPCG trial developed serious skeletal complications compared to 18 on combined androgen blockade.^[11]

Recent results from the PATCH trial showed blood glucose and lipid profiles to be more favorable in the estrogen arm than in the LHRHa arm. At 6 and 12 months, mean fasting cholesterol increased in the LHRHa arm but decreased in the estrogen arm whereas HDL cholesterol increased in both. Mean fasting glucose showed increase in the LHRHa group at 6 months and again further at 12 months, but it decreased in the estrogen group at 6 months which was maintained unchanged at 12 months. Patients in the estrogen patches group also reported less hot flashes (25%) than in the LHRHa group (56%). Gynecomastia was observed on both treatments, but more frequently in the estrogen-patches group.^[13]

Conclusion

From the limited evidence available, parenteral estrogen appears to be a potentially important alternative to LHRHa in the management of PC. However, before it is inducted into the clinical setting, there is a need to institute research trials aimed at evaluating the benefits of parenteral estrogen as ADT for PC. Future results from such investigations may establish parenteral estrogen as an inexpensive and effective monotherapy for both treating PC and eliminating some of the serious adverse events that occur following castration with LHRHa (including osteoporosis with increased risk of fracture, cognitive impairment, and hot flushes). This potential development will not only improve the QOL of PC survivors, but its cost-effectiveness will also have considerable health-economic benefits.

References

- 1. Siegel R, Naishadham D, Jemal A. Cancer statistics, 2012. CA Cancer J Clin 2012;62:10-29.
- 2. Ito K. Prostate cancer in Asian men. Nat Rev Urol 2014;11:197-212.
- Connolly RM, Carducci MA, Antonarakis ES. Use of androgen deprivation therapy in prostate cancer: Indications and prevalence. Asian J Androl 2012; 14: 177-86.
- Thomas BC, Neal DE. Androgen deprivation treatment in prostate cancer. South Asian Journal of Cancer ◆ April-June 2015 ◆ Volume 4◆ Issue 2

BMJ 2013;346:e8555.

- Garnick MB. Leuprolide versus diethylstilbestrol for previously untreated stage D2 prostate cancer. Results of a prospectively randomized trial. Urology 1986;27:21-8.
- Allan CA, Collins VR, Frydenberg M, McLachlan RI, Matthiesson KL. Androgen deprivation therapy complications. Endocr Relat Cancer 2014;21:T119-29.
- Casey RG, Corcoran NM, Goldenberg SL. Quality of life issues in men undergoing androgen deprivation therapy: A review. Asian J Androl 2012;14:226-31.
- Byar DP. Proceedings: The Veterans Administration Cooperative Urological Research Group's studies of cancer of the prostate. Cancer 1973;32:1126-30.
- Orlando M, Chacón M, Salum G, Chacón DR. Low-dose continuous oral fosfestrol is highly active in 'hormone-refractory' prostate cancer. Ann Oncol 2000;11:177-81.
- von Schoultz B, Carlström K, Collste L, Eriksson A, Henriksson P, Pousette A, *et al.* Estrogen therapy and liver function – Metabolic effects of oral and parenteral administration. Prostate 1989;14:389-95.
- Hedlund PO, Damber JE, Hagerman I, Haukaas S, Henriksson P, Iversen P, et al. Parenteral estrogen versus combined androgen deprivation in the treatment of metastatic prostatic cancer: Part 2. Final evaluation of the Scandinavian Prostatic Cancer Group (SPCG) Study No. 5. Scand J Urol Nephrol 2008;42:220-9.
- Ockrim JL, Lalani EN, Laniado ME, Carter SS, Abel PD. Transdermal estradiol therapy for advanced prostate cancer – Forward to the past? J Urol 2003; 169: 1735-7.
- Langley RE, Cafferty FH, Alhasso AA, Rosen SD, Sundaram SK, Freeman SC, et al. Cardiovascular outcomes in patients with

locally advanced and metastatic prostate cancer treated with luteinising-hormone-releasing-hormone agonists or transdermal oestrogen: The randomised, phase 2 MRC PATCH trial (PR09). Lancet Oncol 2013;14:306-16.

- Lycette JL, Bland LB, Garzotto M, Beer TM. Parenteral estrogens for prostate cancer: Can a new route of administration overcome old toxicities? Clin Genitourin Cancer 2006;5:198-205.
- 15. Genazzani AR, Pluchino N, Luisi S, Luisi M. Estrogen, cognition and female ageing. Hum Reprod Update 2007; 13: 175-87.
- Frenkel B, Hong A, Baniwal SK, Coetzee GA, Ohlsson C, Khalid O, et al. Regulation of adult bone turnover by sex steroids. J Cell Physiol 2010;224:305-10.
- Bracamonte MP, Miller VM. Vascular effects of estrogens: Arterial protection versus venous thrombotic risk. Trends Endocrinol Metab 2001;12:204-9.
- Sherwin BB. Estrogen and cognitive functioning in women: Lessons we have learned. Behav Neurosci 2012;126:123-7.
- Dören M, Nilsson JA, Johnell O. Effects of specific post-menopausal hormone therapies on bone mineral density in post-menopausal women: A meta-analysis. Hum Reprod 2003; 18: 1737-46.
- Ockrim JL, Lalani EN, Banks LM, Svensson WE, Blomley MJ, Patel S, *et al.* Transdermal estradiol improves bone density when used as single agent therapy for prostate cancer. J Urol 2004; 172:2203-7.

| How | to ci | te this | article: | Ali | Shah | SI. | Emergir | ng potential | |
|--|-----------|-----------|----------|-----|--------|-----|-----------|--------------|--|
| of | parentera | al estrog | en as | an | drogen | de | eprivatio | n therapy | |
| for | prostate | cancer. | South | Asi | an J | Ca | ancer | 2015;4:95-7. | |
| Source of Support: Nil. Conflict of Interest: None declared. | | | | | | | | | |