

Transoesophageal echocardiography: What a neuroanaesthesiologist should know?

Minati Choudhury

Abstract

Transoesophageal echocardiography (TEE) is a semi invasive imaging modality rapidly gained credence and popularity in the cardiothoracic centers worldwide by mid 1990s. It has also been found to be useful in some noncardiac surgical procedures, in particular in the management of neurosurgical patients and haemodynamically unstable patients in intensive care units (ICUs). The principal goal of basic transoesophageal echocardiographic examination encompass a broad range of anatomic imaging including the diagnosis of air embolism, causes of haemodynamic instability, ventricular size and function, volume status, and complications from invasive procedures, as well as the clinical impact or etiology of pulmonary dysfunction in ICU. TEE is relatively cheap and semi-invasive, but it should not be used as a stand-alone device but as a tool which provides data in addition to the data acquired from other forms of monitoring. The establishment of TEE in perioperative neuro anaesthetic care though recent, may result in a significant change in the role of the anaesthesiologist who, using TEE can provide new information which may change the course and the outcome of surgical procedures.

Key words: Monitoring, neuroanaesthesia, transoesophageal echocardiography

INTRODUCTION

Since its introduction in cardiac operating room (OR) in 1990, transoesophageal echocardiography (TEE) had a natural progression to the non-cardiac operating rooms in the management of life-threatening haemodynamic events. However, there is no randomized control trial evaluating the utility of TEE in the aforementioned situation. It is now recognized as an excellent perioperative diagnostic tool rather than a simple monitoring device because of its utility is unquestionable in life threatening situations.^[1-3] Early diagnosis and treatment of venous air embolism and major cardiovascular instability in OR as well as in intensive care unit (ICU) is crucial in enhancing survival

and limiting the associated morbidity and mortality in patients undergoing neurosurgery. Few authors investigated the use of TEE in neurosurgical setting and the reports are mainly restricted to life-threatening venous air embolism (VAE).^[4] Hence, it is useful to think of categories of indications of TEE in neurosurgical and neuroanaesthesia settings and then evaluate the impact of TEE in those indications.

In this review, the basics of TEE, the relevant TEE views for a neuroanaesthesiologist, skill requirement and evidence on use of TEE in perioperative neurosurgical setting are discussed.

PRINCIPLES OF ECHOCARDIOGRAPHY

In echocardiography the heart and great vessels are insonated with ultrasound, which is sound above human audible range (20,000 Hz). The ultrasound is sent into thoracic cavity and partially reflected by the cardiac structures. From these reflections, distance, velocity and density of the objects under examination are derived. These waves are characterized by their wave length, frequency and velocity. In TEE, ultrasound beam is a continuous or intermittent chain

Access this article online	
Quick Response Code:	Website: www.jnaccjournal.org
	DOI: 10.4103/2348-0548.148377

Department of Cardiac Anaesthesia, Cardiothoracic Sciences Centre, All India Institute of Medical Sciences, New Delhi, India

Address for correspondence:

Dr. Minati Choudhury, Department of Cardiac Anaesthesia, Cardiothoracic Sciences Centre, All India Institute of Medical Sciences, New Delhi - 110 029, India. E-mail: minatichoudhury2002@yahoo.co.in

of sound waves emitted by a transducer consists of piezoelectric crystals e.g. barium titanate, lead metaniobate or lead zirconate titanate. The transducers work by piezo-electric effect (from Greek word, Piezein, to press tight), where by certain crystals deform when strong electric fields are imposed upon them and reciprocally, will generate a voltage when deformed mechanically. Commonly, a short ultrasound signal is emitted from the piezo electric crystal, which is directed to the area to be imaged. After ultrasound wave formation, the crystal 'listens' for the returning echoes for a given period and then pauses before repeating the cycle. The reflected ultrasound wave return to those piezo-electric crystals, are converted into electrical signals, which may be processed and displayed in the screen. The amplitude or strength of the returning signal provides information about the characteristics of the tissue examined.^[3]

In the OR as well as in ICU, TEE is commonly used to assess cardiac anatomy and function, evaluation of thoracic aorta, detection of intra cardiac defects, evaluation of pericardial effusions and tamponade, detection of intracardiac air, clot or masses (may be responsible for arrhythmia and haemodynamic instability, assessment of ventricular function and not the last, the evaluation of myocardial ischaemia. These are the few of the problems an anaesthesiologist/intensivist encounter during management of a patient that can be rapidly diagnosed with the aid of TEE.

COMPONENTS OF A TEE UNIT AND INSTRUMENT CONTROLS FOR IMAGING

A typical TEE unit consists of two components: The transducer (probe) [Figure 1], the display and the recording unit (Echocardiographic machine) [Figure 2]. The present day TEE probe is usually multiplane and better described as a modified gastroscope with motor-controlled ultrasonic transducer at the tip which functions both as the transmitter and receiver of ultrasonic waves. The shaft of the probe may be advanced into or withdrawn from the oesophagus and turned to right (clock wise) or left (anti-clock wise). The tip of the probe may be antiflexed or retroflexed by rotating the large control wheel on the handle of the probe. Rotating the small control wheel flexes the tip of the probe to the right or left. The movements are usually described with the reference to the echocardiographer standing at the patients head looking forward the patient's feet. Rotation of the transducer refers to the movement of sector scan from 0–180° [Figure 3]. The TEE probe is available in three sizes i.e. adult (suitable for patients weighing more than 25 kgs), paediatric (5–25 kgs) and neonatal (2.5–5 kgs). The term 'short axis' and long axis' are used while acquiring/describing a TEE image. 'Short axis'

Figure 1: Trans esophageal echocardiography probe showing different parts



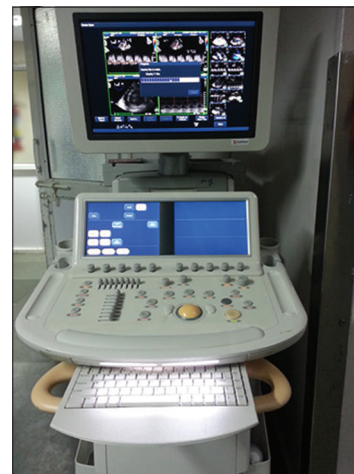

Figure 2: Echocardiograph machine showing the image screen and control knobs

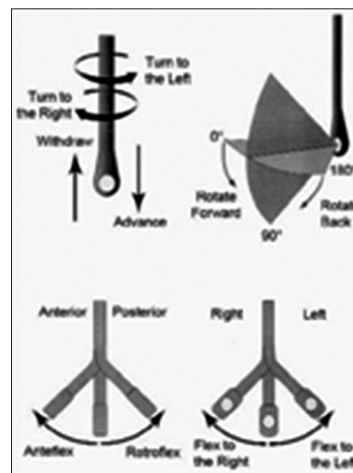

Figure 3: Angle of rotation of TEE probe

refers to an image plane perpendicular to the structure of interest and 'long axis' refers to an image plane parallel to the length of structure of interest.

Images are collected by placing the probe at four depths: Upper oesophagus (20–30 cm), mid oesophagus (30–40 cm), transgastric 40–45 cm) and deep transgastric (45–50 cm). In general, great majority of the images are obtained at mid oesophagus and transgastric level. Mid-oesophageal views are mainly used to detect the presence of any intracardiac shunt and air where as the transgastric views are meant to evaluate ventricular function. Upper esophageal views are mostly utilized for assessment of aortic atheroma and aneurysm. Elderly patients with carotid stenosis and history of stroke can be benefited from this assessment.

The TEE machine consists of different control knobs which are essential to acquire an optimum image [Table 1]. This review describes the views relevant for the management of a neurosurgical patient [Table 2]. However, for the basic knowledge regarding all the views the reader can refer elsewhere.^[1-3]

TERMINOLOGIES ONE SHOULD KNOW

The transducer emits a main beam up to a certain distance from the face known as near field length. Beyond the near field length the beam diverges into a conical

Table 1: Instrument controls for imaging

Control knobs	Function
Transmit power	Adjusts the amount of acoustic energy delivered to the tissues. This setting should be kept as low as possible to produce good image quality
Receiver gain	Adjusts the overall sensitivity of the ultrasound system to the received echoes and should be set as high as possible
Time gain compensation	As an ultrasound beam propagates through a single tissue, it progressively diminishes its amplitude owing to internal frictional heating, reflection and scattering from inhomogeneities within the tissues. This phenomenon is called 'attenuation'. The returned signal strength from any given tissue interface will vary with the amount of overlying tissue and resultant signal attenuation. In order to make tissue interfaces of the same reflectivity have the same appearance anywhere in the image, 'time-gain compensation' is employed. Several slider type controls adjust the relative sensitivity of the system to received echoes from a particular band depths. These controls should be adjusted frequently to optimize the appearance of individual image
Lateral gain compensation	Manipulation of these knobs compensate 'image drop out' where the ultrasound beam strikes the endocardial border obliquely
Depth	Normally, depth should be high enough to include whole heart in a particular view. e.g., Quality of 4-Chamber view can be defined if the left atrium is completely visualized
Presets	Machine settings can be saved as presets. For different transducers, patients (e.g., adult, paediatric) and structures different presets can be created
Output power	This determines the energy transmitted by the transducer. Normally power is set up on maximum level to improve signal to noise ratio
Compression	Changing this knob setting alters the number of grey shades in the image. The lower the compression the less the number of shades with the consequence of more contrast appearance
Reject	This control is used to eliminate low level artificial signals displayed in the image as noise
Sector width	Wide imaging width gives better overview of cardiac structures, especially in patients with enlarged hearts
Focus	Focus control optimizes the lateral resolution at a given depth
Zoom	This control enlarges the pixels within a selected region of interest and enables the operator to appreciate existing image detail better
Freeze	Pressing this control puts the system in a standby state, stops ultrasonic transmission and retain in digital memory a sequence of the immediately preceding image frame and allow the operator to study the image in detail by scrolling through
Trackball	It is a pointing device that contains a movable ball rotated with the fingers similar to using a mouse on the computer. It is used for moving Doppler boxes to the desired location and for measuring and annotating
Brightness, contrast, colourization and grey scale	These controls are used to enhance contrast resolution to enable the eye to distinguish better between nearby echoes in the image differing only slightly in their signal strength. Colourization is used by taking advantage of human visual system ability to distinguish certain colour variation than grey levels. These controls should be adjusted to produce the most pleasing and diagnostically useful image
2-D gain	Adjustment of this knob makes the chambers black, while tissues remain white/grey
Colour gain	This is adjusted to a level below that which produces background noise and speckling
Sector depth	This knob optimizes the view of the structures being assessed and usually kept between 6-16 cm

Table 2: Views of interest for neurosurgical setting

View	Transducer level and probe manipulation	Structures visualized	Utility
LV basal SX 0° Sector depth: 12 cm	Transgastric By turning the shaft of the probe to right SX view of RV can be seen which has a crescent shape and thickness half of that of LV	LV in SX RV in SX (Figure 4)	Monitoring of global as well as regional LV function Preload assessment
Mid papillary view 0° Sector depth: 12 cm	Transgastric Slight advancement and antiflexion of the probe from basal SX view demonstrates papillary muscles of LV. By turning the shaft of the probe to right, SX view of the RV can be seen	LV in SX with papillary muscles (Figure 5)	Monitoring of LV function Volume status of the patient LV regional wall motion abnormality
Four chamber view 0-20° Sector Depth: 12-14 cm Slight retroflexion	Mid oesophagus	LV, RV, LA, RA, MV, TV, IAS and IVS The septal wall of LV is seen in the left and lateral wall of LV on right. The RV free wall is seen on the left and septal wall on the right. (Figure 6)	Chamber enlargement Valve function Detection of intracardiac air/mass Detection of atrial septal defect
Two chamber view 80-100° Sector Depth: 12-14 cm	Mid oesophagus Rotate the probe from 4-chamber view till the coronary sinus (short axis) appears on left and left atrial appendage on right	LAA, MV and LV apex (Figure 7)	LAA mass/thrombus Function of mitral valve and LV
AV long axis view 25-54° Sector depth: 10-12 cm	Mid oesophagus Slight withdraw and rotate the probe from 4-chamber view	AV, LVOTO, ascending aorta (Figure 8)	Aortic valve pathology Air in LA and coronaries
Bicaval view 90-110° Sector depth: 8-10 cm	Mid oesophagus Slight turning of the probe to right from AV long axis view	LA, RA, SVC, IVC, IAS (Figure 9)	Diagnosis of PFO, ASD RA mass
Descending aortic short axis view 0° Sector depth: 6 cm	Upper oesophagus Withdraw and turn the probe to left from ME -4-chamber view till the circular short axis view of DTA is seen on upper part of screen	(Figure 10)	Aortic atheroma and aortic dissection
Descending aortic long axis view 90° Sector depth: 6 cm	Upper oesophagus	(Figure 11)	Aortic atheroma and aortic dissection

SX: Short axis, LA: Left atrium, LV: Left ventricle, LVOT: Left ventricle outflow tract, AV: Aortic valve, RA: Right atrium, RV: Right ventricle, PV: Pulmonary valve, RVOT: Right ventricular outflow tract, LAA: Left atrial appendage, PV: Pulmonary vein, PA: Pulmonary artery, PFO: Patent foramen ovale, ASD: Atrial septal defect, SVC: Superior venacava, IVC: Inferior vena cava, ASD: Atrial septal defect

pattern (far field), with an angle determined by the ratio of the wave length to the transducer diameter [Figure 12]. These are the secondary beams (side lobe) emitted by the transducer that are angled obliquely to the centre of main beam. Side lobes are much weaker than the main beam, but when encounter strong reflectors they can generate fade targets (side lobe artifacts) and thereby produce multiple images from a single target.

Mechanical sector scanner

For making of a 2-D image, transducer beam is swept over a region of interest in a fan-like fashion which is called a 'mechanical sector scanner'.

Resolution

'Resolution' is a measure of systems' ability to distinguish echoes from different sources that are close to each other in time, space or return signal strength (known as temporal, spatial and contrast resolution, respectively).

Aliasing

It refers to the distortion or artifact those results when signal reconstructed from samples is different from the original continuous signal and should be avoided with proper knob control.

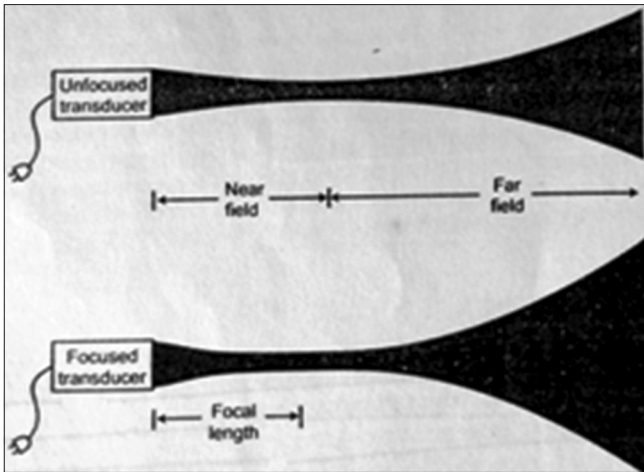

Figure 4: The beam from a transducer showing near field and far field

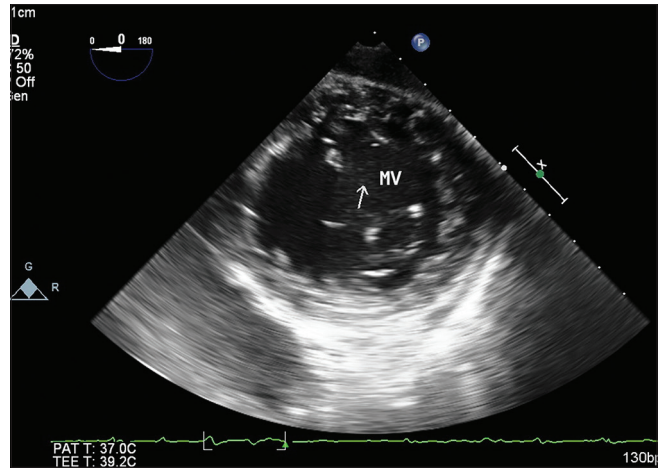

Figure 5: Transgastric LV short axis view showing mitral valve and left ventricular cavity

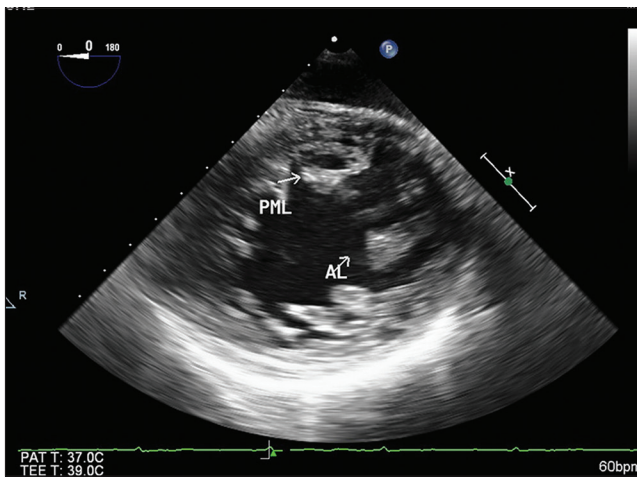

Figure 6: Transgastric LV mid papillary view

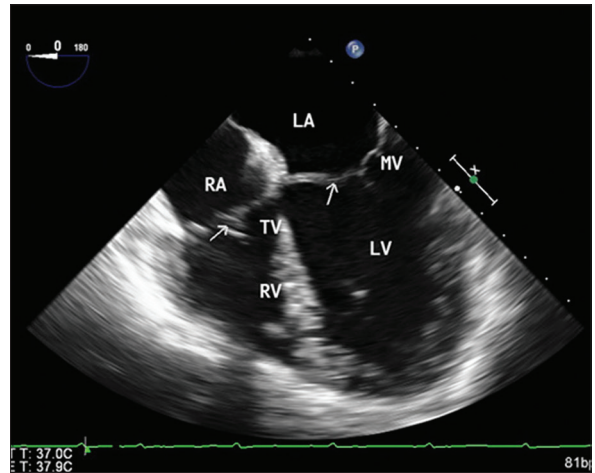

Figure 7: Mid esophageal 4-chamber view

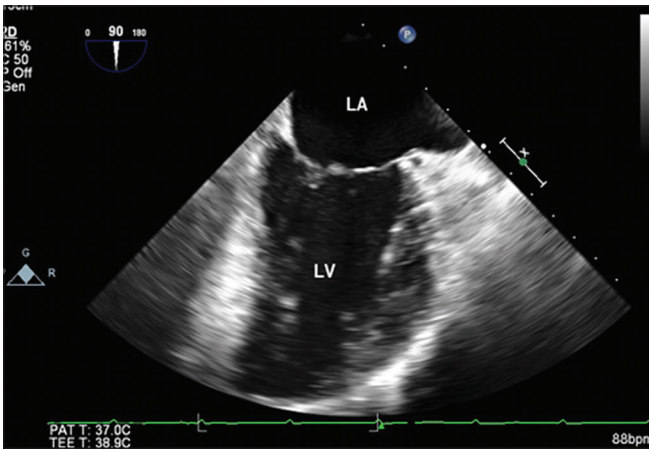

Figure 8: Mid esophageal LV 2-chamber view

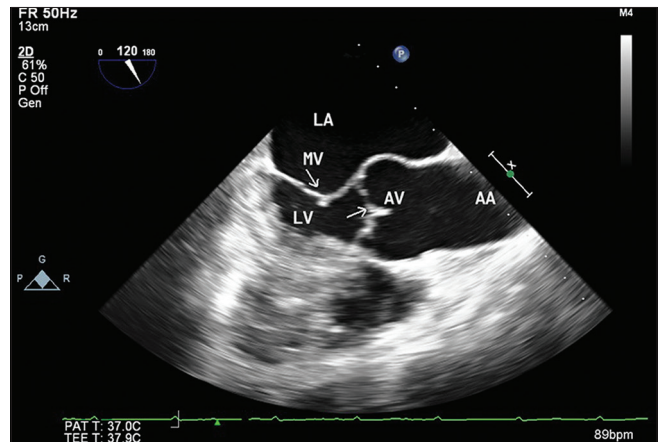

Figure 9: Mid esophageal aortic valve long axis view

Frame rate

It is the frequency rate at which an imaging device produces unique consecutive images called 'frames'. It is expressed as frames/second or Hertz (Hz). In moving subjects (blood/heart) and during quantitative measurement, whether based on the Doppler Effect or

2D B-mode data, sufficient frame rate is important to avoid under sampling.

Nyquist limit

It gives us a theoretical limit to what rate we have to sample a signal that contains data at a certain maximal

limit. Sampling below this limit can give rise to inadequate sampling or corruption of the image known as Aliases.

Type of echo images

A mode (amplitude mode) image

It measures only the depth of the tissue (single dimensional) is of limited clinical usefulness.

M mode (motion mode)

M mode has an advantage of imaging the moving structures (heart wall, valve leaflets). In M mode imaging, the amplitude of returning echoes is plotted as the brightness along vertical lines drawn for each transmitted echo pulse. The echo pulses are repeated at rates of thousands per second and a raster of vertical lines, scanned along the same path, is drawn from right to left at speeds compatible to ECG recording (25–100 mm/s).

B mode (brightness mode) or 2-D mode

In this mode, as ultrasound waves penetrate tissues of different acoustic impedance along the path of transmission, some are reflected back to the transducer (echo signals) and some continue to penetrate deeper. The returned echo signals are processed and combined to generate an image. This mode allows the measurement of a plane of tissue (both depth and width) in real time and thereby makes it easier to appreciate the relationship between various anatomic structures.

Doppler echocardiography

This allows evaluation of blood flow patterns, direction and velocity; thus permits documentation and quantification of valvular insufficiency or stenosis, presence of cardiac shunts, estimation of blood flow and cardiac output. Calculation of blood flow velocity is possible when the flow is parallel to the angle of ultrasound beam.

Two types of Doppler echocardiography are in clinical use

Pulsed Wave Doppler

PW allows us to measure blood velocities at a single point (designated as sample volume). It requires the ultrasound probe to send out a pulsed signal to a certain depth (chosen by the operator) and then to listen for the reflected frequency shift from that particular depth. Subsequently, the computer calculates the velocity of flow at the chosen point.

Continuous Wave Doppler

CW allows us to measure blood velocities along an entire line of interrogation. It requires the probe to continuously send out pulses of ultrasound along a line and continuously listen for the multitude of reflected frequency shifts that are coming back. Because of this, we

are able to use continuous wave Doppler to pick up very high velocity flows, ones which PW cannot accurately measure. The major disadvantage with CW Doppler is that sampling of blood flow velocity and direction occurs all along the ultrasound beam, not in a specific area.

Color flow Doppler echocardiography

Doppler colour flow imaging is colour-coded for direction and velocity of blood flow. Most systems code blood flow towards the transducer as red and flow away as blue. Differences in relative velocity of flow can be accentuated, and the presence of multiple velocities and directions of flow (turbulences) can be indicated by different maps which utilize variations in brightness and colour.

Contraindications and complications

The expansion of TEE carries with it not only the benefits of rapid and highly effective investigation but also the risk associated with the procedure itself and therefore must be performed only by qualified physicians. The possible contraindications and complications associated with this technology are described [Table 3].

Steps for insertion of a TEE probe in an anaesthetized individual

- Mouth is examined for abnormalities and loose teeth
- An informed consent from the patient is obtained prior to the procedure
- Decompression of stomach by a nasogastric tube
- A bite-guard is inserted to prevent injury to the probe by the patient's teeth
- Lubrication of the probe with jelly
- Displace the mandible anteriorly and advance the probe gently in the midline; if blind insertion of

Table 3: Contraindications and complications

Contraindications	Complications
<i>Absolute</i>	Dental injury
Oesophageal strictures, tumours, diverticula	Vocal cord damage
Scleroderma of esophagus	Thermal injury
Acute upper gastrointestinal bleeding	Gastrointestinal tract (GI) tract bleeding
Perforated viscus	Oesophageal perforation/bleeding
Recent upper gastrointestinal surgery	Arrhythmia
Oesophageal varices	Laryngeal palsy
<i>Relative</i>	Dysphagia
Atlanto axial joint disease	Accidental tracheal extubation
Prior irradiation to the chest	Airway obstruction and increased ventilatory pressure
Hiatal hernia	Distraction from anaesthetic care

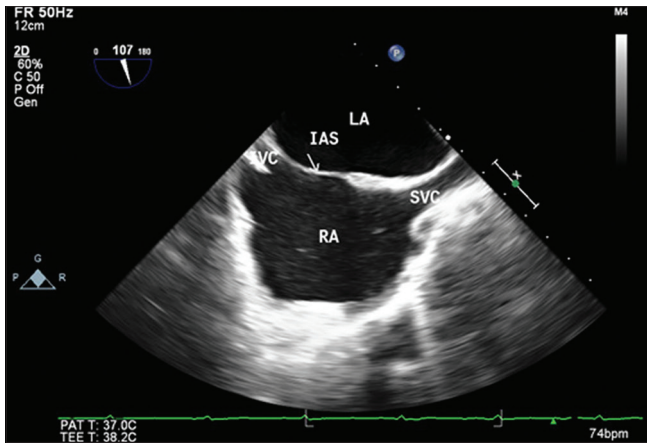

Figure 10: Mid esophageal bicaval view

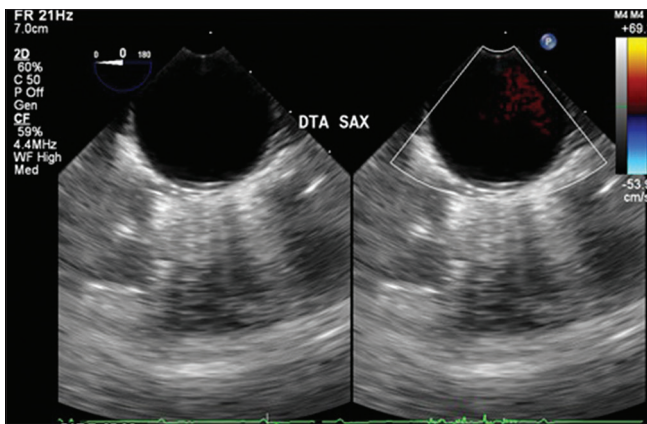

Figure 11: Upper oesophageal descending aortic short axis view



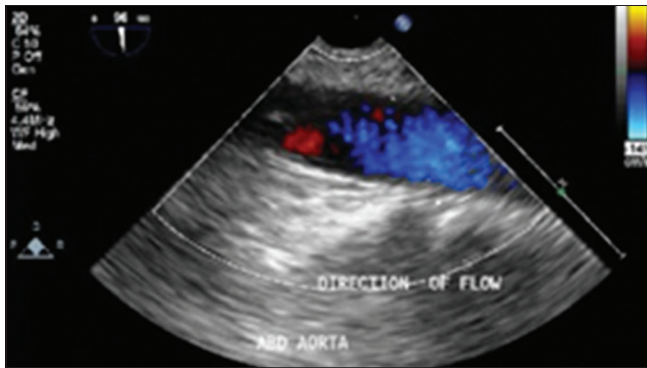

Figure 12: Upper oesophageal Descending aortic long view

the probe is not easy, a laryngoscope may be used to expose the posterior pharynx and permit direct passage of the probe into the esophagus. Avoid undue force at any stage during insertion of the probe

- The tip of the transducer is allowed to return to the neutral position before advancing or withdrawing the probe
- Clean and decontaminate of the probe after each use

- It is ideal to have an electrocardiogram trace on the echocardiographic imaging screen.

Common problems encountered in neurosurgical patients that can be diagnosed by TEE

- Venous air embolism and paradoxical air embolism
- Identification of haemodynamic instability during perioperative period
- Presence of associated cardiac anomaly with meningocele
- Cardiac manifestation of intracranial haemorrhage
- Positioning of ventriculo atrial (VA) shunt and identification of the complications related to it
- Positioning of RA aspiration catheter
- Percutaneous placement of VA shunt.

Venous air embolism and paradoxical air embolism

The advantages of sitting and semi-sitting positions during neurosurgical procedures are well-known. However, these positions are not free from dreaded risks like high-grade air embolism and subsequent central nervous dysfunction. The incidence of VAE ranges from 1.6–76% depending on the presence or absence of an intracardiac shunt and surgery in sitting/semi-sitting position.^[4-8] Preoperative examination by TTE with a valsalva maneuver and intravenous echo contrast can help to diagnose only the presence of an intracardiac shunt with 100% sensitivity does not add to the management of a case in which VAE occur.^[9] Demonstration of air bubbles in the great veins and cardiac chambers by TEE has to be considered as a warning sign of VAE. Once there is suspicion, necessary steps like interruption of surgical dissection and quick closure of venous system leak has to be followed. American Society of Anesthesiologists and Society of Cardiovascular Anaesthesiologists Task Force on TEE practice guidelines considers use of TEE as a class I indication to identify VAE during intraoperative period.^[1]

Identification of the presence of intracardiac shunt by TEE, Bubble contrast study

To know the presence of a patent foramen ovale (PFO)/atrial septal defect (ASD), a standard 2-D TEE view with special emphasis on the intra-atrial septum from midesophageal 4-chamber and bicaval view can be taken and windows that best displayed the intraatrial septum with LA and RA can be selected. [Figures 13 and 14] Agitated saline can be injected from a central line. This results in prompt opacification of RA and RV. In the presence of an intracardiac shunt, the left chambers also demonstrates the appearance of the micro bubbles. [Figure 15]

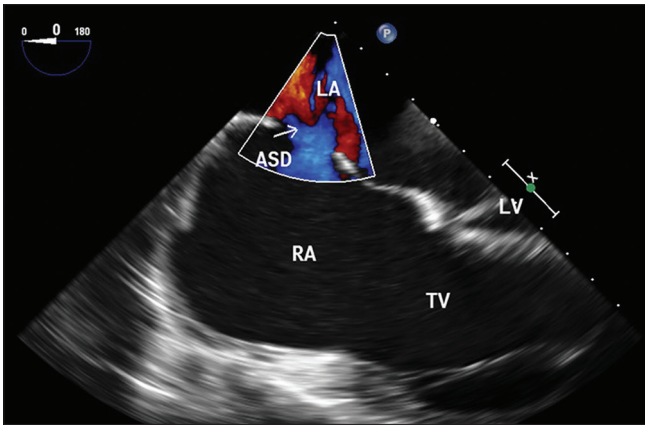

Figure 13: Mid oesophageal 4-chamber view showing atrial septal defect

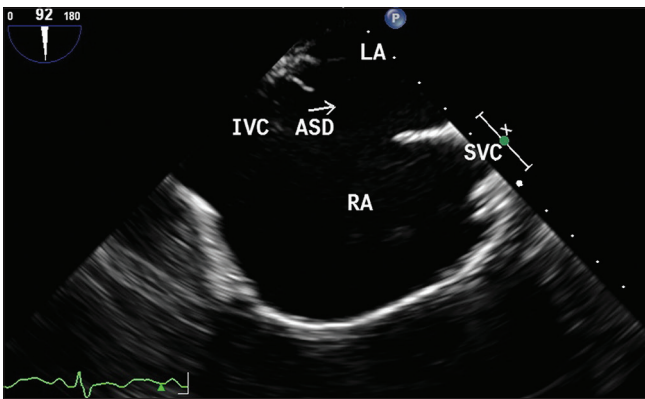

Figure 14: Mid oesophageal bicaval view showing atrial septal defect

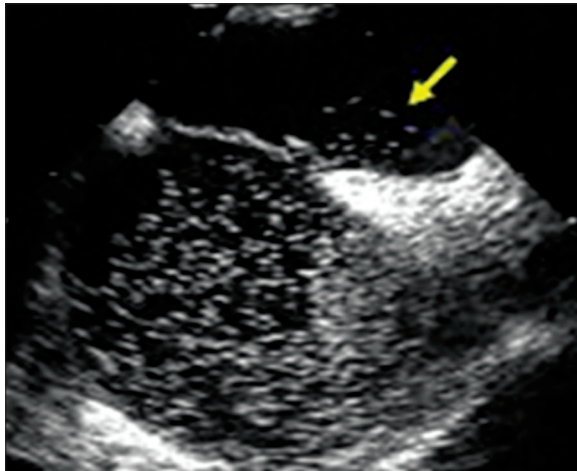

Figure 15: Bubble contrast (agitated saline) study to demonstrate PFO, bubbles crossing interatrial septum and appears in LA

TEE criteria for diagnosis of VAE

- Grade 0: No air bubble visible, no air embolism
- Grade 1: Air bubble visible in TEE
- Grade 2: Air bubble visible in TEE with decrease in end tidal carbon dioxide (EtCO₂) ≤3 mm Hg
- Grade 3: Air bubble visible in TEE with decrease in EtCO₂ >3 mm Hg

Grade 4: Air bubble visible in TEE with decrease in EtCO₂ >3 mm Hg and decrease in mean arterial pressure ≥20% or increase in heart rate >40% or both

Grade 5: Air embolism causing arrhythmia with haemodynamic instability requiring cardiopulmonary resuscitation.^[9]

Every time, the appearance of air bubble on TEE even in patients with intracardiac shunt does not result in right to left shunting of air bubbles causing fatality. However, uses of TEE in semi-sitting position diagnose the clinically relevant events secondary to the presence of air in venous system e.g. a decrease in EtCO₂ in capnography.^[10,11]

Fathi *et al.* reviewed 4,806 patients considered for neurosurgery in sitting position and 5,416 patients who underwent percutaneous patent foramen ovale (PFO) closure. The overall rate of venous air embolism was 14–39% and the rate of clinical and TEE detected paradoxical air embolism (PAE) was 0–14% in their series. The authors recommended screening of PFO and considering closure in cases in which the sitting position is the preferred neurosurgical approach. This study however has a major limitation due to lack of level 4 evidence and from using data from observational cohort studies.^[5] Three more authors identified TEE as a more sensitive method to diagnose VAE and PAE than transcranial Doppler (TCD).^[12–14]

Two types of air embolism can be detected in 2-D TEE. The single bubble type, can happen during skin and muscle incisions, craniotomy and brain lesion excision. Electrocoagulation and application of bone wax can prevent further aggravation and embolism formation. The other one is stormy bubble type, which can happen during dura and muscle incision. This is prevented by electrocoagulation, reflection of the dura and suturing of the affected muscle.^[15]

Identification of associated cardiac anomaly and its relevance

Meningomyelocele is one of the common problems encountered in neonate. Conotruncal anomaly, septal defects, coartation of aorta, hypoplastic left heart syndrome apart from patent ductus arteriosus and PFO can be associated with Meningomyelocele and have anaesthetic implications. In a series of 105 neonates aged from 1–20 days who were posted for Meningomyelocele surgery, congenital heart disease was detected in 39% of patients in preoperative TEE examination. However, the cardiac examination was abnormal only in 13% cases. This report implies that as clinical examination to detect heart disease is insensitive in neonates, routine screening echocardiogram has an important implications for intracardiac shunting,

urinary tract instrumentation (antibiotic prophylaxis), post-operative pulmonary hypertension and neurosurgical procedure (venous air embolism).^[16,17]

Utility of TEE for identification of cardiovascular instability in the operating room and ICU

Cardiac manifestations of intracranial haemorrhage are an accepted phenomenon that affect in patient outcomes and poses a challenge for neuro-intensivists. The cardiac manifestations may vary from subtle electrocardiography (ECG) changes to myocardial infarction, congestive cardiac failure and ventricular dysfunction and Takatsubo cardiomyopathy. Takatsubo cardiomyopathy is one such condition which has a similar clinical picture like acute coronary syndrome (ACS) and distinguished from above by echocardiography findings. The treatment of Takatsubo cardiomyopathy is conservative whereas the later needs aggressive therapy including surgical intervention. The TEE finding of Takatsubo cardiomyopathy includes low ejection fraction, akinesia of mid and apical segments of left ventricle with or without a thrombus.^[18-21]

Aneurysmal subarachnoid haemorrhage often present with haemodynamic instability and pulmonary oedema requiring vasoactive drugs.^[22] This situation is associated with severe ventricular dysfunction. There may be chamber dilation depending upon the duration of problem, regional wall motion abnormalities, global reduction in systolic function and decrease in ejection fraction (EF).^[23] Global reduction in systolic function is estimated from fractional area change (FAC), which is the proportional change in the area of left ventricle (LV) short axis (TG LV SX view) during systole and calculated from the following formula:

$$FAC = \frac{EDA - ESA}{EDA} \times 100$$

Where EDA = end diastolic area and ESA = end systolic area and the normal range is 36–64%. EF represents the proportion of diastolic volume that is ejected during ventricular contraction and is calculated as:

$$EF = \frac{EDV - ESV}{EDV} \times 100$$

Where ESV = end systolic volume, EDV = end diastolic volume and the normal range is 55–75%.^[24]

Neurogenic stunned myocardium presenting with left ventricle non-compaction can also occur in consequence to hypertensive hydrocephalous. This condition is associated with severe ventricular dysfunction and life-threatening ventricular ectopics during intraoperative period.^[25] TEE can demonstrate transient non-compaction aspect of the left ventricular wall.

In a normal person trabeculation of the ventricle is normal, as prominent, discrete muscular bundle >2 mm. In non-compaction, there is extremely prominent trabeculation. Echocardiographically, it is diagnosed when trabeculations are more than twice the thickness of the underlying ventricular wall.^[26] Timely diagnosis and treatment can save the patient.

Cardiovascular collapse can occur during spinal surgery due to acute blood loss following major vascular injury. At times, the bleeding is occult, when it is into the abdomen or retroperitoneum.^[27,28] This condition can be easily identified by TEE, the details are described elsewhere in this review. Myocardial ischaemia as a cause of severe haemodynamic disturbances associated with ST segment abnormality can occur during aneurysm clipping.^[29] As several other conditions are also responsible for ST segment changes, myocardial ischemia can be identified by appearance of new regional wall motion abnormalities (RWMA) in TEE (TG LV SX view) during continuous monitoring. TEE can also act as an ischaemia monitor when ECG is not interpretable (e.g. Bundle branch block or the presence of pace maker).^[1]

Pericardial tamponade and heart failure can occur secondary to ventriculo-pleural shunt mal function.^[30,31] TEE findings in tamponade vary with rapidity of fluid collection in the pericardial space. The most important 2-D TEE finding is right ventricular collapse during diastole. There may be right atrial invasion during late diastole. Collection of fluid/blood can be identified in the pericardial cavity.^[3] Pulmonary embolism (PE) is a frequent cause of morbidity and mortality in neurosurgical practice.^[32] Pulmonary angiography is a gold standard to identify such situation. However, TEE is a rapid bedside test that is both sensitive and specific. The diagnosis of PE by TEE is often indirect. It is very uncommon to visualize a thrombus unless it is in the main pulmonary artery or proximal aspects of right or left pulmonary artery as rest of the segments are usually not visualized by TEE. In ICU patients, the identification of new onset of RV dysfunction should raise the possibility of PE. There may be increased in size of pulmonary arteries, right ventricular dysfunction of varying degrees, flattening of interventricular septum, volume overload of RV, dilation of right atrium (RA), functional tricuspid regurgitation and increase in size of inferior venacava.^[3] In the absence of these findings the diagnosis of PE is unlikely. Initiation of thrombolytic therapy can be done if not contraindicated and patient could be followed up with another TEE examination, which can evaluate the efficacy of treatment as well.

Severe haemodynamic instability can happen due to inadequate volume status during the perioperative period. This has many causes apart from the neurosurgical problem and represents considerable threat to the life of

the patient. TEE is ideal to identify the problem and guide appropriate therapy both in the operating room and intensive care unit. [Table 4]^[24,33]

TEE guided volume management can be done with assessment of preload, contractility and afterload.

Preload: A number of ways have been proposed to assess LV volume by 2-D TEE. They can be used to do one-time assessment/continuous monitoring method to assess fluid responsiveness. The various measures are left ventricular end diastolic volume (LVEDV), left ventricular end diastolic area (LVEDA), superior venacava (SVC) collapsibility, inferior venacava (IVC) size and response to fluid challenge.^[1,3] The criteria for diagnosing hypovolemia include LV end diastolic diameter (LVEDD) less than 25 mm, systolic obliteration of LV cavity (kissing papillary muscle) and a LV end diastolic area (LVEDA) of less than 55 cm². These measures are obtained from the TG mid-papillary SX view of LV.^[3] LVEDA measurements have been validated to track the fluid status changes. Within the limits, fluid administration results in an increase in EDA; this is associated with an increase in stroke volume in case of hypovolemia.

Contractility: The usual methods used for the measurement for global LV systolic function are EF, FAC and segmental wall motion abnormality. Assessment of ventricular systolic function and their changes over time is of enormous help in therapeutic decision making (e.g. RWMA can indicate acute ischaemia where as RV dysfunction points more towards the presence of PE or COPD).

Afterload: It is estimated to be low when there is low mean arterial pressure, normal left ventricular end diastolic diameter (LVEDD) and collapsing LV at end systole as demonstrated by 2-D TEE.

Reduced LV compliance is associated with significant diastolic dysfunction have important implication for volume status. Firstly, EDA at which the LV is optimally filled will be low; and secondly, the required filling pressure will be high. Low systemic vascular resistance (SVR) often follows after significant blood

loss, and a consequence of drug therapy. Sepsis is another reason for low SVR in patients with long-term ICU stay. The patients with low SVR often respond to an inotrope like nor epinephrine or phenylephrine when haemoglobin and volume status is adequate. LV systolic dysfunction is usually secondary to Takatsubo cardiomyopathy associated with normal left ventricular internal dimension but depressed LV ejection fraction. These patients usually respond to a negative inotrope (beta blocker), fluids and intra-aortic balloon pump. Chronic LV dysfunction is rare in neurosurgical setting unless the patient have a long standing history of myocardial infarction/cardiomyopathy. These patients have features of reduction in global LV function and ventricular dilatation along with a normal cardiac output and systemic blood pressure and are more susceptible to hypovolemia during the perioperative period. Acute systolic dysfunction also occur secondary to ischaemia following prolonged hypotension due to massive volume loss. These patients do not have any ventricular dilation, whereas systemic blood pressure and cardiac output may be severely depressed. Such patients are at high risk of haemodynamic instability during perioperative period and usually respond to volume and inotropes.

Placement of a ventriculoatrial shunt (VA shunt) is one of the commonest neurosurgical procedure for the treatment of hydrocephalus. Current positioning of the distal end of catheter in RA is of paramount importance for monitoring shunt patency and reducing the incidence of VA shunt related morbidity. TEE is a helpful aid to guide the placement of this shunt, advancement of guidewire and shunt catheter to SVC can be guided by TEE.^[34,35] This procedure is however not free from complications like thrombosis of intracardiac end of catheter, thromboembolism and tricuspid stenosis. Routine echocardiography at regular intervals can diagnose this problem and prevent the subsequent sequel to thromboembolism and tricuspid stenosis.^[36,37] TEE can also offer a rapid and accurate assessment of VA shunt function especially detection of a leak of cerebrospinal fluid to RA through the shunting device.^[38] Tonn reported a case of bilateral basal infiltrate and pleural effusion in a patient with VA shunt. TEE established the diagnosis of a thrombus

Table 4: TEE findings of some common haemodynamic problem

Problem	TEE finding				Haemodynamic findings		
	Contractility	EDA	ESA	FAC	BP	CI	RAP
Hypovolemia	Vigorous	↓	↓	↔	↓	↓	↓
Reduced LV compliance	Vigorous	↓	↓	↔	↓	↓	↔
Low SVR	Vigorous	↔	↓	↑	↓	↑	↑
Systolic Dysfunction	Vigorous	↑	↑	↓	↓	↓	↑

EDA: End diastolic area, ESA: End systolic area, FAC: Fractional area change, CI: Cardiac index, RAP: Right atrial pressure, LV: Left ventricle, SVR: Systemic vascular resistance, BP: Blood pressure, TEE: Transoesophageal echocardiography

in right atrium which was removed and a shunt revision was performed.^[39] Percutaneous approach of placement of VA shunt is gaining importance to make the procedure less invasive there by a reduced hospital length of stay and less complication. TEE can monitor the exact position of atrial catheter tip and its function.^[40] Hydatid cyst of brain though uncommon is not a rare entity. This may associated with a cyst in heart which can be diagnosed by echocardiography in the same setting. A timely diagnosis can prevent the cardiac complications.^[41]

Future direction

There is no randomized clinical trials evaluating the impact of TEE in neurosurgical and neuroanaesthesia settings An ideal trial in this area can be done which may show the beneficial effect of the change in TEE directed problem management and initiation of various anti ischemic and thrombolytic measures apart from guided volume therapy on the post-operative outcome compared to the current standard monitors. TEE is a monitor that can change the process of perioperative management in neurosurgical patients but may not change the surgery *per se*. This technology should be compared with other routine monitors (pulmonary artery catheter and non-invasive cardiac output monitor) to evaluate the reliability, interpretability and change in decision making which has a direct effect on the patient outcome in terms of hospital length of stay, decrease in post-operative morbidity and mortality. One can go for cost-effective and cost-effective analysis to make an effective impact in neuroanaesthesia practice.

SUMMARY AND CONCLUSION

TEE provides diagnostic and prognostic information and is increasingly important in guiding the surgeon as well as the anaesthesiologist for management of neurosurgical patients in the operating room as well as in ICU. It adopts a basic framework nearly similar to that for cardiac patients. This monitor is useful only if the information that it provides is of high quality and interpreted correctly. It is still a specialized form of monitoring in neuroanaesthesia set-up. Prophylaxis or early detection of the presence of PFO, occurrence of VAE or Takatsubo cardiomyopathy can save some patients. Refractory cases of haemodynamic instability, complications of VA shunt or post-operative pulmonary thromboembolism can be detected early with this aid. In conclusion, over time, with improvements in education, and affordable basic equipment, more neuroanaesthesiologist will utilize echocardiography. In future, perioperative echocardiography will be the new standard in monitoring as it becomes part of routine anaesthesia care.

REFERENCES

1. American Society of Anesthesiologists and Society of Cardiovascular Anesthesiologists Task Force on Transesophageal Echocardiography. Practice guidelines for perioperative transesophageal echocardiography. An updated report by the American society of anesthesiologists and the society of cardiovascular anesthesiologists task force on transesophageal echocardiography. *Anesthesiology* 2010;112:1084-96.
2. Shanewise JS, Cheung AT, Aronson S, Stewart WJ, Weiss RL, Mark JB, *et al.* ASE/SCA guidelines for performing a comprehensive intraoperative multiplane transesophageal echocardiography examination: Recommendations of the American society of echocardiography council for Intraoperative echocardiography and the society of cardiovascular anesthesiologists task force for certification in perioperative transesophageal echocardiography. *Anesth Analg* 1999;89:870-84.
3. Oh JK, Seward JB, Tajik AF. Transesophageal echocardiography. In: *The Echo Manual*. 2nd ed. Philadelphia: Lippincott-Raven; 1999. p. 3-36.
4. Jadik S, Wissing H, Friedrich K, Beck J, Seifert V, Raabe A. A standardized protocol for the prevention of clinically relevant venous air embolism during neurosurgical interventions in the semi-sitting position. *Neurosurgery* 2009;64:533-8.
5. Fathi AR, Eshtehardi P, Meier B. Patent foramen ovale and neurosurgery in sitting position: A systematic review. *Br J Anaesth* 2009;102:588-96.
6. Standefer M, Bay JW, Trusso R. The sitting position in neurosurgery: A retrospective analysis of 488 cases. *Neurosurgery* 1984;14:649-58.
7. Zuber M, Cuculi F, Oechslin E, Erne P, Jenni R. Is transesophageal echocardiography still necessary to exclude patent foramen ovale? *Scand Cardiovasc J* 2008;42:222-5.
8. Cucchiara RF, Bowers B. Air embolism in children undergoing suboccipital craniotomy. *Anesthesiology* 1982;57:338-9.
9. Feigl GC, Decker K, Wurms M, Krischek B, Ritz R, Unertl K, *et al.* Neurosurgical procedures in the semisitting position: Evaluation of the Risk of paradoxical venous air embolism in patients with a patent foramen ovale. *World Neurosurg* 2014;81:159-64.
10. Black S, Muzzi DA, Nishimura RA, Cucchiara RF. Preoperative and intraoperative echocardiography to detect right to left shunt in patients undergoing neurosurgical procedures in the sitting position. *Anesthesiology* 1990;72:436-8.
11. Cucchiara RF, Seward JB, Nishimura RA, Nugent M, Faust RJ. Identification of patent foramen ovale during sitting position craniotomy by transesophageal echocardiography with positive airway pressure. *Anesthesiology* 1985;53:107-9.
12. Mammoto T, Hayashi Y, Ohnishi Y, Kuro M. Incidence of venous and paradoxical air embolism in neurosurgical patients in semi sitting position: Detection by transesophageal echocardiography. *Acta Anaesthesiol Scand* 1998;42:643-7.
13. Caputi L, Carriero MR, Falcone C, Parati E, Piotti P, Materazzo C, *et al.* Transcranial Doppler and transesophageal echocardiography: Comparison of both techniques and prospective clinical relevance of transcranial Doppler in patent foramen ovale detection. *J Stroke Cerebrovasc Dis* 2009;18:343-8.
14. Ganslandt O, Merkel A, Schmitt H, Tzabazis A, Buchfelder M, Eyupoglu I, *et al.* The sitting position in neurosurgery: Indications, complications and results. A single institution experience of 600 cases. *Acta Neurochir (Wien)* 2013;155:1887-93.
15. Sato S, Toya S, Mine T, Greig NH. Echocardiographic detection

- and treatment of intraoperative air embolism. *J Neurosurg* 1986;64:440-4.
16. Belisario C, Generoso M, Brandigi L, Menci R, Merello G, Ammanati V. Extracardiac malformations in infants with congenital heart diseases: Clinical research and statistics covering period 1969-79 (author's transl). *Pediatr Med Chir* 1981;3:363-8.
 17. Ritter S, Tani LY, Shaddy RE, Minich LL. Are screening echocardiograms warranted for neonates with meningomyelocele? *Arch Pediatr Adolesc Med* 1999;153:1264-6.
 18. Di Pasquale G, Andreoli A, Lusa AM, Urbinati S, Biancoli S, Cerè E, *et al.* Cardiologic complications of subarachnoid hemorrhage. *J Neurosurg Sci* 1998;42:33-6.
 19. Inamasu J, Nakatsukasa M, Mayanagi K, Miyatake S, Sugimoto K, Hayashi T, *et al.* Subarachnoid hemorrhage complicated with pulmonary edema and takotsubo like cardiomyopathy. *Neurol Med Chir (Tokyo)* 2012;52:49-55.
 20. Yokota H, Sugiura S, Ida Y, Itoh H. Neurogenic stress cardiomyopathy following aneurysmal subarachnoid hemorrhage in a very elderly patient – Case report. *Neurol Med Chir (Tokyo)* 2011;51:842-6.
 21. Citro R, Piscione F, Parodi G, Salerno-Uriarte J, Bossone E. Role of echocardiography in takotsubo cardiomyopathy. *Heart Fail Clin* 2013;9:157-66.
 22. McLaughlin N, Bojanowski MW, Denault A. Early myocardial dysfunction following subarachnoid hemorrhage. *Br J Neurosurg* 2005;19:141-7.
 23. Skiles JA, Griffin BP. Transesophageal echocardiographic (TEE) evaluation of ventricular function. *Cardiol Clin* 2000;18:681-97.
 24. Weiss SJ, Augoustides JG. Transesophageal echocardiography for coronary revascularization. In: *A Practical approach to Transesophageal echocardiography*. By Perrino AC, Leeves ST. 2nd ed. Philadelphia: Lippincott, Williams and Wilkins. p. 298-318.
 25. De Rosa G, Pardeo M, Di Rocco C, Pietrini D, Mensi S, Stival E, *et al.* Neurogenic stunned myocardium presenting as left ventricular hypertrabeculation in childhood: A variant of Takotsubo cardiomyopathy. *Pediatr Crit Care Med* 2011;12:e420-3.
 26. Cheng TO. Left ventricular noncompaction cardiomyopathy: Three decades of progress. *Int J Cardiol* 2014;174:227-9.
 27. Prabhakar H, Bithal PK, Dash M, Chaturvedi A. Rupture of aorta and inferior vena cava during lumbar disc surgery. *Acta Neurochir (Wien)* 2005;147:327-9.
 28. Dosoglu M, Is M, Pehlivan M, Yildiz KH. Night mares in lumbar disc surgery: Iliac artery injury. *Clin Neurol Neurosurg* 2006;108:174-7.
 29. Kotake Y, Matsumot M, Yorozu T, Takeda J. Recurrent ST-segment elevation on ECG and ventricular tachycardia during neurosurgical anesthesia. *J Anesth* 2009;23:115-8.
 30. Zaman M, Akram H, Hallasos N, Bavetta S. Cardiac tamponade and heart failure secondary to ventriculopleural shunt mal function: A rare presentation. *BMJ Case Rep* 2011;2011:bcr1220092548.
 31. Jorro Baron F, Casanovas A, Guaita E, Bolasell C, Rombola V, Debaisi G. Cardiac tamponade as a complication of ventriculo atrial shunt. *Arch Argent Pediatr* 2012;110:e1-3.
 32. Erbenl A, Berkar M. Pulmonary embolism in neurosurgical patients. *Surg Neurol* 1996;43:123-9.
 33. Schober P, Loer SA, Schwarte LA. Perioperative monitoring with transesophageal Doppler technology. *Anesth Analg* 2009;109:340-53.
 34. Raftopoulos C, Vandestene A. Ventriculoatrial shunt distal catheter placement using transesophageal echocardiography: Technical note. *Neurosurgery* 1992;31:1136.
 35. Machinis TG, Fountas KN, Hudson J, Robinson JS, Troup EC. Accurate placement of distal end of a ventriculoatrial shunt with the aid of transesophageal echocardiography: Technical note. *J Neurosurg* 2006;105:153-6.
 36. Mujanvic E, Bergsland J, Jurcic S, Avdic S, Stanimirovic-Mujanovic S, Kabil E. Calcified right atrial and pulmonary artery mass after ventriculoatrial shunt insertion. *Med Arh* 2011;65:363-4.
 37. Akram Q, Saravanan D, Levy R. Valvuloplasty for tricuspid stenosis caused by a ventriculoatrial shunt. *Catheter Cardiovasc Interv* 2011;77:722-5.
 38. Calliav L, Vandenbogaerge J, Kalala O, Caemaert J, Martens F, Vandekerckhove T. Transesophageal echocardiography: A simple method for monitoring the patency of ventricular shunts. Technical note. *J Neurosurg* 1991;74:1018-20.
 39. Tonn P, Gilsbach JM, Kreitschmann-Andermahr I, Franke A, Blindt R. A rare but life threatening complication of ventriculo-atrial shunt. *Acta Neurochir (Wien)* 2005;147:1303-4.
 40. Chuang HL, Chang CN, Hsu JC. Minimally invasive procedure for ventriculoatrial shunt combining a percutaneous approach with real time transesophageal echocardiogram monitoring: Report of six cases. *Chang Gung Med J* 2002;25:62-6.
 41. Karabay O, Onen A, Yildiz F, Yilmaz E, Erdal CA, Sanli A, *et al.* The case of cyst hydatid localized within the interatrial septum. *Jpn Heart J* 2004;45:703-7.

How to cite this article: Choudhury M. Transoesophageal echocardiography: What a neuroanaesthesiologist should know?. *J Neuroanaesthesiol Crit Care* 2015;2:3-14.

Source of Support: Nil, **Conflict of Interest:** None declared.