

Access this article online
Quick Response Code:

Website: www.jlponline.org
DOI: 10.4103/JLP.JLP_106_17

Value of cytokeratin-19, Hector Battifora mesothelial-1 and galectin-3 immunostaining in the diagnosis of thyroid neoplasms

Rajasekhar Sanuvada, Rukmangadha Nandyala, Amit Kumar Chowhan, Phaneendra Bobbidi, Mutheeswariah Yootla¹, Narendra Hulikal², Alok Sachan³

Abstract:

BACKGROUND: Diagnosis of types and aggressiveness of thyroid cancers is difficult. The “gold standard” in diagnosis is using routine hematoxylin and eosin staining. Several markers have been investigated for differentiating them among which cytokeratin-19 (CK-19), Hector Battifora mesothelial cell (HBME-1), and galectin-3 are found to be most commonly used. Most studies have evaluated the single expression of markers in various thyroid lesions.

AIMS AND OBJECTIVES: To know the value of immunohistochemical expression of CK-19, HBME-1, and galectin-3 in diagnosing thyroid neoplasms. To study the expression and compare the results of HBME-1, CK-19, and galectin-3 immunohistochemical markers in histopathologically diagnosed malignant lesions and nonmalignant lesions and demonstrate their usefulness in differentiating them.

MATERIALS AND METHODS: A prospective study was carried out on thyroidectomy specimens sent in 10% buffered formalin to Department of Pathology, SVIMS, Tirupati, from May 2013 to August 2014. Sensitivity and specificity for each marker and their combination in diagnosis were calculated.

RESULTS: Among 120 cases, nonmalignant lesions were 70 (58.33%) and malignant lesions 50 (41.67%). Among nonmalignant lesions, 65 (93%) were adenomatous goiter and 5 (7%) were follicular adenomas. In malignant lesions, 48 (96%) were papillary carcinoma and 1 (2%) each of follicular carcinoma and anaplastic carcinoma. Among papillary carcinomas, classical were 26 (54.16%) followed by 17 follicular variant (35.41%). Galectin-3 had highest sensitivity of 90% and HBME-1 had highest specificity of 97.14%.

CONCLUSIONS: Panel of HBME-1+ galectin-3 or CK-19, HBME-1, and galectin-3 increase the accuracy of diagnosis in histopathologically difficult cases.

Key words:

Cytokeratin-19, galectin-3, Hector Battifora mesothelial-1, malignant, nonmalignant, thyroid

Departments of Pathology,
¹General Surgery,
²Surgical Oncology
and ³Endocrinology, Sri
Venkateswara Institute of
Medical Sciences, Tirupati,
Andhra Pradesh, India

Address for correspondence:

Dr. Rukmangadha
Nandyala,
Department of Pathology,
Sri Venkateswara
Institute of Medical
Sciences, Tirupati,
Andhra Pradesh, India.
E-mail: nrukmgadha1@
rediffmail.com

Submission: 17-06-2017
Accepted: 19-11-2017

Introduction

Despite great advances in the understanding of thyroid tumors, there are problems and unanswered questions. The great variety of types and the wide range of aggressiveness of thyroid cancers continue to complicate both diagnosis and management. It should be stressed that it is difficult clinically, and at times pathologically, to distinguish true neoplasm

from a nodule of adenomatous goiter. The “gold standard” in diagnosis of thyroid nodules is pathologic evaluation using routine hematoxylin and eosin (H and E) staining. However, the morphologic overlap between follicular lesions, especially the follicular variant of papillary carcinoma (FVPC) is common which is characterized by an almost exclusive follicular growth pattern and a set of nuclear features identical to those of the classic type of papillary carcinoma of thyroid (PCT).^[1]

This is an open access article distributed under the terms of the Creative Commons Attribution-NonCommercial-ShareAlike 3.0 License, which allows others to remix, tweak, and build upon the work non-commercially, as long as the author is credited and the new creations are licensed under the identical terms.

For reprints contact: reprints@medknow.com

How to cite this article: Sanuvada R, Nandyala R, Chowhan AK, Bobbidi P, Yootla M, Hulikal N, *et al.* Value of cytokeratin-19, Hector Battifora mesothelial-1 and galectin-3 immunostaining in the diagnosis of thyroid neoplasms. *J Lab Physicians* 2018;10:200-7.

Diagnostic dilemma may arise when an encapsulated nodule with a follicular pattern of growth exhibits clear nuclei with grooves and so distinguishing follicular adenoma (FA) from encapsulated FVPCT becomes difficult. There are several other thyroid lesions that may contain papillary processes with nuclear features, which pose diagnostic difficulties with PCT. Multinodular goiter with delicate papillary budding and focal nuclear clearing may be confused with PCT.

Several markers have been investigated for differentiating them. Among the markers tested cytokeratin-19 (CK-19), Hectort Battifora Mesothelial (HBME-1) cell, and galectin-3 are found to be most commonly used.^[1] Most studies have evaluated the single expression of markers in various thyroid lesions, and a few reports have studied the combined expression of markers. The present study is to know the value of these three markers when used as panel for precise diagnosis of thyroid neoplasms.

In our study, we attempt to know the value of immunohistochemical expression of CK-19, HBME-1, and galectin-3 in the diagnosis of thyroid neoplasms, by demonstrating the expression of HBME-1, CK-19, and galectin-3 immunohistochemical markers in histopathologically diagnosed malignant and nonmalignant lesions. The expression of these three markers in malignant and nonmalignant lesions and their usefulness in differentiating them will be assessed.

Materials and Methods

After obtaining Ethical Committee approval, this prospective study on thyroid lesions was carried out in the Department of Pathology, over 1 year and 4 months from May 2013 to August 2014. All the thyroidectomy specimens (total, subtotal, and hemithyroidectomy) sent in 10% buffered formalin were included in the study. Thyroidectomy specimens from patients with inflammatory thyroid conditions such as granulomatous thyroiditis and Hashimoto thyroiditis and with metastatic cancers in thyroid were excluded. In the present study, out of a total of 129 thyroidectomy specimens received, 9 were excluded from the study (8 Hashimoto's thyroiditis and 1 case of metastasis). Specimens included in the study were 120 thyroidectomy specimens which were subjected to histopathological examination under the light microscope using routine hematoxylin and eosin (H and E) stain which is taken as the gold standard.

The diagnosis of FA was made based on the presence of encapsulated mass with homogenous follicular proliferation, lack of PCT nuclear features, and absence of vascular and/or capsular invasion. The diagnosis of classic PCT was based on the presence

of papillary structures with fibrovascular cores and specific nuclear features widely known as typical of papillary carcinoma. The FVPC was diagnosed based on the presence of follicular growth pattern with classic PCT-type nuclear features in at least several areas of the tumor. Papillary microcarcinoma is defined as a papillary carcinoma measuring 1 cm or less in diameter. Hurthle cell/oncocytic (oxyphilic) variant, the nuclear features remain those of papillary carcinoma but the cytoplasm is abundant and has a granular oxyphilic quality. The pattern of growth may be papillary or follicular, and the tumor may be encapsulated or invasive. Poorly differentiated (insular) carcinoma shows evidence of follicular differentiation. Microscopically, the tumor consists of sheets, trabeculae, or nests (insula) of cells with central rounded nuclei. Follicular carcinoma was diagnosed based on the presence of follicular proliferation with complete thick capsule and full capsular penetration and/or vascular invasion, and atypical hyperchromatic nuclei that lacked features of PCT nuclei.

Immunohistochemistry

All the 120 samples (70 nonmalignant lesions and 50 malignant lesions) were subjected to immunohistochemical staining with CK-19, HBME-1, and galectin-3 antibodies. The sections were deparaffinized in xylene and rehydrated through absolute alcohol. Antigen retrieval in citrate buffer (pH9 Lab vision cat#AP9003) was used after the sections were treated in a microwave at 8 W for 5–6 min, then at 3 W for 10 min, and the sections were then left to cool for 20 min. Peroxidase and protein blocks were done. After that the slides were incubated overnight with the primary antibodies at room temperature using CK-19 – Prediluted mouse monoclonal antibody, Biogenix company. HBME1 – Prediluted mouse monoantibody, Cell Marque company. Galectin-3 – mouse monoclonal antibody, Cell Marque company followed by rinsing in PBS (phosphate buffered saline, pH 7.6). This was followed by the secondary biotin-conjugated antibody for 1 h and finally the peroxidase-conjugated streptavidin for another hour. Diaminobenzidine tetrachloride was added for 25 min, and then counterstained in hematoxylin, followed by dehydration, clearing, and mounting. Positive control sections were prepared from prostatic adenocarcinoma for CK19 and papillary thyroid carcinoma for HBME-1 and galectin-3 (as per manufacturer instructions). For galectin-3, macrophages and blood vessels also served as internal control. Negative controls were done by excluding primary antibody and its replacement with PBS.

Immunohistochemical evaluation

HBME-1 was positive predominantly in the cell membrane and cytoplasm. CK-19 showed cytoplasmic positivity. Galectin-3 showed cytoplasmic and nuclear

positivity. Staining of the follicular colloid in the absence of staining of the follicular epithelium and/or cytoplasm was considered nonspecific and negative. The intensity of staining of immunoreactive cells and their % distribution pattern was evaluated [Table 1].^{12]}

Statistical analysis

Data were entered in Microsoft Excel 2007 Spreadsheet (Microsoft Corp, Redmond, WA, USA). The categorical variables were expressed as proportions, and continuous proportions were expressed as mean \pm standard deviation. Associations were assessed between intensity of staining of immunoreactive cells and percentage distribution pattern for all the cases studied using 2×2 contingency table analysis and Chi-square test was used where appropriate.

Total score was made by addition of individual scores of percentage distribution of cells and intensity and was divided into two groups, that is, 0–3 and 4–7. By comparing the values in these two groups for malignant and nonmalignant lesions, sensitivity, specificity, positive predictive value (PPV), and negative predictive value (NPV) were calculated.

Results

Of the 120 cases, 70 cases were nonmalignant lesions (58.33%) with 65 cases (93%) being adenomatous goiter and 5 (7%) being FA. The remaining 50 cases were malignant lesions (41.67%), with 48 cases (96%) being papillary carcinoma and 1 (2%) each of follicular carcinoma and anaplastic carcinoma. Among the papillary carcinomas, classical PCT (26 cases, 54.16%) was the most common type followed by FVPCT (17 cases, 35.41%).

Immunohistochemical findings

The positivity, negativity, percentage distribution of cells, and intensity of CK19, HBME-1, and galectin-3 in all thyroid lesions were recorded [Table 2].

Immunohistochemical CK19 expression in thyroid lesions

Malignant lesions had higher CK19 expression when compared to nonmalignant lesions [Table 3].

Table 1: Scoring for percentage of cells stained and for intensity of staining

Percentage of cells stained	Reaction	Intensity of staining	Intensity score
0	No visible reaction	No staining	0
1-5	1+	Weak	1
>5-25	2+	Moderate	2
>25-75	3+	Strong	3
>75	4+	-	-

When malignant and nonmalignant lesions were compared in terms of percentage of staining, 3+ or 4+ staining was found in 80% of malignant lesions [Figures 1b and 2b] and negative or 1+ or 2+ in 98.57% of nonmalignant lesions [Figures 3b and 4b]. Malignant and nonmalignant lesions were compared in terms of intensity of staining, 2+ or 3+ staining was found in 84% of malignant lesions [Figures 1b and 2b] and negative or 1+ in 87.14% of nonmalignant lesions [Figures 3b and 4b].

Immunohistochemical Hector Battifora mesothelial-1 expression in thyroid lesions

Malignant lesions had higher HBME-1 expression when compared to nonmalignant lesions [Table 4].

When malignant and nonmalignant lesions were compared in terms of percentage of staining, 3+ or 4+ staining was found in 80% of malignant lesions [Figures 1c and Figures 2d] and negative or 1+ or 2+ in 97.14% of nonmalignant lesions [Figures 3c and 4c]. Malignant and nonmalignant lesions were compared in terms of intensity of staining, 2+ or 3+ staining was found in 80% of malignant lesions [Figures 1c and 2d] and negative or 1+ in 92.85% of nonmalignant lesions [Figures 3c and 4c].

Immunohistochemical galectin-3 expression in thyroid lesions

Malignant lesions had higher galectin-3 expression when compared to nonmalignant lesions [Table 5].

When malignant and nonmalignant lesions were compared in terms of percentage of staining, 3+ or 4+ staining was found in 86% of malignant lesions [Figures 1d and 2c] and negative or 1+ or 2+ in 91.42% of nonmalignant lesions [Figures 3d and 4d]. Malignant and nonmalignant lesions were compared in terms of intensity of staining, 2+ or 3+ staining was found in 88% of malignant lesions [Figures 1d and 2c] and negative or 1+ in 84.28% of nonmalignant lesions [Figures 3d and 4d].

Sensitivity and specificity of immunohistochemical markers in thyroid lesions

Galectin-3 was found to have highest sensitivity and HBME-1 was found to have the highest specificity. Either independently or a combination of markers, the sensitivity and specificity were similar [Table 6].

Comparative studies

The sensitivity, specificity, PPV, and NPV of the immunohistochemistry markers individually and in combination found in our study were compared with findings of other studies [Table 7].

Discussion

A common dilemma is encountered with tumors showing

Table 2: Positivity of cytokeratin-19, Hector battifora mesothelial cell-1 and galectin-3 in malignant and nonmalignant thyroid lesions

Lesions	Total number of cases (n)	CK-19 positive cases, n (%)	HBME-1 positive cases, n (%)	Galectin-3 positive cases, n (%)
Malignant	50	45 (90)	44 (88)	48 (96)
PCT	48	45 (93.75)	44 (91.66)	47 (97.91)
FC	1	0	0	0
AC	1	0	0	1 (100)
Nonmalignant	70	44 (62.85)	24 (34.28)	45 (64.28)
AG	65	41 (63.07)	20 (30.76)	43 (66.15)
FA	5	3 (60)	4 (80)	2 (40)

PCT = Papillary carcinoma of thyroid, FC = Follicular carcinoma, AC = Anaplastic carcinoma, AG = Adenomatous goiter, FA = Follicular adenoma, CK-19 = Cytokeratin-19, HBME-1 = Hector Battifora mesothelial cell-1

Table 3: Scores of different thyroid lesions in terms of percentage distribution and intensity for cytokeratin-19

Lesions	Total cases (n)	Negative/score 0 (n)	Percentage distribution				Intensity		
			1+	2+	3+	4+	1+	2+	3+
AG	65	24	31	9	1	0	33	8	0
FA	5	2	2	1	0	0	2	1	0
Conventional PCT	26	0	0	3	8	15	1	9	16
FVPCT	17	2	0	1	11	3	1	7	7
HCPCT	3	1	1	0	1	0	1	1	0
Microcarcinoma PCT	2	0	0	0	1	1	0	1	1
FC	1	1	0	0	0	0	0	0	0
AC	1	1	0	0	0	0	0	0	0

AG = Adenomatous goiter, FA = Follicular adenoma, PCT = Papillary carcinoma of thyroid, FVPCT = Follicular variant of PCT, HCPCT = Hurthle cell variant of PCT, FC = Follicular carcinoma, AC = Anaplastic carcinoma

follicular growth pattern. The presence or absence of capsular and/or vascular invasion distinguishes benign from malignant follicular tumors, but identification of this finding can be challenging due to incomplete capsular invasion. Another situation encountered is when some of the nuclear features of PCT are present. In the absence of papillary architecture, distinguishing the FVPCs from cellular adenomatous goiter [Figure 4a] may be difficult.^[3] To overcome these diagnostic difficulties, investigators have done several studies over the past few years in finding immunohistochemical markers that help in establishing the diagnosis in such situations.^[4,5]

In the present study of 120 cases, majority of the patients were in the third decade followed by fourth and second decades. Age of the patients ranged from 15 to 80 years, mean age being 41.3 years. This is in concordance with the study of Anidi *et al.*^[6] and Gitau^[7] Thyroid neoplasms are more common in females. In our study, 23 were male and 97 were female. Male:female ratio is 1:4.2 which is in accordance with literature.^[8,9] Of the 120 cases in the present study, 70 (58.33%) were nonmalignant and 50 (41.67%) were malignant, which is in accordance with majority of the studies which showed predominant benign lesions.^[7-9] Among nonmalignant lesions, adenomatous goiter is the most common (92.85%) similar to the study of Gole.^[10] The other nonmalignant lesion was FA [Figure 3a], which constituted 7.15%. In our

study, papillary carcinoma [Figure 1a] is predominant among malignant thyroid neoplasms accounting to 96% similar to studies done by Gole *et al.*^[10] (92%) and Anne Petal (90%). Unlike our study, Thomas and Ogunbiyi^[11] 1995 showed low predominance, that is, 45.3% including Khan *et al.* (Rawalpindi)^[12] 1991–60%, whereas Ahmad *et al.* (Saudi Arabia)^[8] 1992 reported a predominance of 80%. In our series, the highest prevalence of papillary carcinomas is observed in the third decade and is more common in females. Similar observations are seen in the studies of Ahmad *et al.*^[8] and Gole^[10] *et al.* In the present study, classical papillary carcinoma is diagnosed in 26 cases (54.16%). Among variants, FVPC thyroid [Figure 2a] is the most common (17 cases), other two variants were Hurthle cell variant (3 cases) and micropapillary carcinomas (2 cases). Only one case of follicular carcinoma is reported in our study and the incidence being 2% when compared to all malignant lesions. This is in contrast to majority of other studies such as Khan *et al.*^[12] (24%) and Woolner *et al.*^[13] (17.7%), in which a significantly higher percentage is reported. Incidence of anaplastic carcinoma in the present study is 2% (1 case), while Thomas and Ogunbiyi^[11] reported an incidence of 4.4%.

CK-19: In 50 malignant cases, CK-19 have shown positivity in 45 cases (90%) which is similar to the study done by Scognamiglio *et al.*^[14] 47 cases (82.45%). In 70

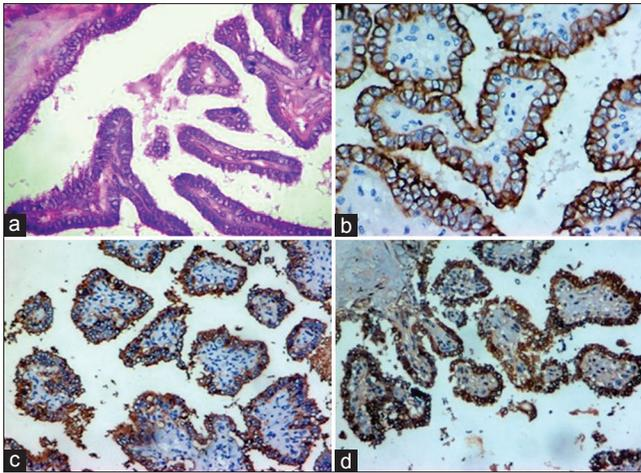

Figure 1: (a) Papillae with central fibrovascular core and nuclear features of papillary carcinoma (H and E, ×10). (b) cytokeratin-19 showing diffuse intense cytoplasmic positivity (×20). (c) Hectort Battifora mesothelial-1 showing membranous and cytoplasmic positivity (×20). (d) Galectin-3 showing cytoplasmic positivity (×20)

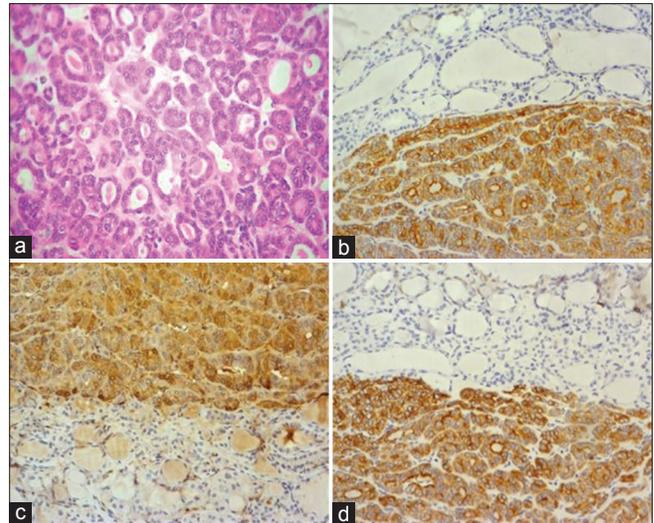

Figure 2: (a) Normo and microfollicles with nuclear features of papillary carcinoma in follicular variant of papillary carcinoma of thyroid (H and E, ×10). (b) cytokeratin-19 showing diffuse intense cytoplasmic positivity for lesional cells but negative in adjacent adenomatous goiter (×20). (c) Galectin-3 showing diffuse intense cytoplasmic positivity for lesional cells but negative in adjacent adenomatous goiter (×20). (d) Hectort Battifora mesothelial-1 showing diffuse intense membranous and cytoplasmic positivity for lesional cells but negative in adjacent adenomatous goiter (×20)

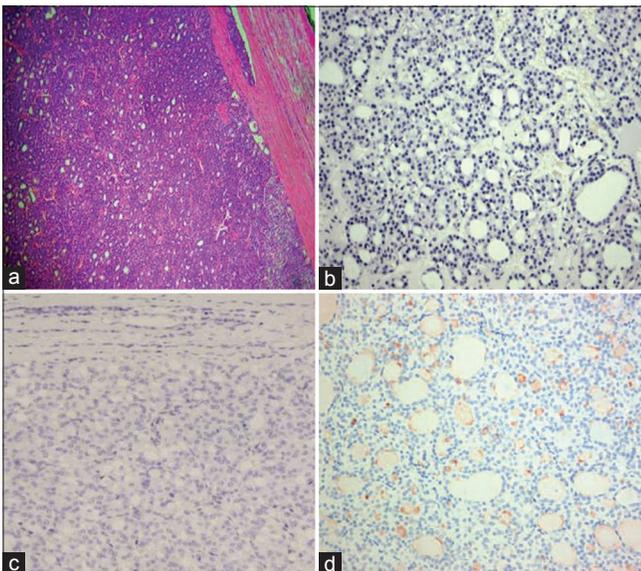

Figure 3: (a) Follicular adenoma with intact capsule (H and E, ×4). (b) cytokeratin-19 showing negativity for follicular neoplastic cells (×10). (c) Hectort Battifora mesothelial-1 showing negativity for follicular neoplastic cells (×10). (d) Galectin-3 showing negativity for follicular neoplastic cells but mild nonspecific positivity for colloid (×4)

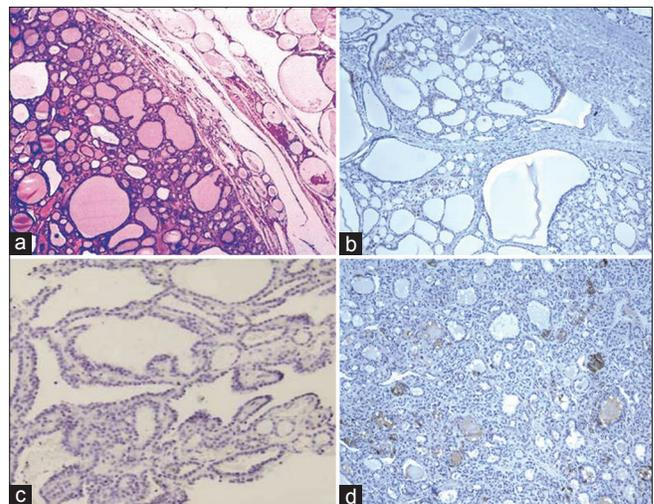

Figure 4: (a) Normo to colloid filled macrofollicles in adenomatous goiter (H and E, ×4). (b) cytokeratin-19 showing negativity for follicular epithelial cells (×4). (c) Hectort Battifora mesothelial-1 showing negativity for follicular epithelial cells (×4). (d) Galectin-3 showing negativity for follicular epithelial cells but mild nonspecific positivity for colloid (×4)

nonmalignant cases, CK-19 is positive in 44 cases (62.85%), which is less when compared to Scognamiglio *et al.*^[14] study (79.16%). CK-19 showed positivity in 45 (93.75%) of 48 papillary carcinoma cases, higher than that of de Matos *et al.*^[2] (72.6). It was negative for both follicular and anaplastic carcinoma cases. While de Matos *et al.*^[2] study showed positivity in 8 (21%) of 38 follicular carcinoma cases. In nonmalignant lesions, the present study showed higher positivity for FA 3 cases (60%) and adenomatous goiter 41 cases (63.07%) when compared to de Matos *et al.*^[2] study, which showed 33.3% and 16.7%, respectively. In terms of intensity for malignant lesions,

moderate or strong positivity is seen in 42 cases (84%) and negative or weak positivity in 8 cases (16%), which is nearly similar to that of Scognamiglio *et al.*^[14] study 43 cases (75.3%) and 14 cases (24.7%), respectively. For 70 nonmalignant lesions, negative or weak staining was seen in 61 cases (87.1%), which is much higher than Scognamiglio *et al.*^[14] study (27.9%).

In the majority of PCT, we found strong and diffuse expression of CK-19. Our results are in concordance

with the previous studies related to CK-19 expression in PCT.^[15,16] Beesley and McLaren^[17] point out (moderate/strong) positive CK-19 immunoreactivity in all PCT cases ($n = 26$) and weak/absent immunostaining in the majority of benign lesions and follicular carcinoma. Moon,^[18] in his study, showed that CK-19 is expressed only in PCT, being useful in differentiating FC from the

follicular variant of PCT and PCT from the papillary areas in adenomatous goiter.

Kragsterman *et al.*^[19] identified positive CK-19 expression in all (35 cases) examined PCT (occult, intra- and extrathyroid) and in 8 of 11 metastases, with variable immunoreactivity. Beesley and McLaren,^[17] in their study, observed that CK-19 appears to be useful in differentiating the follicular variant of PCT from FC and PCT from the papillary aspects in adenomatous Goitere. Stan V *et al.*^[20] stated that CK-19 was very useful not only for the differentiation of benign and malignant papillary structure but also for the differential diagnosis of follicular PCT and Follicular carcinoma.

Table 4: Scores of different thyroid lesions in terms of percentage distribution and intensity for Hecto Battifora mesothelial cell-1

Lesions	Total cases (n)	Negative/ score 0 (n)	Percentage distribution				Intensity		
			1+	2+	3+	4+	1+	2+	3+
AG	65	45	18	2	0	0	18	2	0
FA	5	1	2	0	1	1	1	2	1
Conventional PCT	26	0	0	3	8	15	3	11	12
FVPCT	17	2	0	0	6	9	0	7	8
HCPCT	3	2	0	0	1	0	1	0	0
Microcarcinoma PCT	2	0	0	0	0	2	0	0	2
FC	1	1	0	0	0	0	0	0	0
AC	1	1	0	0	0	0	0	0	0

AG = Adenomatous goiter, FA = Follicular adenoma, PCT = Papillary carcinoma of thyroid, FVPCT = Follicular variant of PCT, HCPCT = Hurthle cell variant of PCT, FC = Follicular carcinoma, AC = Anaplastic carcinoma

Table 5: Scores of different thyroid lesions in terms of percentage distribution and intensity for galectin-3

Lesions	Total cases (n)	Negative/ score 0 (n)	Percentage distribution				Intensity		
			1+	2+	3+	4+	1+	2+	3+
AG	65	27	11	21	6	0	29	9	0
FA	5	3	0	2	0	0	0	2	0
Conventional PCT	26	0	1	1	5	19	0	8	18
FVPCT	17	0	0	2	4	11	3	7	7
HCPCT	3	1	1	0	1	0	1	1	0
Microcarcinoma PCT	2	0	0	0	0	2	0	1	1
FC	1	1	0	0	0	0	0	0	0
AC	1	0	0	0	0	1	0	0	1

AG = Adenomatous goitre, FA = Follicular adenoma, PCT = Papillary carcinoma of thyroid, FVPCT = Follicular variant of PCT, HCPCT = Hurthle cell variant of PCT, FC = Follicular carcinoma, AC = Anaplastic carcinoma

HBME-1: In 50 malignant cases, HBME-1 have shown positivity in 44 cases (88%) which was similar to that of a study done by Scognamiglio *et al.*^[14] 51 cases (89.47%). In the 70 nonmalignant cases, HBME-1 was positive in 24 cases (34.28%), which was much lesser when compared to Scognamiglio *et al.*^[14] study (66.66%). HBME-1 showed positivity in 44 (91.66%) of 48 papillary carcinoma cases, similar to that of de Matos *et al.*^[2] (94%). It did not show positivity for both follicular and anaplastic carcinoma cases, while de Matos *et al.*^[2] study showed positivity in 24 (63%) of 38 follicular carcinoma cases. In nonmalignant lesions, the present study showed higher positivity for FA (80%) when compared to de Matos *et al.*^[2] study (55.6%), while in adenomatous goiter (30.76%), positivity was almost similar (33.3%). In terms of intensity for malignant lesions, moderate or strong positivity was seen in 40 cases (80%) and negative or weak positivity in 10 cases (20%), which was similar to that of Scognamiglio *et al.*^[14] study 49 cases (86%) and 8 cases (14%), respectively. For 70 nonmalignant lesions, negative or weak staining was seen in 65 cases (92.85%), which was much higher than Scognamiglio *et al.*^[14] study (60.4%). HBME-1 has been reported to be one of the most promising markers according to de Matos *et al.*^[2] and Prasad *et al.*^[21] In Park *et al.*^[22] study, HBME1 was expressed in 88% of follicular carcinomas, compared with the 64% positivity for galectin-3. However, HBME-1 was also expressed in 48.6% of FAs and 20.4% of nodular hyperplasias; these frequencies were similar to the present study.

Table 6: Sensitivity, specificity, positive predictive value, negative predictive value of individual and various combinations of immunohistochemistry markers in distinguishing malignant and nonmalignant lesions

IHC markers	Sensitivity (%)	Specificity (%)	PPV (%)	NPV (%)
CK-19	84	95.71	93.33	89.33
HBME-1	82	97.14	95.35	88.31
Galectin-3	90	82.86	78.95	92.06
CK-19 + HBME-1	84	97	95.45	89.47
HBME-1 + galectin-3	82	97.14	95.74	93.15
CK-19 + galectin-3	84	95.71	93.75	93.06
CK-19 + HBME-1 + galectin-3	82	97.14	95.74	93.15

PPV = Positive predictive value, NPV = Negative predictive value, IHC = Immunohistochemistry, CK-19 = Cytokeratin-19, HBME-1 = Hecto Battifora mesothelial cell-1

Table 7: Comparison of all three immunohistochemistry markers in terms of sensitivity, specificity, positive predictive value, and negative predictive value found in our study with other studies

IHC markers	Studies	Sensitivity (%)	Specificity (%)	PPV (%)	NPV (%)
CK-19	Park <i>et al.</i> ^[22]	90.3	83.1	92.5	78.7
	Present study	84	95.71	93.33	89.33
HBME-1	Park <i>et al.</i>	91.3	68.5	87.0	77.2
	Present study	82	97.14	95.35	88.31
Galectin-3	Park <i>et al.</i>	94.7	95.5	98.0	88.5
	Present study	90	82.86	78.95	92.06
HBME-1 + galectin-3	Park <i>et al.</i>	85.9	100	100	75.4
	Present study	82	97.14	95.74	93.15
CK-19 + galectin-3	Park <i>et al.</i>	86.4	100	100	76.1
	Present study	84	95.71	93.15	93.06
CK-19 + HBME-1 + galectin-3	Park <i>et al.</i>	93.2	100	100	86.4
	Present study	82	97.14	95.74	93.15

PPV = Positive predictive value, NPV = Negative predictive value, IHC = Immunohistochemistry, CK = Cytokeratin, HBME-1 = Hecto Battifora mesothelial cell-1

Galectin-3: In 50 malignant cases, galectin-3 have shown positivity in 48 cases (96%) which was nearly similar to that of study done by Scognamiglio *et al.*^[14] 50 cases (87.71%). In the 70 nonmalignant cases, galectin-3 was positive in 45 cases (64.28%), which was also similar to that of Scognamiglio *et al.* study^[14] (58.33%). Galectin-3 showed positivity in 47 (97.91%) of 48 papillary carcinoma cases, little higher than that of de Matos *et al.* (72.6%). It showed positivity for the anaplastic carcinoma case but not for follicular carcinoma case, while de Matos *et al.*^[2] study showed positivity in 8 (21%) of 38 follicular carcinoma cases. In nonmalignant lesions, the present study showed (40%) positivity for FA when compared to de Matos *et al.*^[2] study (55.6%). While in adenomatous goiter (66.15%), positivity was higher to the study done by de Matos *et al.*^[2] (33.3%).

In terms of intensity for malignant, moderate or strong positivity was seen in 44 cases (88%) and negative or weak positivity in 6 cases (12%), which was nearly similar to that of Scognamiglio *et al.*^[14] study 44 cases (77.2%) and 13 cases (22.8%), respectively. For 70 nonmalignant lesions, negative or weak staining was seen in 64 cases (91.42%), which was higher than that of Scognamiglio *et al.*^[14] study (70.9%). In the Seçkin *et al.*^[23] study, the extent of staining by galectin-3 in PCT was significantly higher than in micro PCT and strong immunoreactivity was obtained in 12 PCT (52.2%), while only 3 micro PCT (15.0%) showed strong positivity.

Among the three markers [Table 7], galectin-3 has the highest sensitivity of 90% and NPV of 92.06% similar to that of Park *et al.*^[22] (94.7% and 88.5%, respectively). HBME-1 has the highest specificity of 97.14% and PPV of 95.35%, while galectin-3 had highest specificity (95.5%) and PPV (98.0%) in Park *et al.*^[22] study.

In combination of two different markers, sensitivity, specificity, PPV, and NPV are highest for

HBME-1 + galectin-3, that is, 82%, 97.14%, 95.74%, and 93.15%, respectively, but in Park *et al.*^[22] study, combination of any 2 markers showed 100% specificity and 100% PPV but sensitivity and NPV was highest for CK-19 + galectin-3, that is, 86.4% and 76.1%, respectively.

With combination of all three markers (CK-19 + HBME-1 + galectin-3), NPV (93.15%) was higher than that of Park *et al.*^[22] study (86.4%) but sensitivity (82%), specificity (97.14%), and PPV (95.74%) are lower in the present study which are 93.2%, 100%, and 100%, respectively, in Park *et al.*^[22] study.

Conclusions

- Total score of percentage distribution and intensity (4–7) for CK-19, HBME-1, and galectin-3 markers is higher in malignant lesions than in nonmalignant lesions
- Among the three markers, galectin-3 has the highest sensitivity of 90% and HBME-1 has the highest specificity of 97.14%
- In combination of any two different markers, sensitivity, specificity, PPV, and NPV are highest for HBME-1 + galectin-3, that is, 82%, 97.14%, 95.74%, and 93.15%, respectively
- With combination of all three markers (CK-19 + HBME-1 + galectin-3) sensitivity, specificity, PPV, and NPV are same as that of HBME-1 + galectin-3
- A panel of combined CK-19, HBME-1, and galectin-3 or HBME-1 + galectin-3 can increase the reliability of making a correct diagnosis in histopathologically difficult cases by differentiating them into malignant or nonmalignant lesions.

Financial support and sponsorship

This study was financially supported by Sri Balaji Arogya

Vara Prasadini Scheme of Sri Venkateswara Institute of Medical Sciences, Tirupati, Andhra Pradesh, India.

Conflicts of interest

There are no conflicts of interest.

References

- Papotti M, Rodriguez J, De Pompa R, Bartolazzi A, Rosai J. Galectin-3 and HBME-1 expression in well-differentiated thyroid tumors with follicular architecture of uncertain malignant potential. *Mod Pathol* 2005;18:541-6.
- de Matos PS, Ferreira AP, de Oliveira Facuri F, Assumpção LV, Metzke K, Ward LS, *et al.* Usefulness of HBME-1, cytokeratin 19 and galectin-3 immunostaining in the diagnosis of thyroid malignancy. *Histopathology* 2005;47:391-401.
- Nasr MR, Mukhopadhyay S, Zhang S, Katzenstein AL. Immunohistochemical markers in diagnosis of papillary thyroid carcinoma: Utility of HBME1 combined with CK19 immunostaining. *Mod Pathol* 2006;19:1631-7.
- Ozolins A, Narbutis Z, Strumfa I, Volanska G, Stepanovs K, Gardovskis J, *et al.* Immunohistochemical expression of HBME-1, E-cadherin, and CD56 in the differential diagnosis of thyroid nodules. *Medicina (Kaunas)* 2012;48:507-14.
- Song Q, Wang D, Lou Y, Li C, Fang C, He X, *et al.* Diagnostic significance of CK19, TG, Ki67 and galectin-3 expression for papillary thyroid carcinoma in the Northeastern region of China. *Diagn Pathol* 2011;6:126.
- Anidi AI, Ejeckam GC, Ojukwu J, Ezekwesili RA. Histological pattern of thyroid diseases in Enugu, Nigeria. *East Afr Med J* 1983;60:546-50.
- Gitau W. An analysis of thyroid diseases seen at Kenyatta National Hospital. *East Afr Med J* 1975;52:564-70.
- Ahmad J, Hashmi MA, Naveed IA, Hussain A, Amin D. Spectrum of malignancies in Faisalabad 1986-1990. *Pak J Pathol* 1992;3:103-10.
- Lanier AP. Cancer incidence in Alaska natives. Comparison of two time periods, 1989-93 vs. 1969-73. *Cancer* 1998;83:1815-7.
- Gole SG, Satyanarayana V, Gole GN, Ramamurti T, Hayath MS, Desh Pande AK. Profile of thyroid neoplasms with special focus on interesting cases: A hospital based 12 year longitudinal study. *Int J Pathol* 2013;14:528-37.
- Thomas JO, Ogunbiyi JO. Thyroid cancers in Ibadan, Nigeria. *East Afr Med J* 1995;72:231-3.
- Khan AR, Hussain NK, Al-Saigh A, Malatani T, Sheikh AA. Pattern of cancer at Asir central hospital, Abha, Saudi Arabia. *Ann Saudi Med* 1991;11:285-8.
- Woolner LB, Lemmon ML, Beahrs OH, Black BM, Keating FR Jr. Occult papillary carcinoma of the thyroid gland: A study of 140 cases observed in a 30-year period. *J Clin Endocrinol Metab* 1960;20:89-105.
- Scognamiglio T, Hyjek E, Kao J, Chen YT. Diagnostic usefulness of HBME1, galectin-3, CK19, and CITED1 and evaluation of their expression in encapsulated lesions with questionable features of papillary thyroid carcinoma. *Am J Clin Pathol* 2006;126:700-8.
- Cheung CC, Ezzat S, Freeman JL, Rosen IB, Asa SL. Immunohistochemical diagnosis of papillary thyroid carcinoma. *Mod Pathol* 2001;14:338-42.
- Khurana KK, Truong LD, LiVolsi VA, Baloch ZW. Cytokeratin 19 immunolocalization in cell block preparation of thyroid aspirates. An adjunct to fine-needle aspiration diagnosis of papillary thyroid carcinoma. *Arch Pathol Lab Med* 2003;127:579-83.
- Beesley MF, McLaren KM. Cytokeratin 19 and galectin-3 immunohistochemistry in the differential diagnosis of solitary thyroid nodules. *Histopathology* 2002;41:236-43.
- Moon IP, Dae YK. Usefulness of galectin-3, cytokeratin 19, p53 and Ki-67 for the differential diagnosis of thyroid tumors. *Korean J Pathol* 2006;40:86-92.
- Kragsterman B, Grimelius L, Wallin G, PetraW, Henry J. Cytokeratin 19 expression in papillary thyroid carcinoma. *App Immunohistochem Mol Morphol* 1999;7:181.
- Stan V, Cornianu M, Lazar E, Dema A, Taban S, Golu I, *et al.* The value of ck19, ki-67 and p53 expression in the diagnosis of thyroid follicular neoplasms. *TMJ* 2011;62:59-64.
- Prasad ML, Pellegata NS, Huang Y, Nagaraja HN, de la Chapelle A, Kloos RT, *et al.* Galectin-3, fibronectin-1, CITED-1, HBME1 and cytokeratin-19 immunohistochemistry is useful for the differential diagnosis of thyroid tumors. *Mod Pathol* 2005;18:48-57.
- Park YJ, Kwak SH, Kim DC, Kim H, Choe G, Park DJ, *et al.* Diagnostic value of galectin-3, HBME-1, cytokeratin 19, high molecular weight cytokeratin, cyclin D1 and p27(kip1) in the differential diagnosis of thyroid nodules. *J Korean Med Sci* 2007;22:621-8.
- Seçkin S, Karagece Ü. Expression of CK-19, cErbB2, galectin-3, and p53 in papillary thyroid carcinomas. *Turk J Med Sci* 2010;40:207-12.